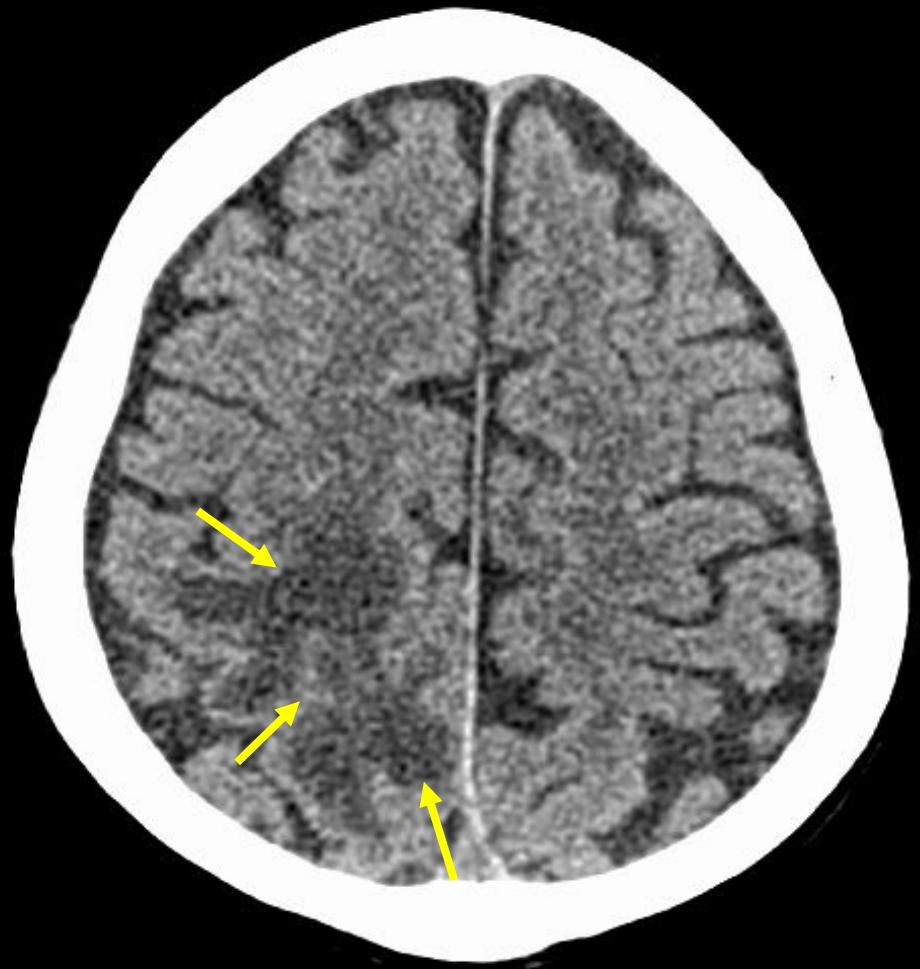
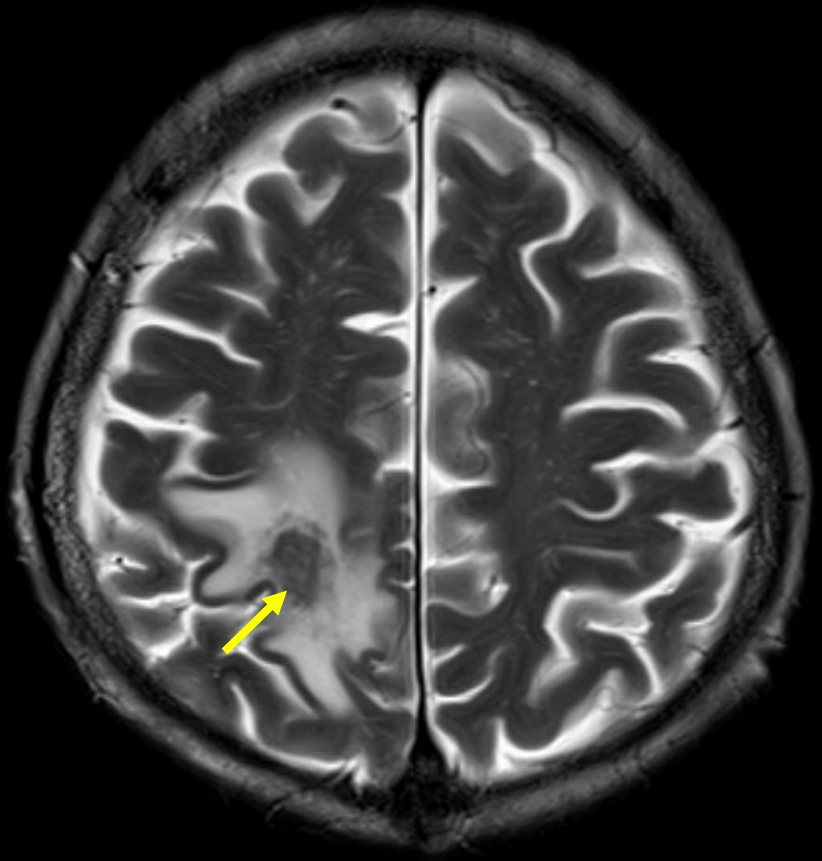
非造影CT



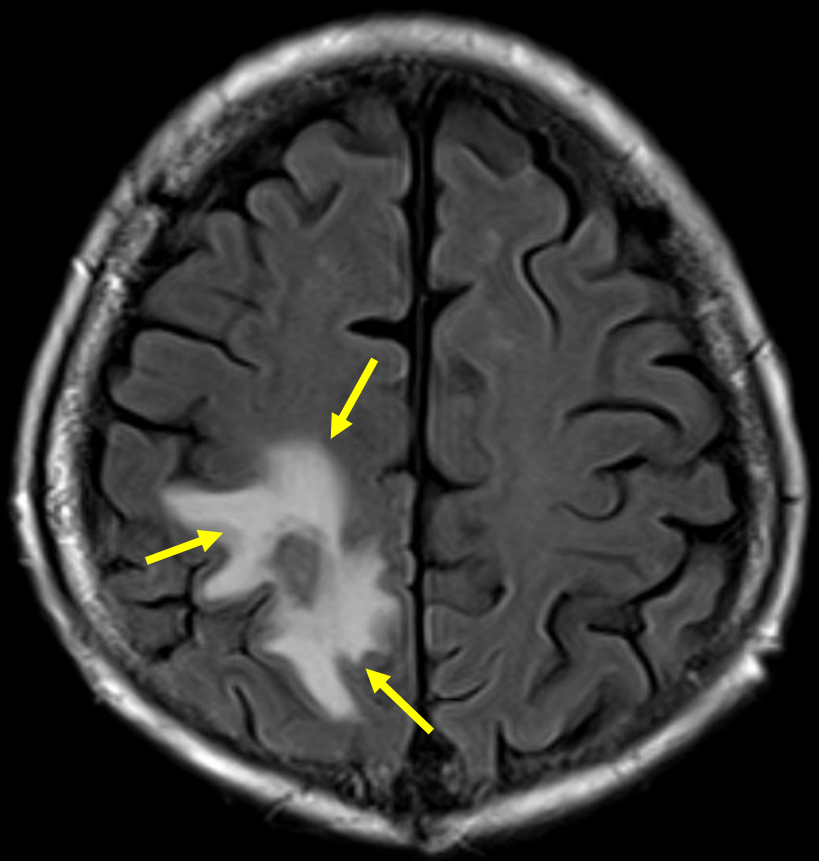


非造影MRI（右頭頂葉病変）

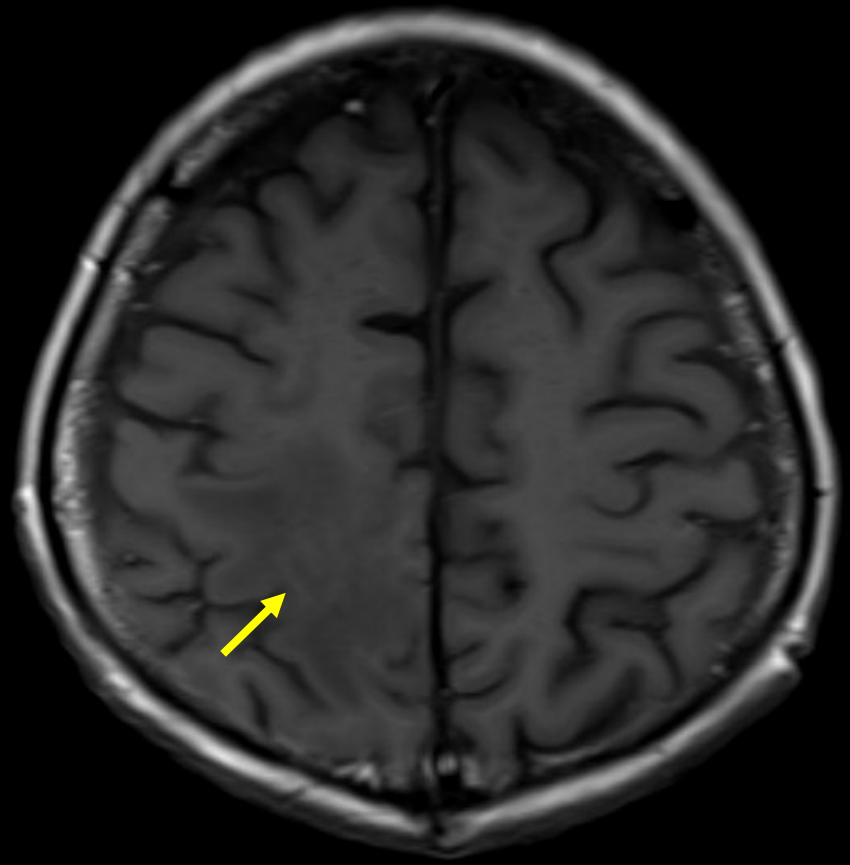
T2WI



FLAIR

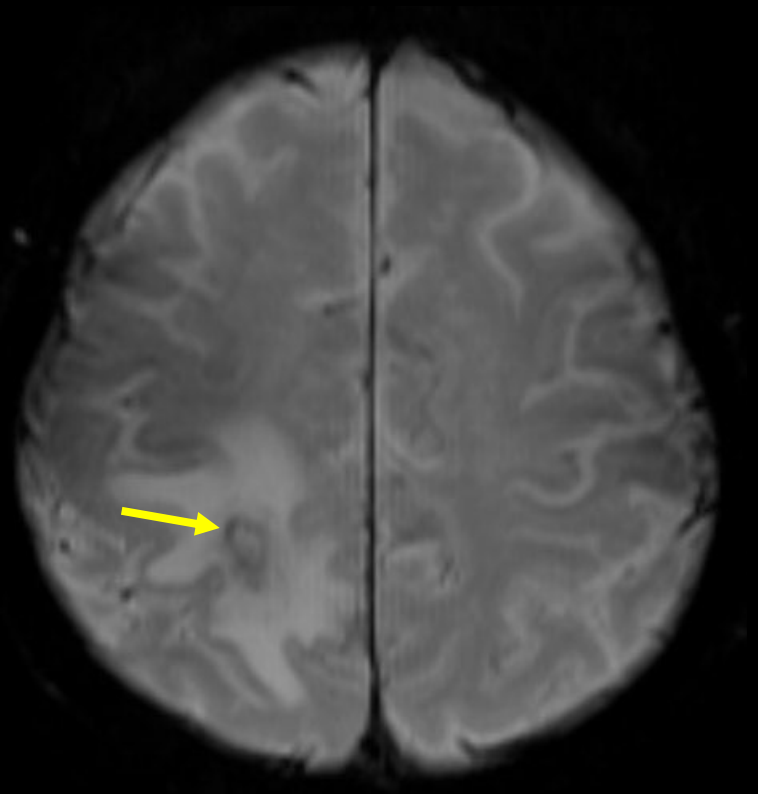


T1WI

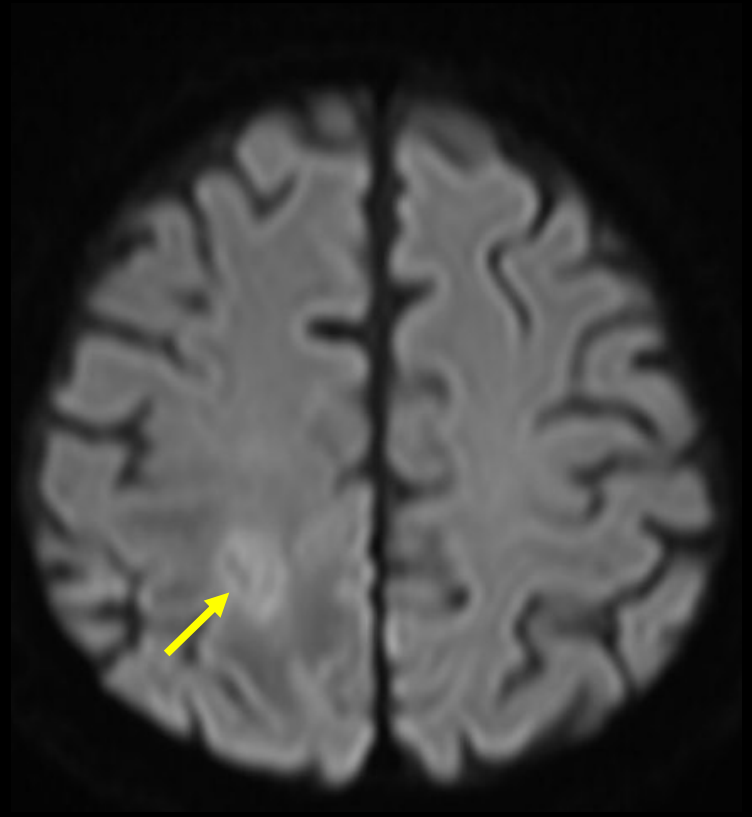


非造影MRI（右頭頂葉病変）

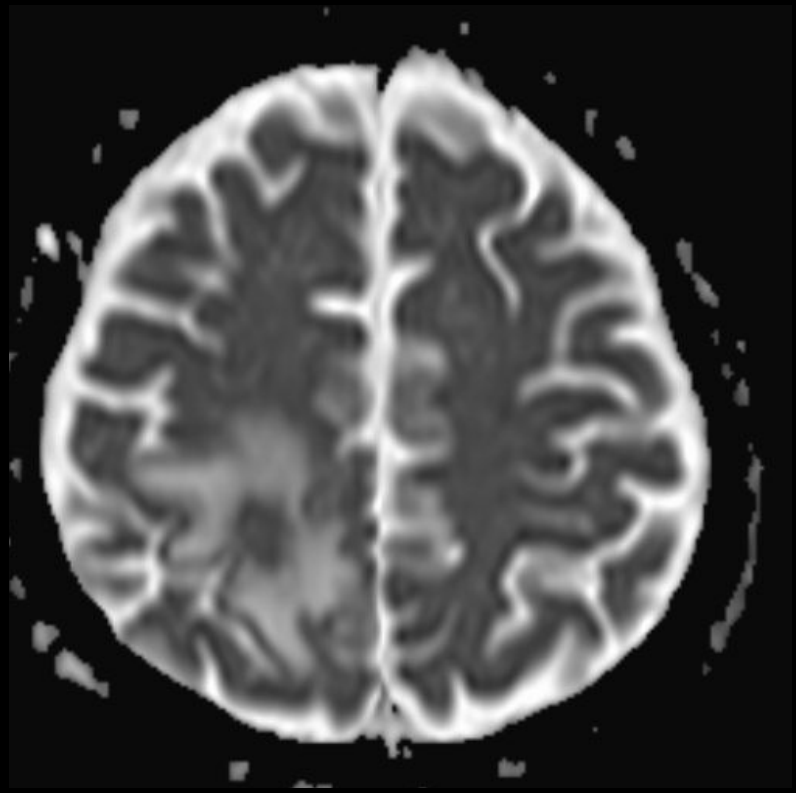
T2*WI



DWI

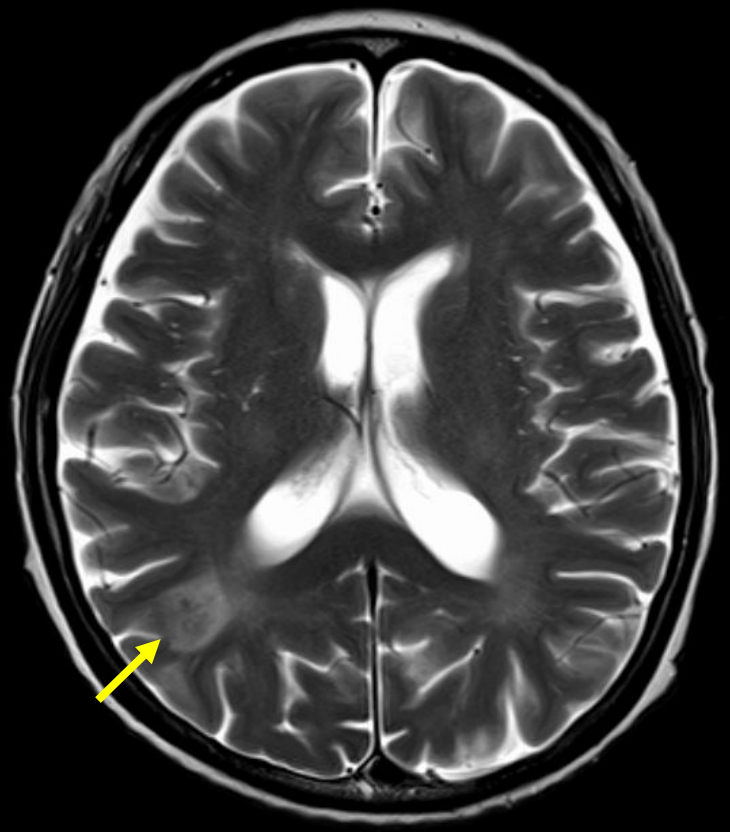


ADC map

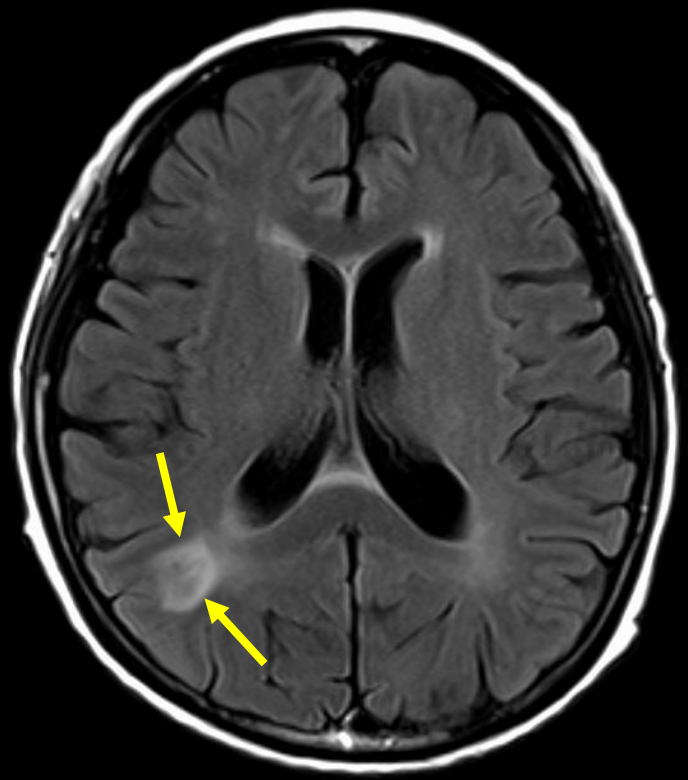


非造影MRI（右側頭後頭葉病変）

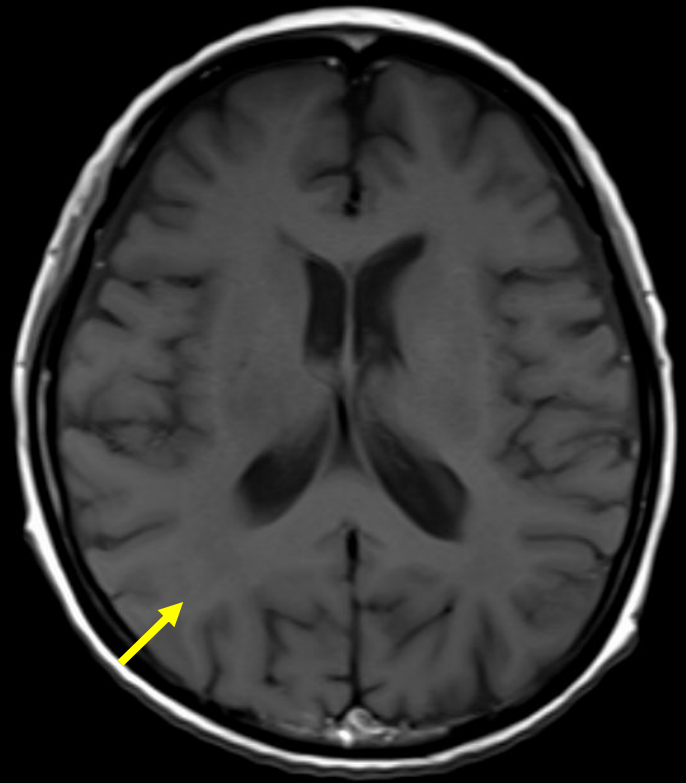
T2WI



FLAIR

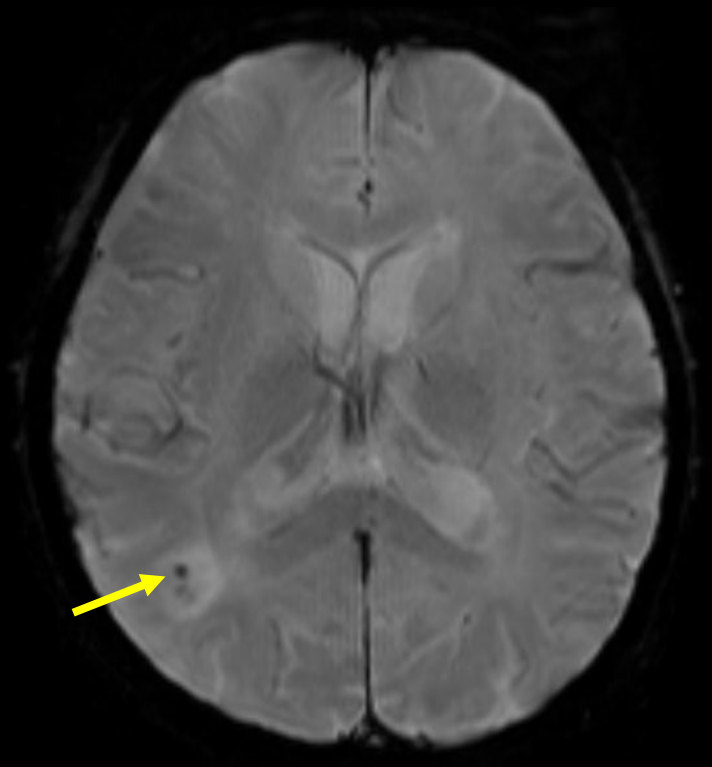


T1WI

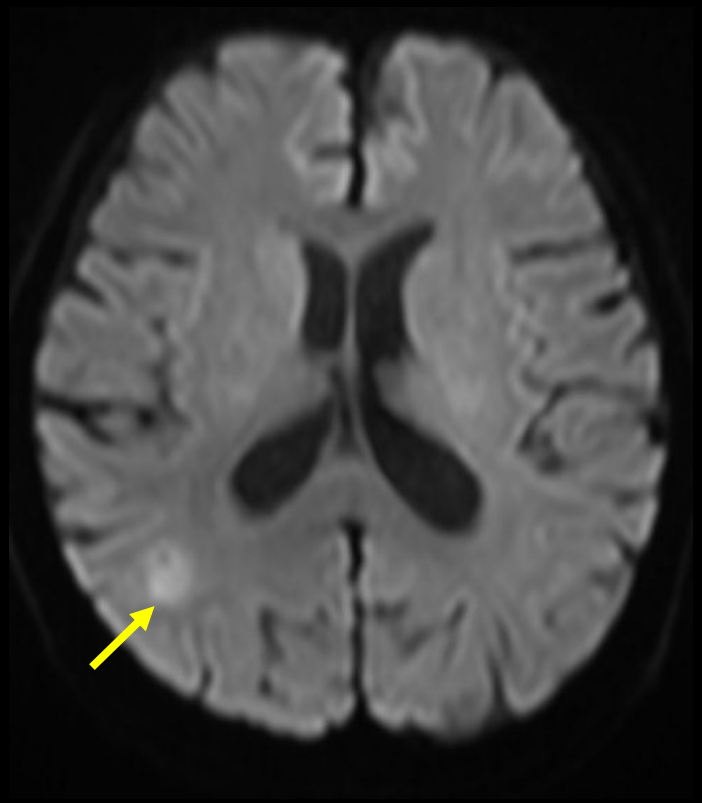


非造影MRI（右側頭後頭葉病変）

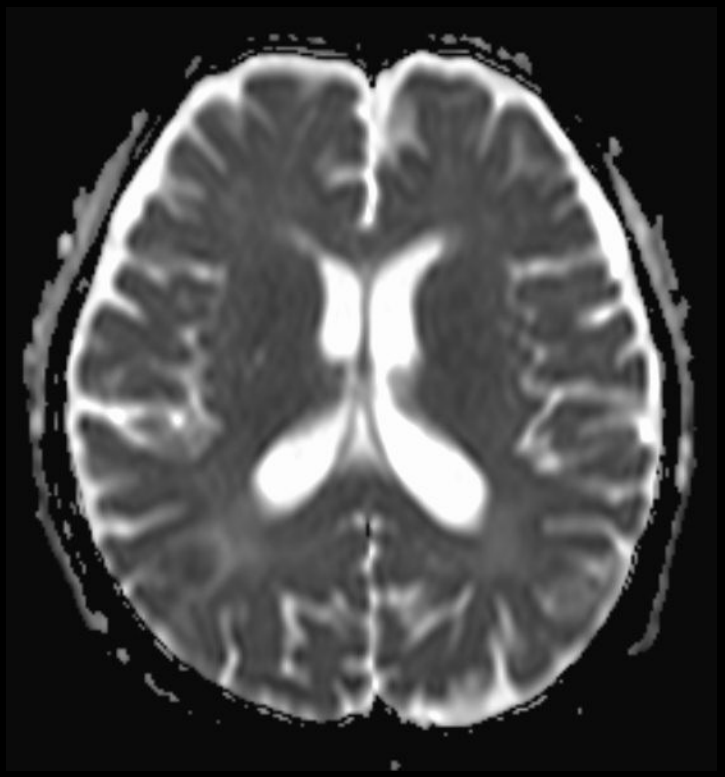
T2*WI



DWI

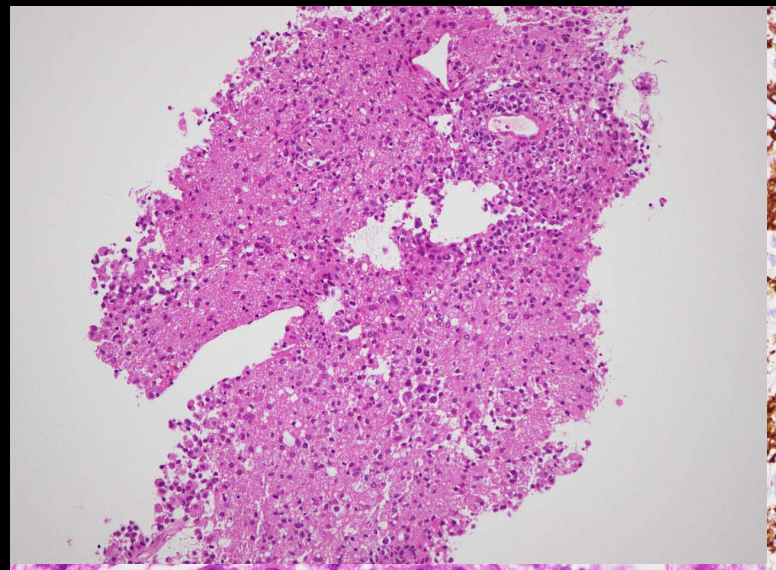


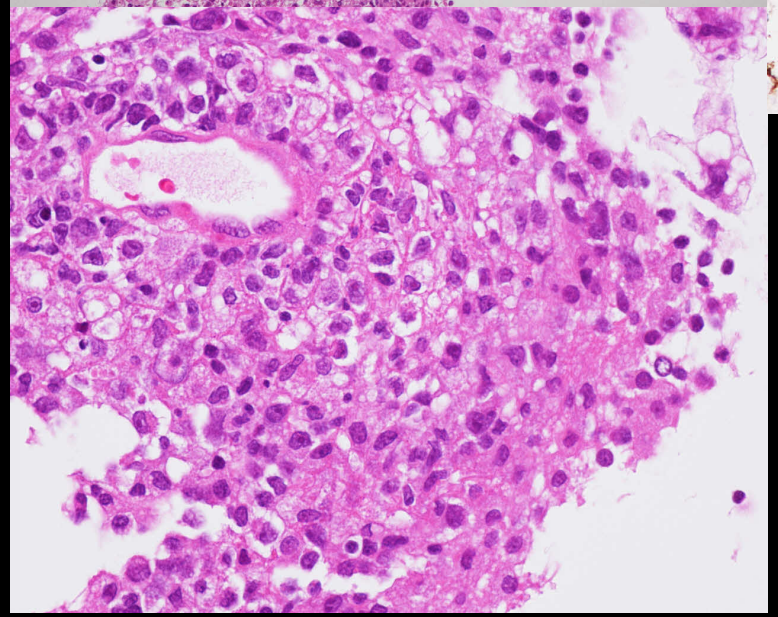
ADC map

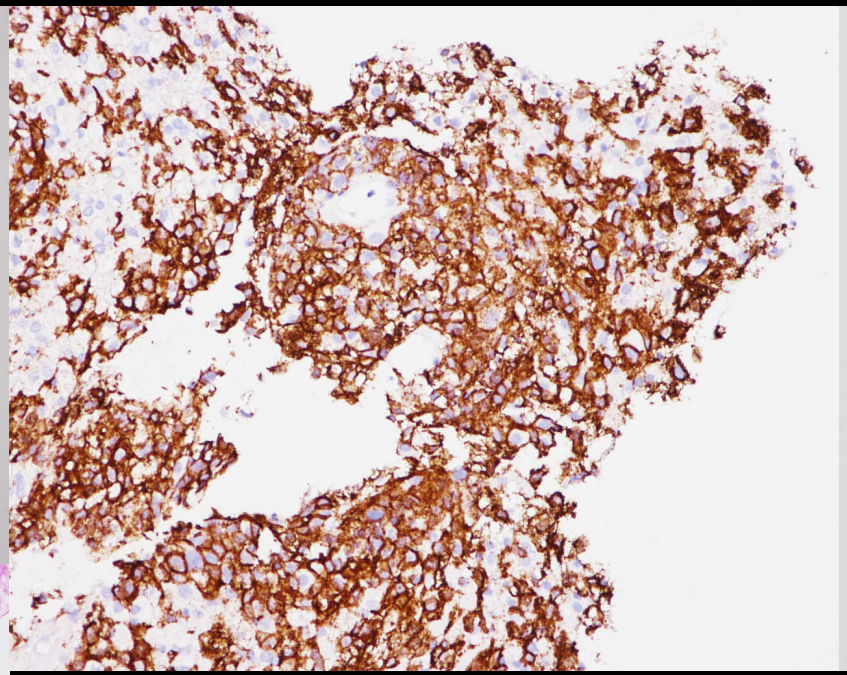


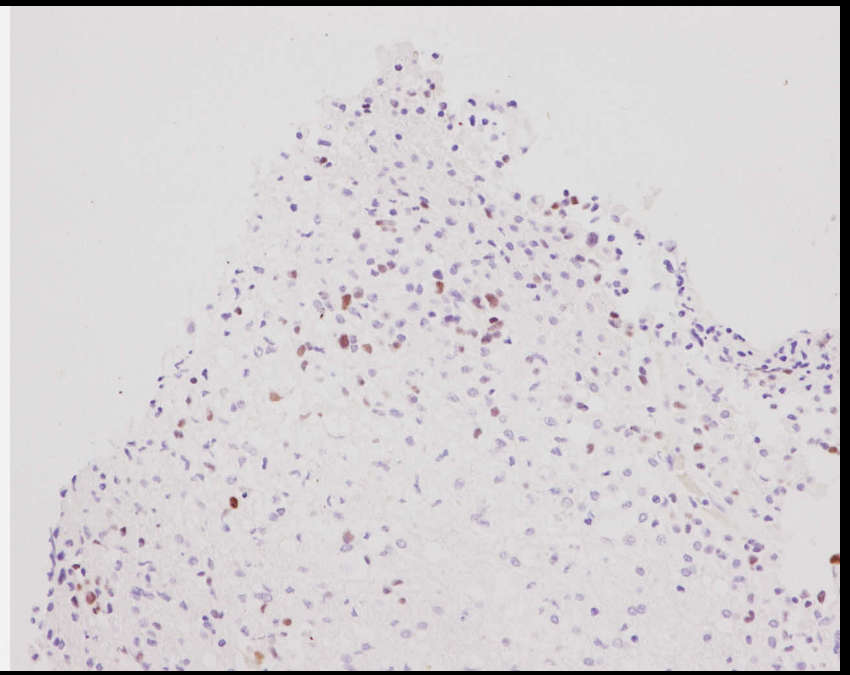
MRA

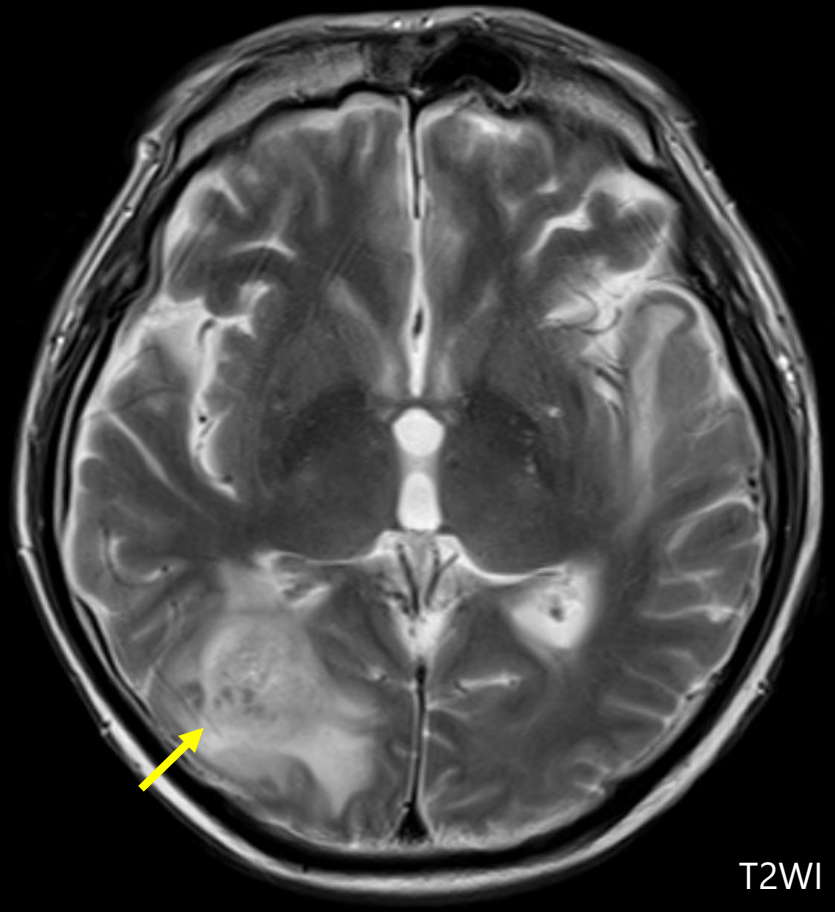




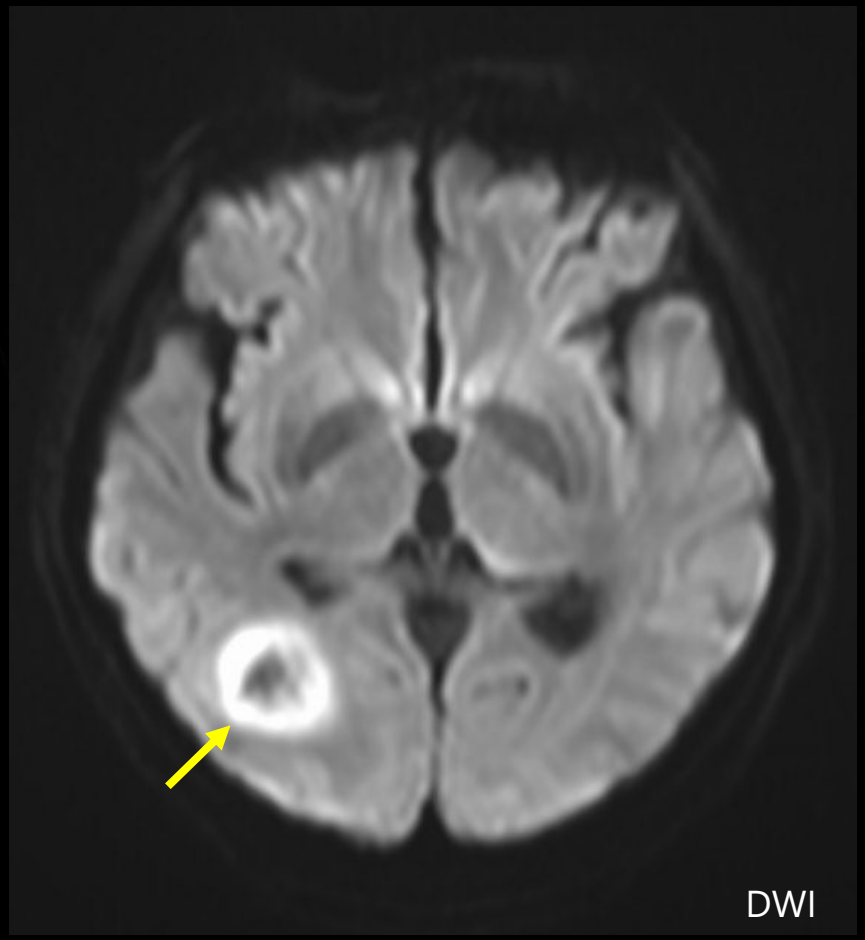




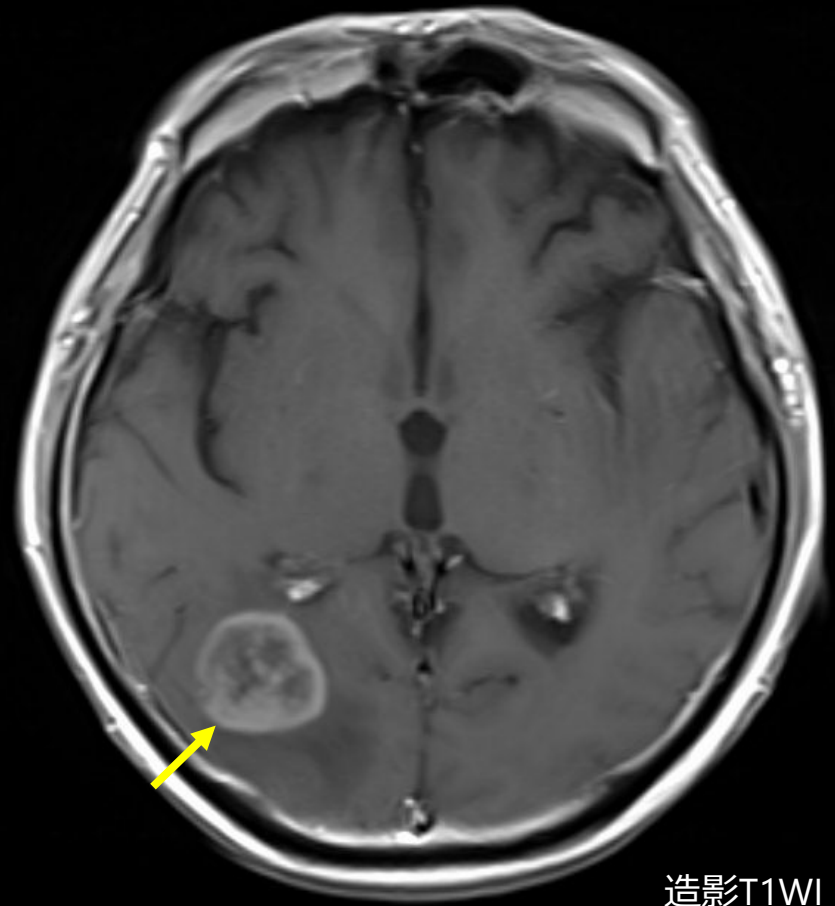




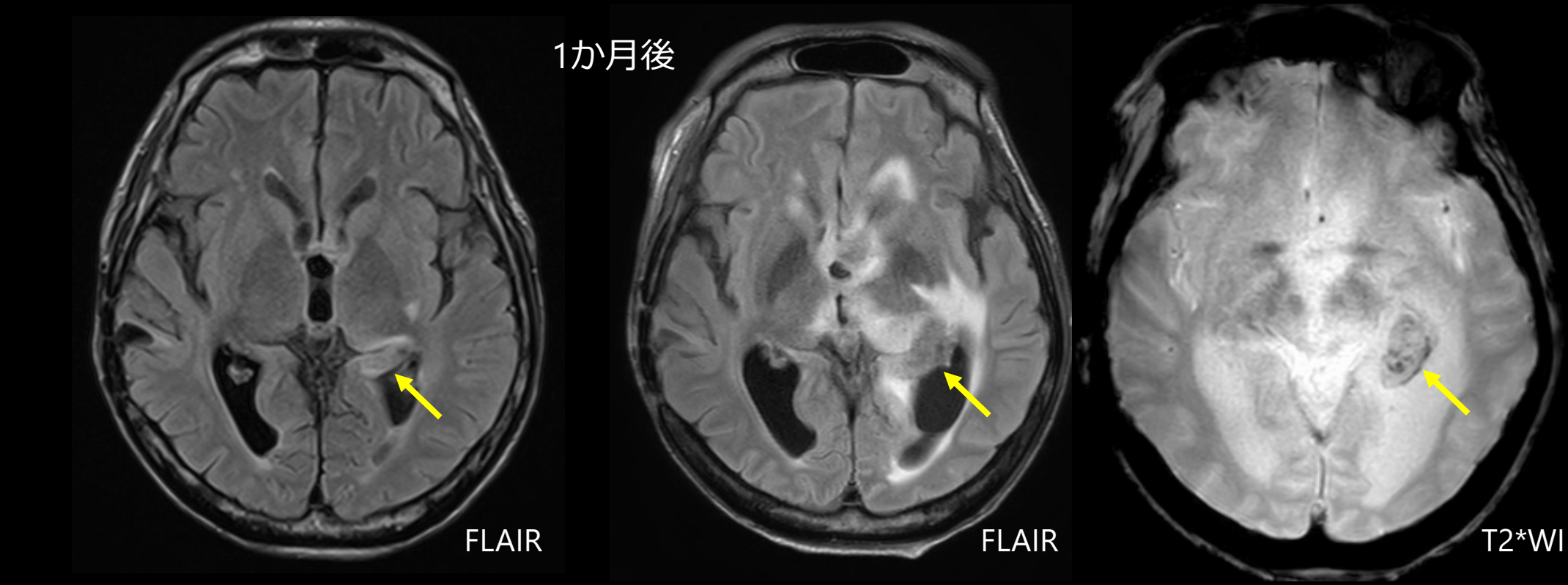
T2WI

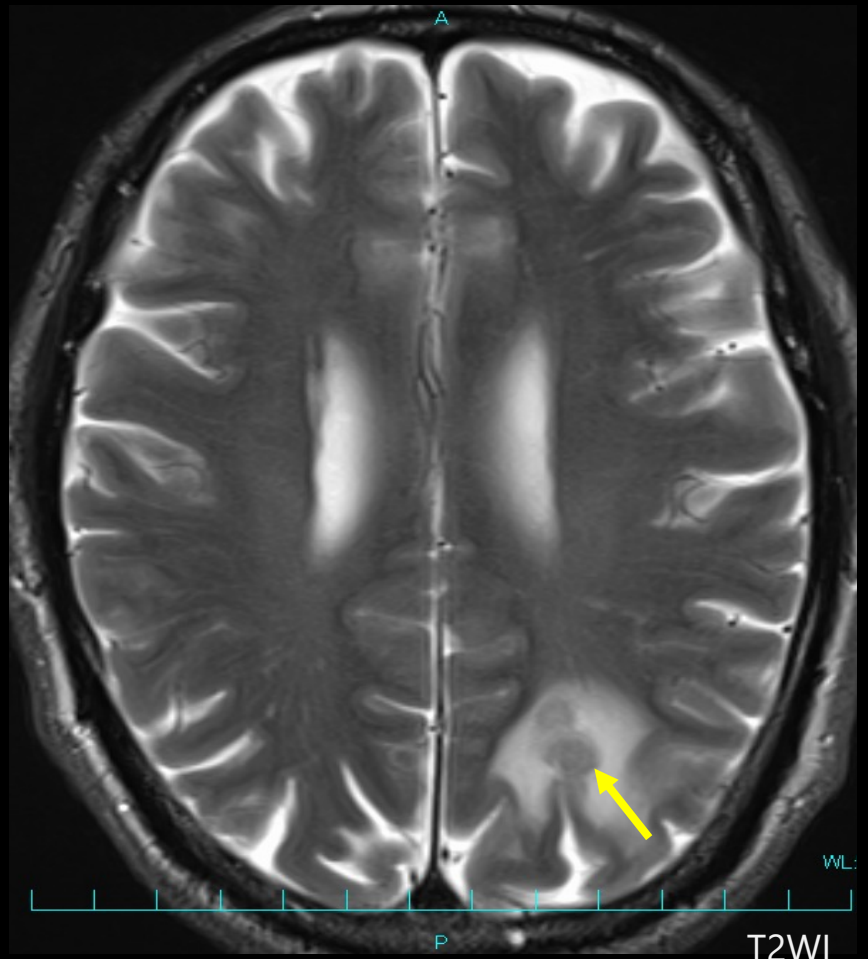


DWI

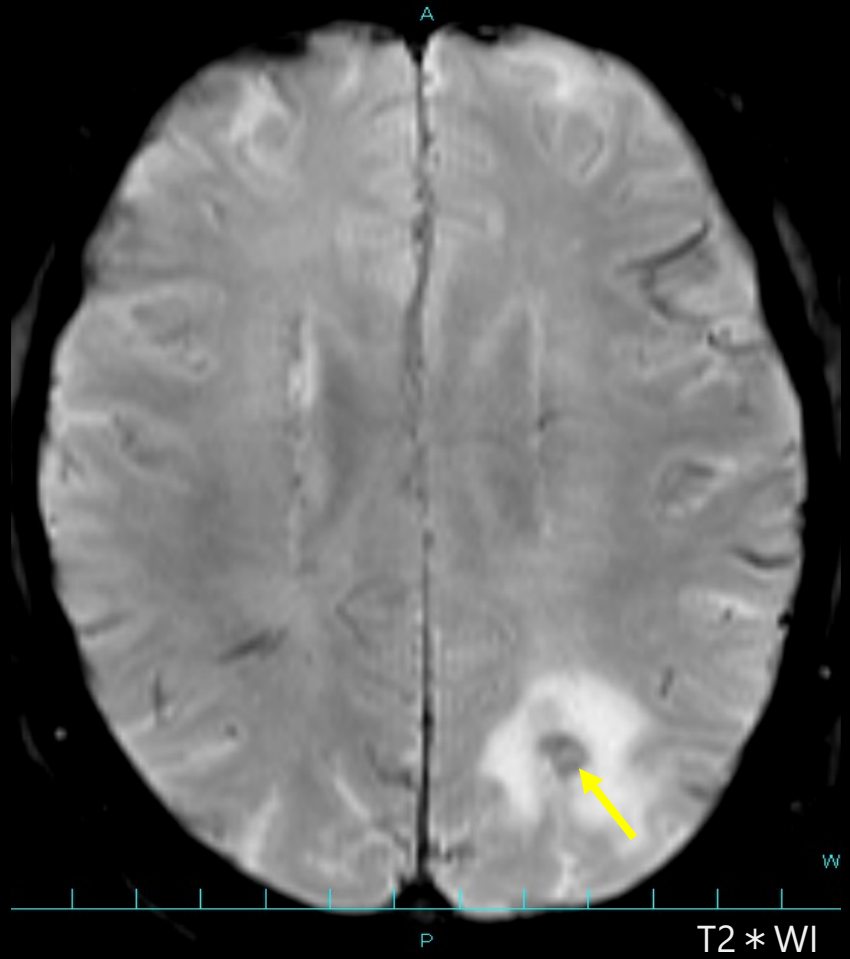


造影T1WI

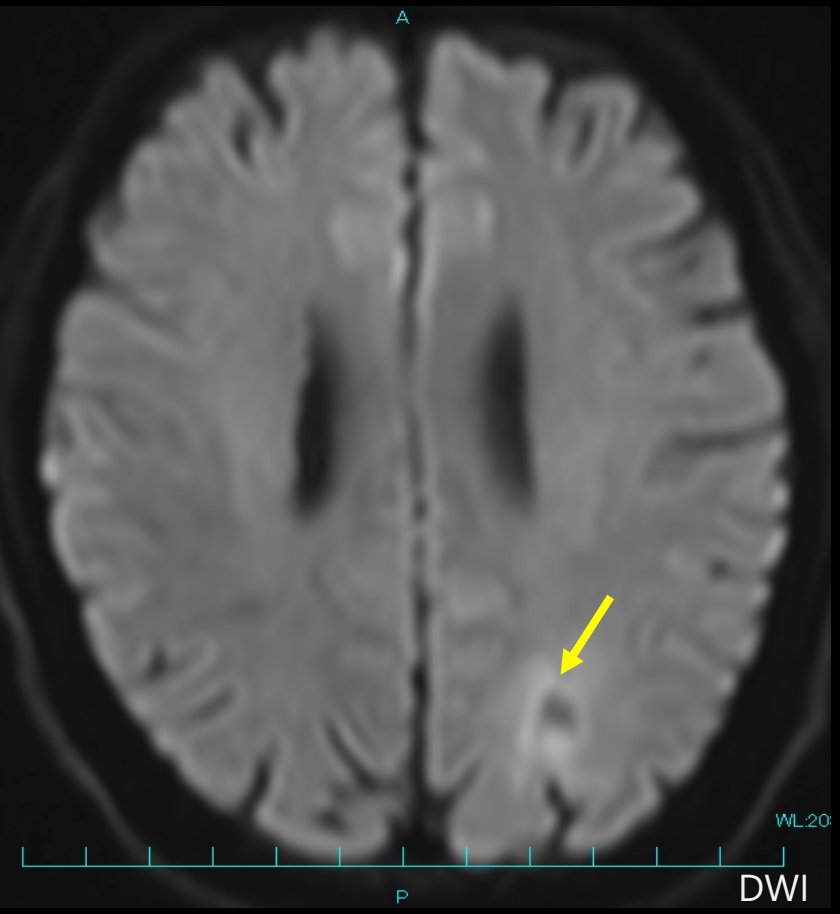

1か月後
FLAIR
FLAIR
T2*WI



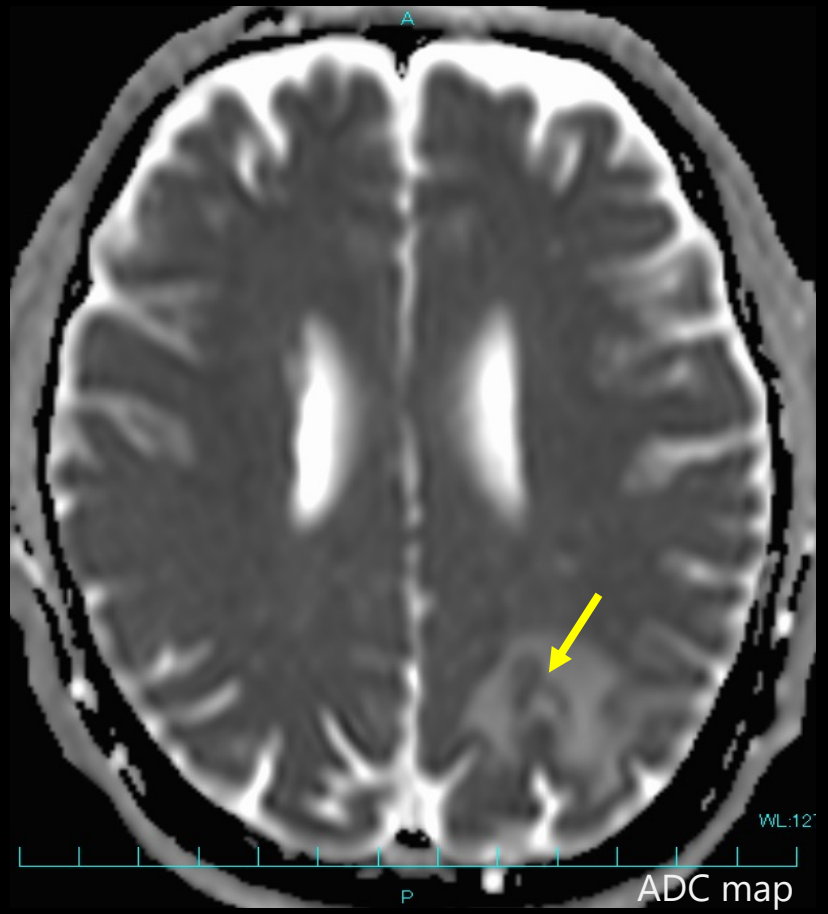
T2WI



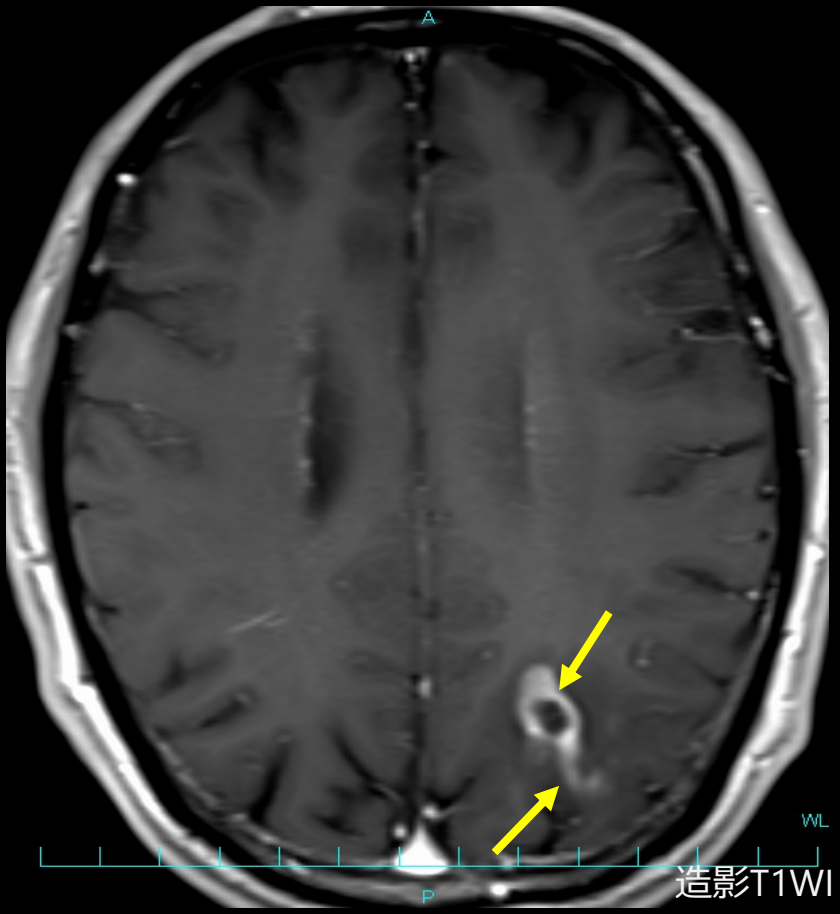
T2＊WI



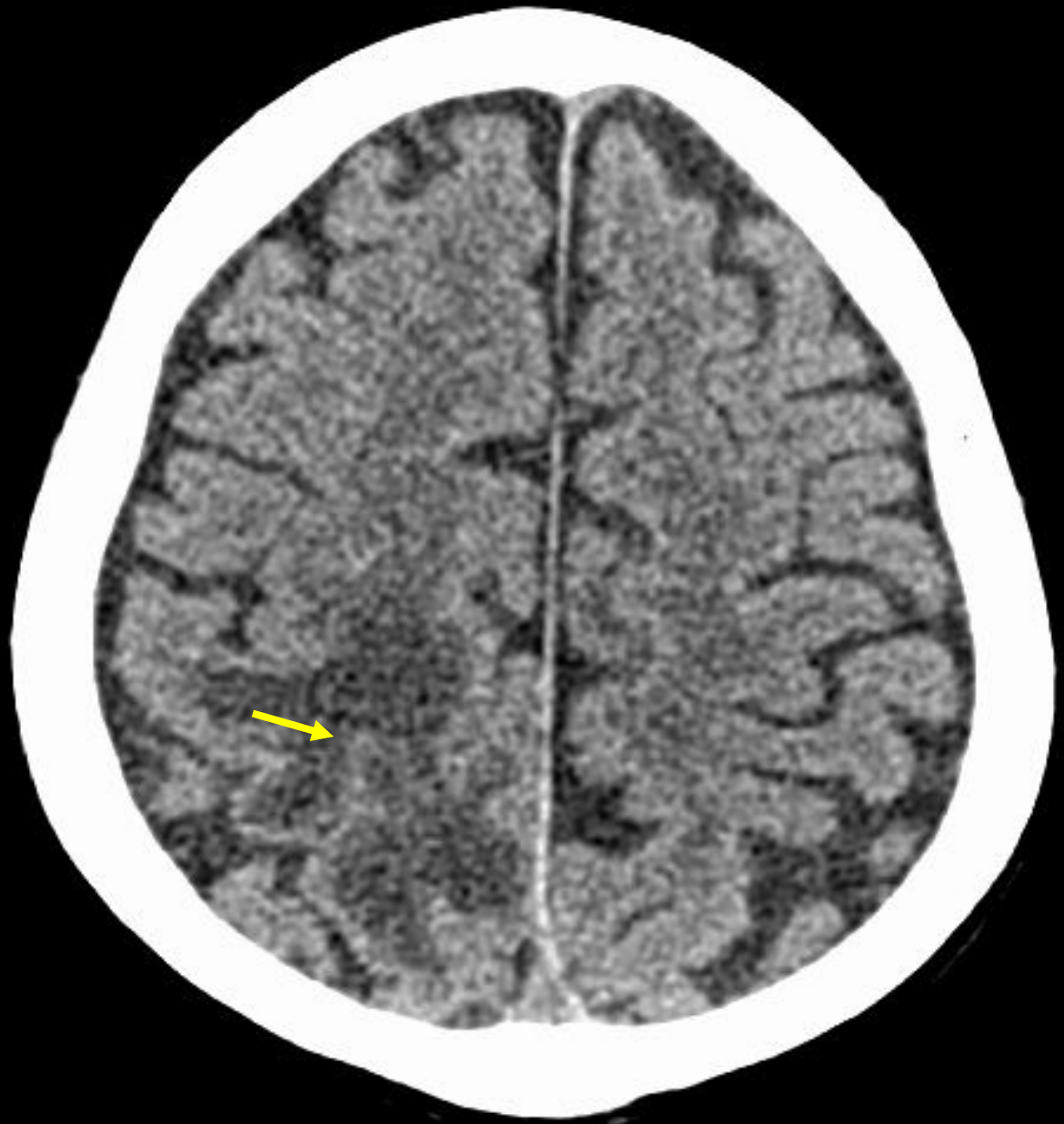
DWI

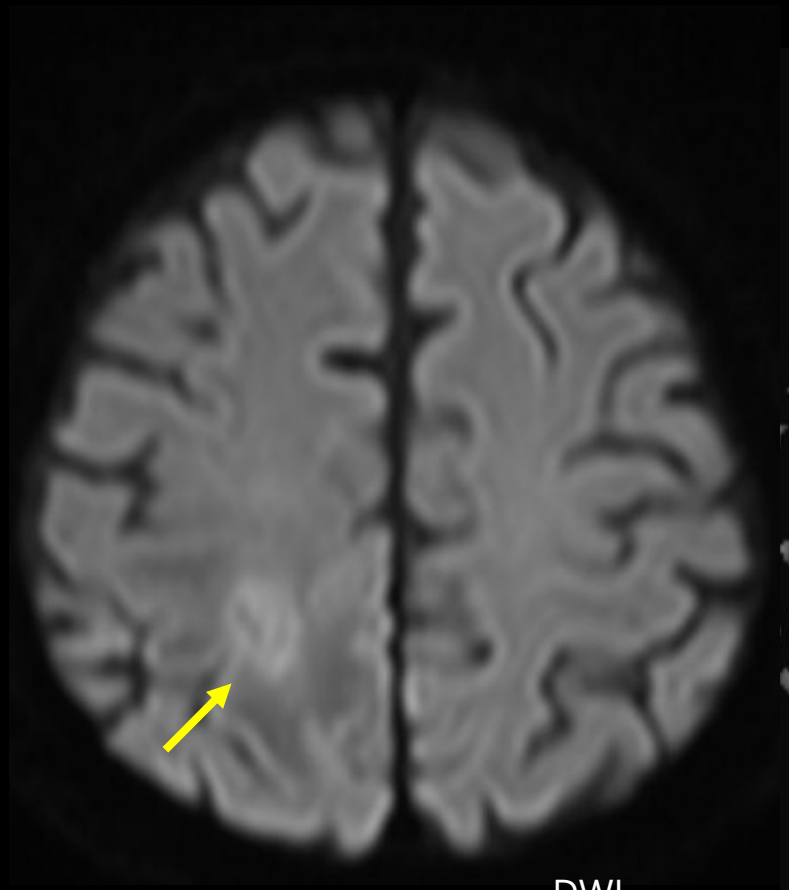


ADC map

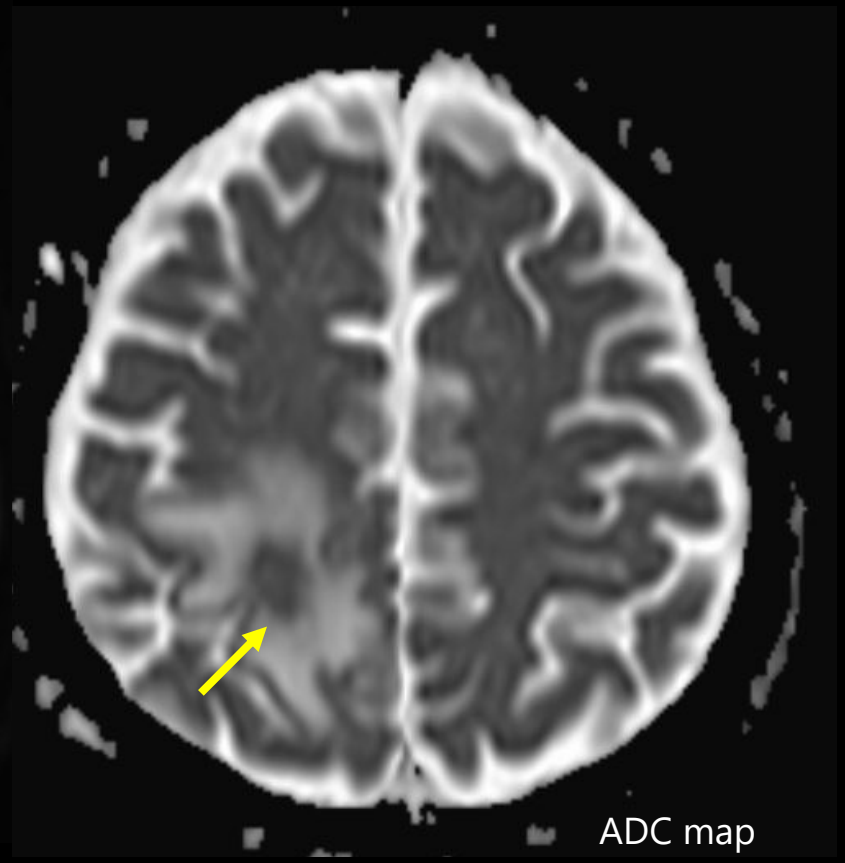


造影T1WI

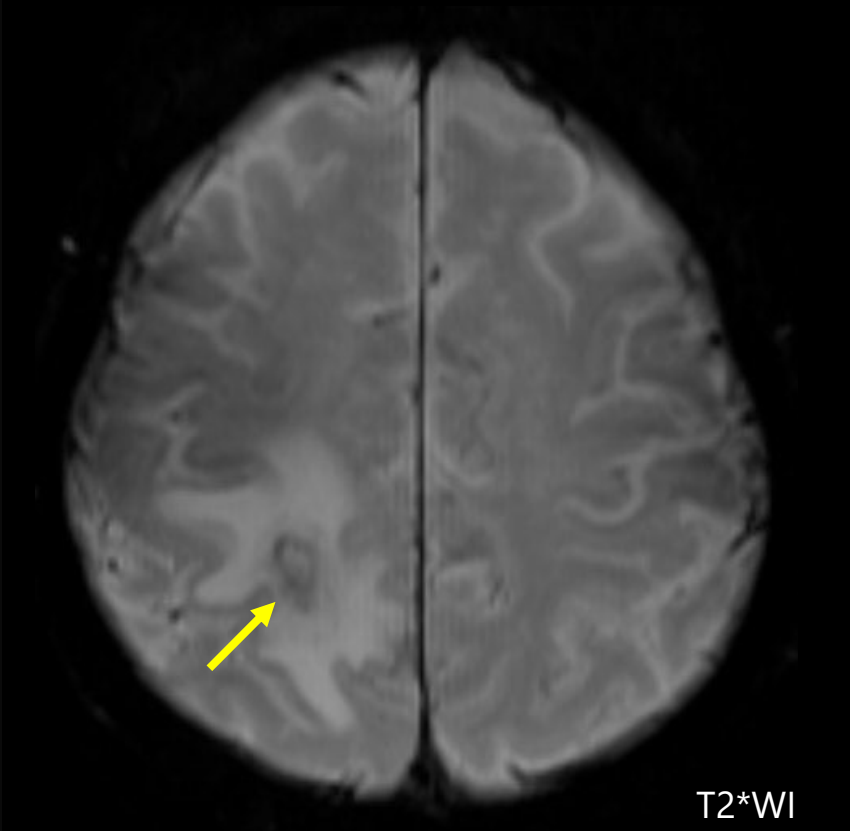




DWI



ADC map



T2*WI