X年6月 当院初診時MRI



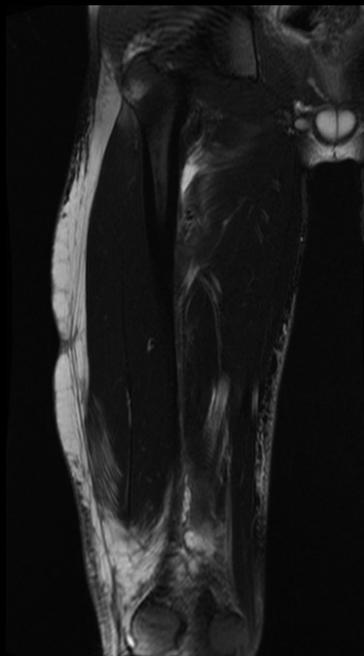

脂肪抑制T2WI cor

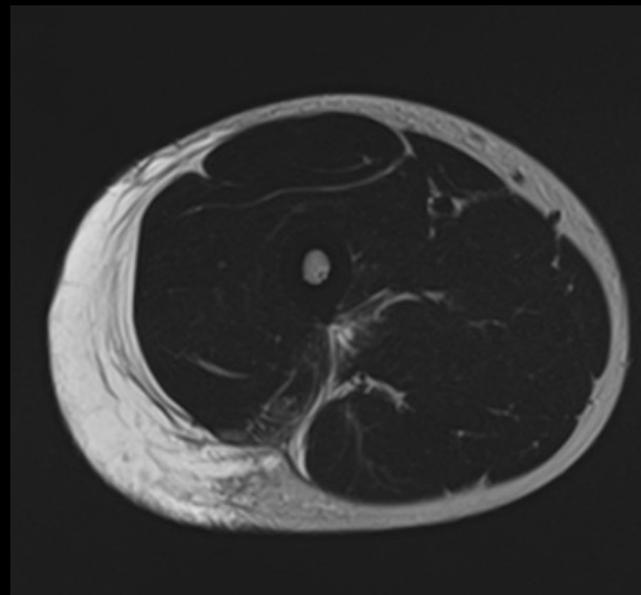

T2WI ax

X年11月 硬化療法後MRI

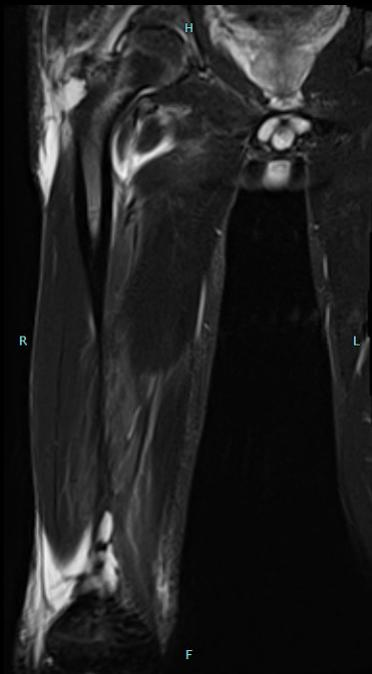

STIR cor

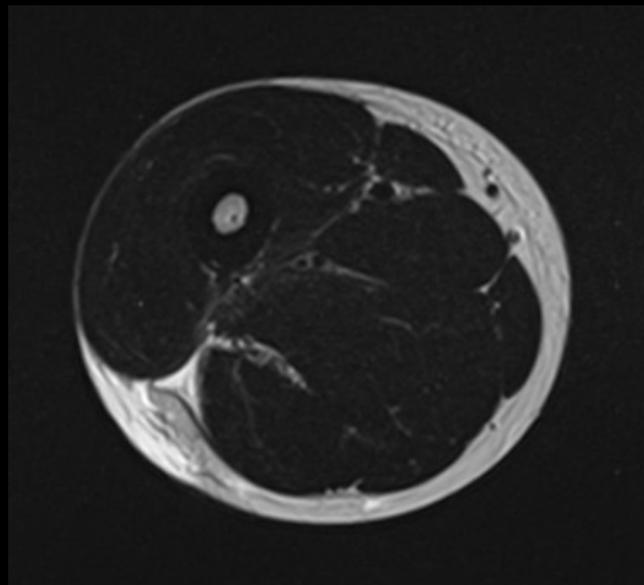

T2WI ax

X +1年4月 疼痛増悪時CT



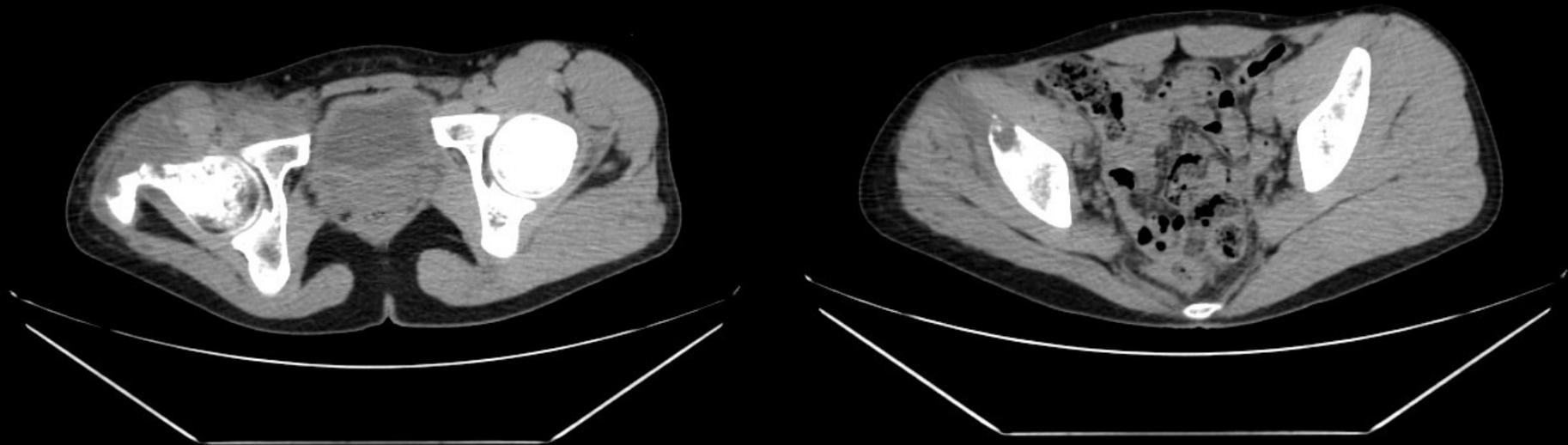

X +1年4月 疼痛増悪時MRI



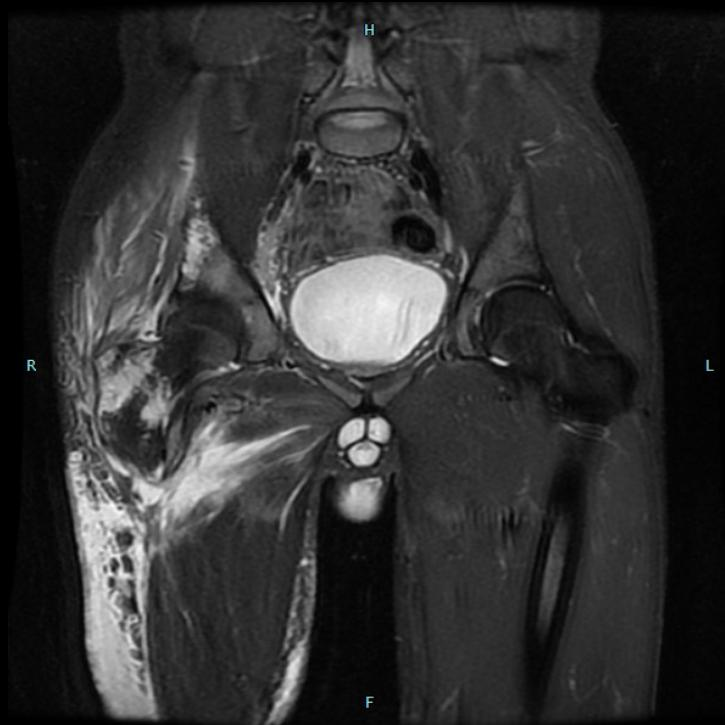

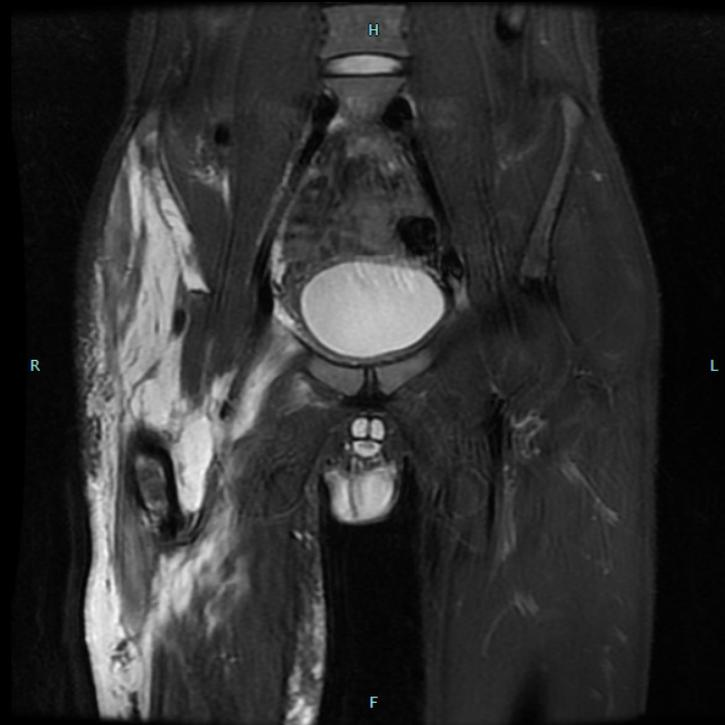

STIR cor



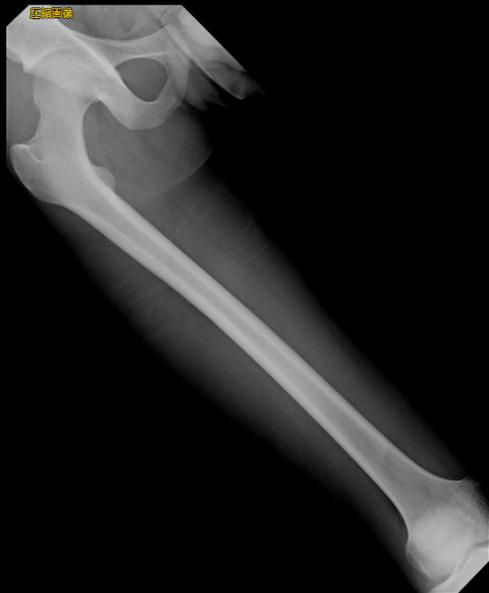

初診時 (X年4月)



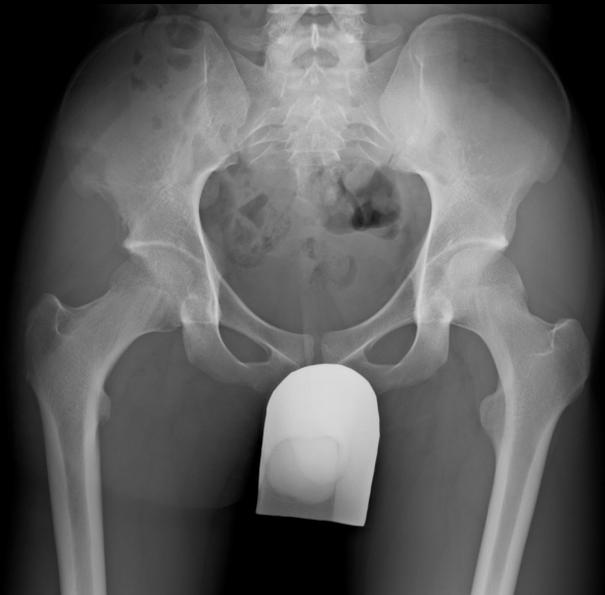

硬化療法後 (X年10月)



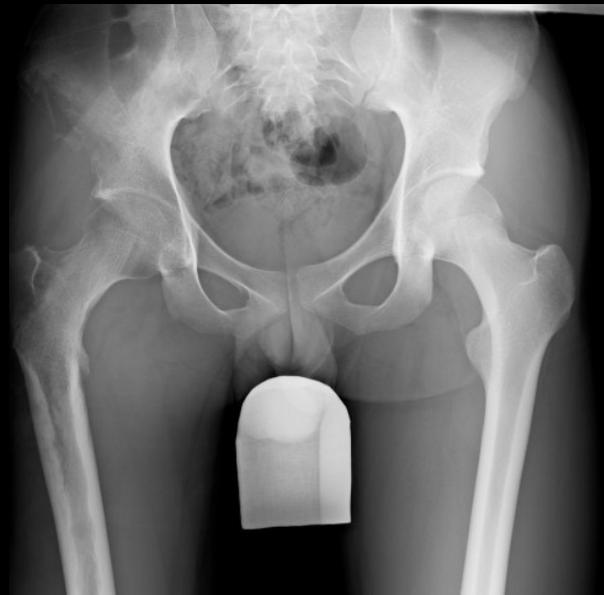

疼痛増悪時 (X+1年5月)