単純



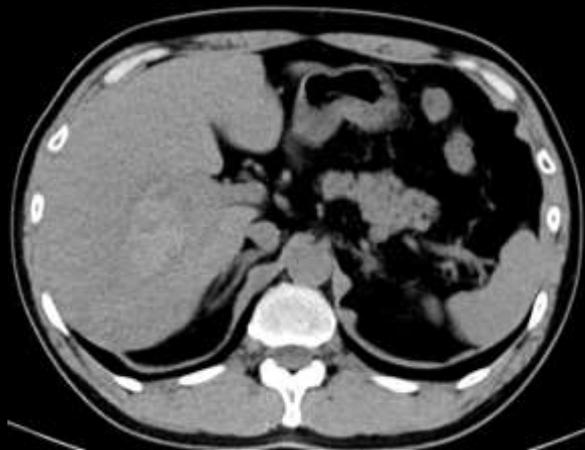

動脈相(MIP再構成5mm)



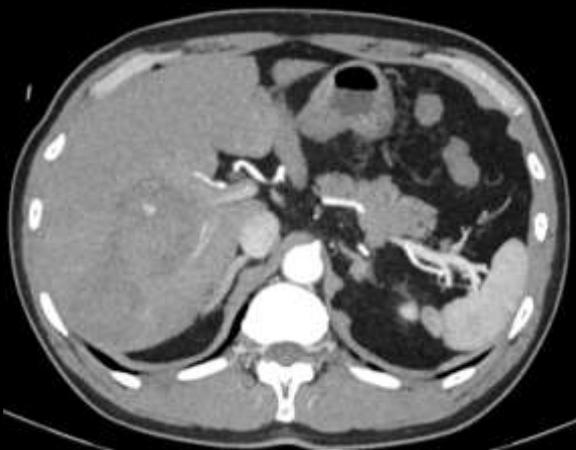

平衡相



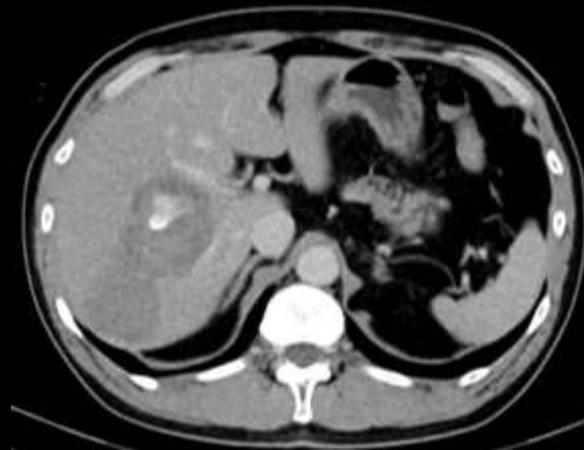

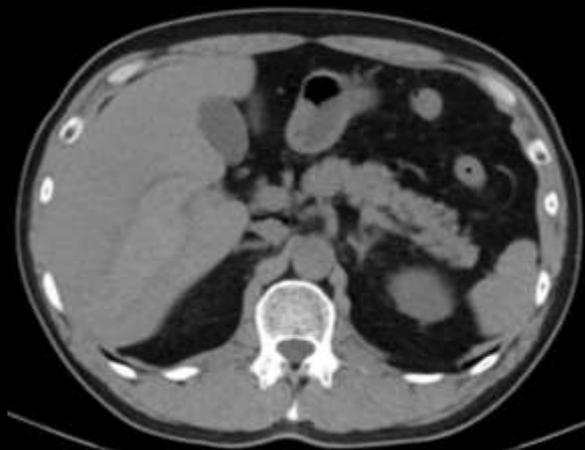

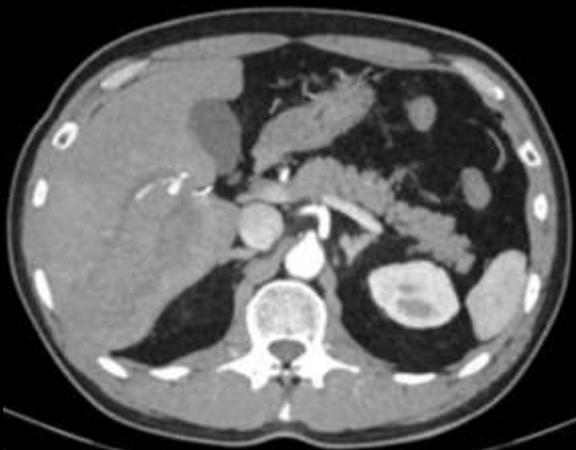

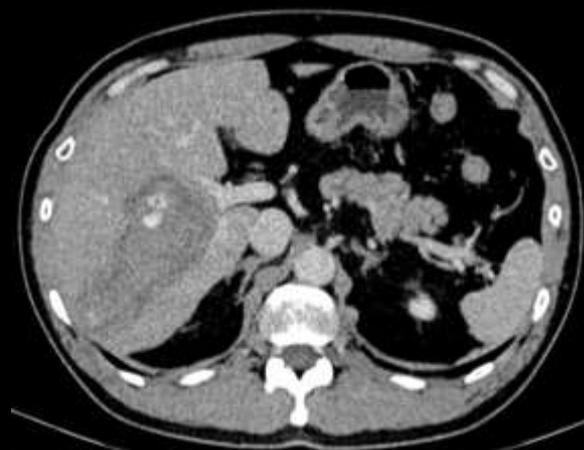

動脈相 冠状断像



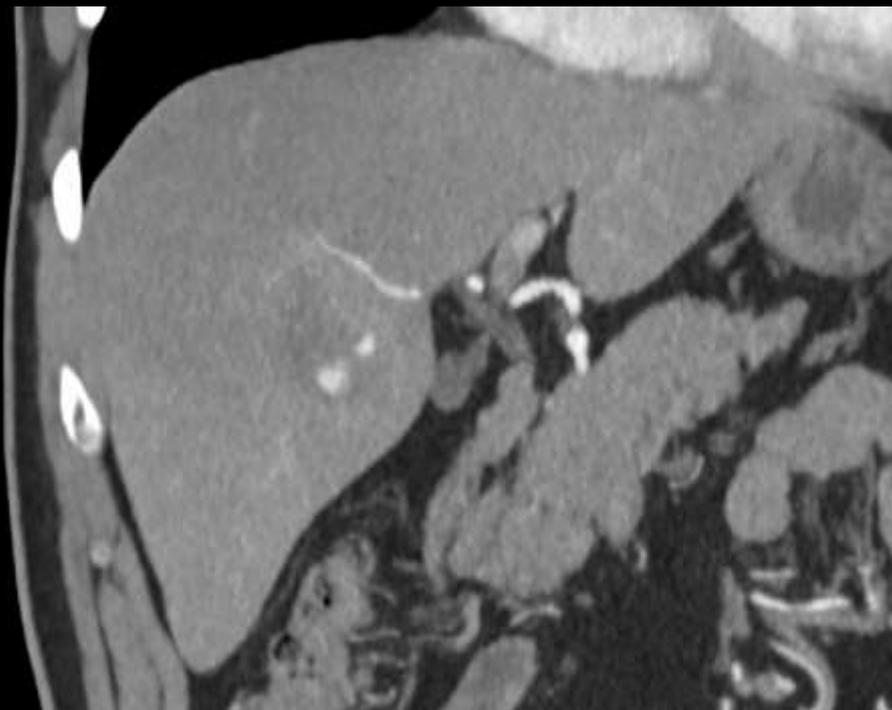

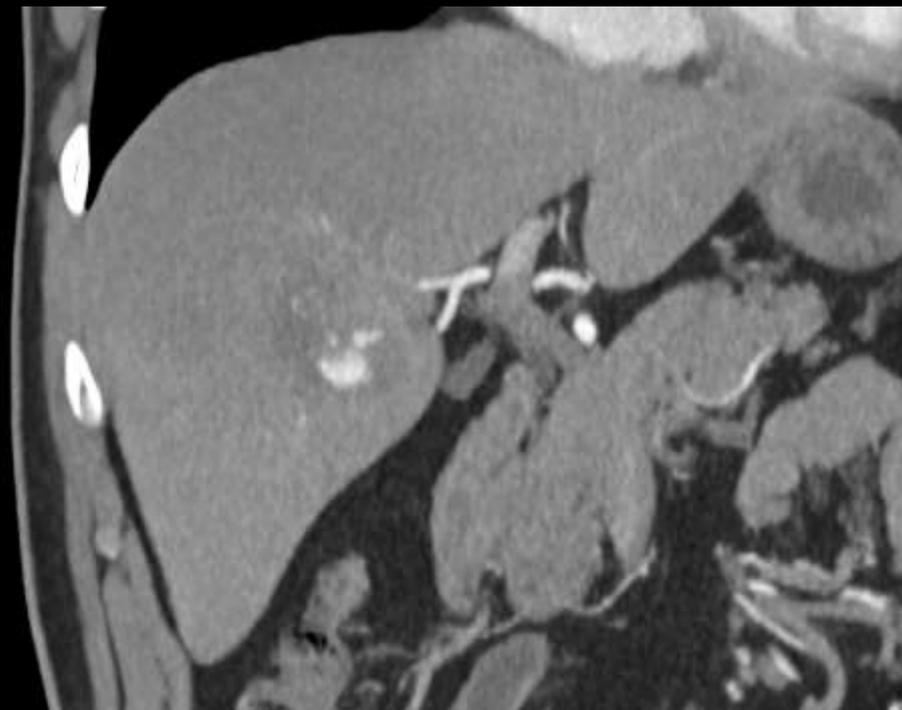

動脈相 3D再構成



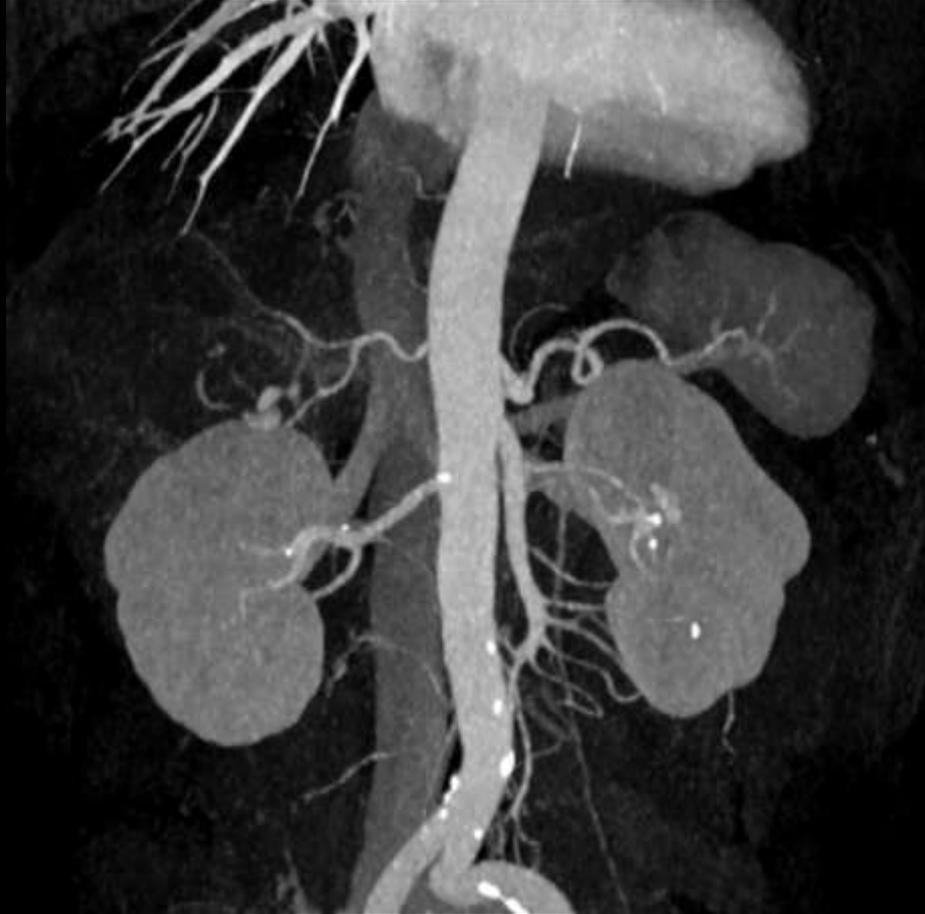

腹部Angio



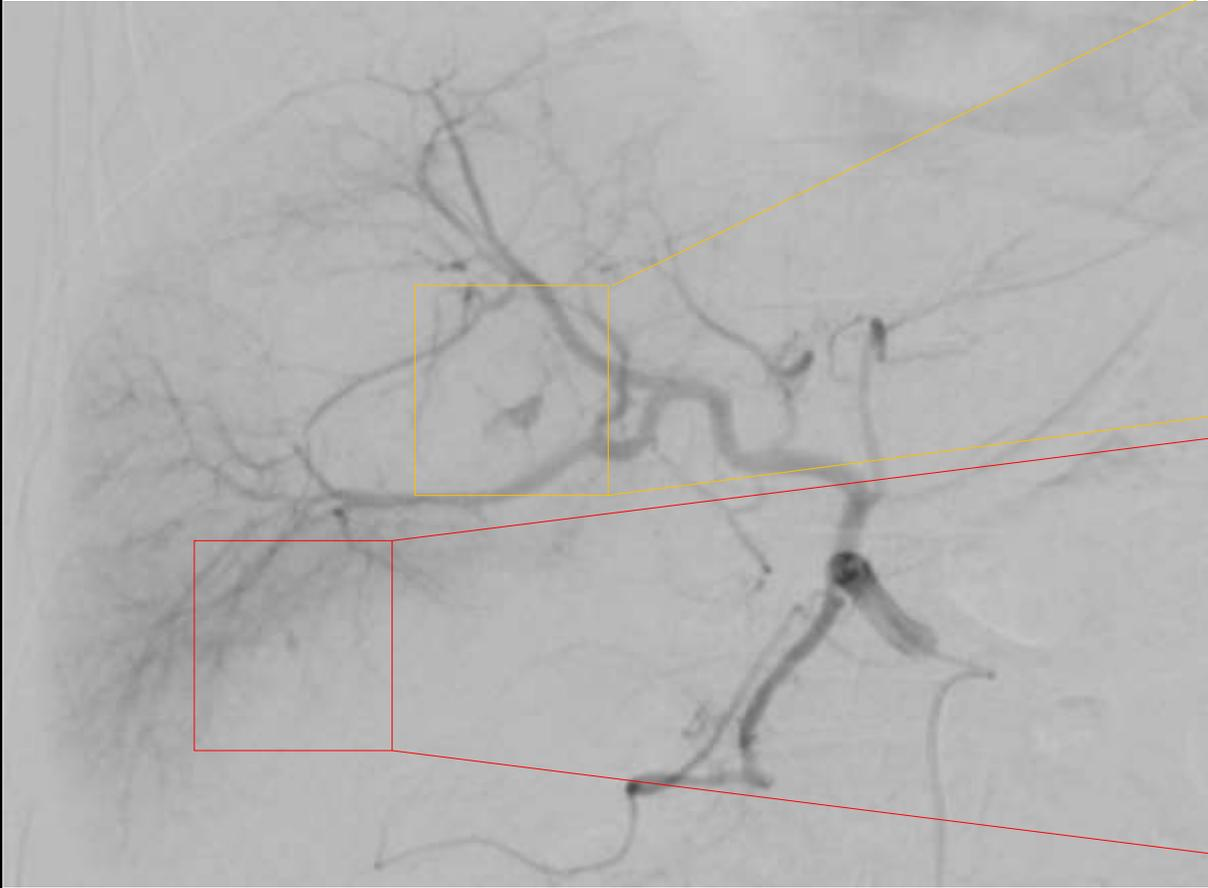

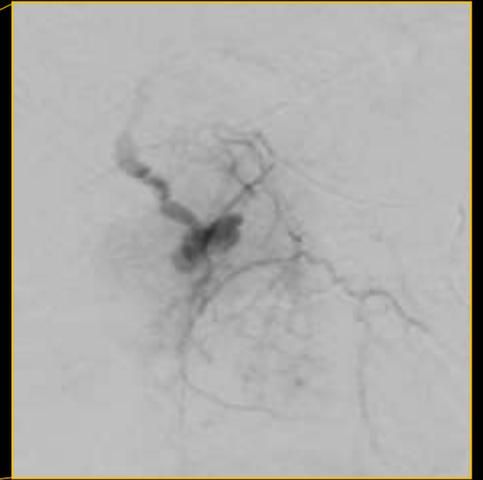

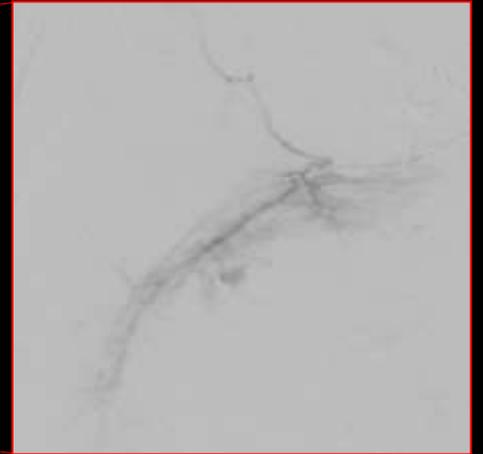

T1WI out of phase



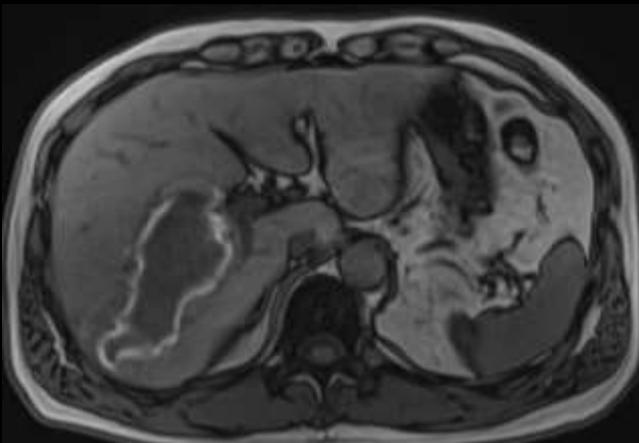

T1WI in phase



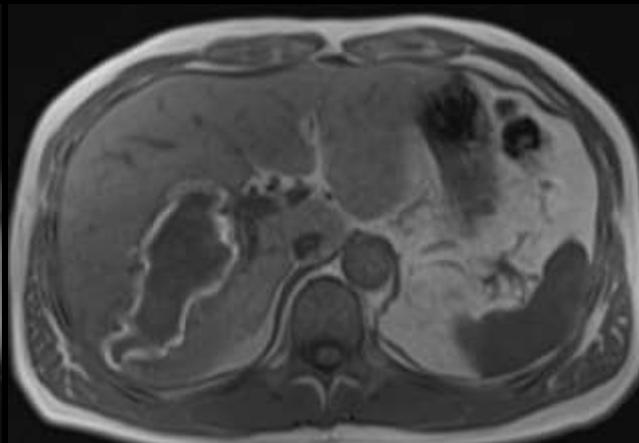

T2WI



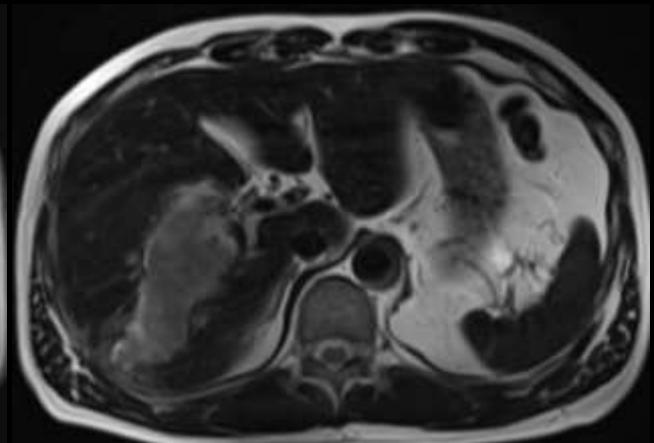

DWI(b=800)



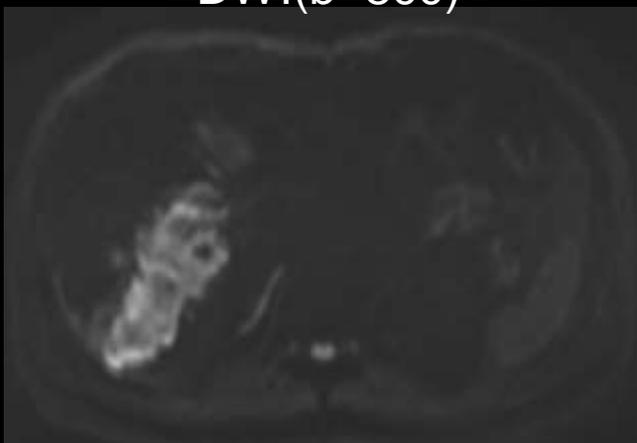

ADC-map



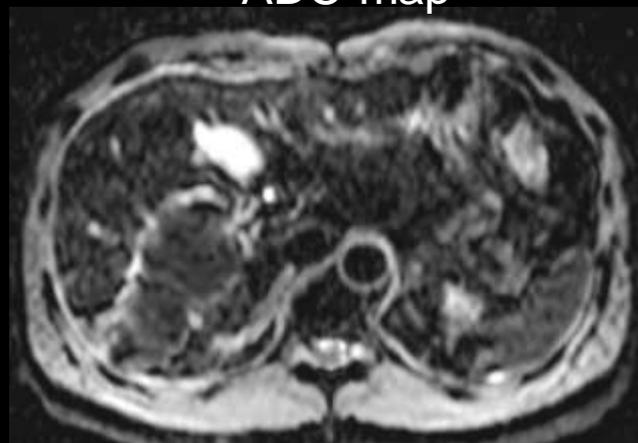

※入院10日目

EOB-MRI(FST1WI)

Pre



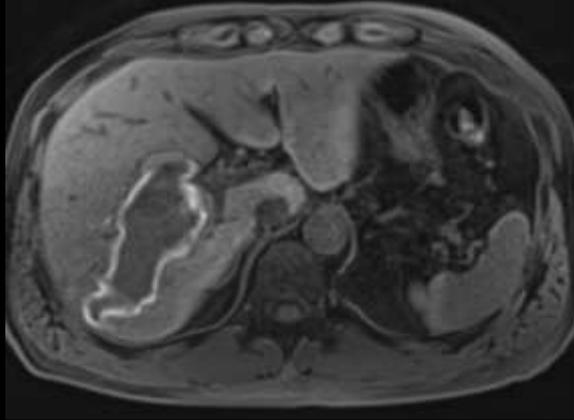

30sce



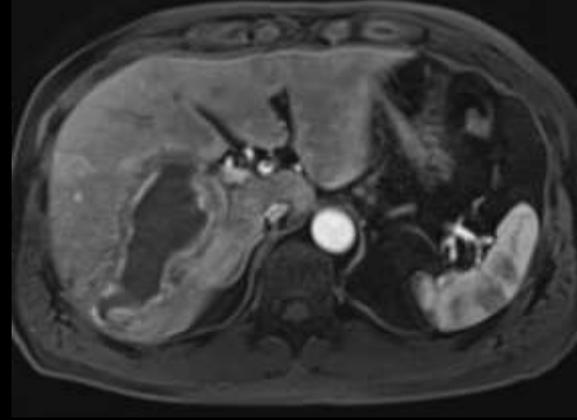

180sec



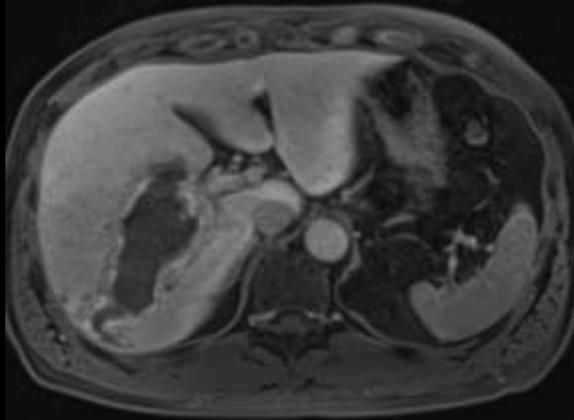

10min



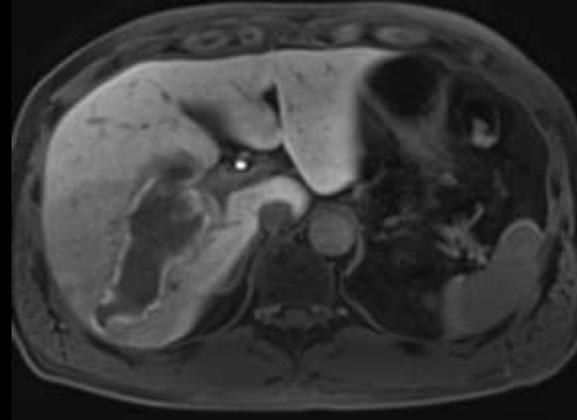

※入院10日目