造影CT画像所見(来院8日後)



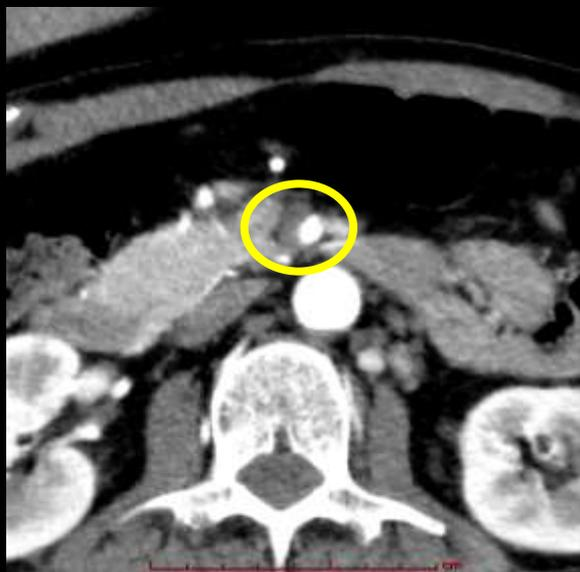

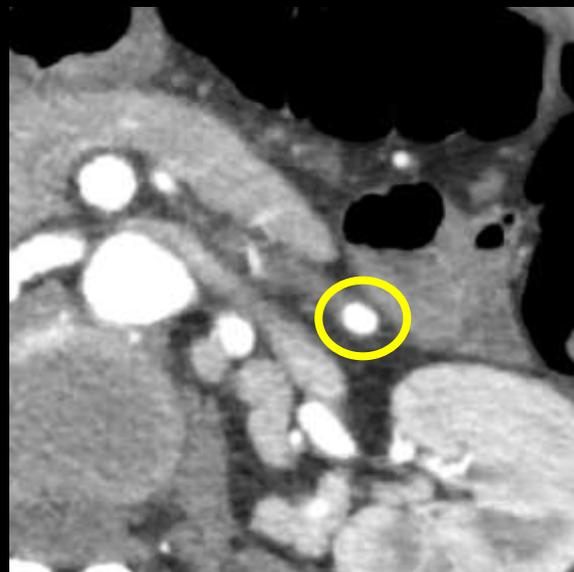

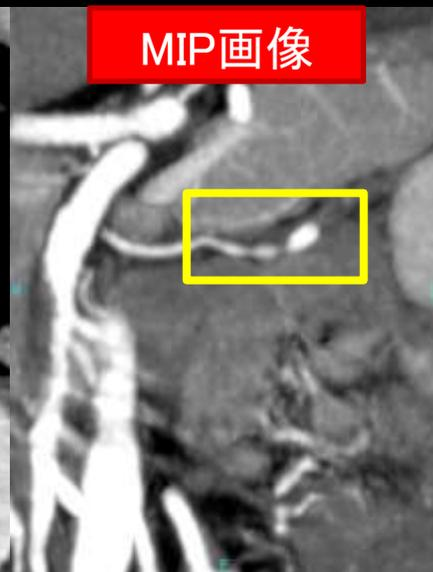

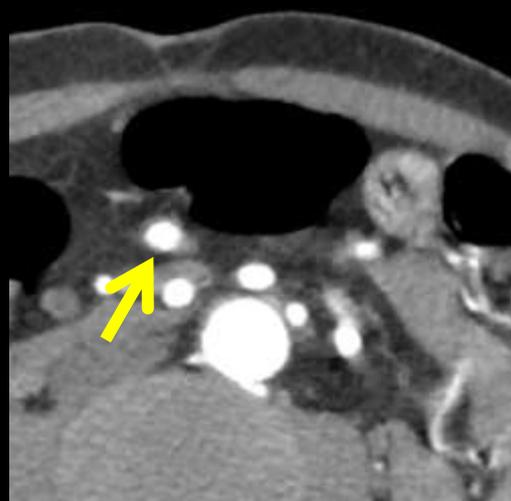

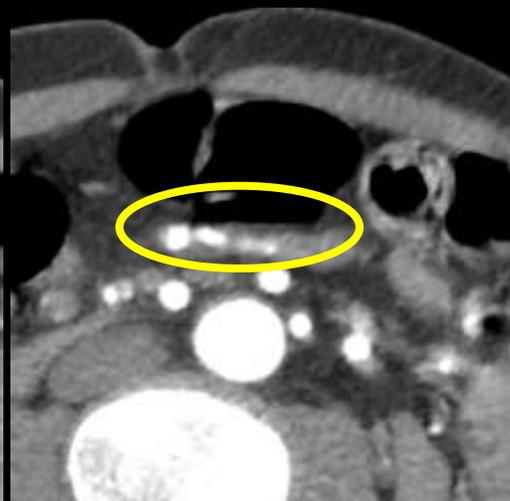

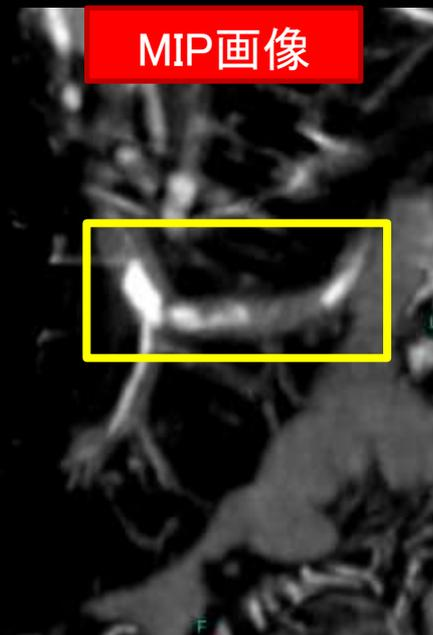

造影CT画像所見(来院8日後)

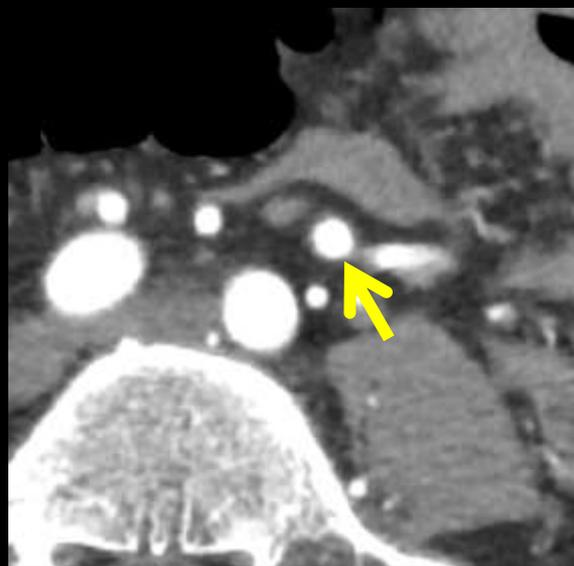

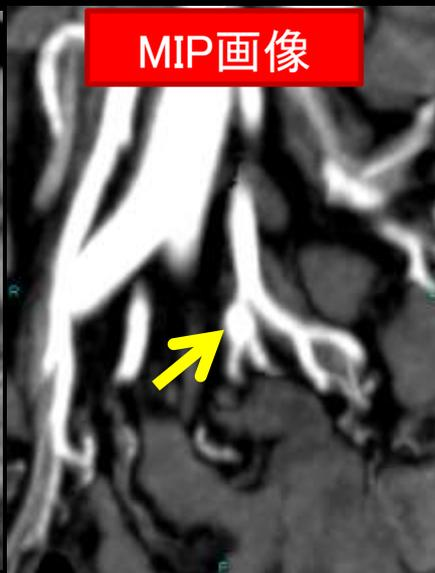

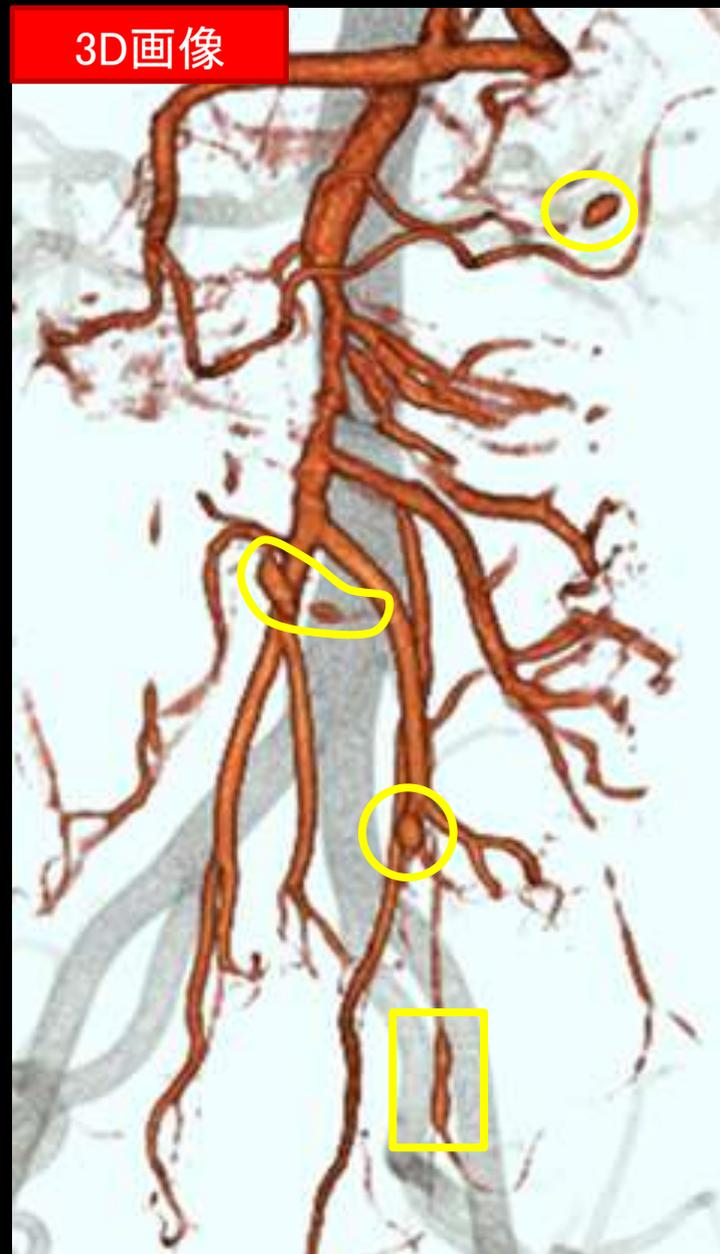

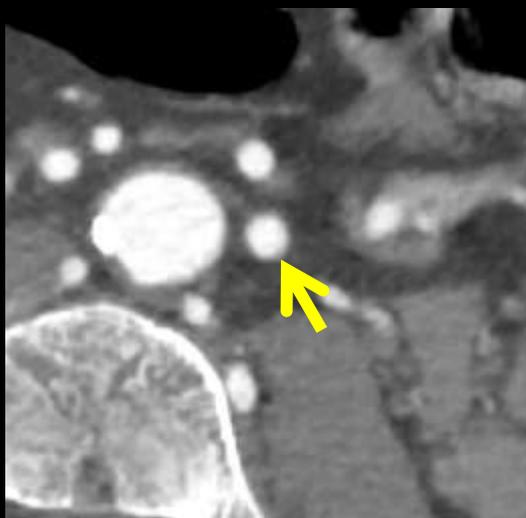

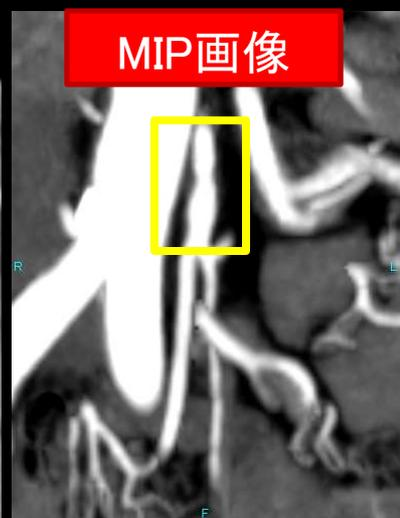

造影CT画像所見(来院8日後)

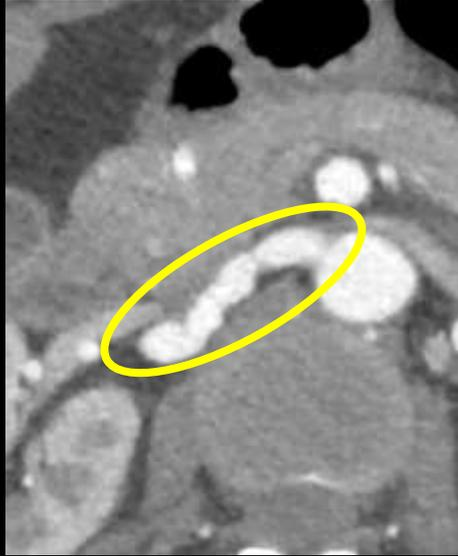

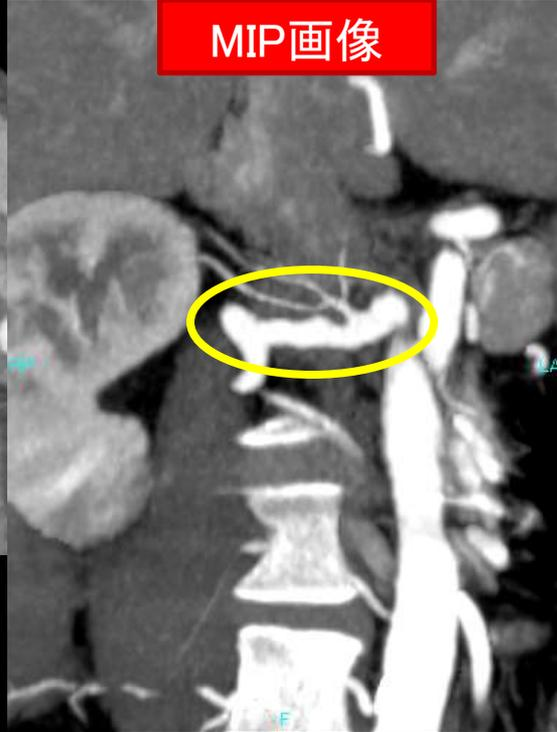

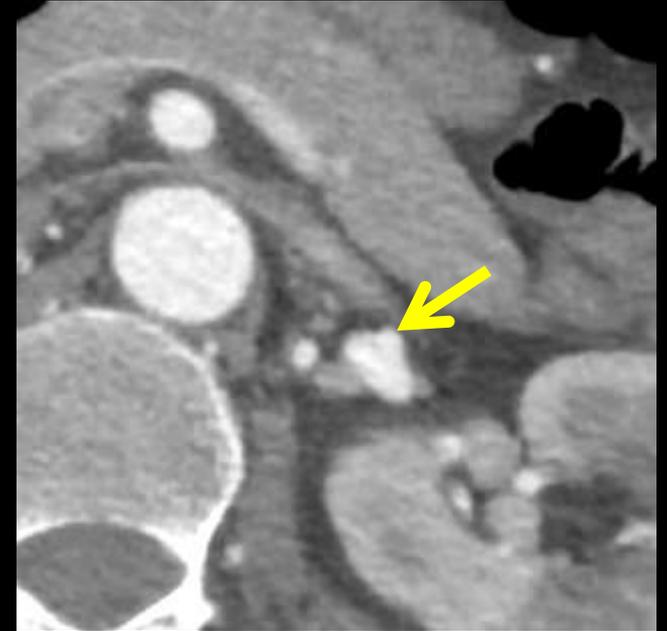

脳血管造影の経過

来院時



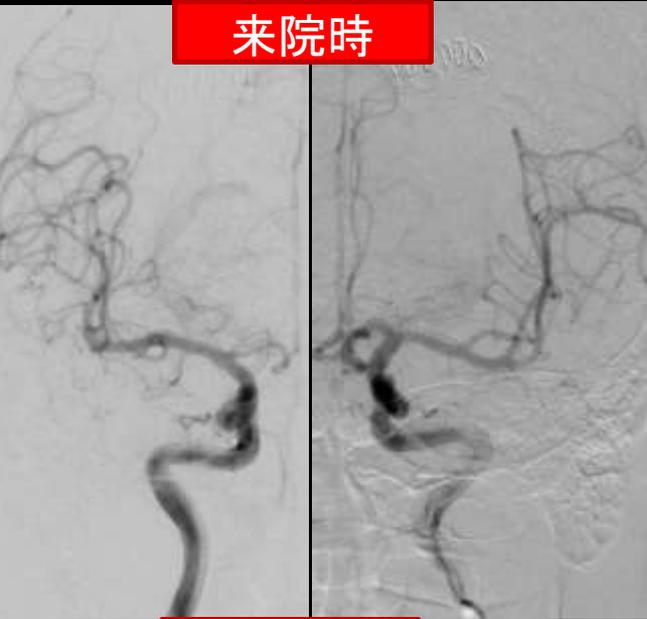

来院8日目 (spasm期)



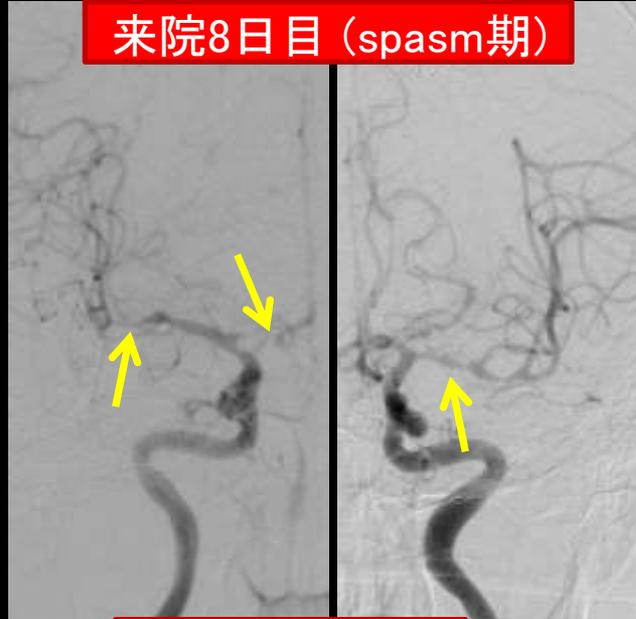

来院22日目



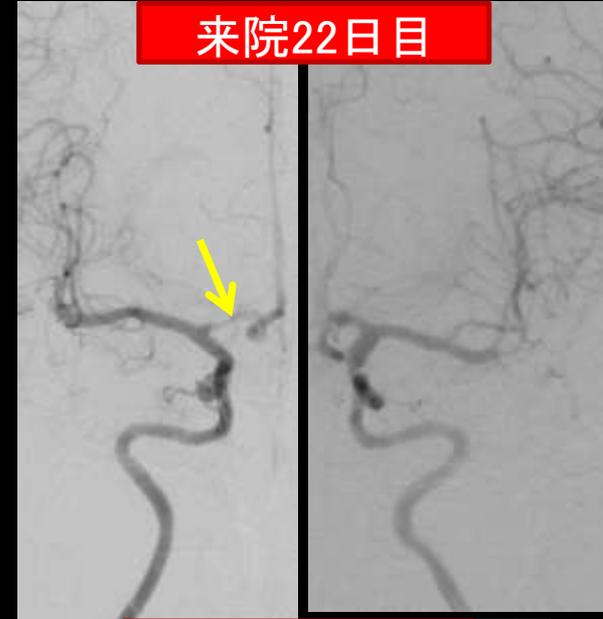

来院時



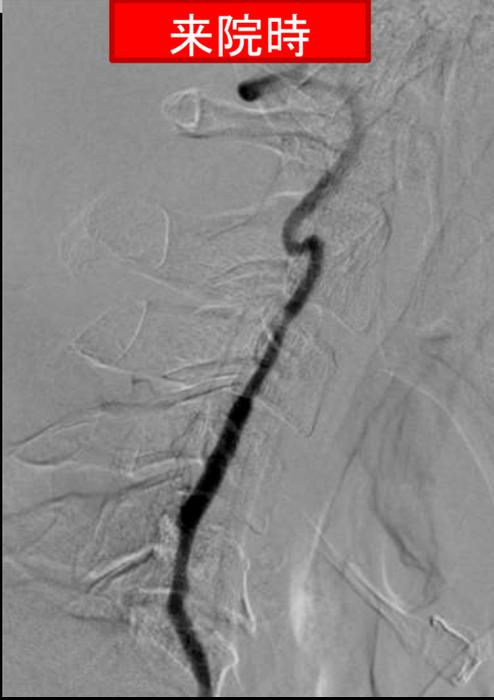

来院8日目



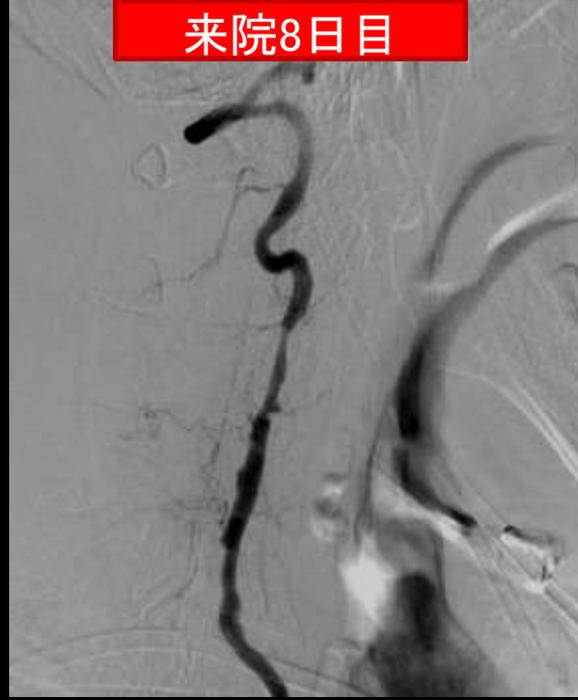

来院22日目



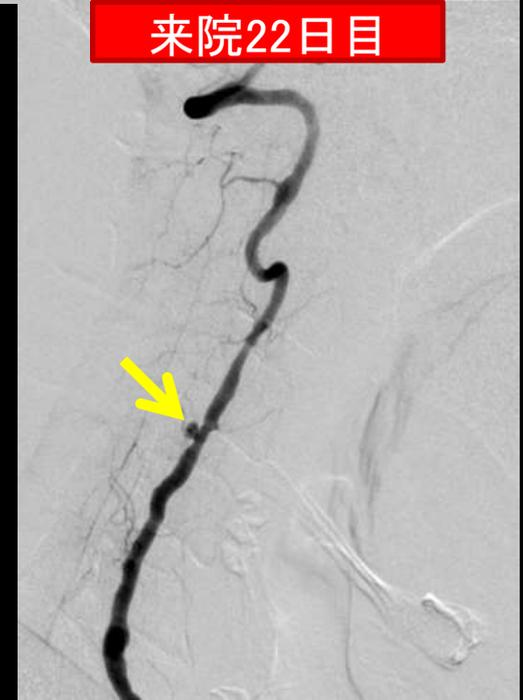

左椎骨動脈の経過



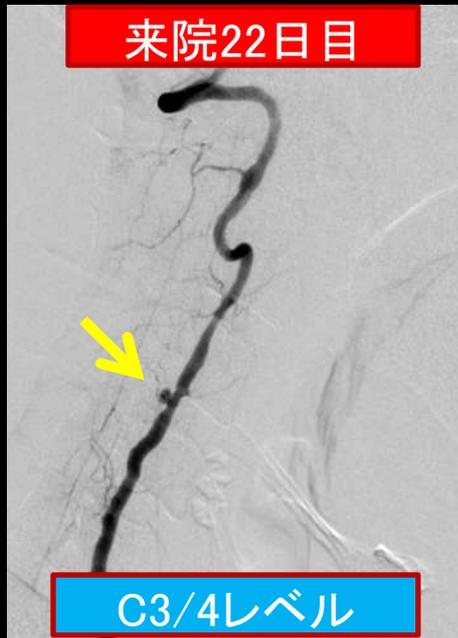

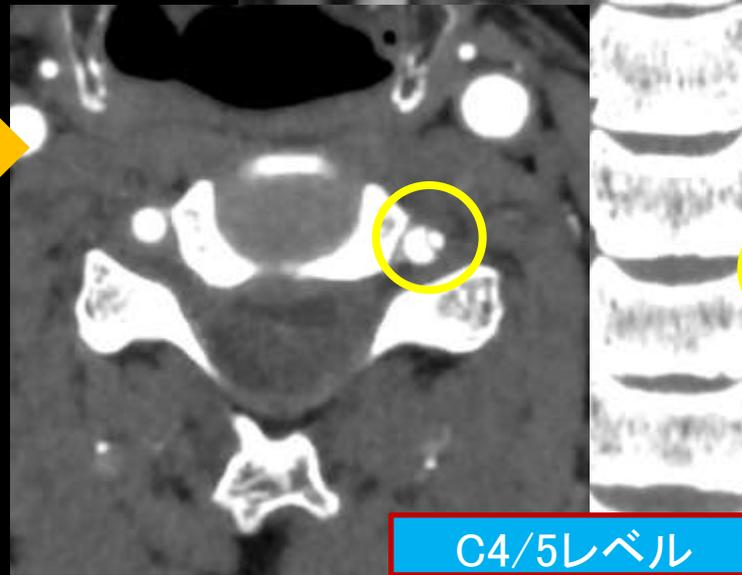

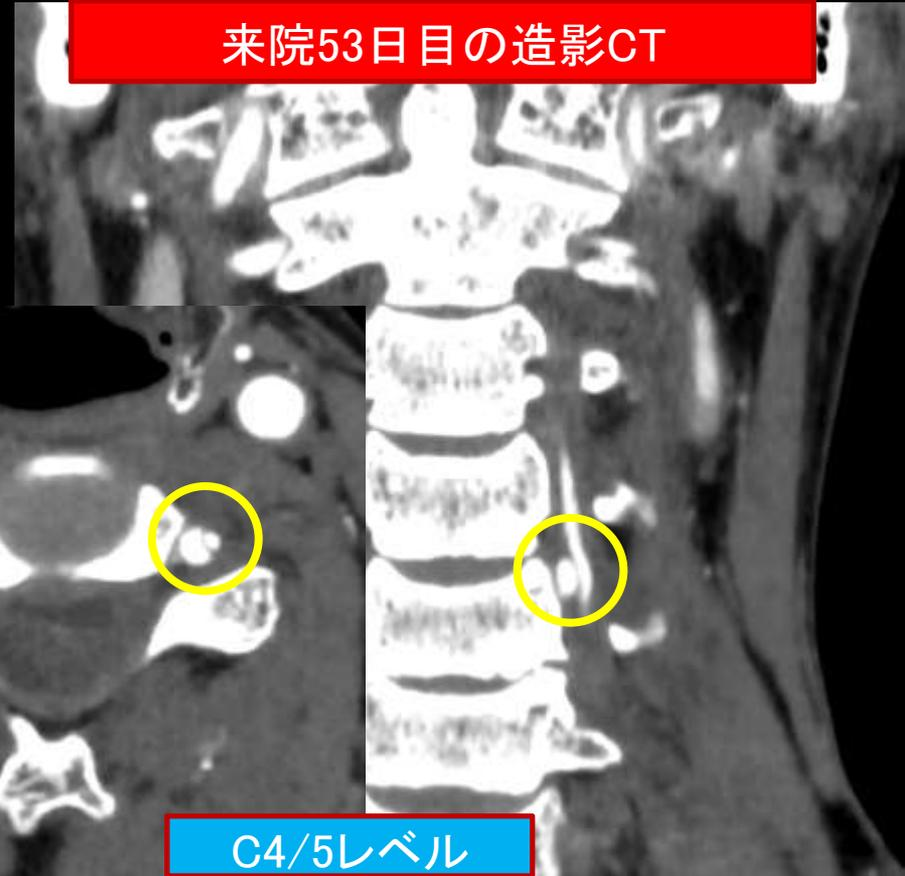

腹部血管の経過 -SMA-



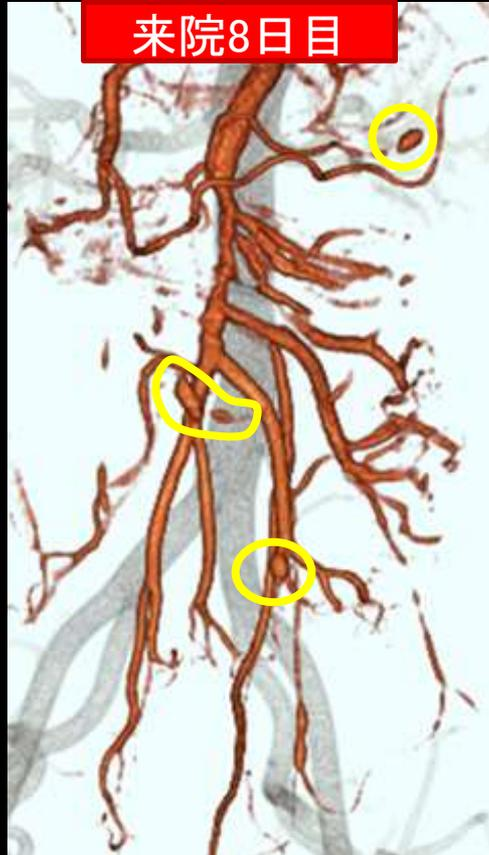

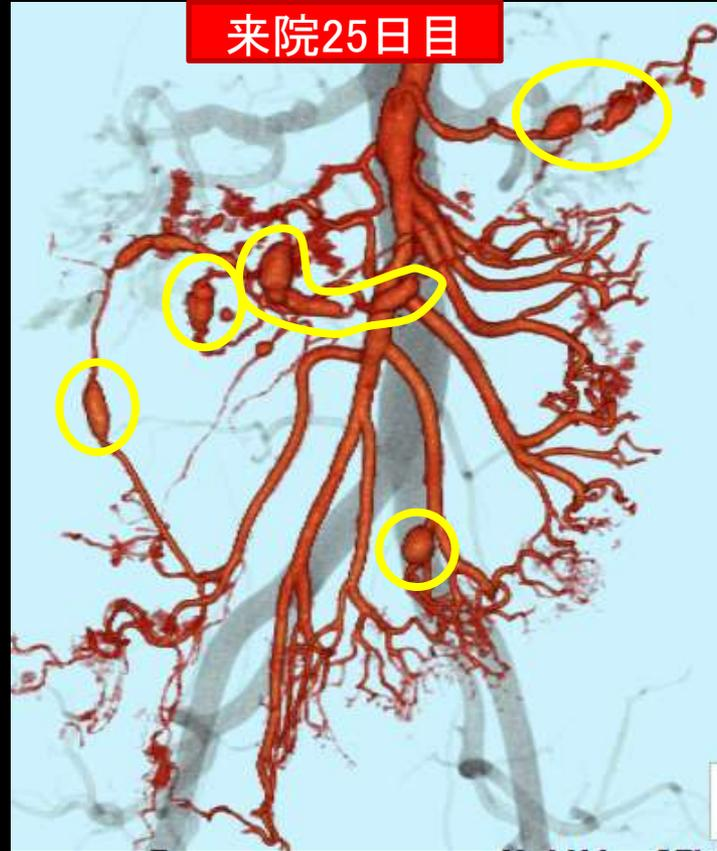

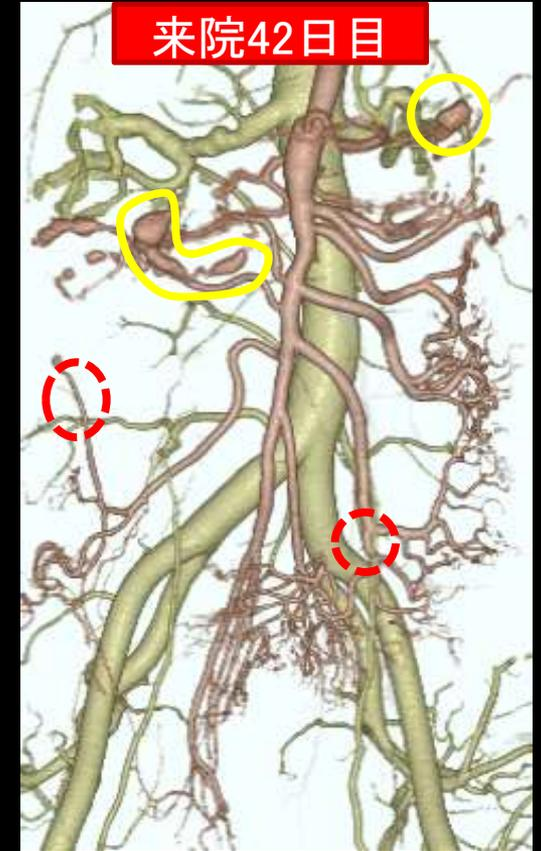

腹部血管の経過 -IMA-

来院8日目

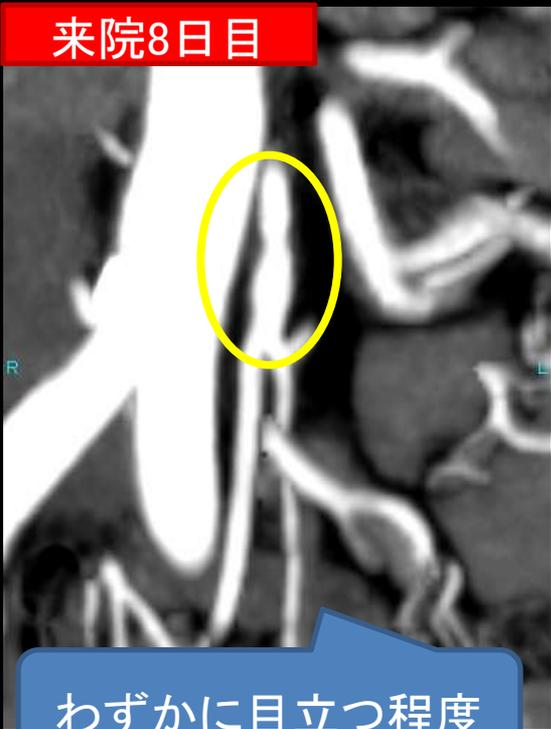

わずかに目立つ程度

来院25日目



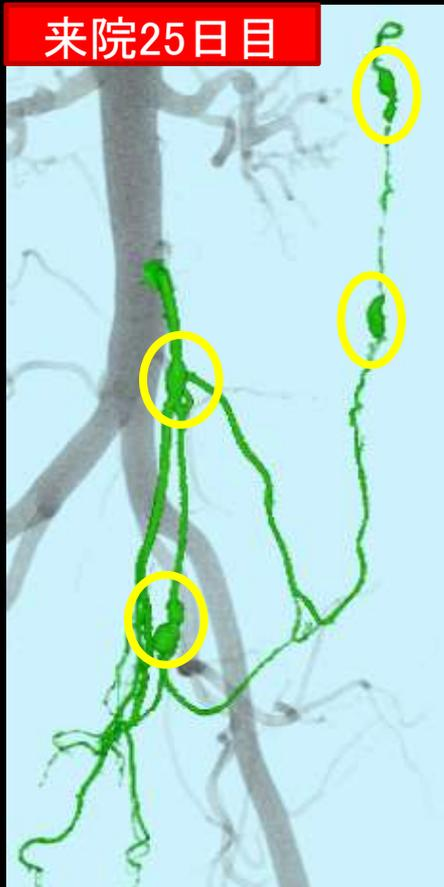

来院42日目



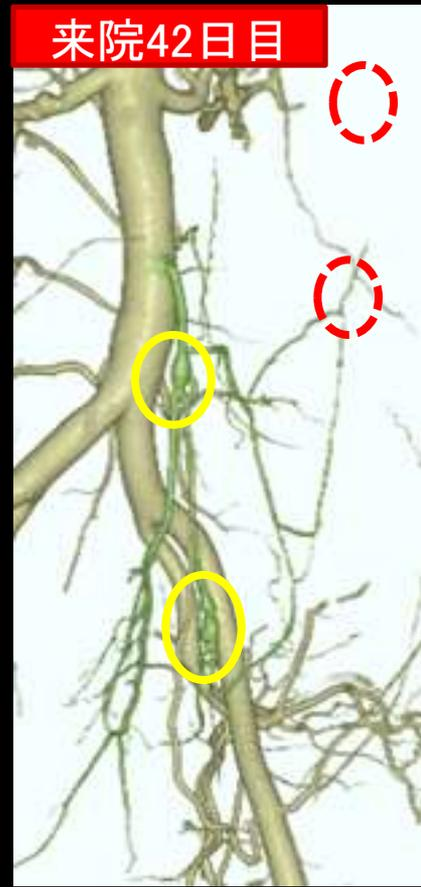

2年後

