經腔超音波

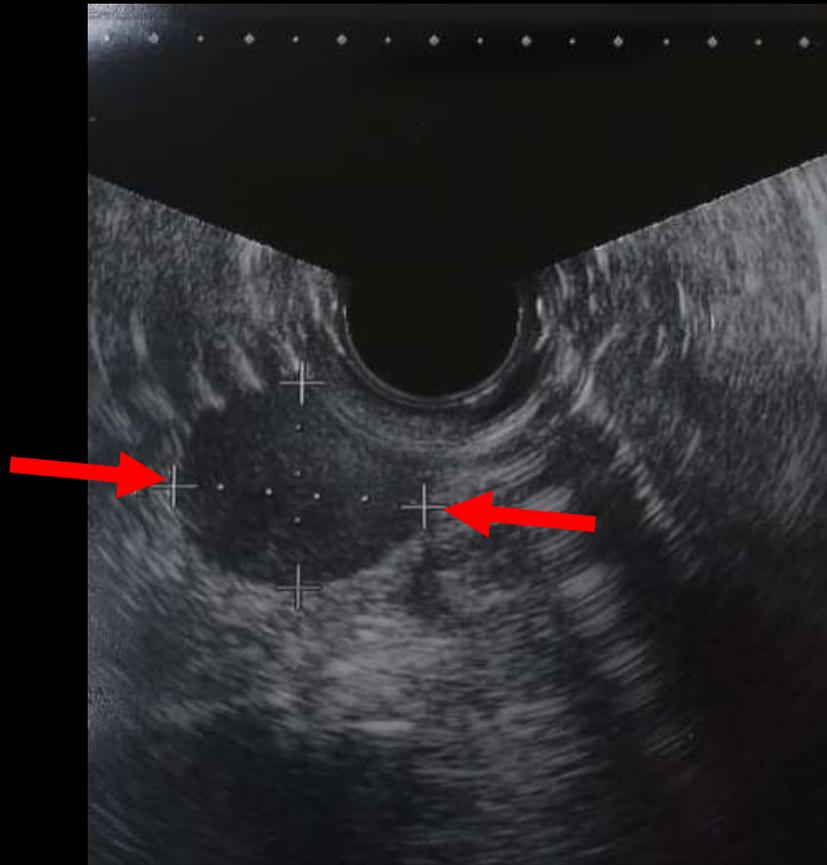

MRI

- T2強調横断像 (Ax T2WI)

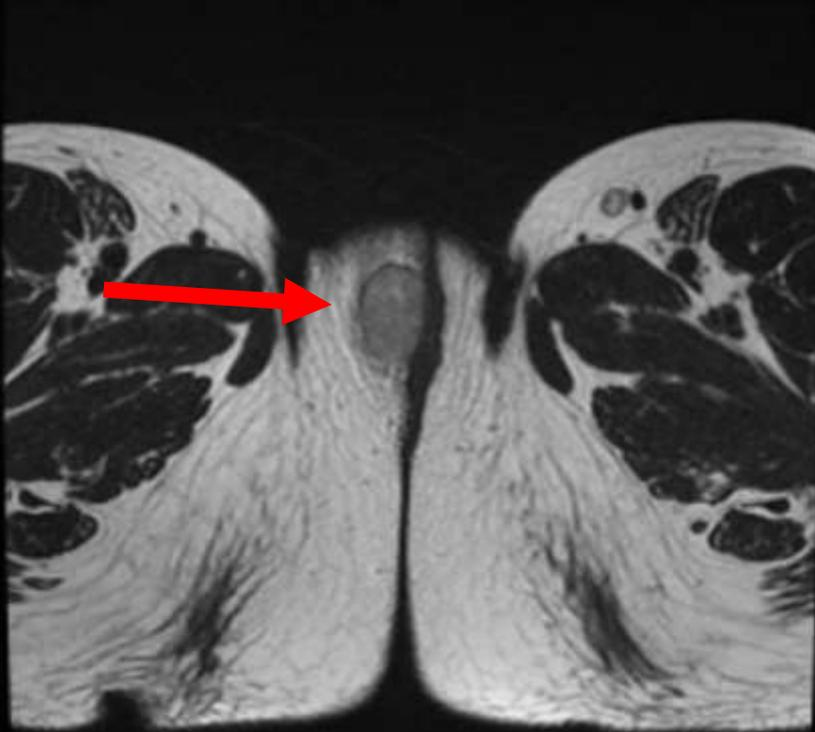

- T2強調冠状断像 (Cor T2WI)



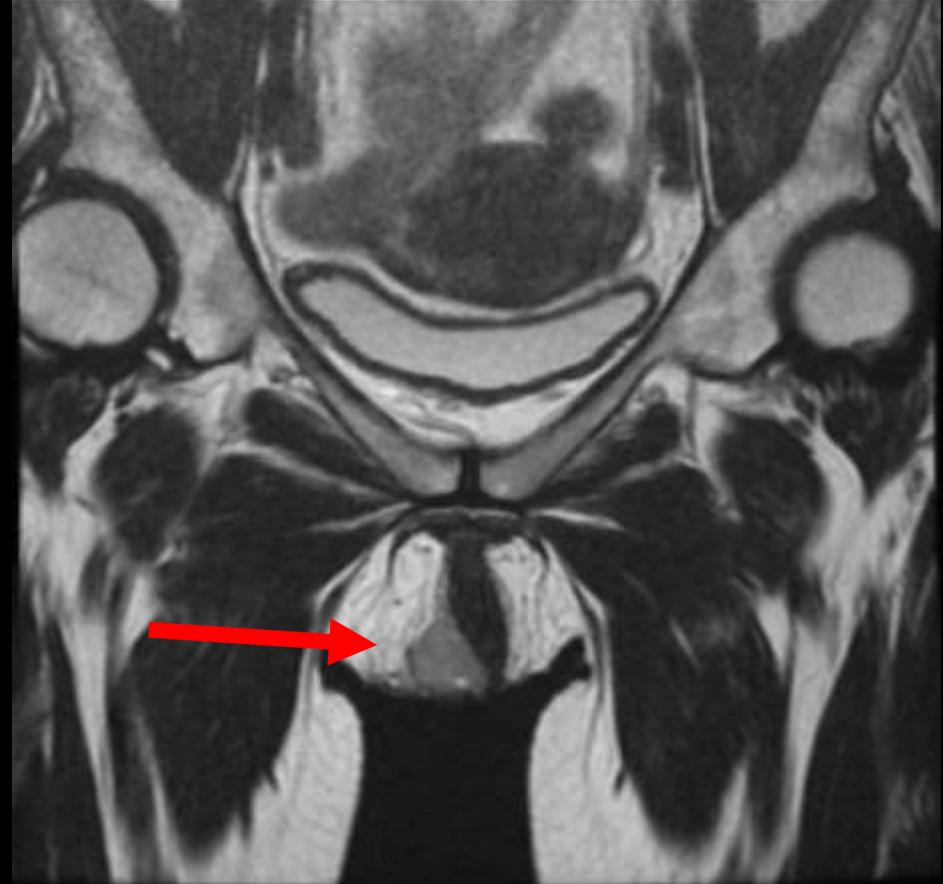

MRI

- 拡散強調像 ($b=1000 \text{ s/mm}^2$) (DWI)
- ADC計算画像 (ADC map)



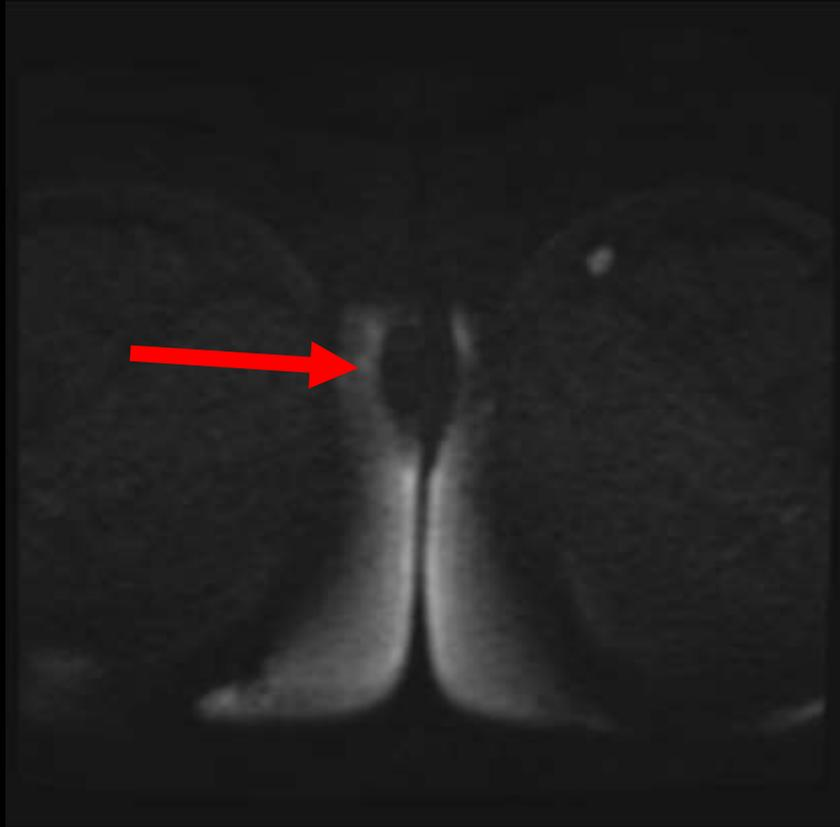

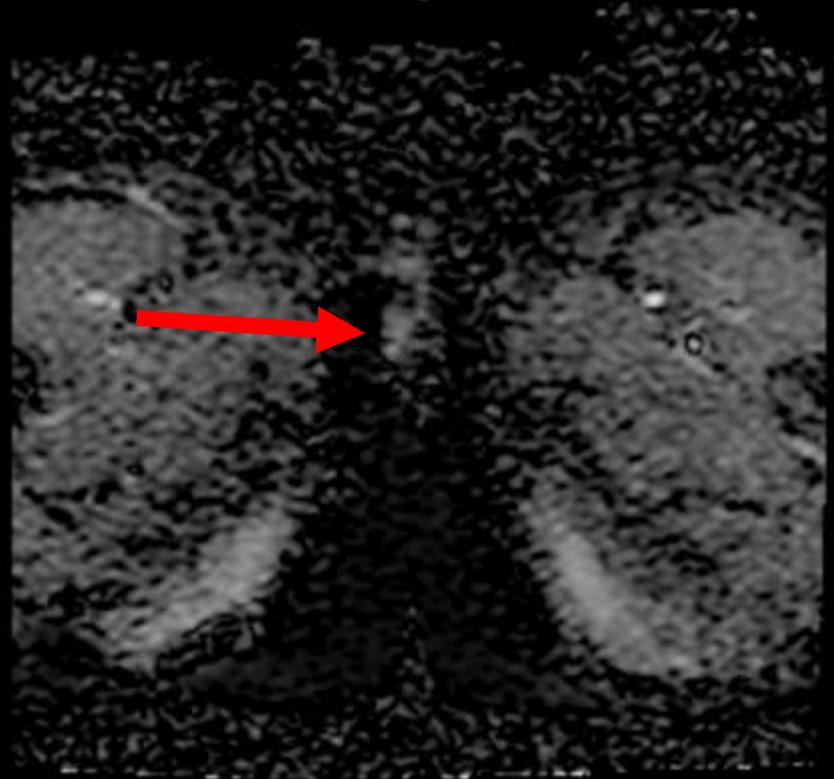

MRI

- 脂肪抑制T1強調冠状断像 (Cor fsT1WI, DIXON)
- 造影脂肪抑制T1強調冠状断像 (Cor CE-fsT1WI, DIXON)

