# 造影CT動脈相

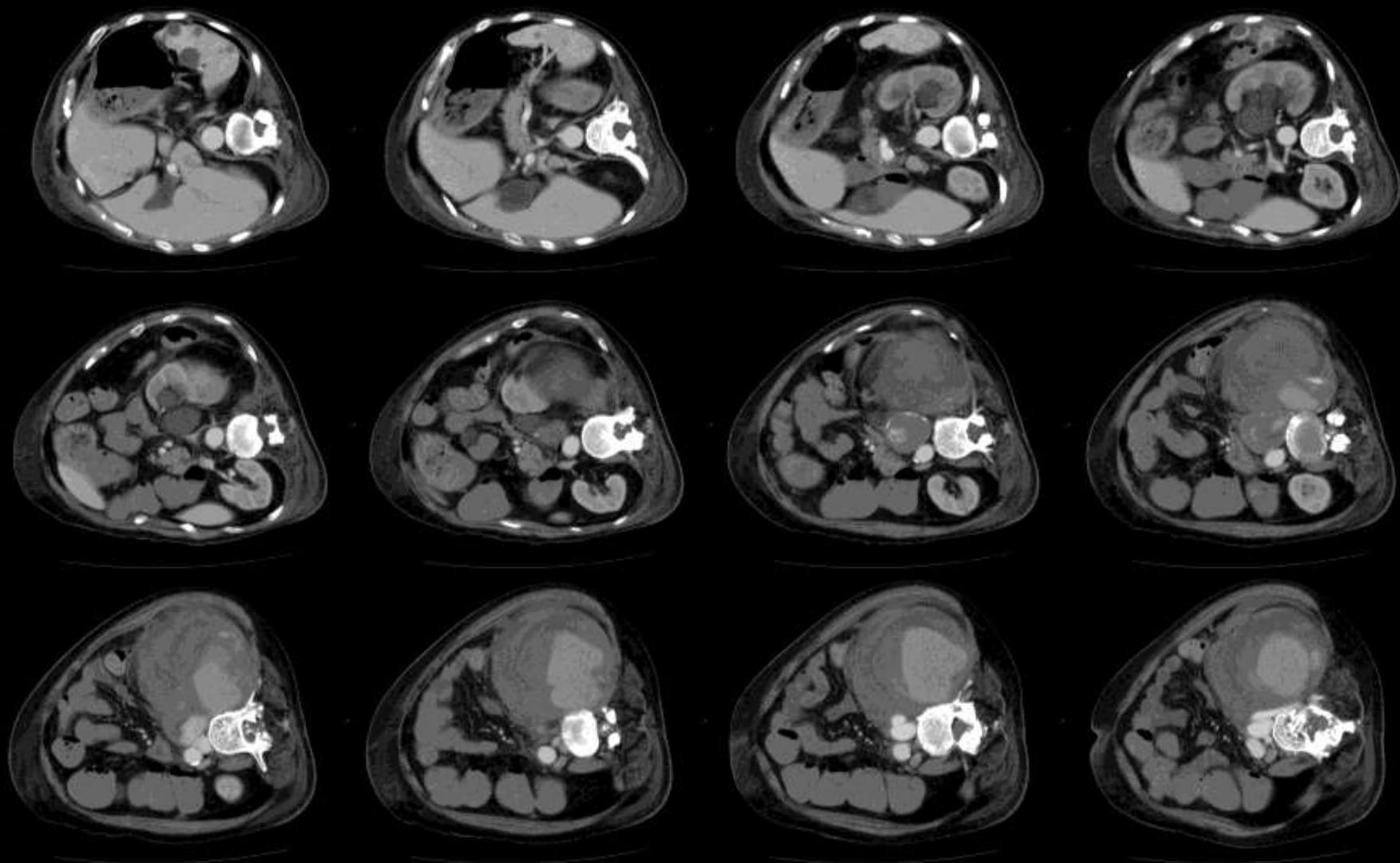

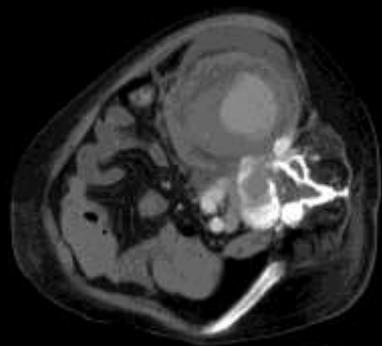

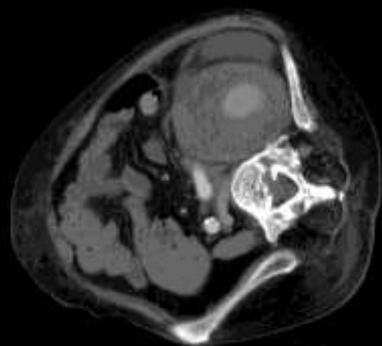

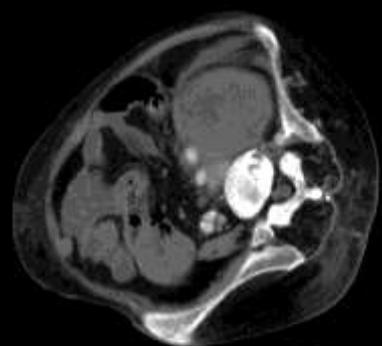

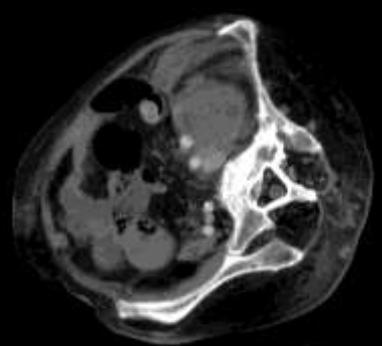

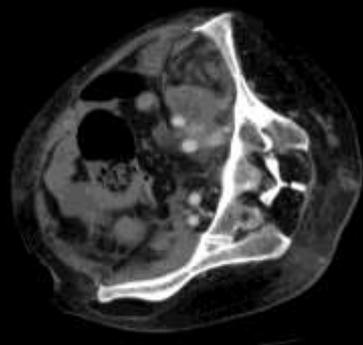

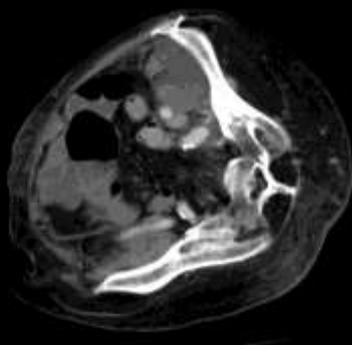

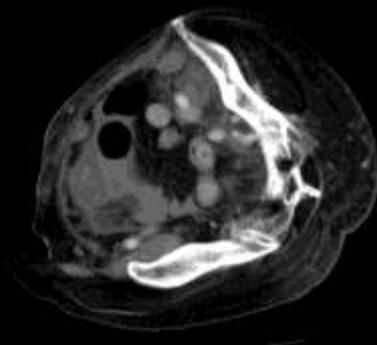

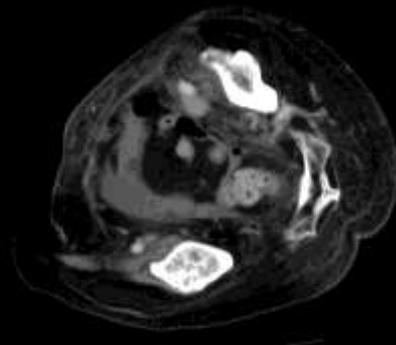

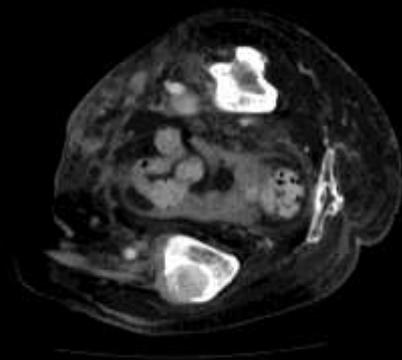

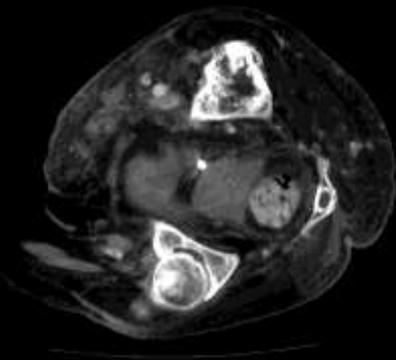

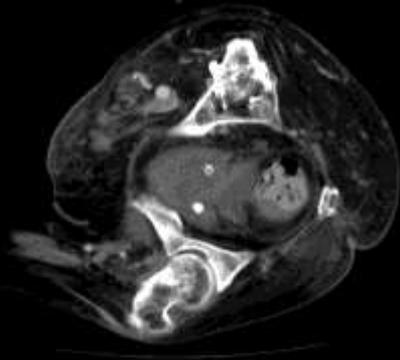

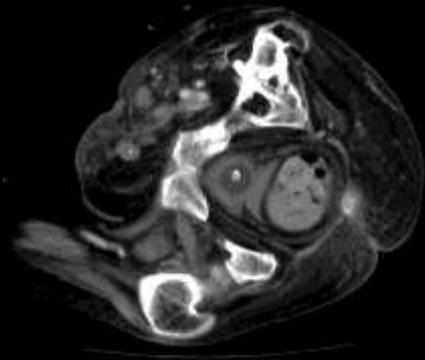

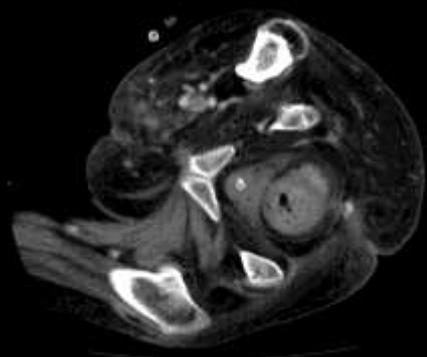

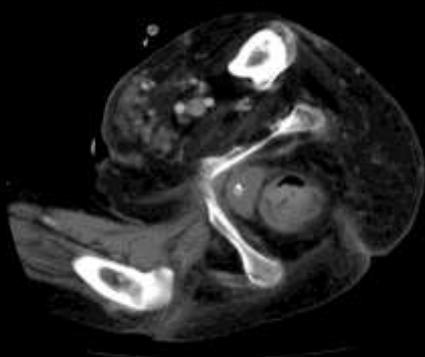

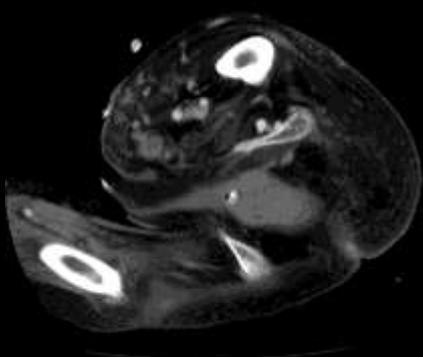

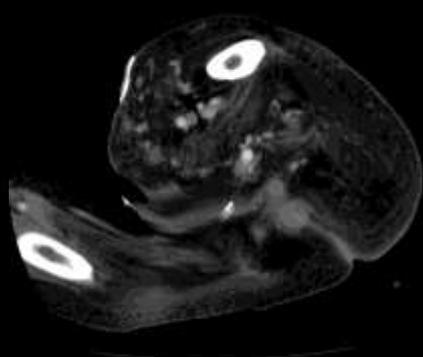

# 造影CT動脈相 冠状断

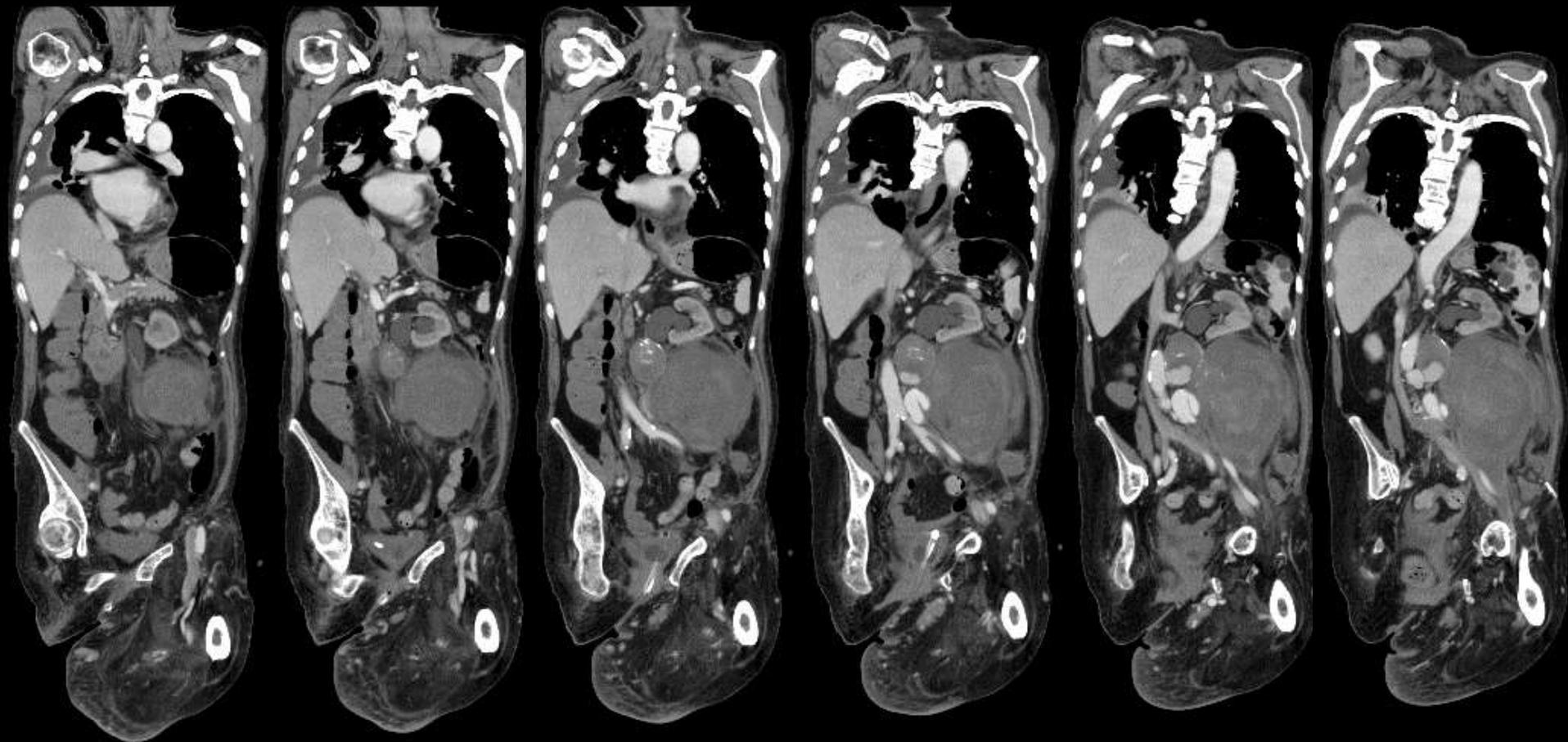

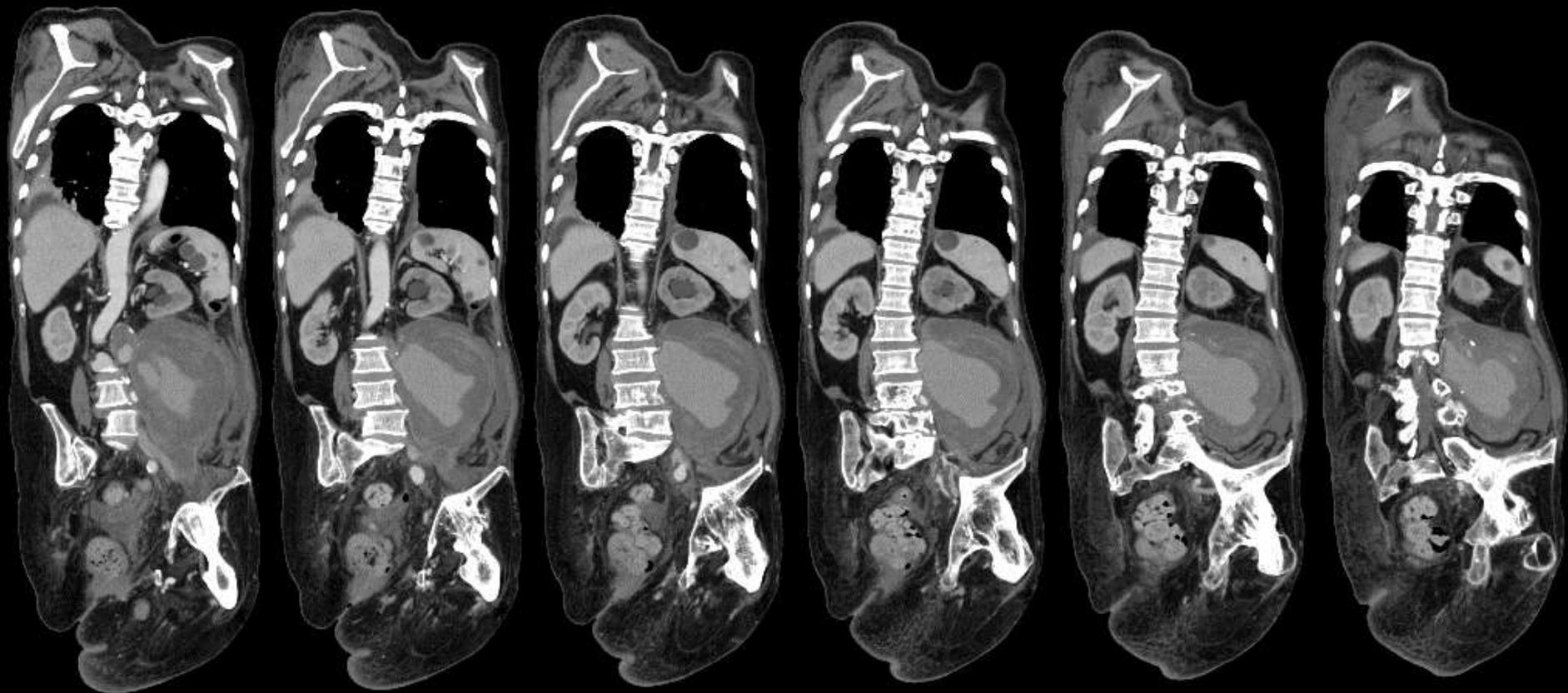

# Key画像 1

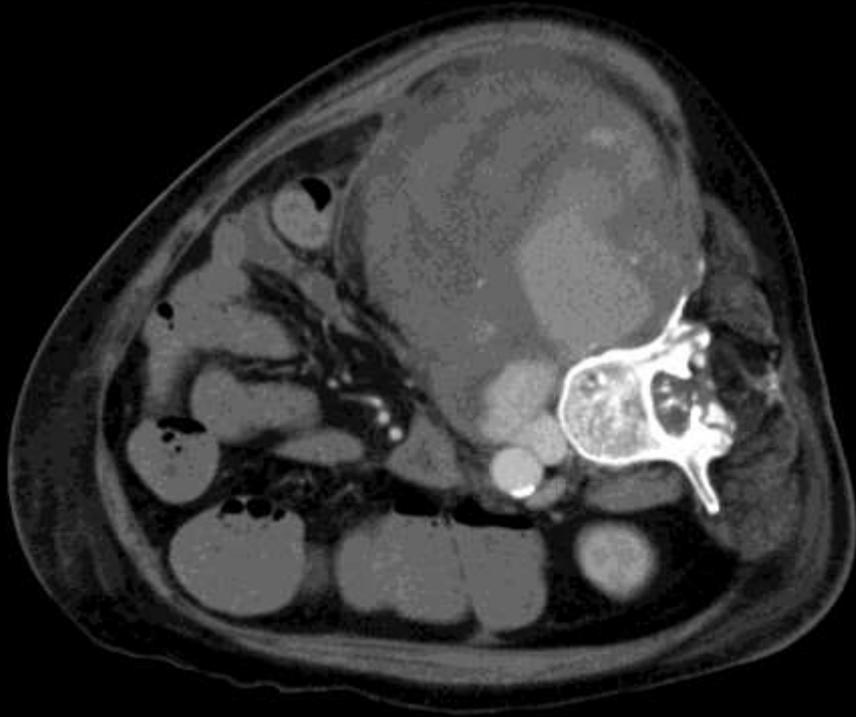

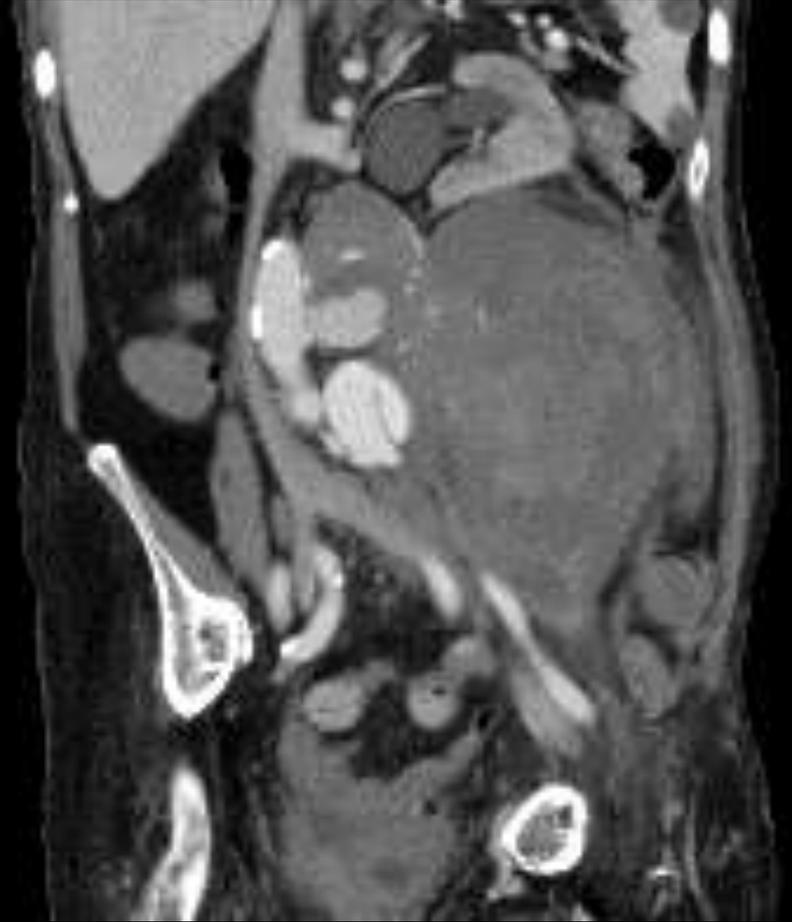

# Key画像 2

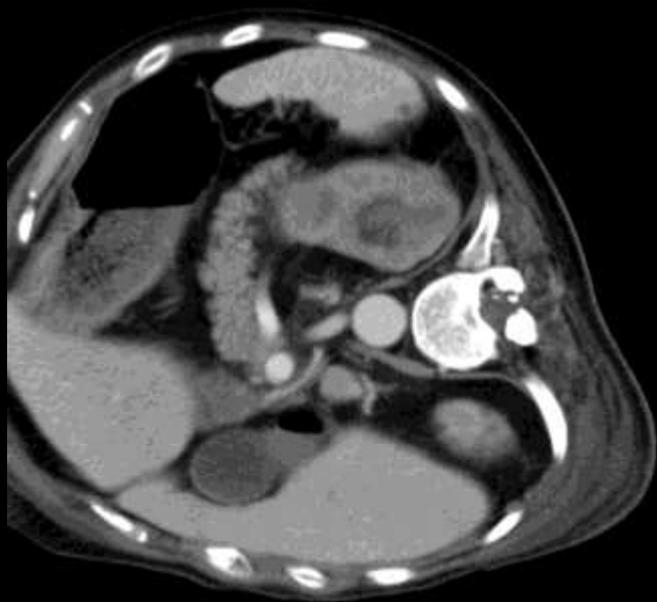

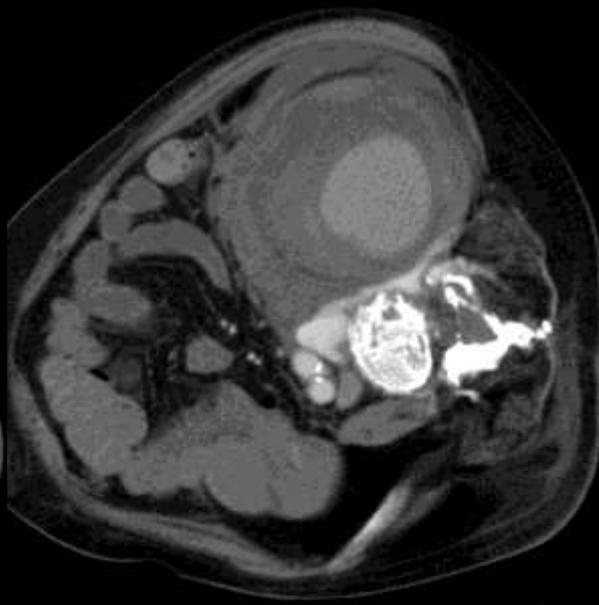

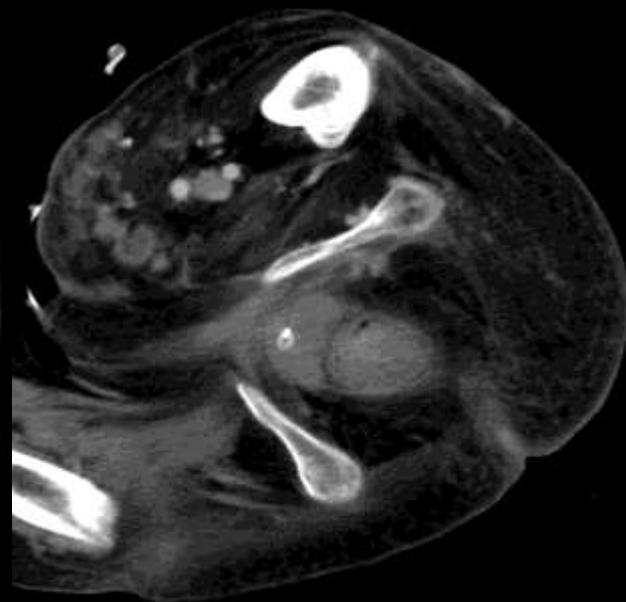

# Key画像 3 (治療後)

動脈相



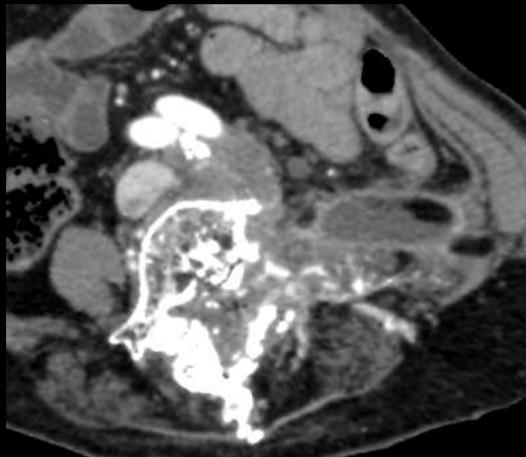

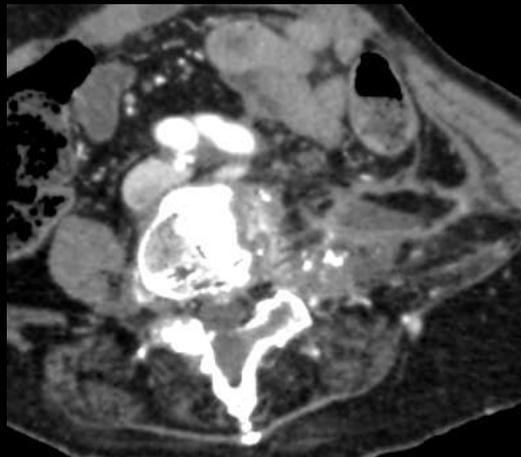

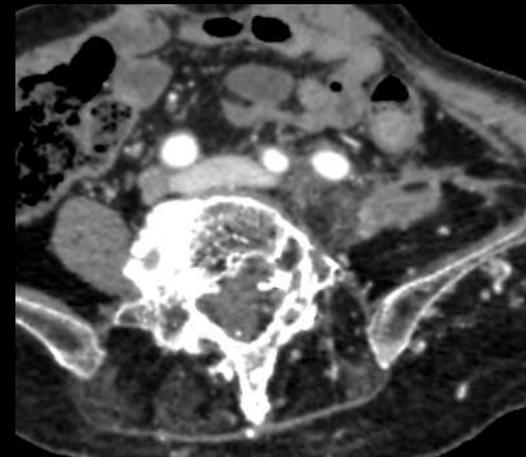

非造影



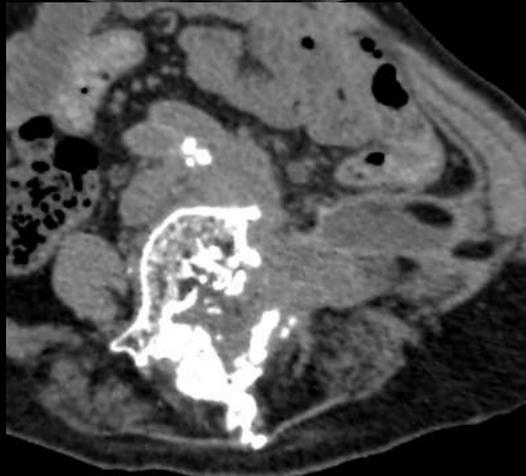

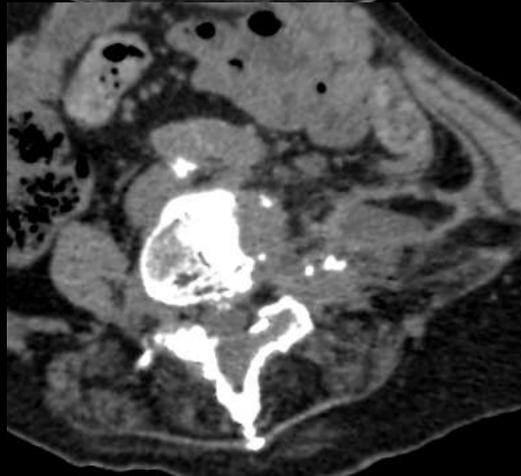

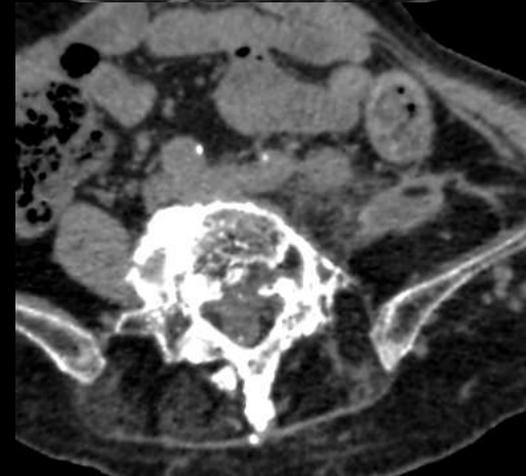

# Key画像 4 (治療後)

