前医 CT



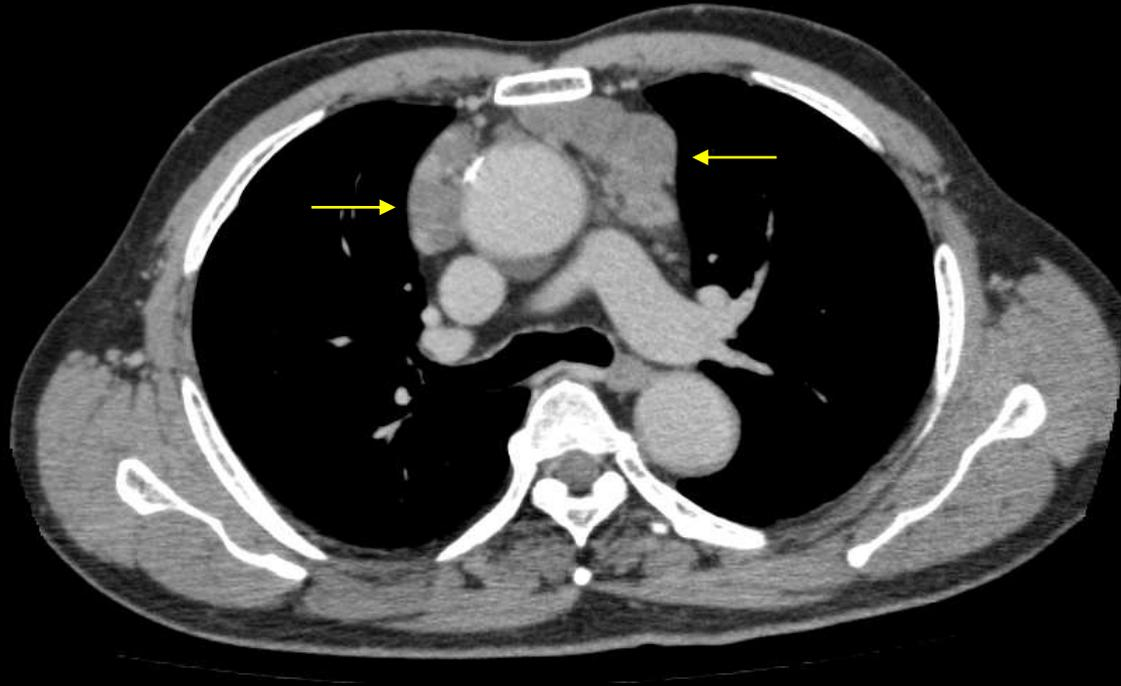

当院初回 CT



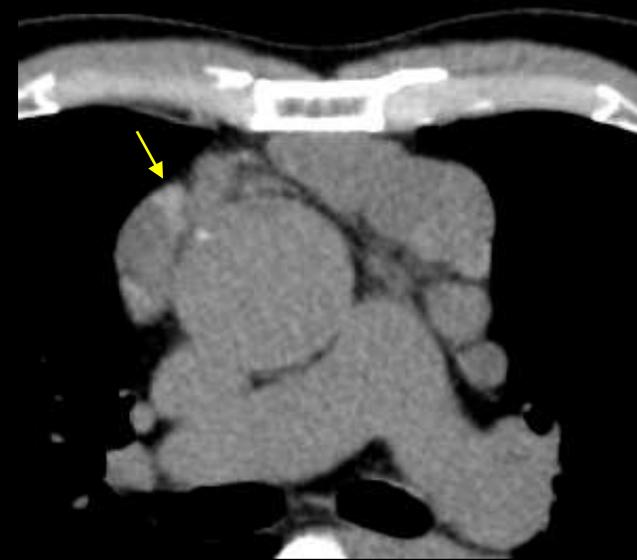

単純

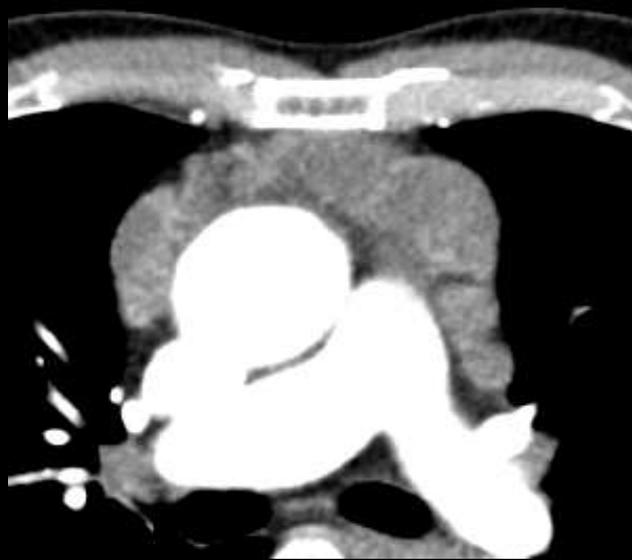

early

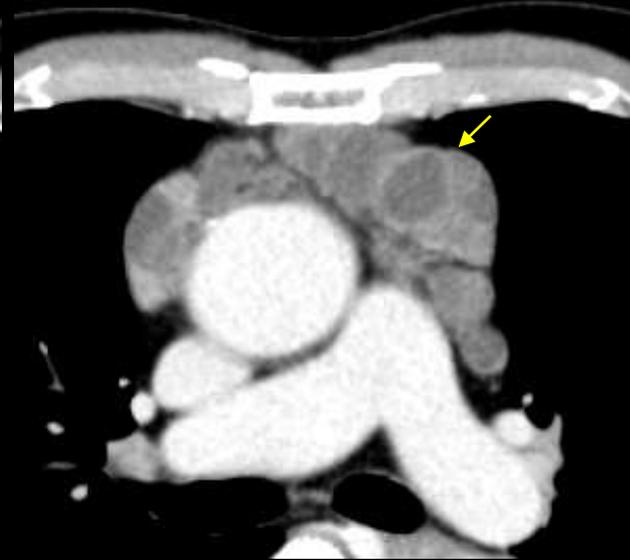

delay

当院初回 MRI



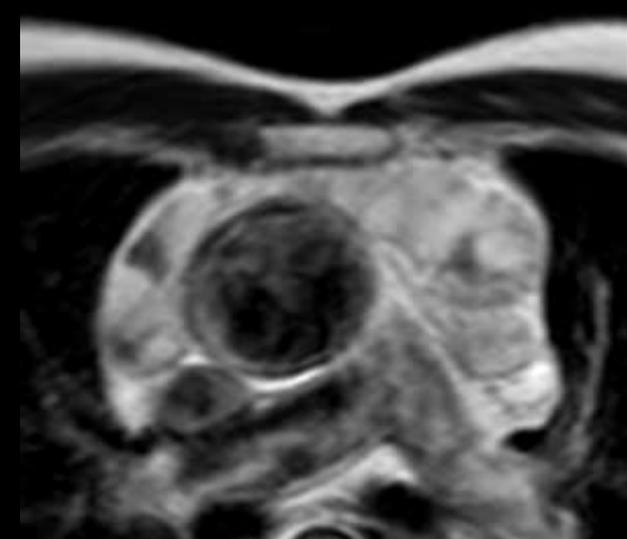

T2WI

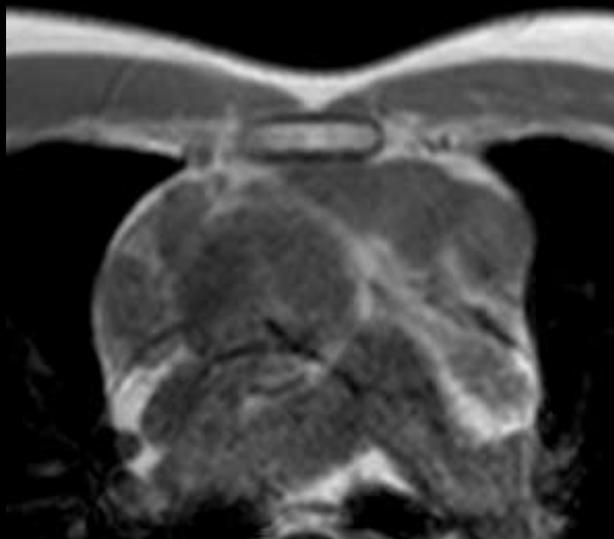

In phase

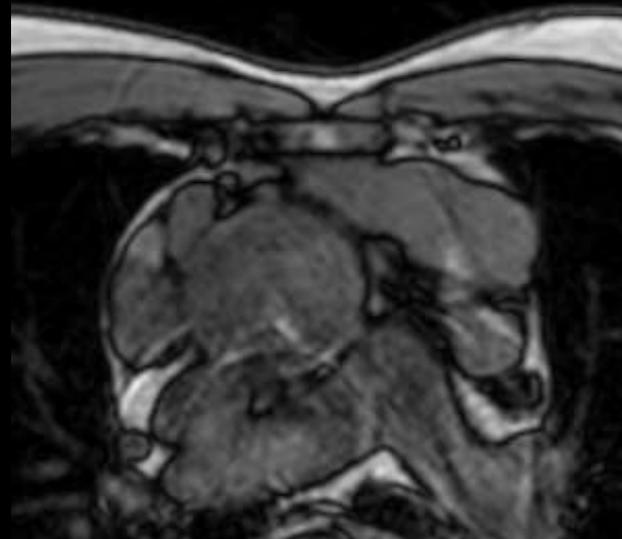

Opposed phase

当院初回 MRI



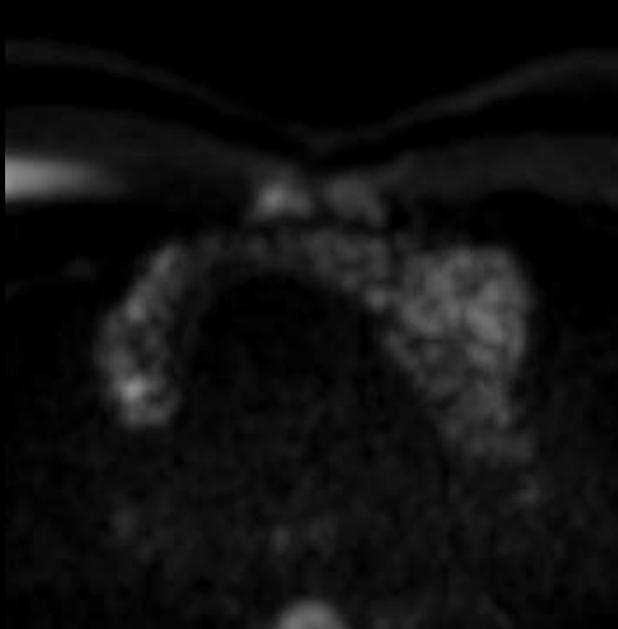

DWI b=800



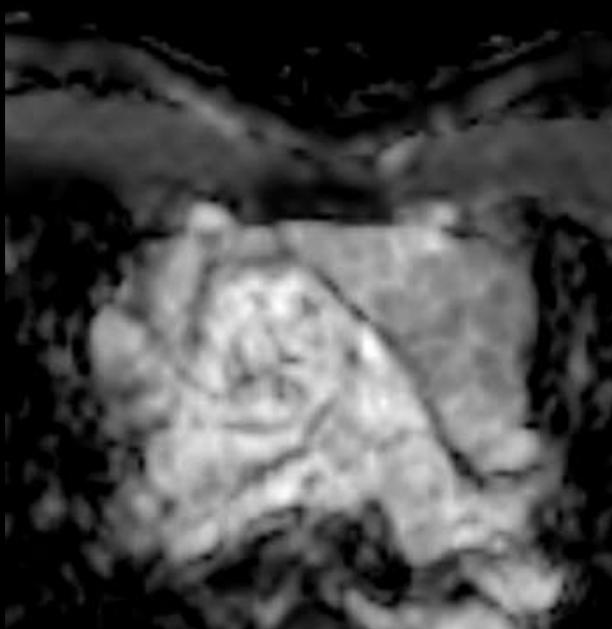

ADC



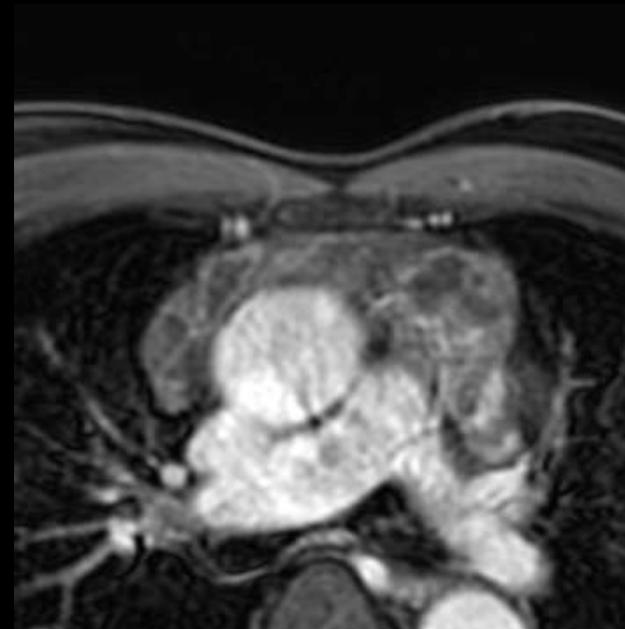

Dynamic 95s

初回CT vs 2年後CT



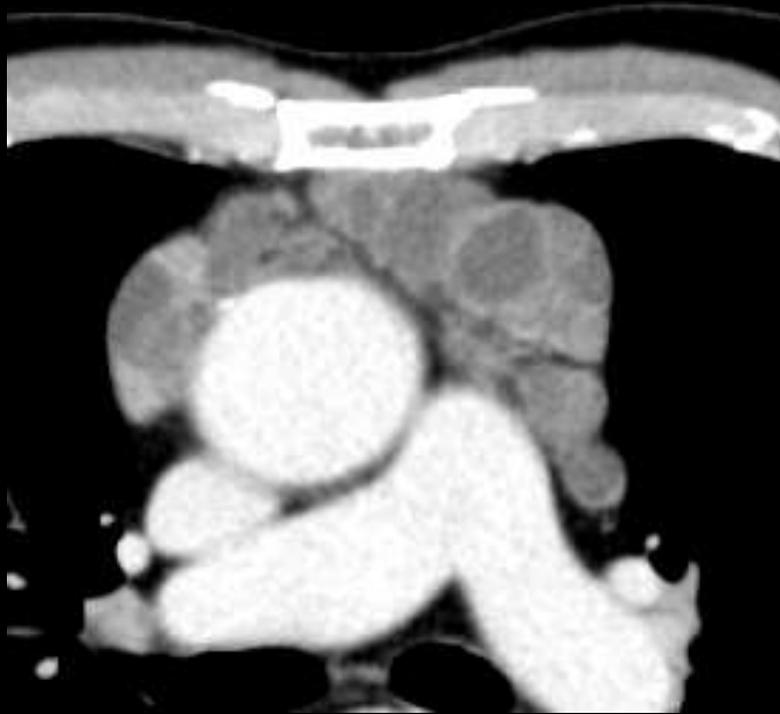

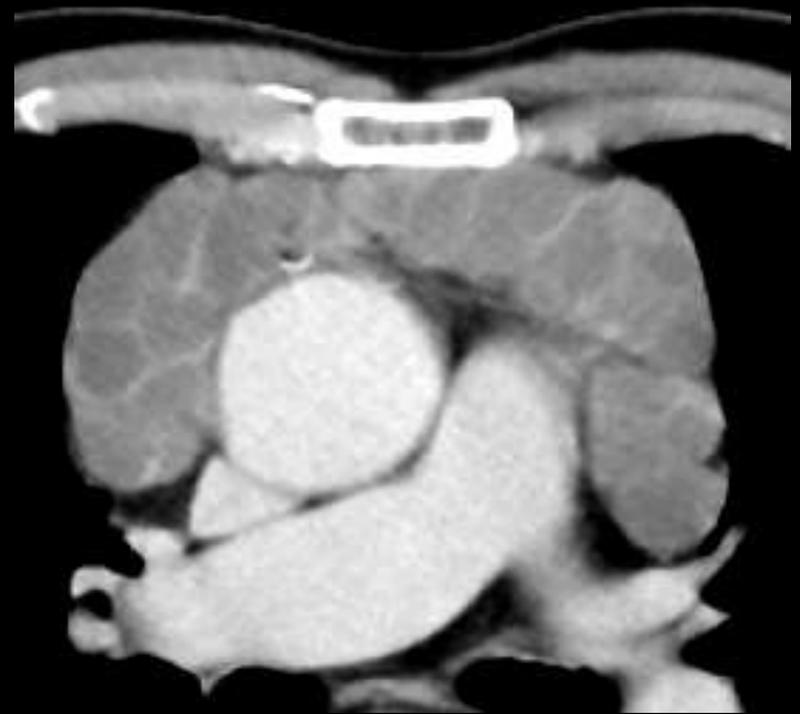

肉眼所見



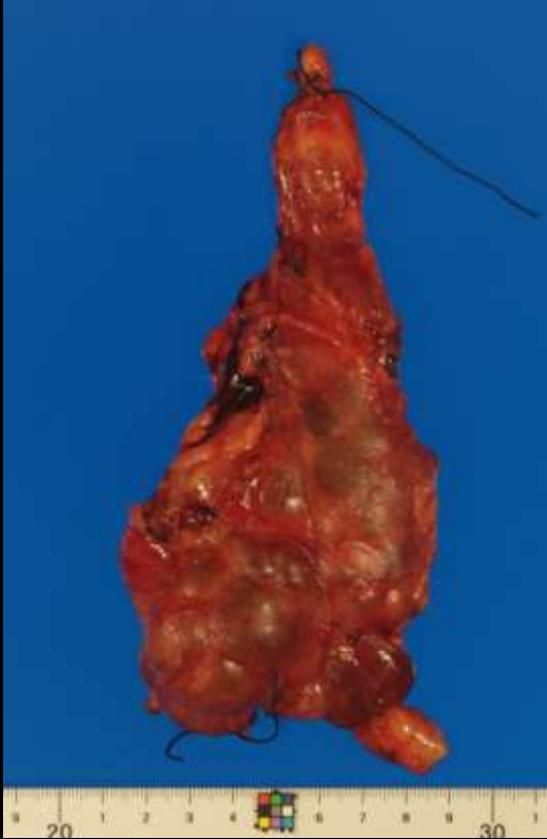

病理所見



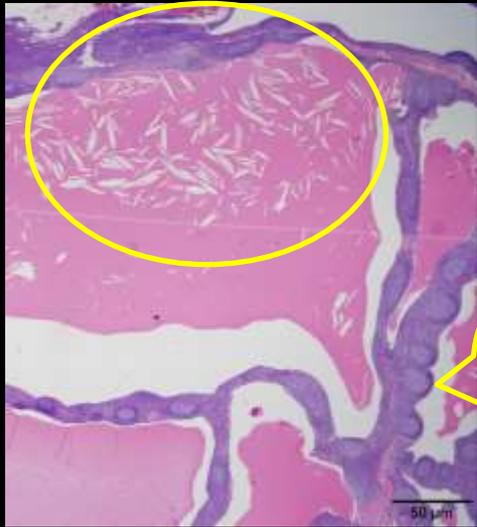

リンパ濾胞 コレステリン裂



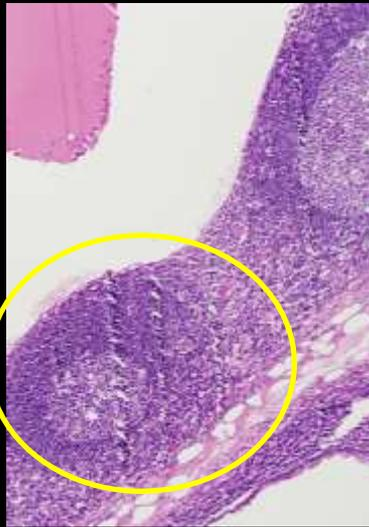

リンパ濾胞



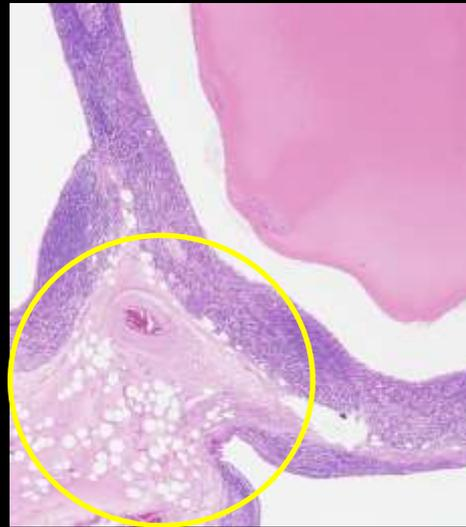

線維組織



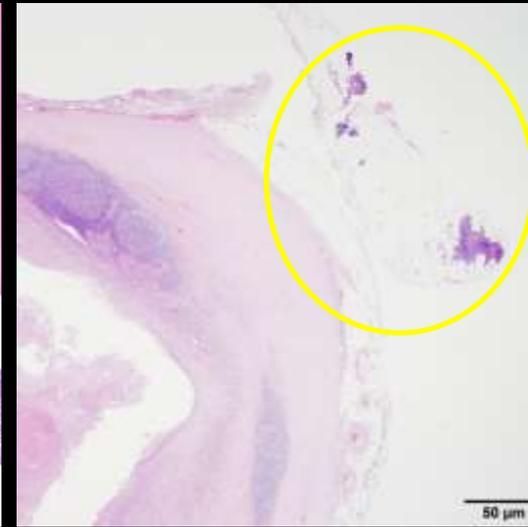

正常胸腺組織