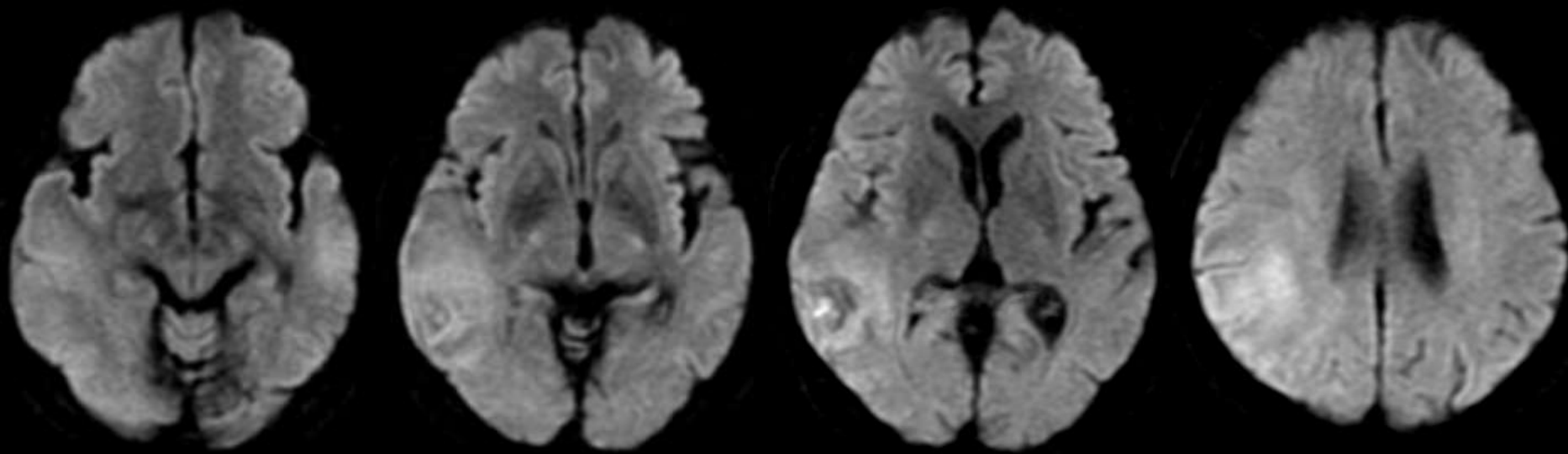
拡散強調像 $b=1000$

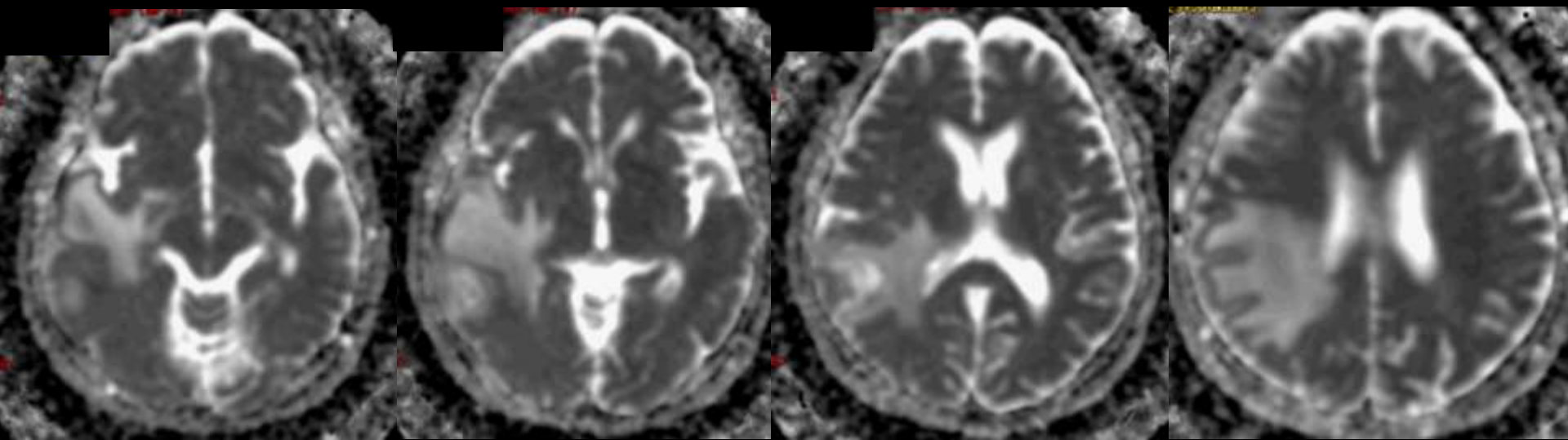

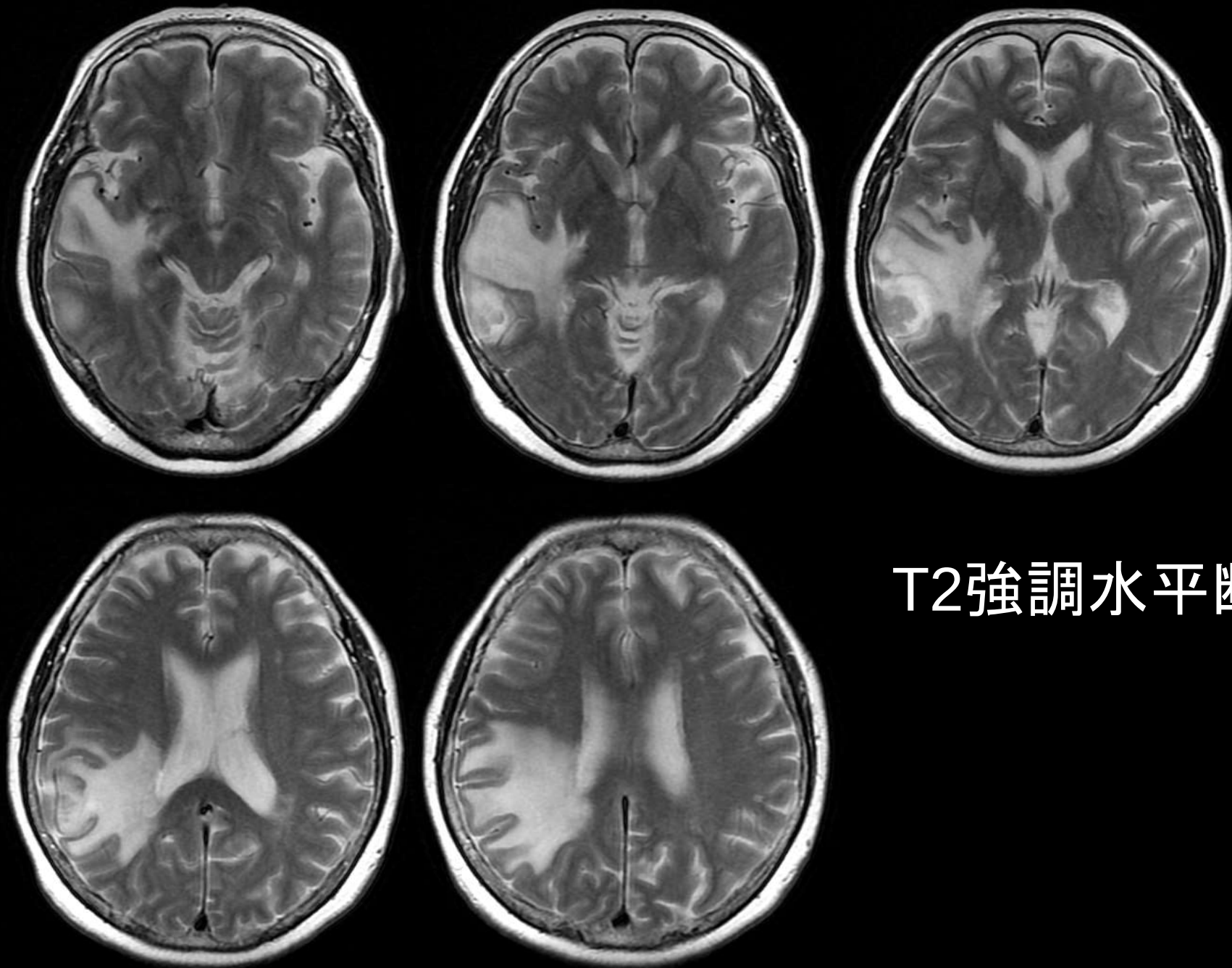

T2強調水平断像

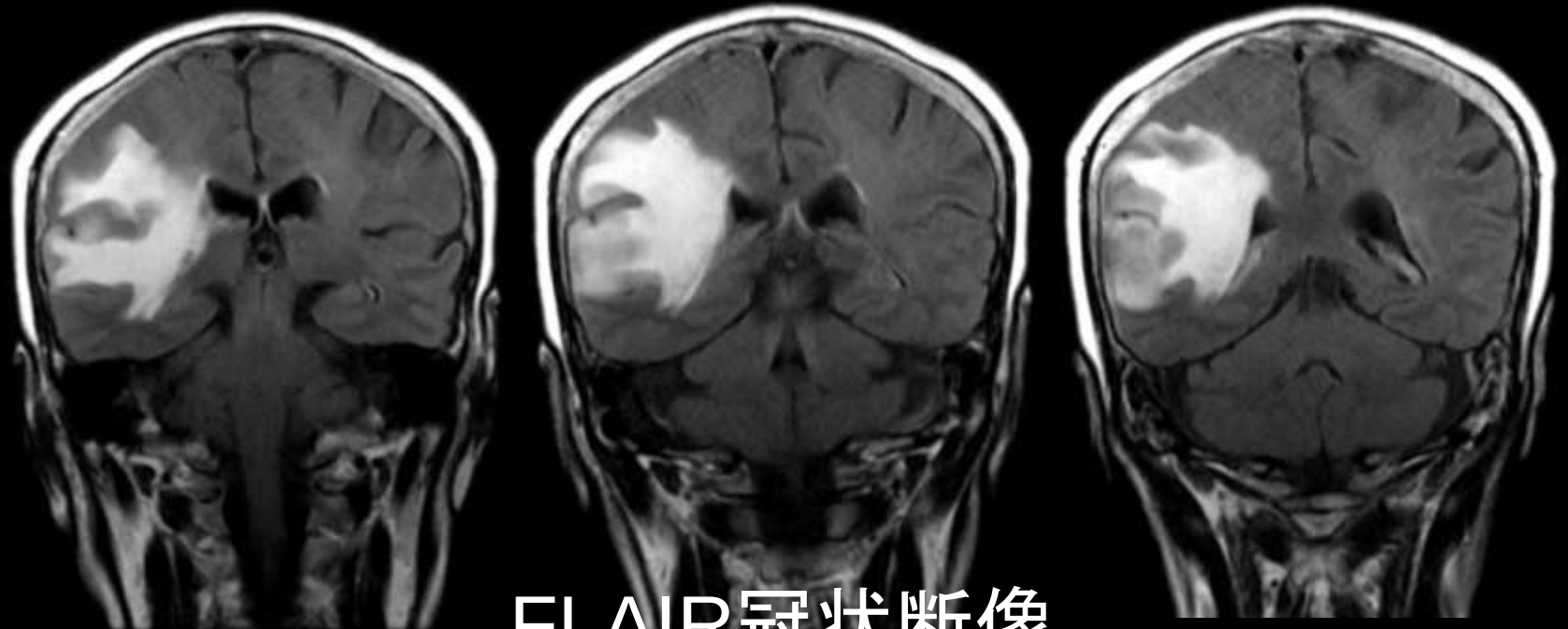

FLAIR冠状断像



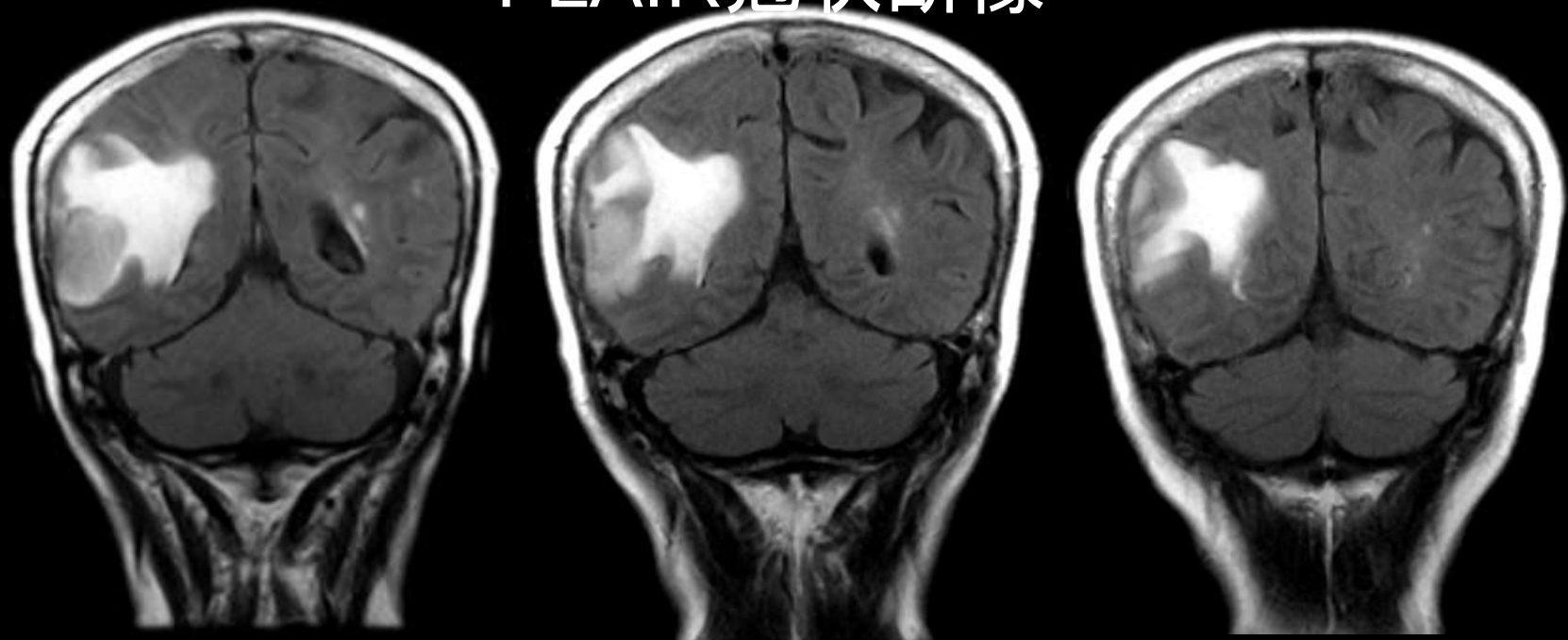

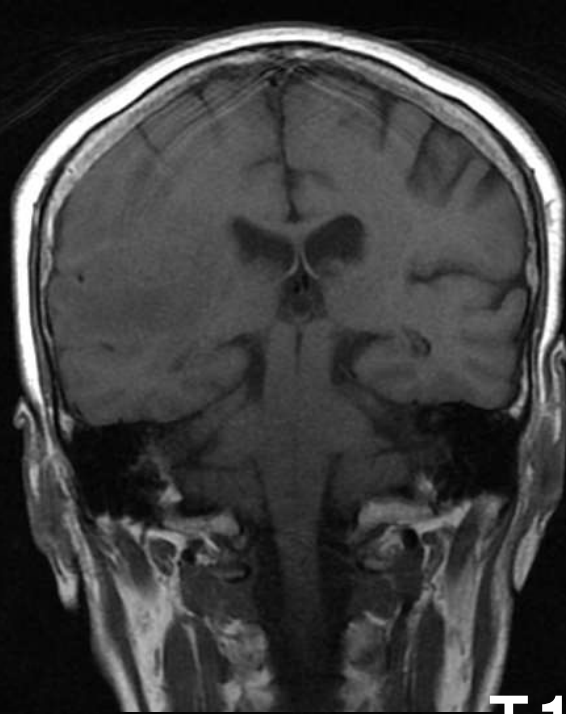

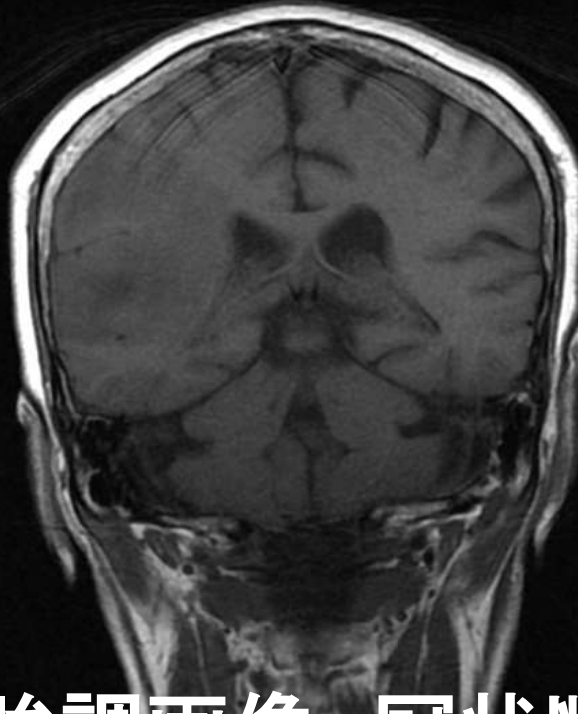

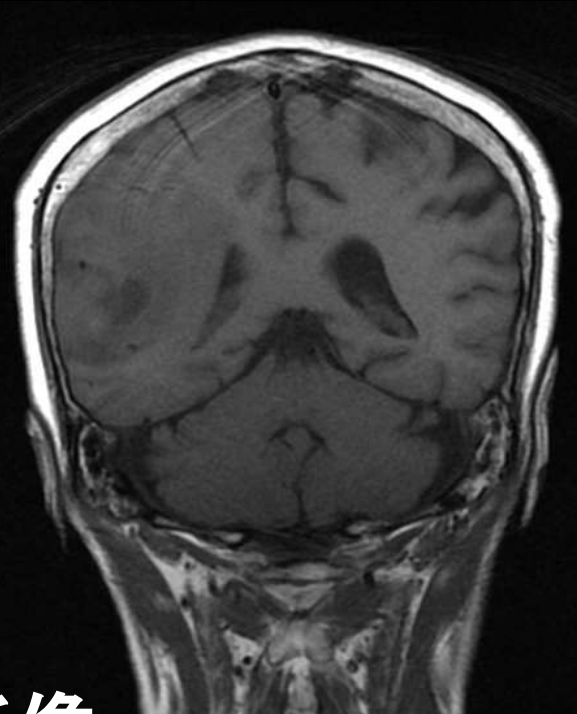

T1強調画像 冠状断像

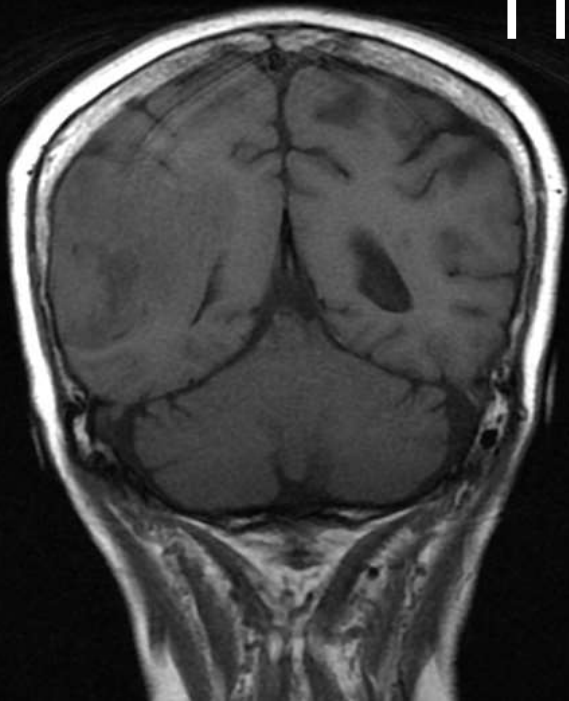

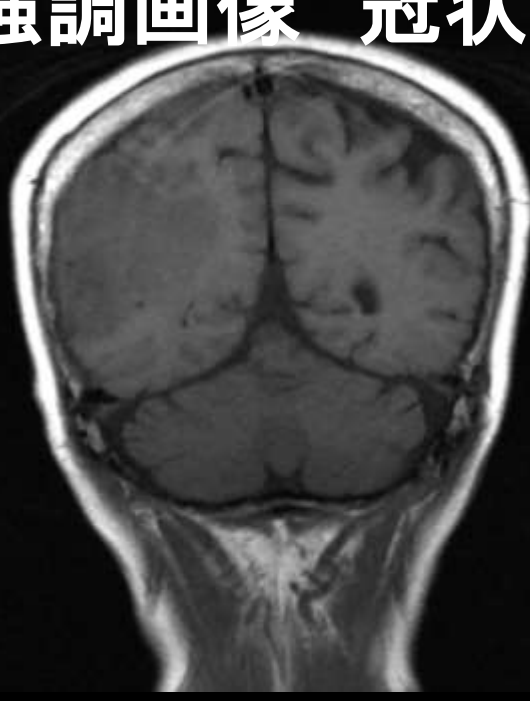

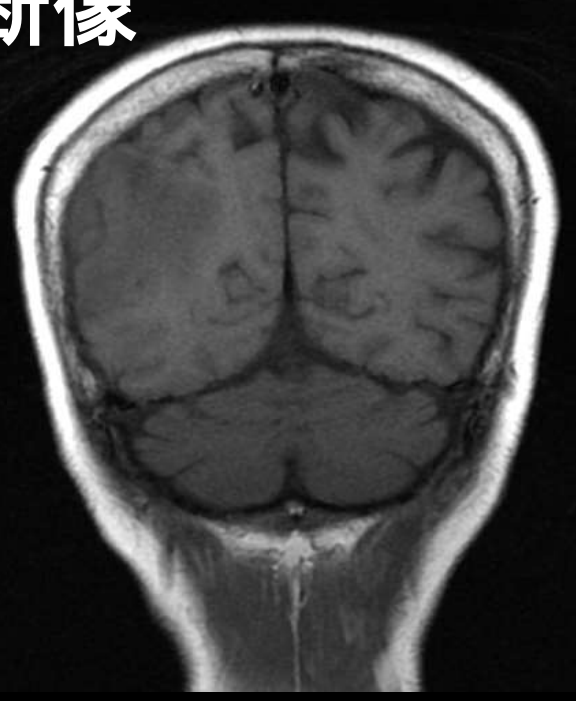

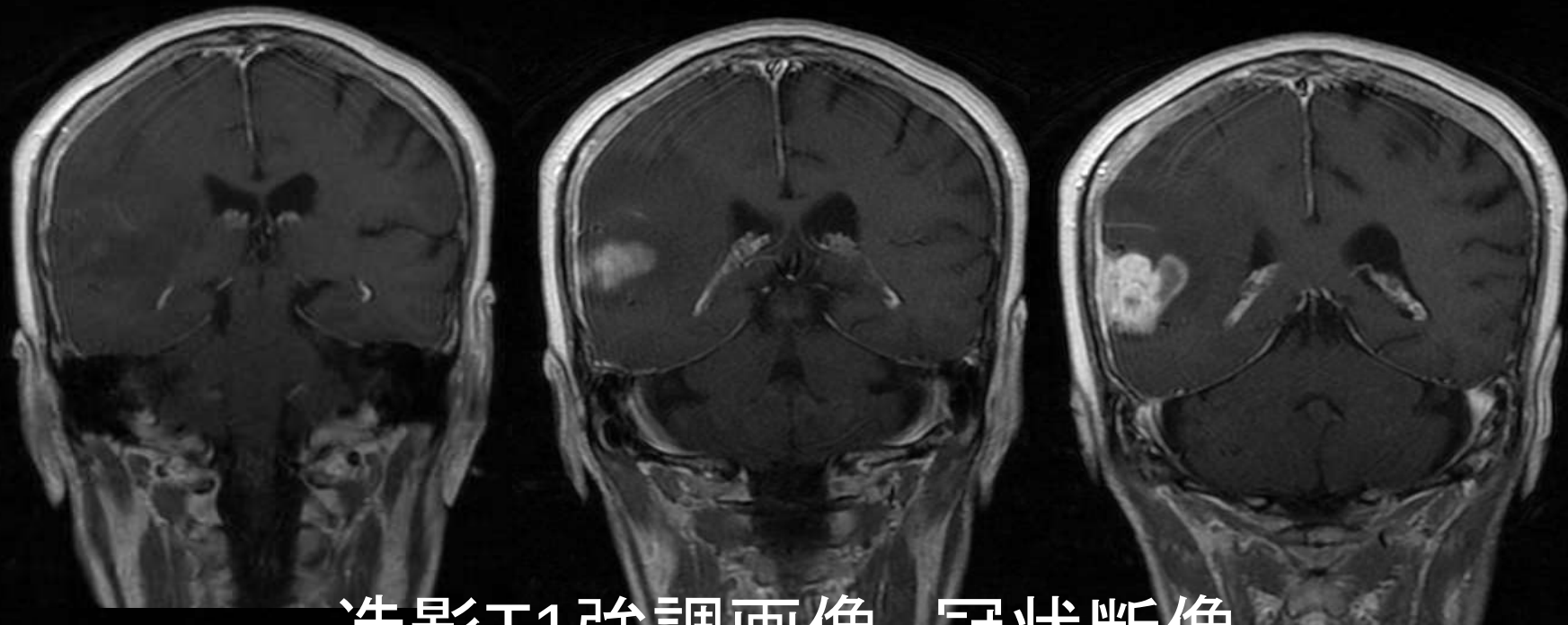

造影T1強調画像 冠状断像

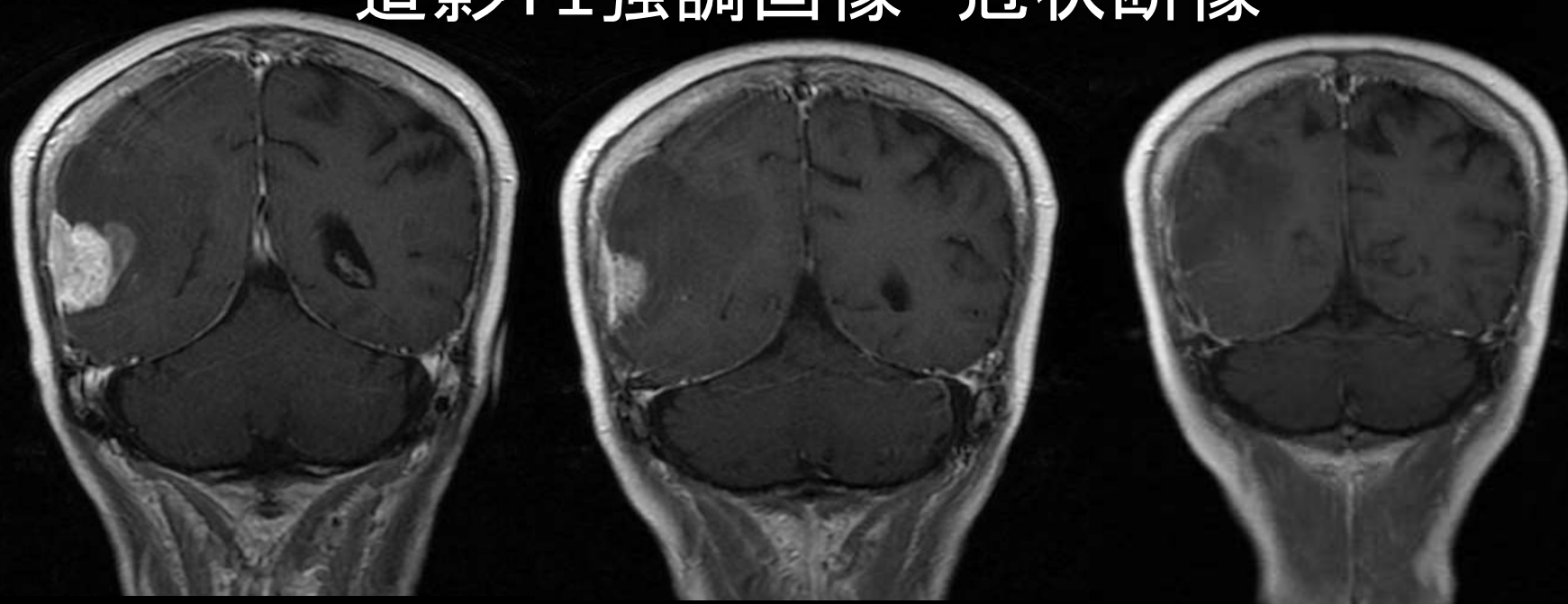

造影T1強調画像 水平断像

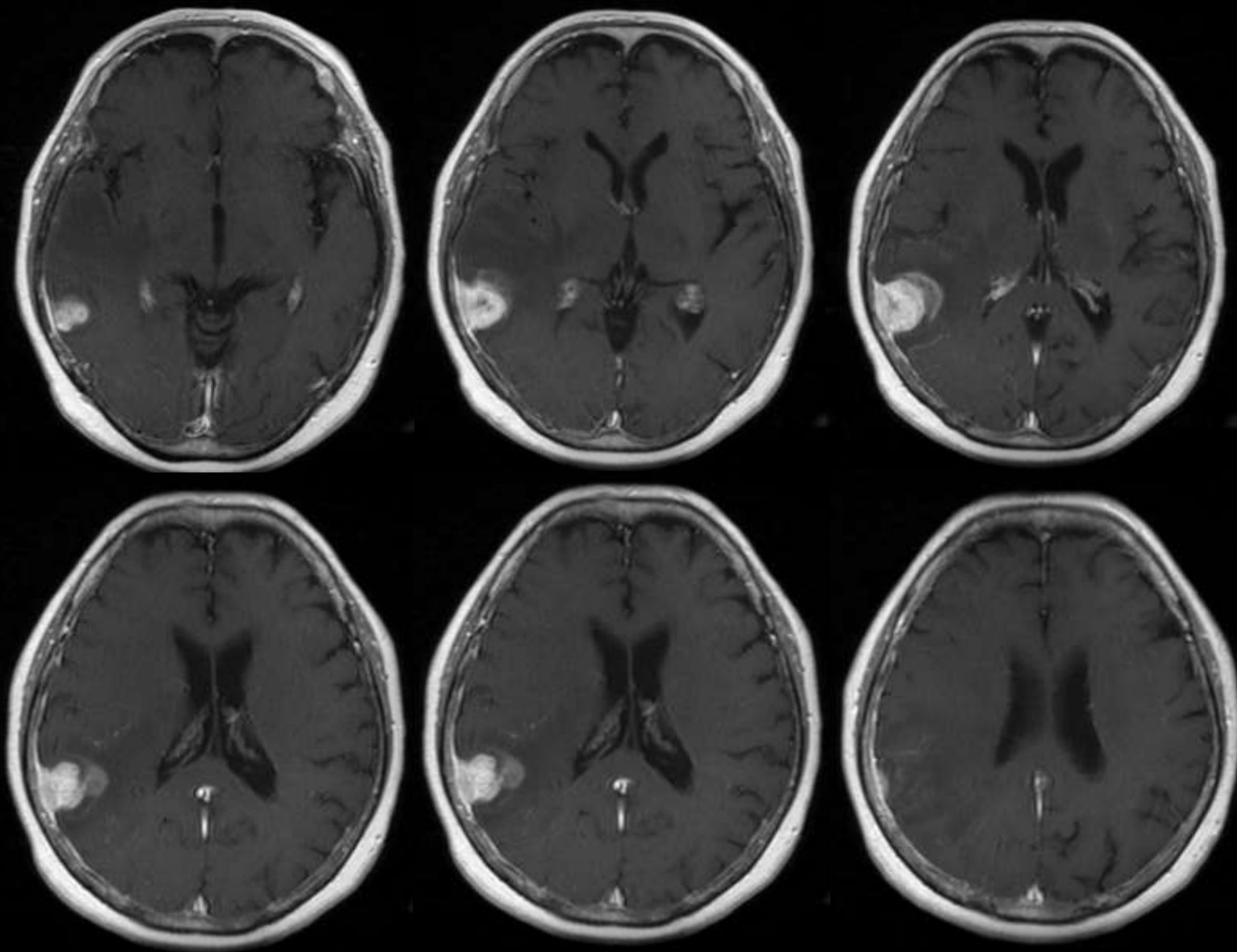

Single voxel proton MRS PRESS enhanced area

Short TE (TR/TE 1500/35ms) Intermediate TE (1500/144ms)



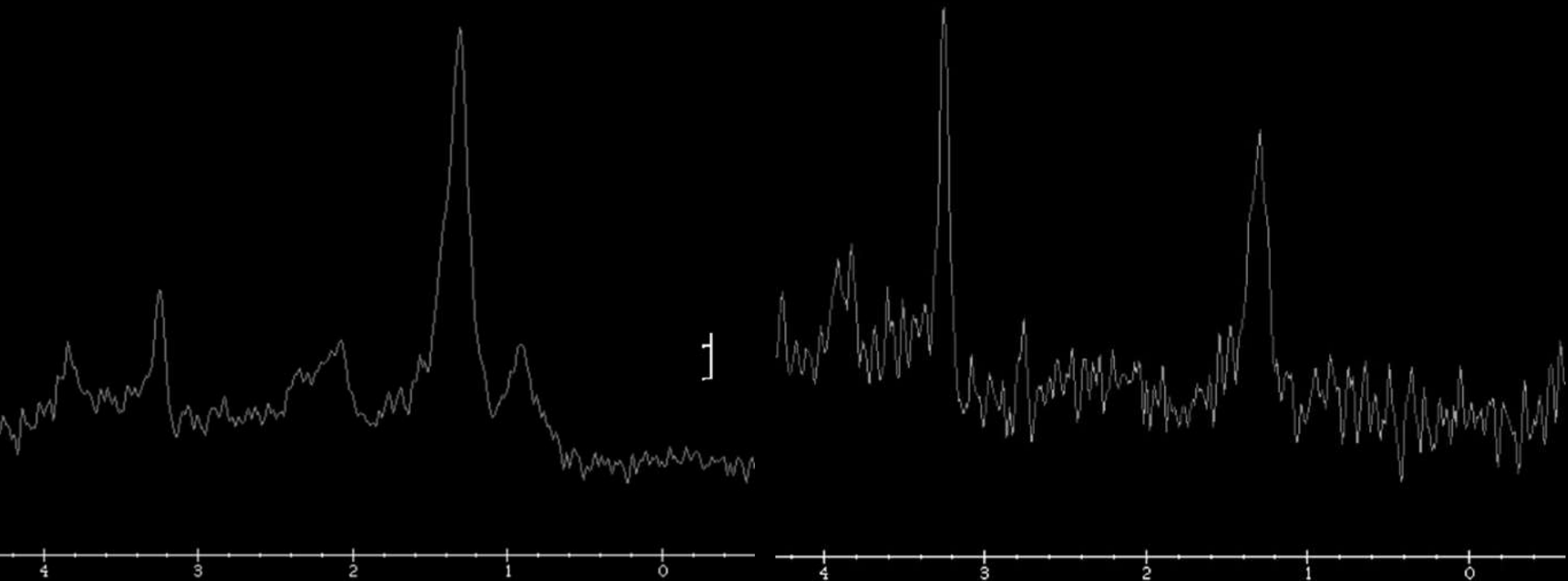

右外頸動脈造影 側面像



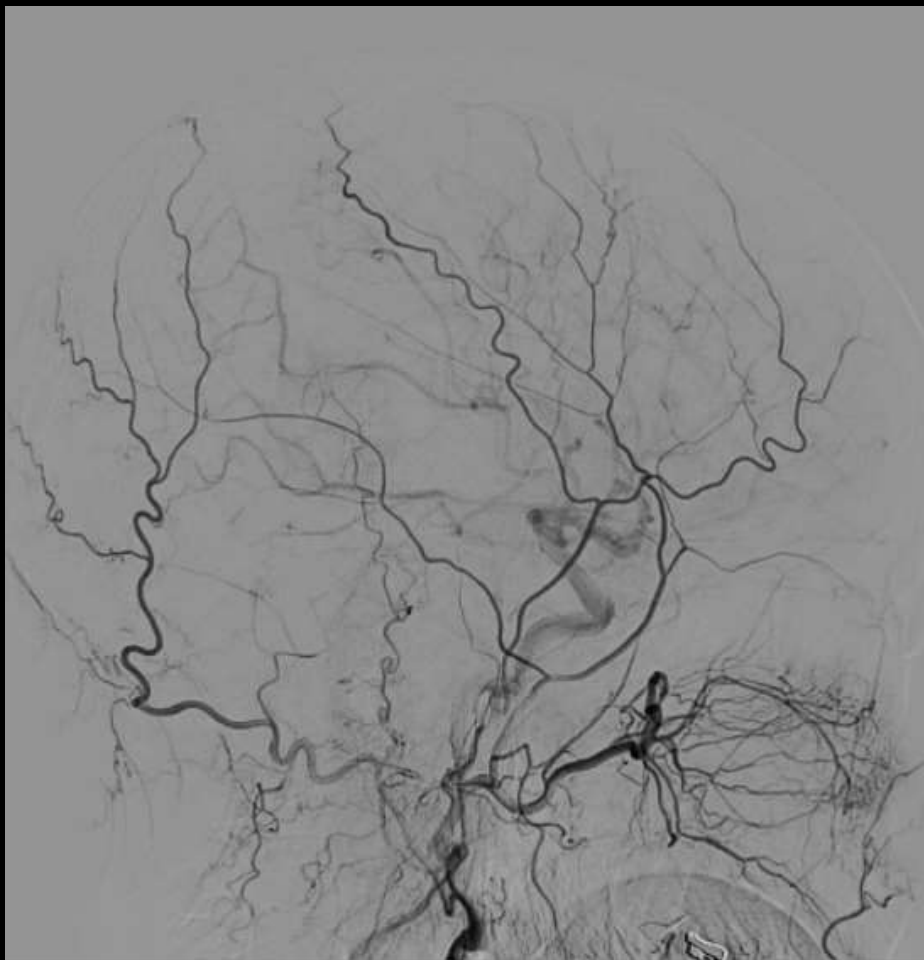

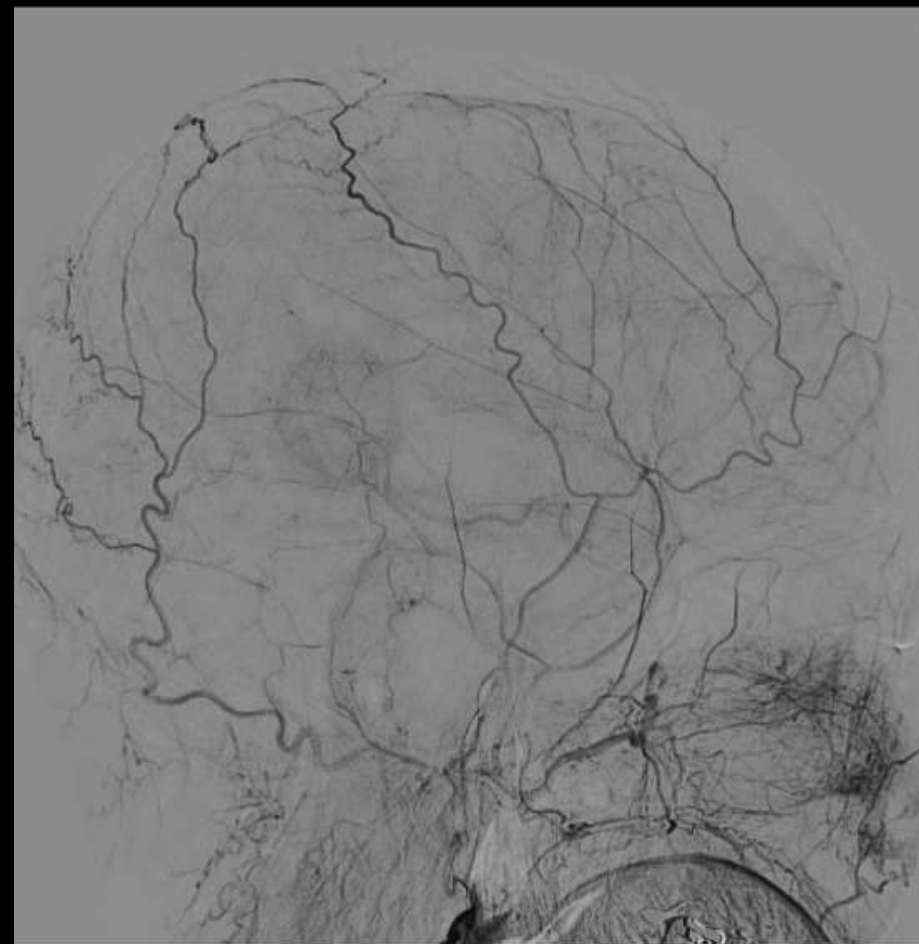

右内頸動脈造影 側面像

