右側付属器腫瘍(肉眼像)



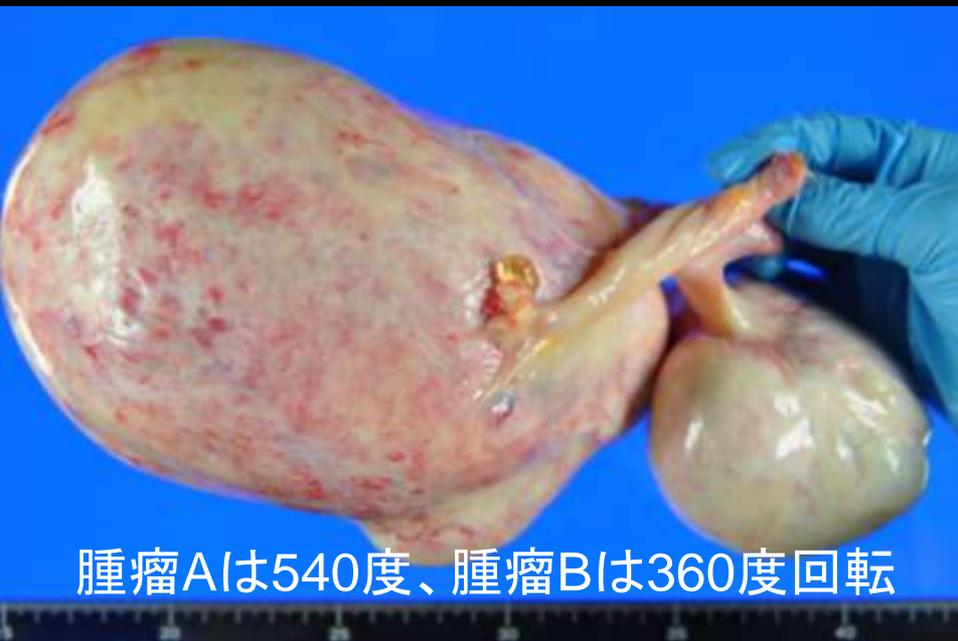

腫瘍Aは540度、腫瘍Bは360度回転

右側付属器腫瘍(剖面像)



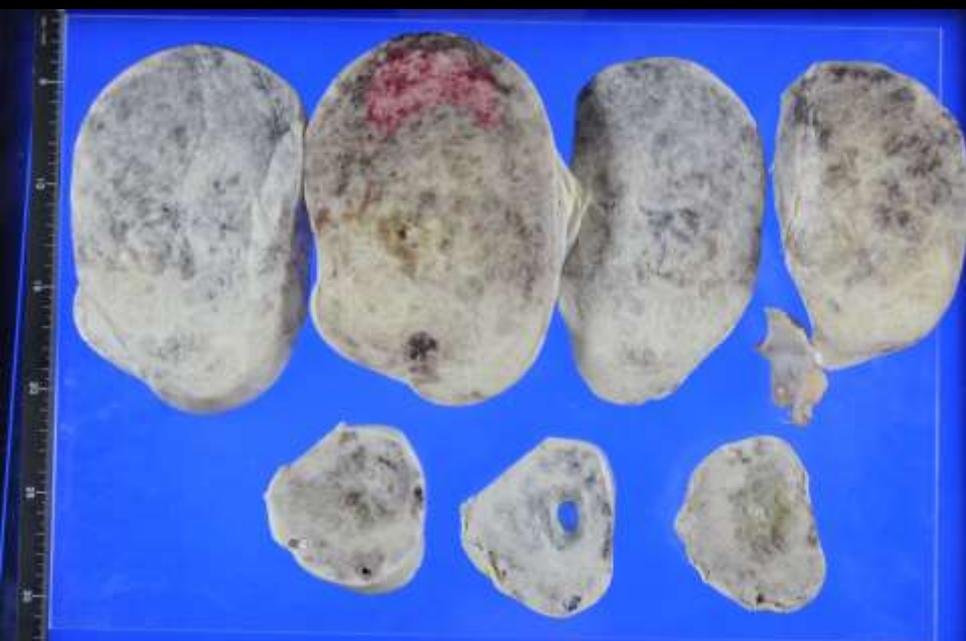

左側付属器腫瘍(肉眼像)



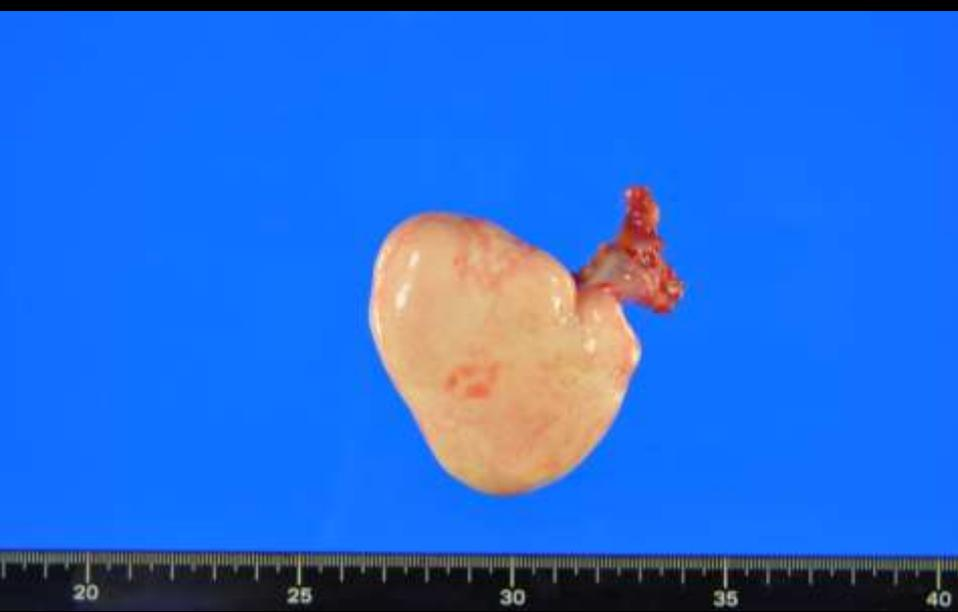

左側付属器腫瘍(剖面像)



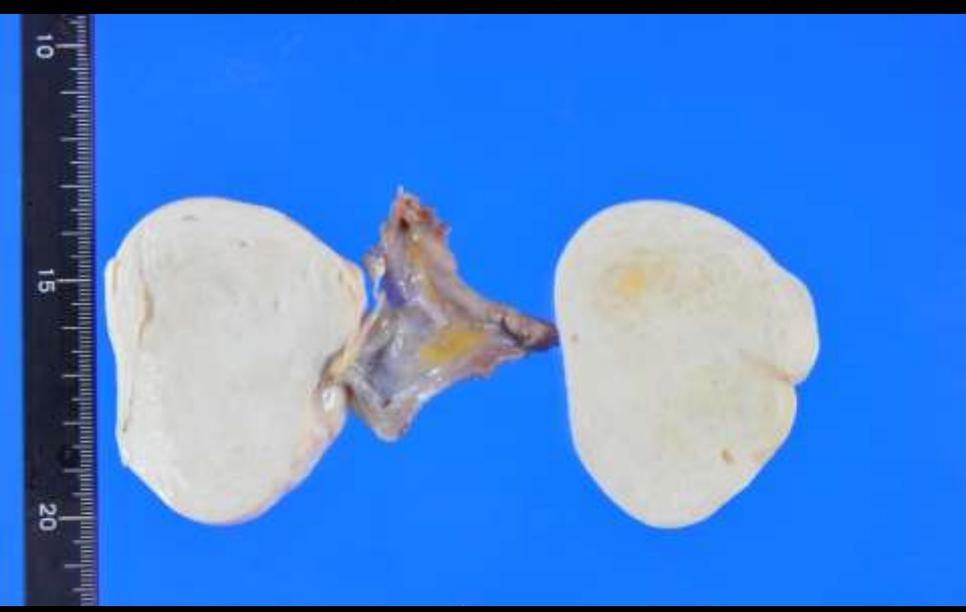

左側付属器腫瘍(HE染色)



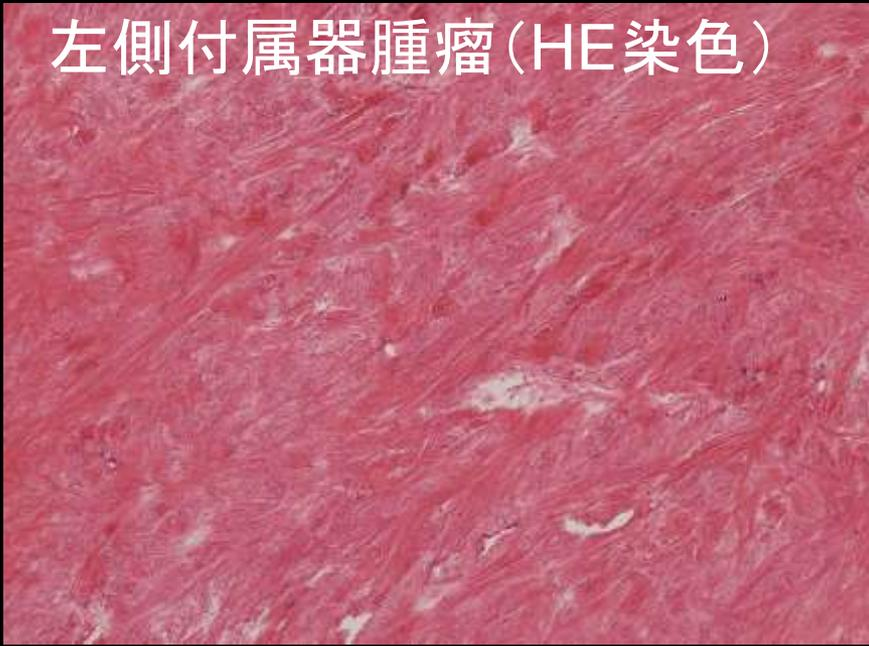

右側付属器腫瘍(HE染色)



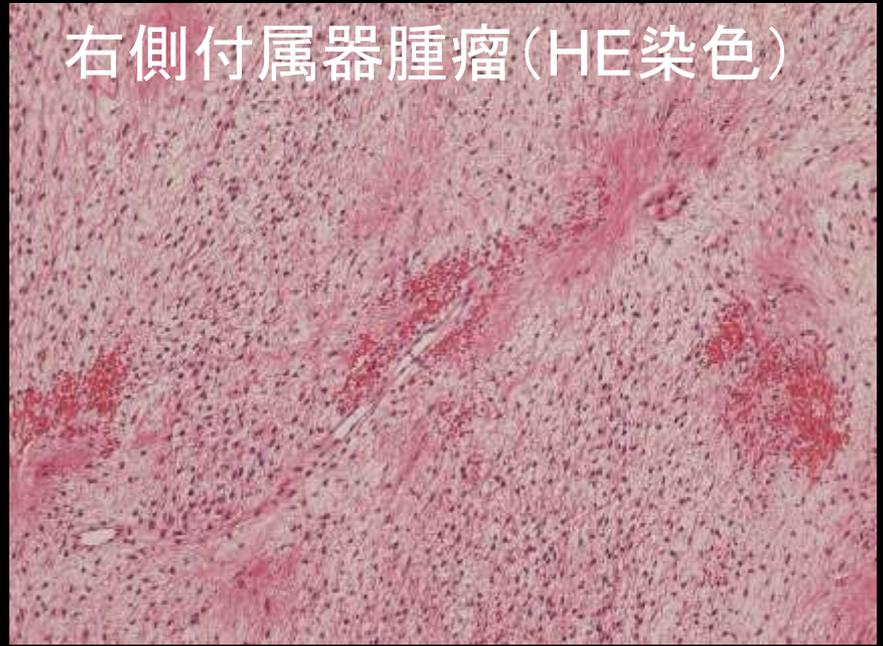

*T2WI (coronal)*

