腹部CT(遅延相:連続画像)

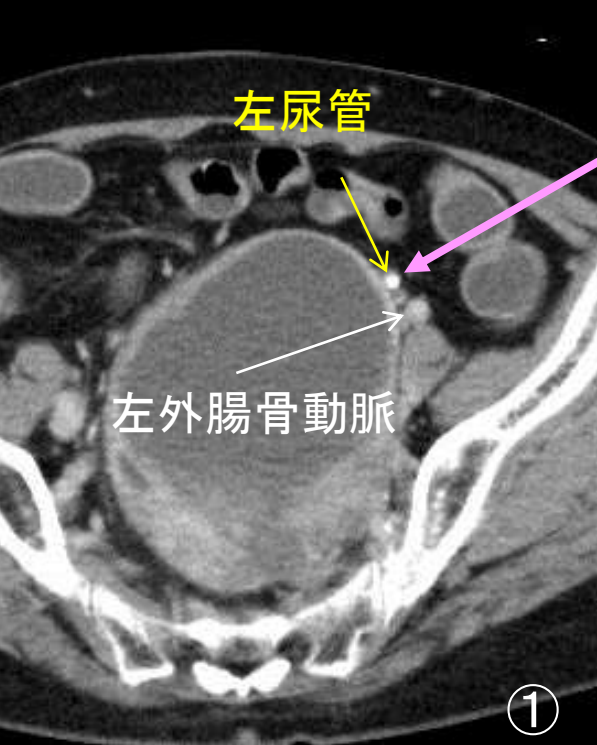

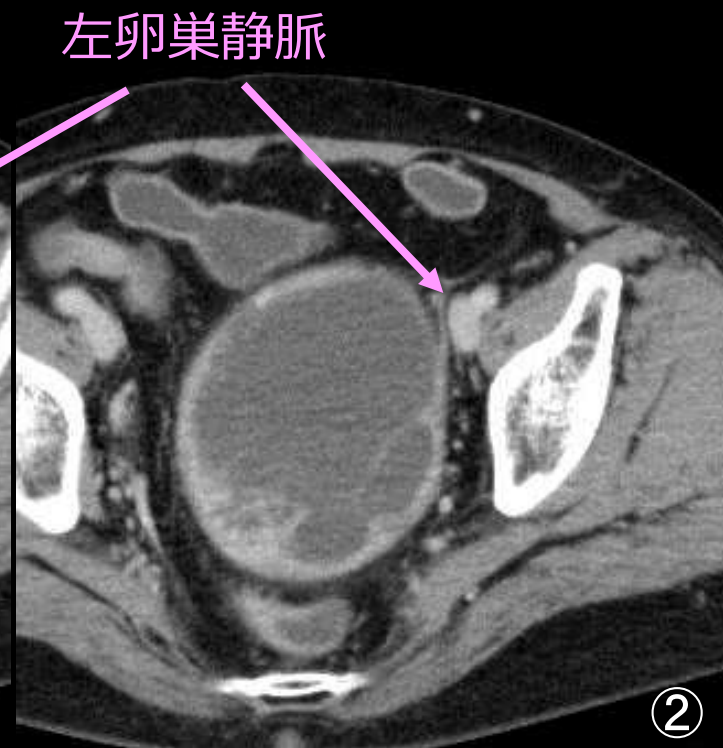

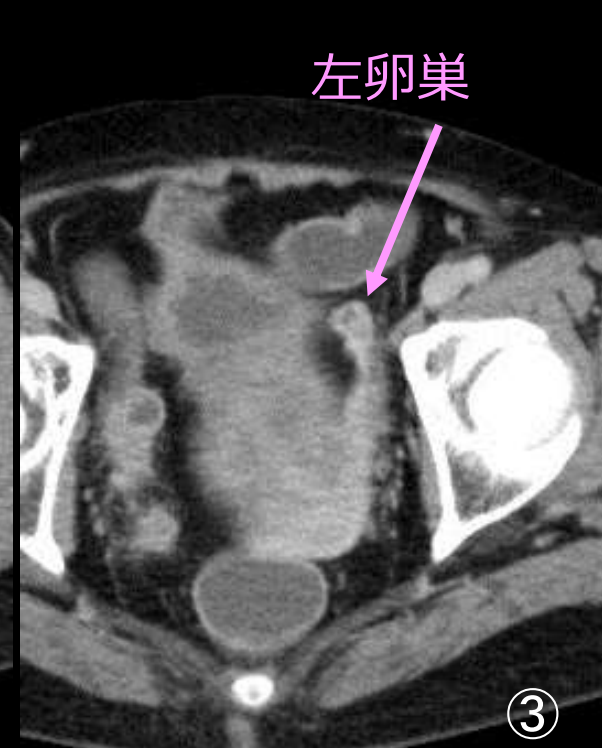

腹部CT(遅延相)

多房性嚢胞性腫瘍



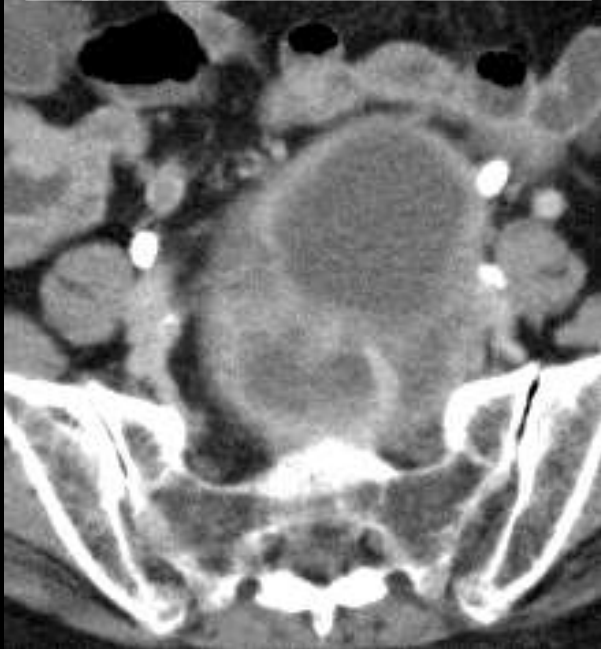

右卵巣嚢腫

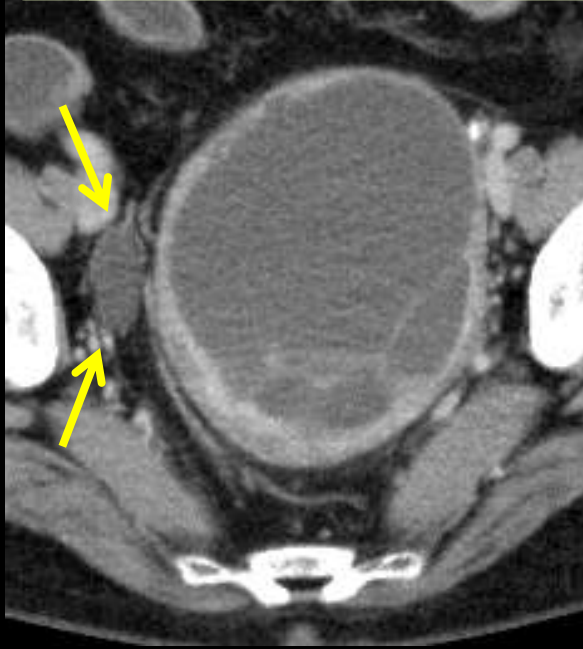

軽度萎縮した左卵巣



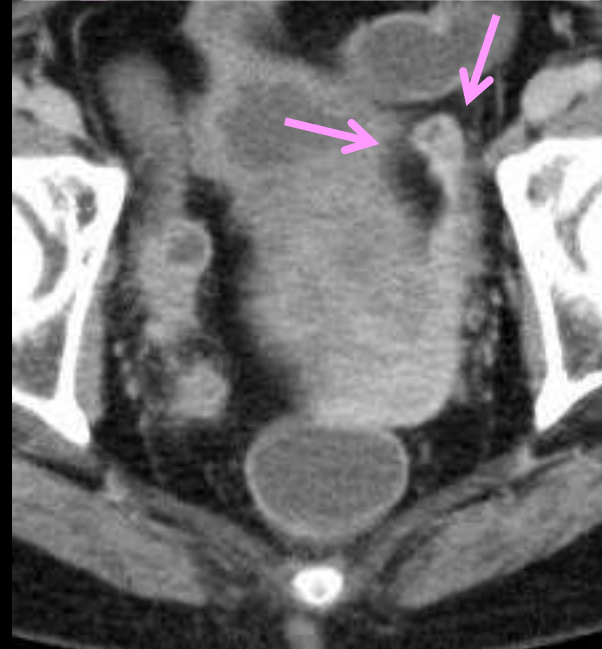

MRI

T2WI



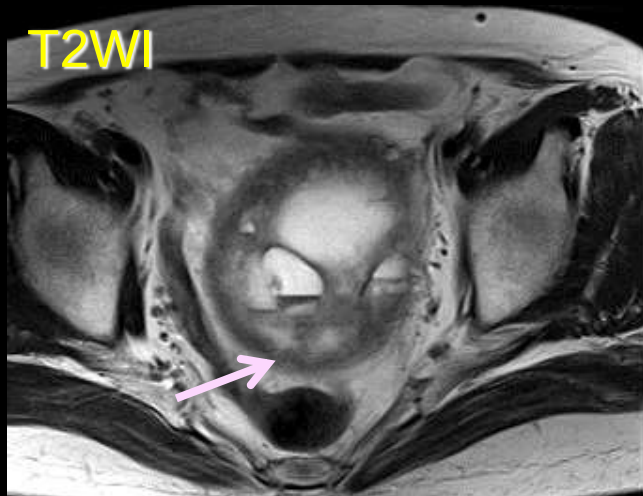

DWI (b=1000)



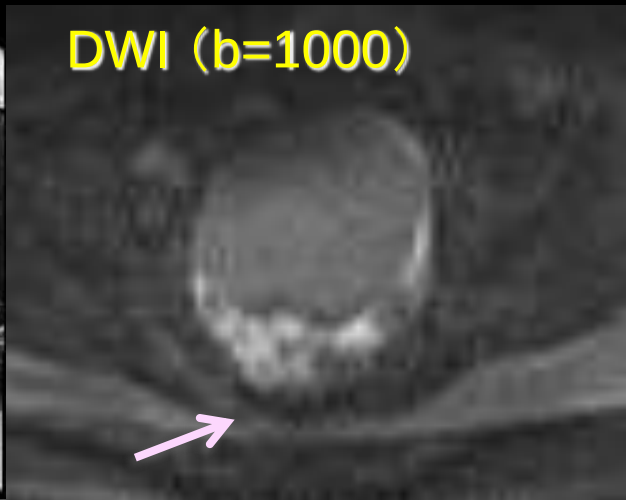

ADC map



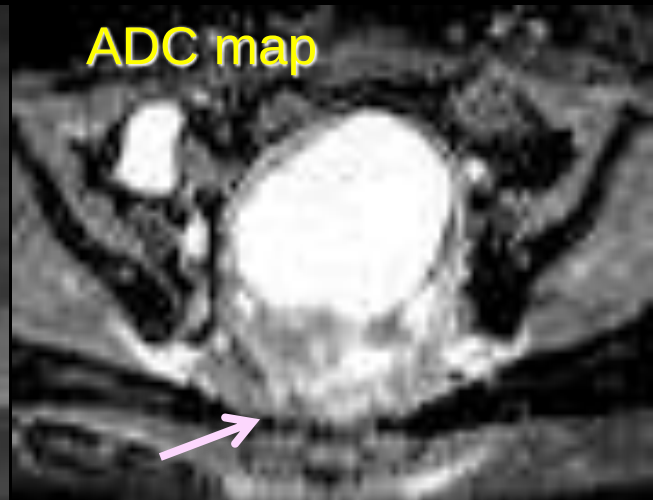

T2WI



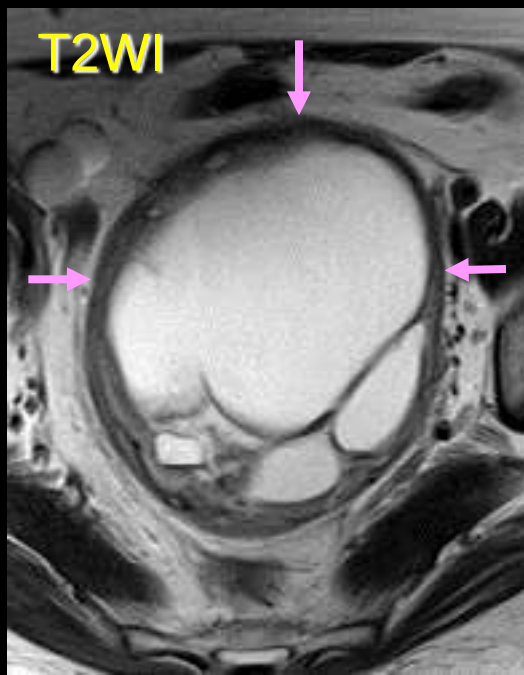

Gd-FS-
T1WI



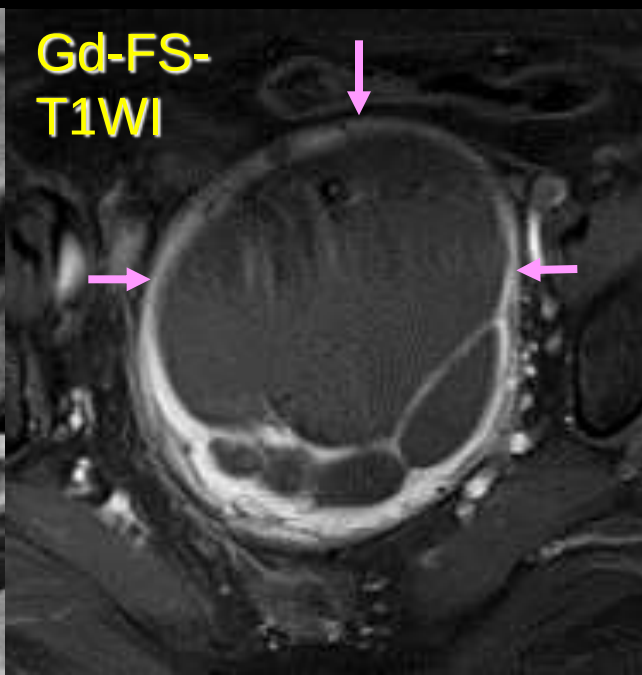

MRI T2WI 矢状断像、冠状断像、横断像

子宮との連続性なし

左第1仙骨神経との連続性が疑われる



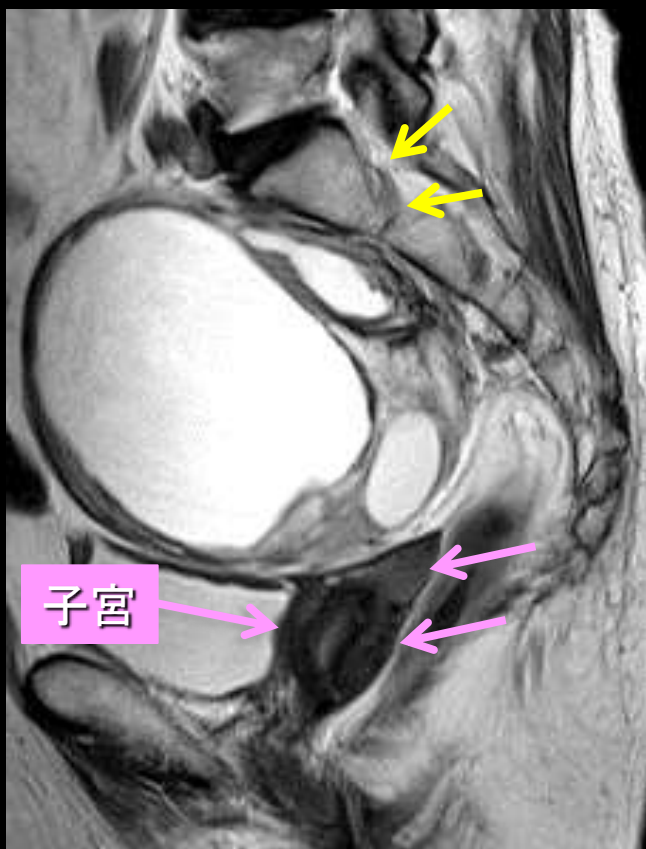

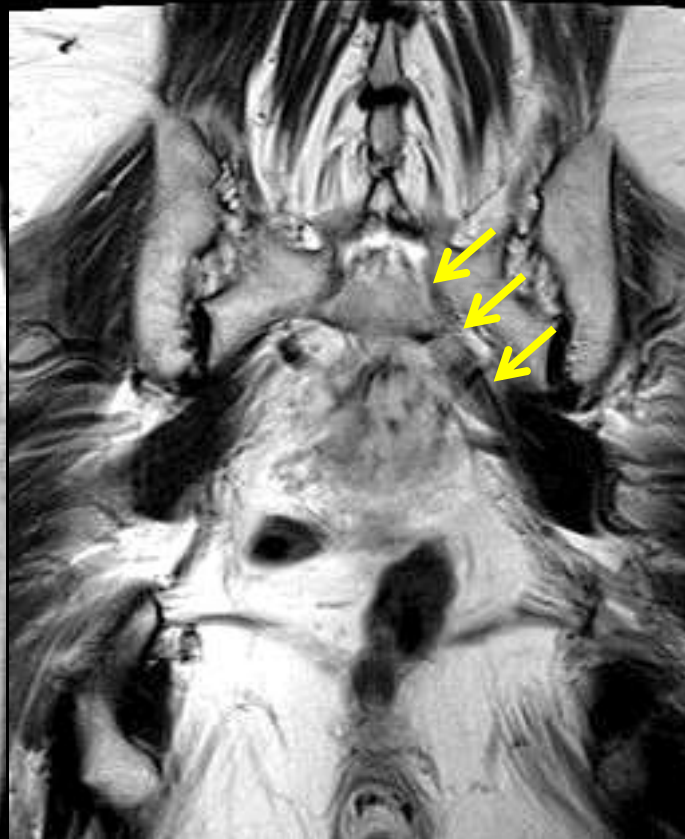

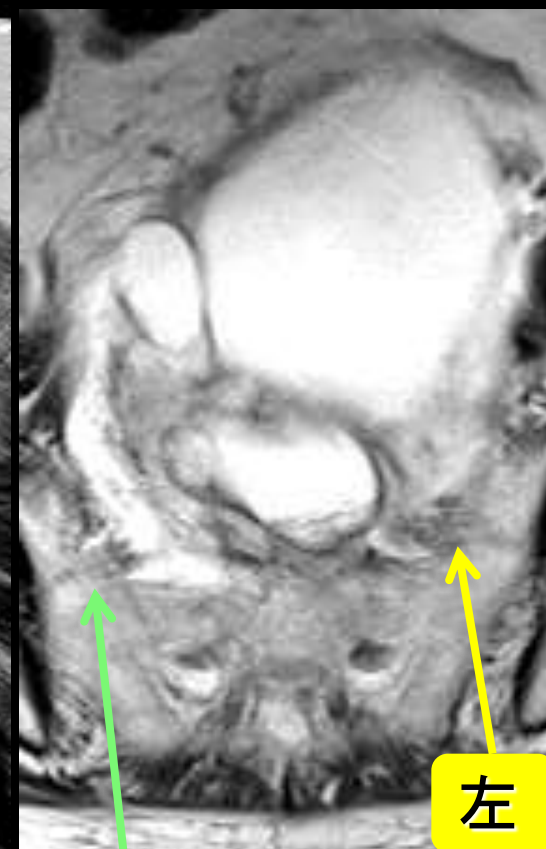

右第1仙骨神経

摘出標本

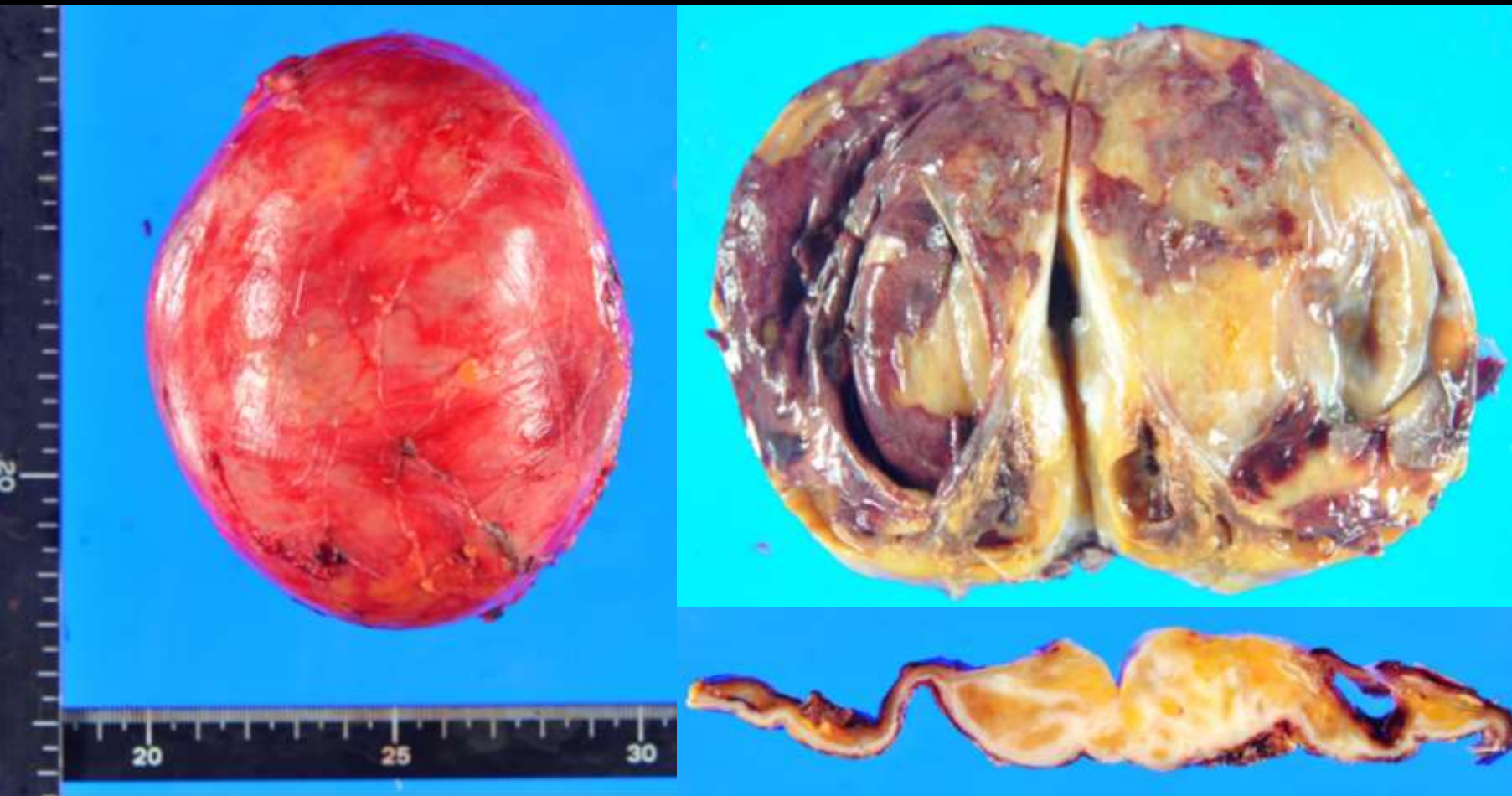

病理組織

ヘモジデリン沈着



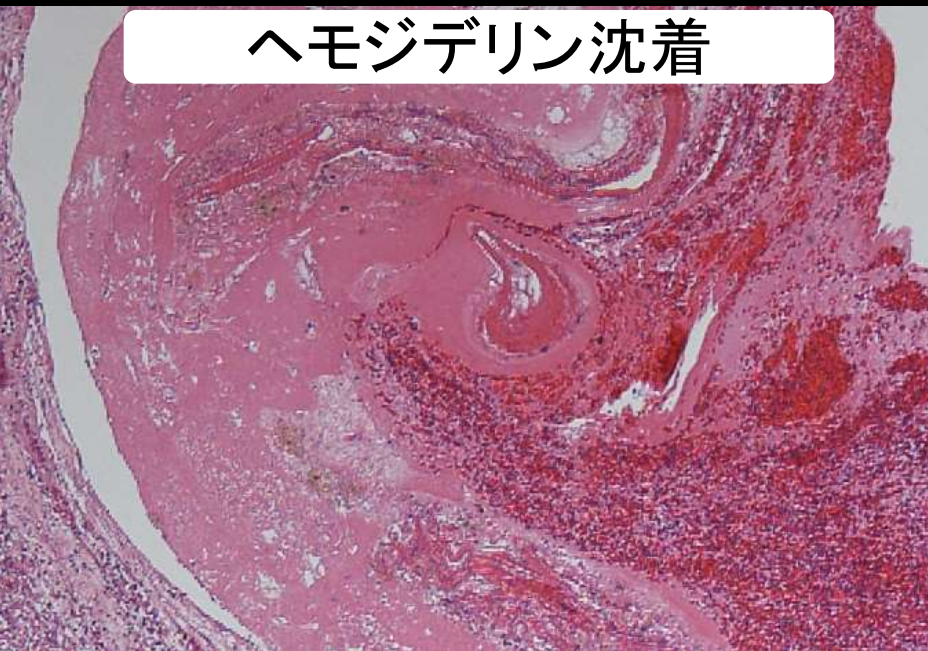

紡錘形細胞の索状配列



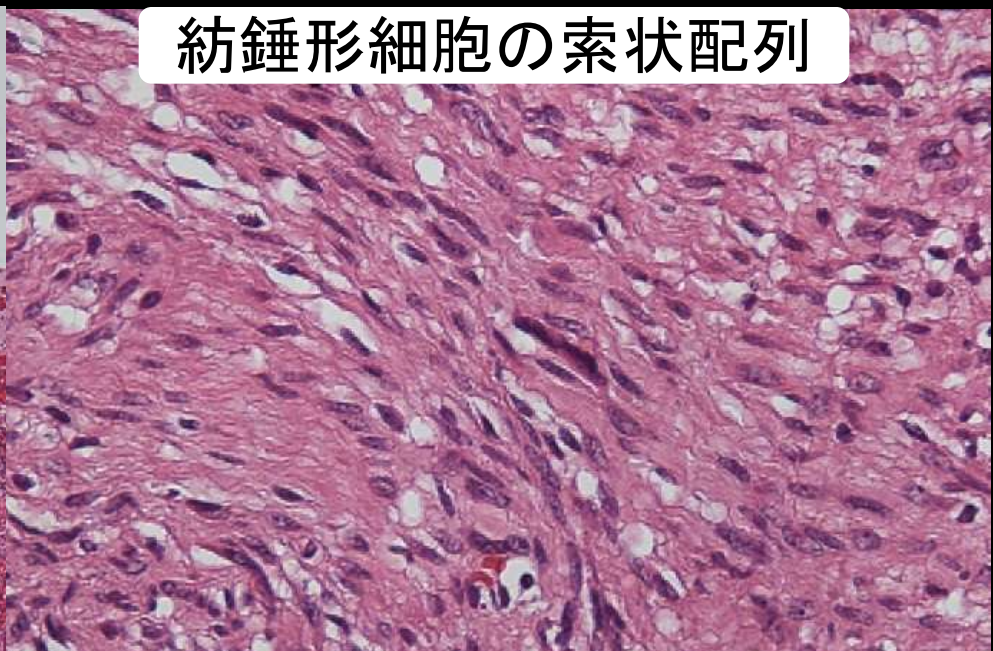

浮腫状基質の中に紡錘形細胞が粗に配列



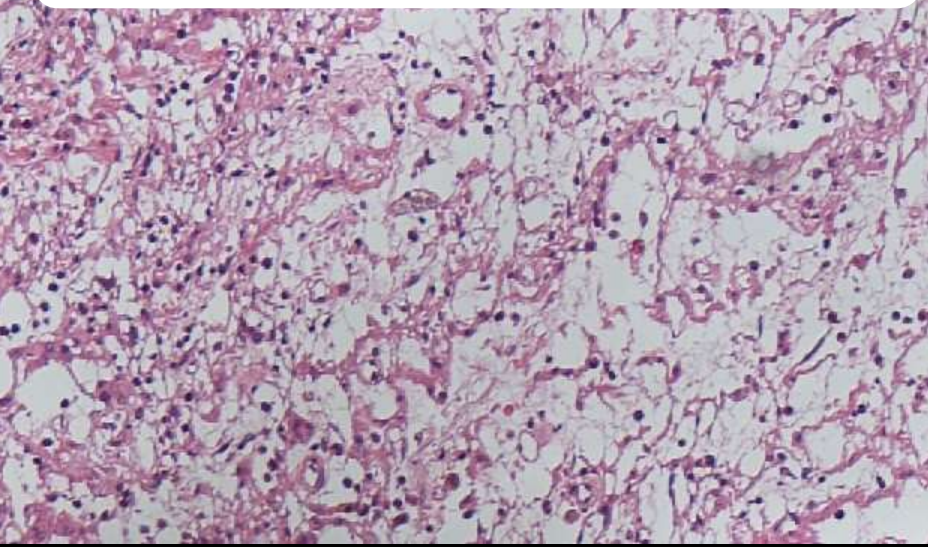

免疫染色S-100陽性

