初診時、腹部単純写真



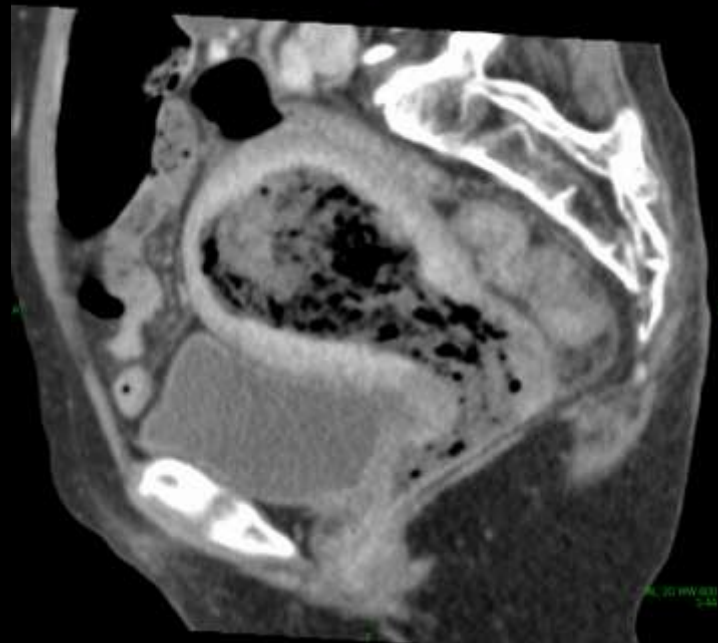

初診時、腹部造影CT



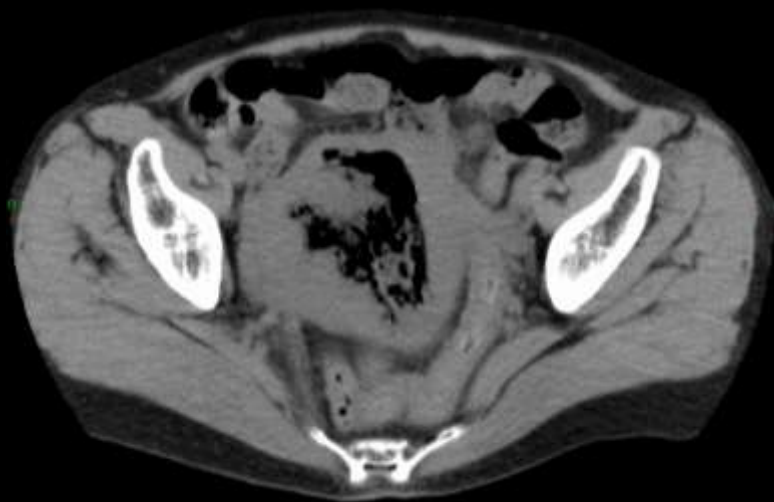

初診時、腹部単純CT



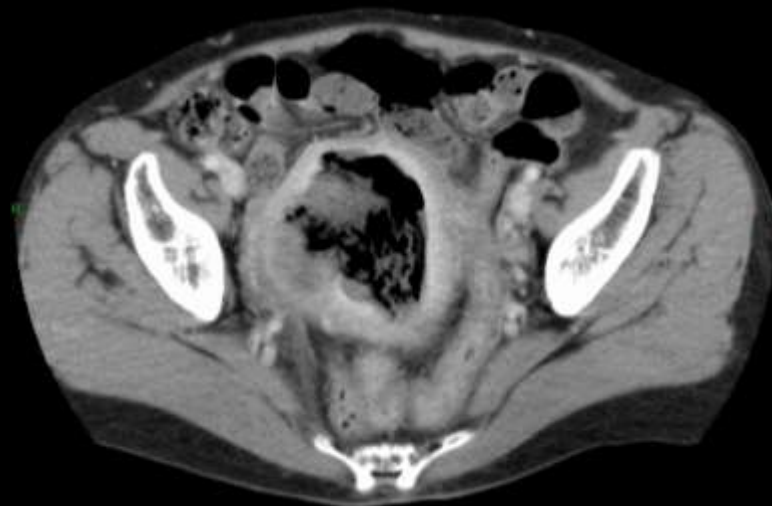

初診時、腹部造影CT



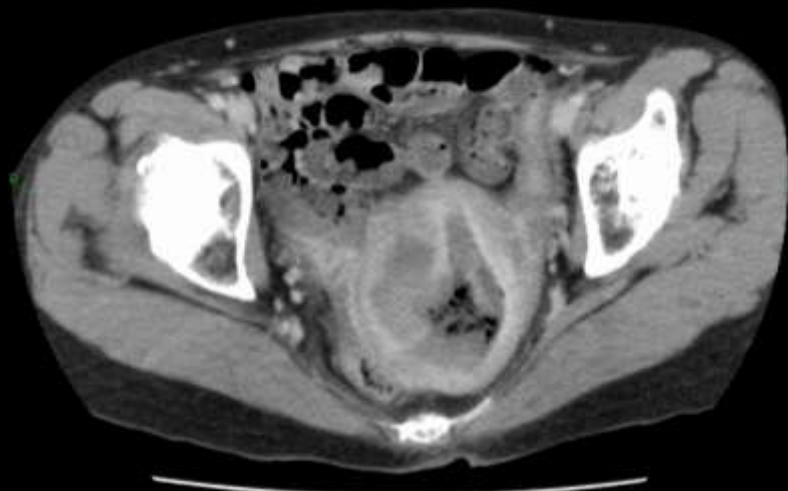

抗生剤投与1週間後、腹部造影CT
 WBC 6,000 / μ L (Seg 81.4%)、CRP 1.2 mg/dl



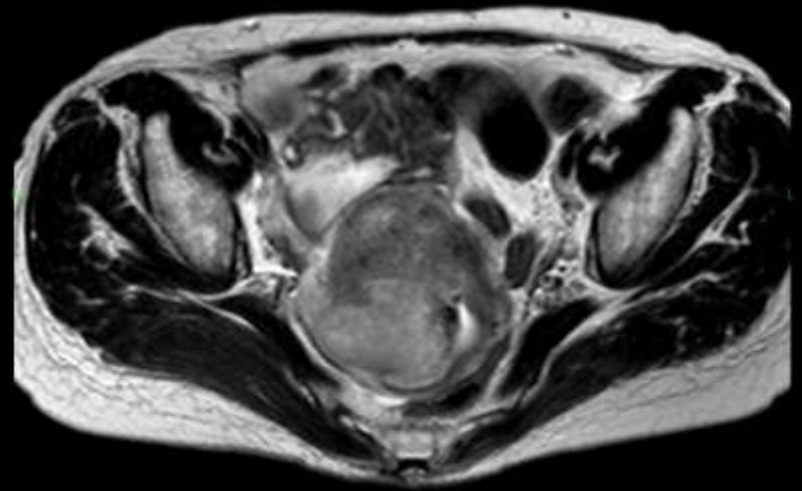

抗生剤投与3週間後、MRI T2WI



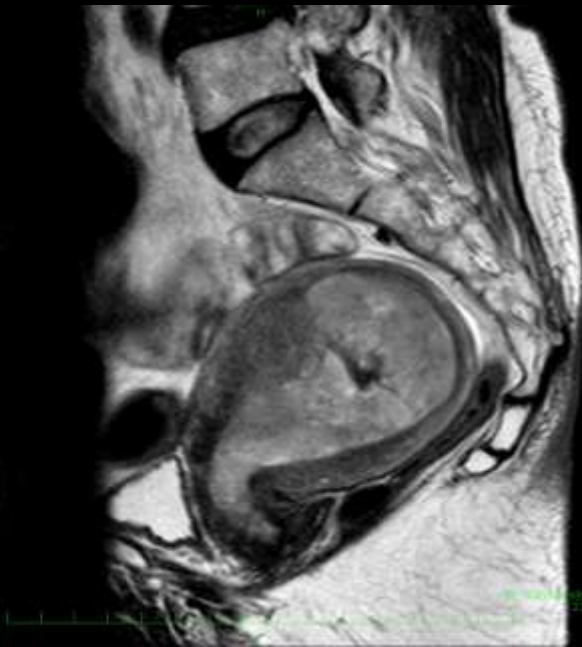

抗生剤投与3週間後、MRI T2WI



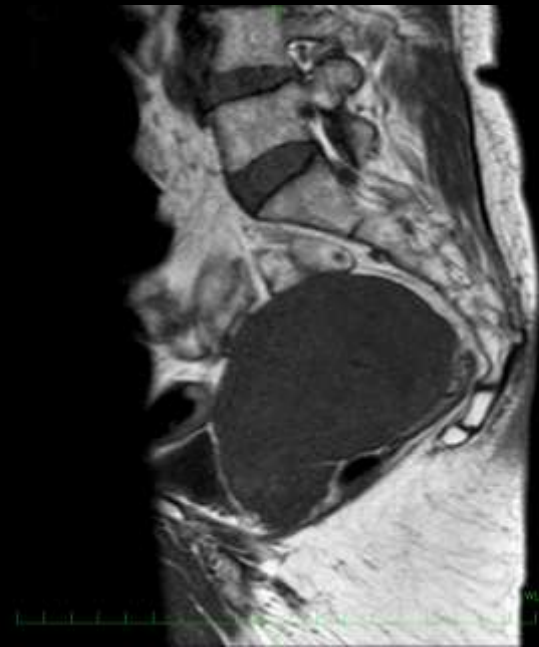

抗生剤投与3週間後、MRI T1WI



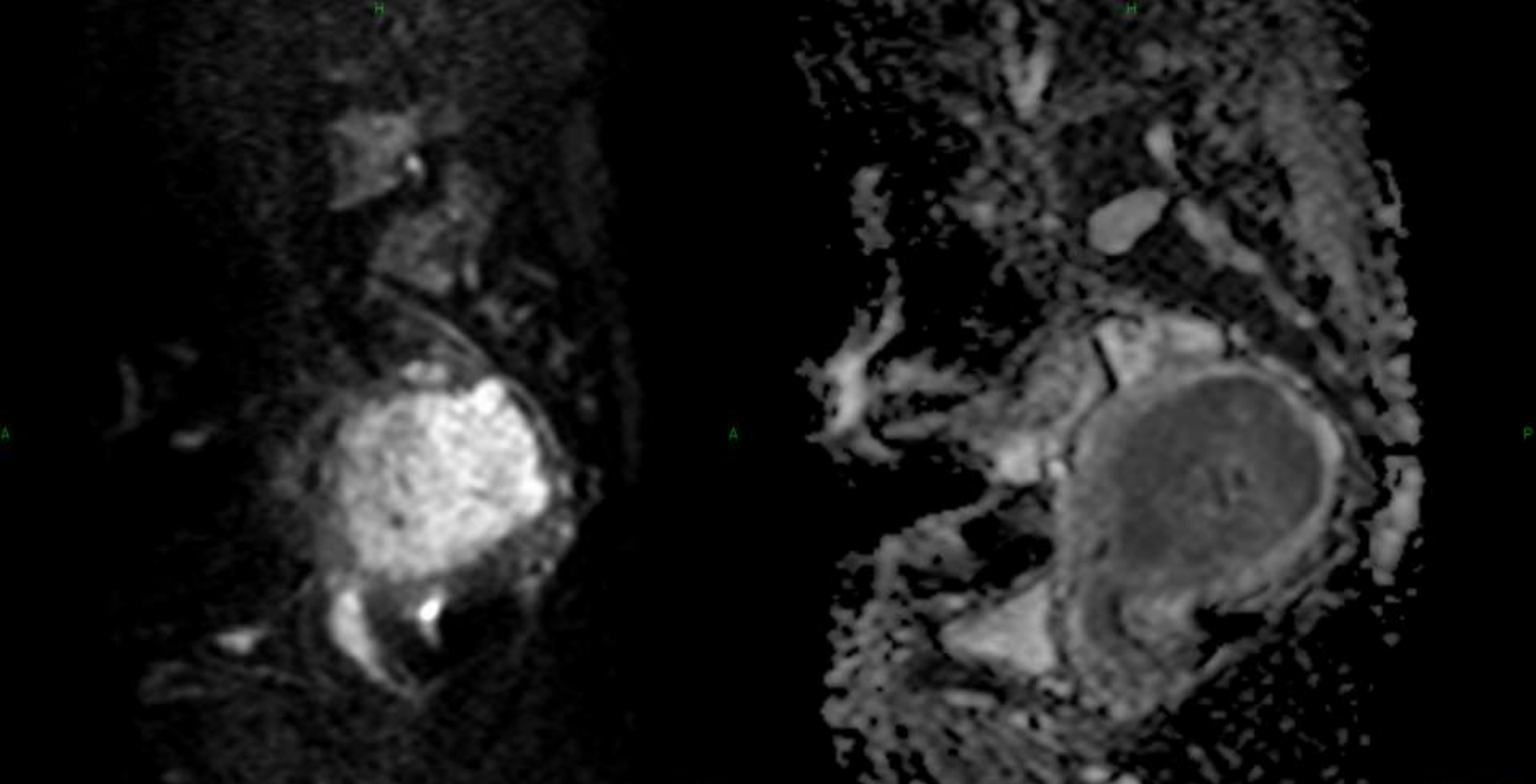

抗生剤投与3週間後、MRI DWI(右)、ADC(左)