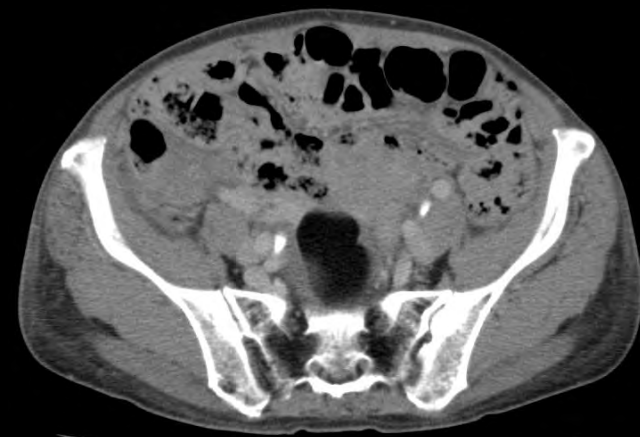
ge: 95 of 130

IM95 SE5

cm



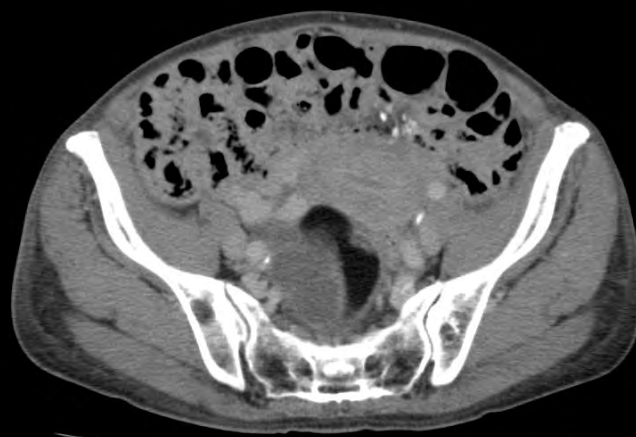

Page: 97 of 130

IM97 SE5

cm

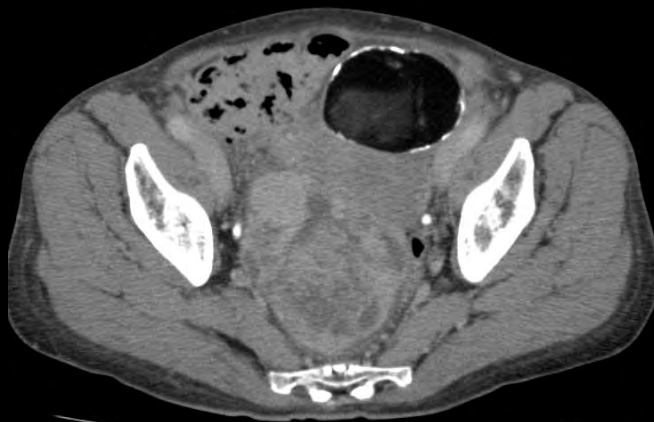

IM103 SE5



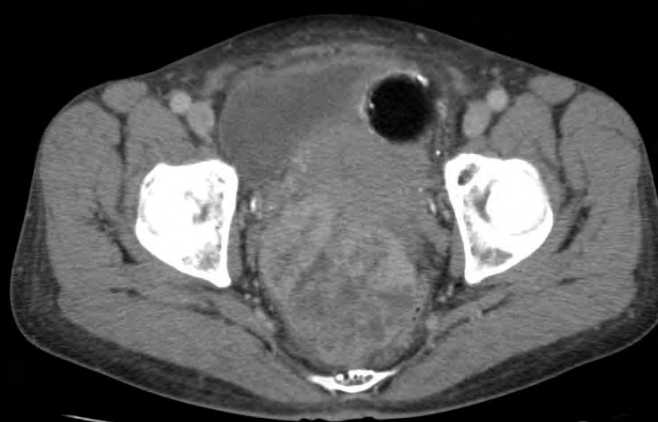

IM107 SE5

骨盤部造影CT:軸位断



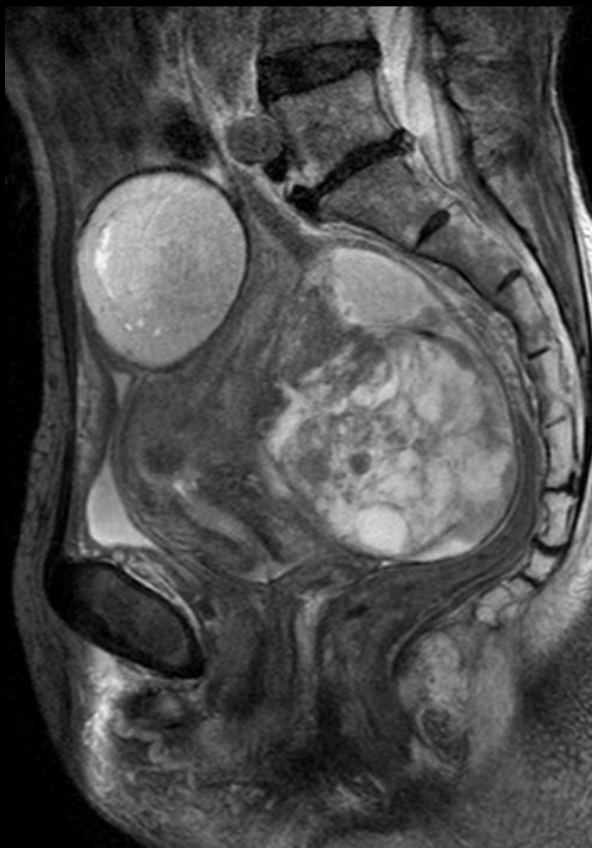

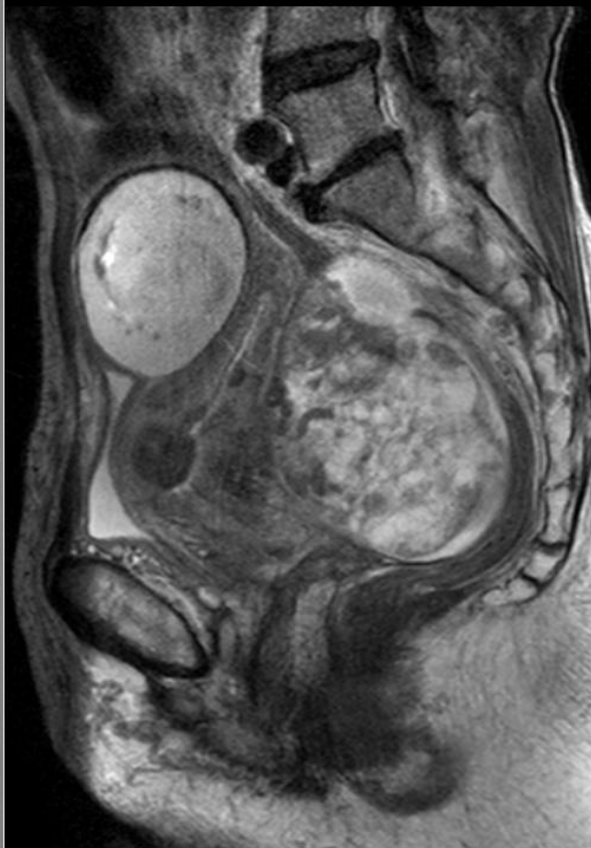

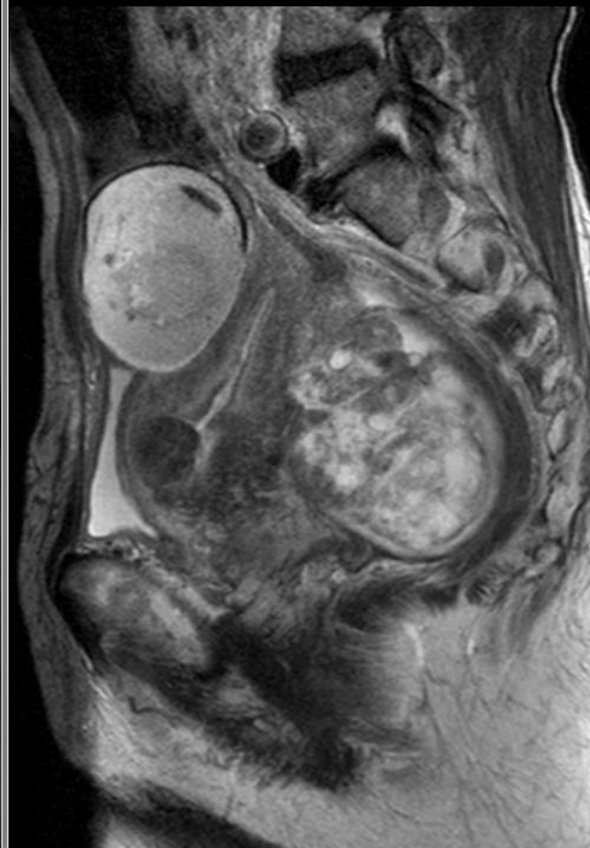

骨盤部MRI:軸位断 T2WI

T2WI



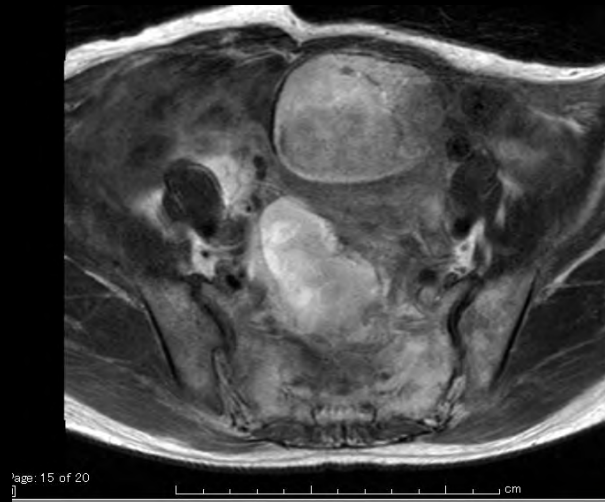

T1WI



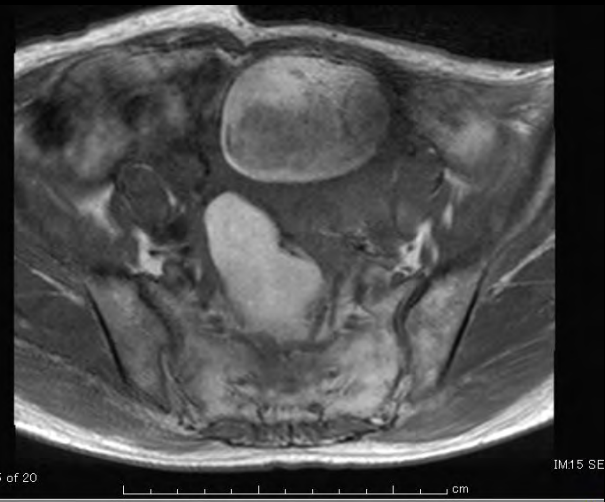

fsT1WI

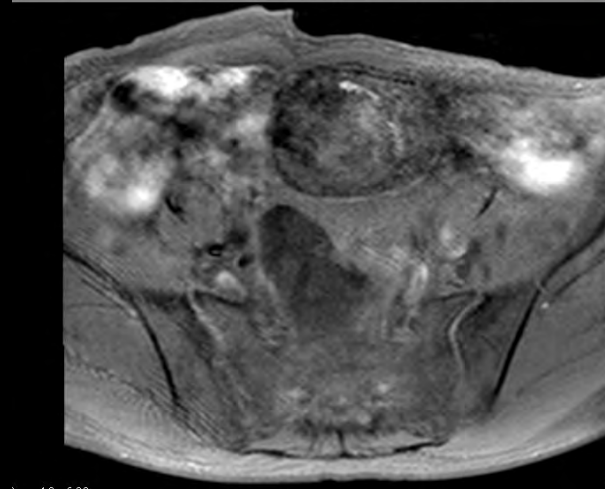

造影fsT1WI

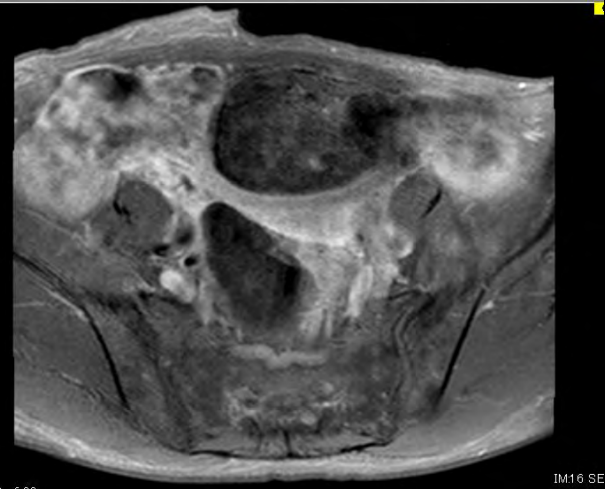

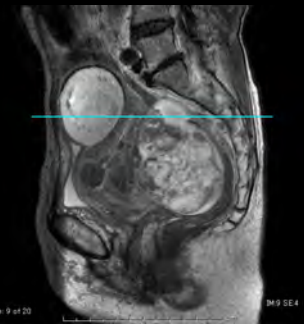

骨盤部MRI:軸位断

T2WI



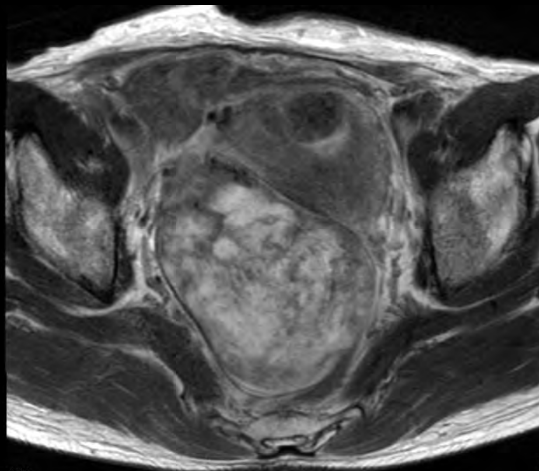

T1WI



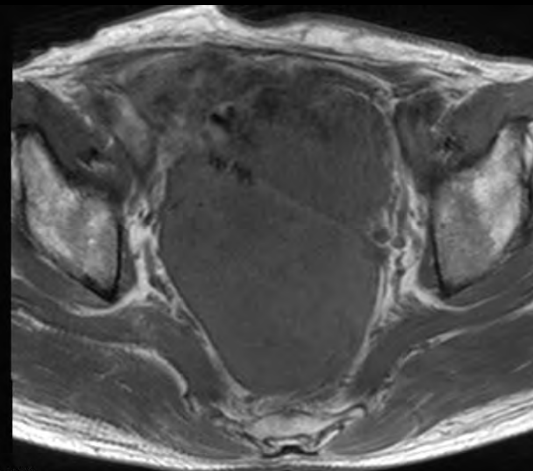

fsT1WI



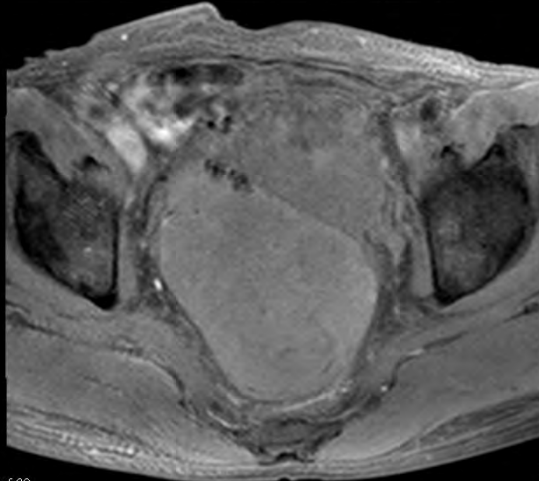

造影fsT1WI

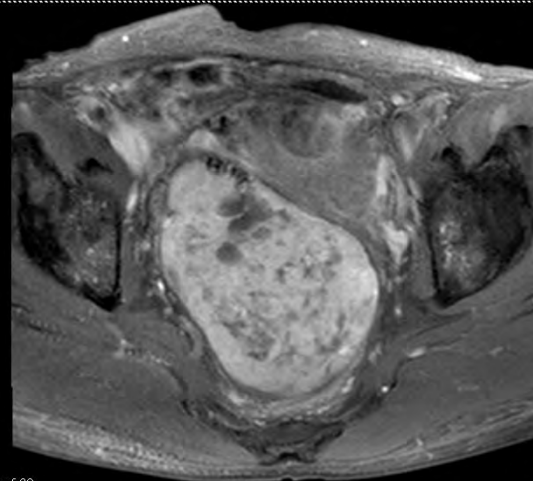

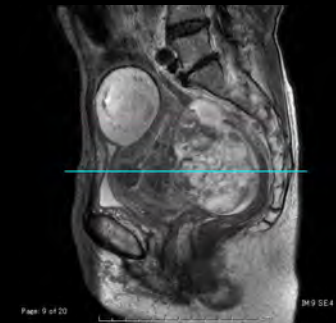

骨盤部MRI:軸位断



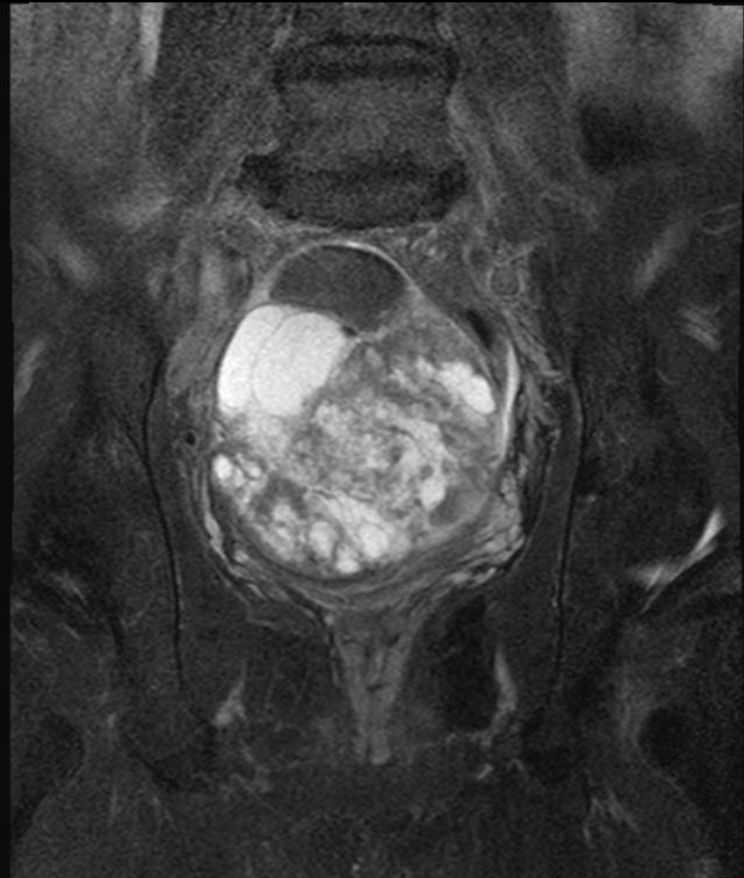

IM15 SE5

fsT2WI



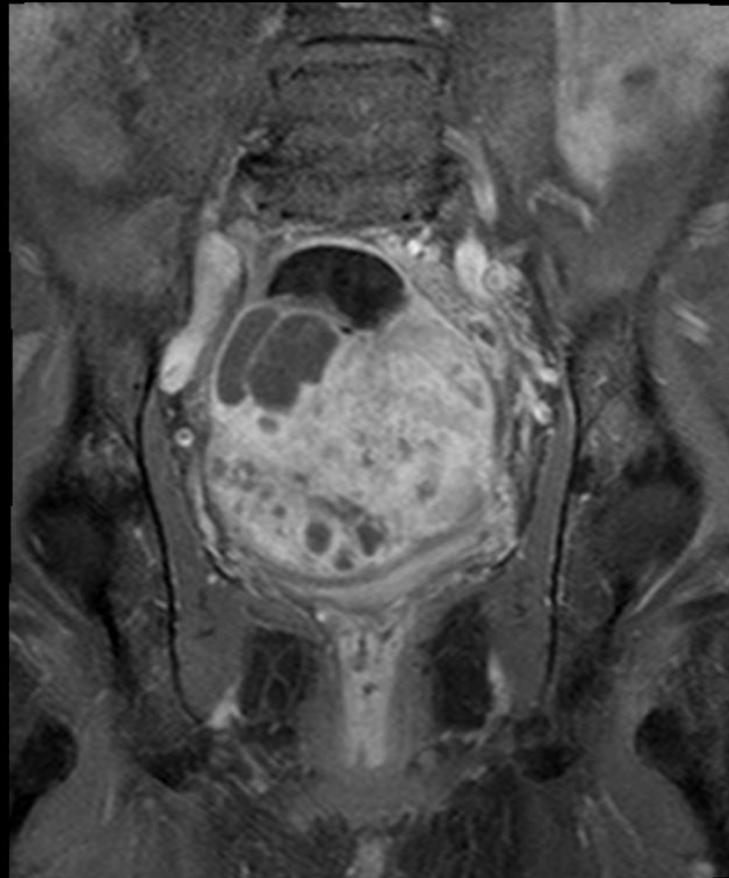

IM16 SE4

造影fsT1WI



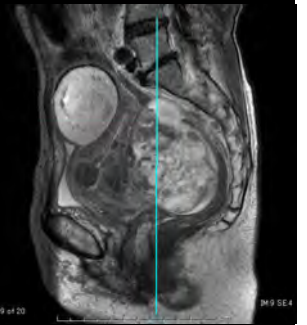

骨盤部MRI: 冠状断