

骨盤単純写真

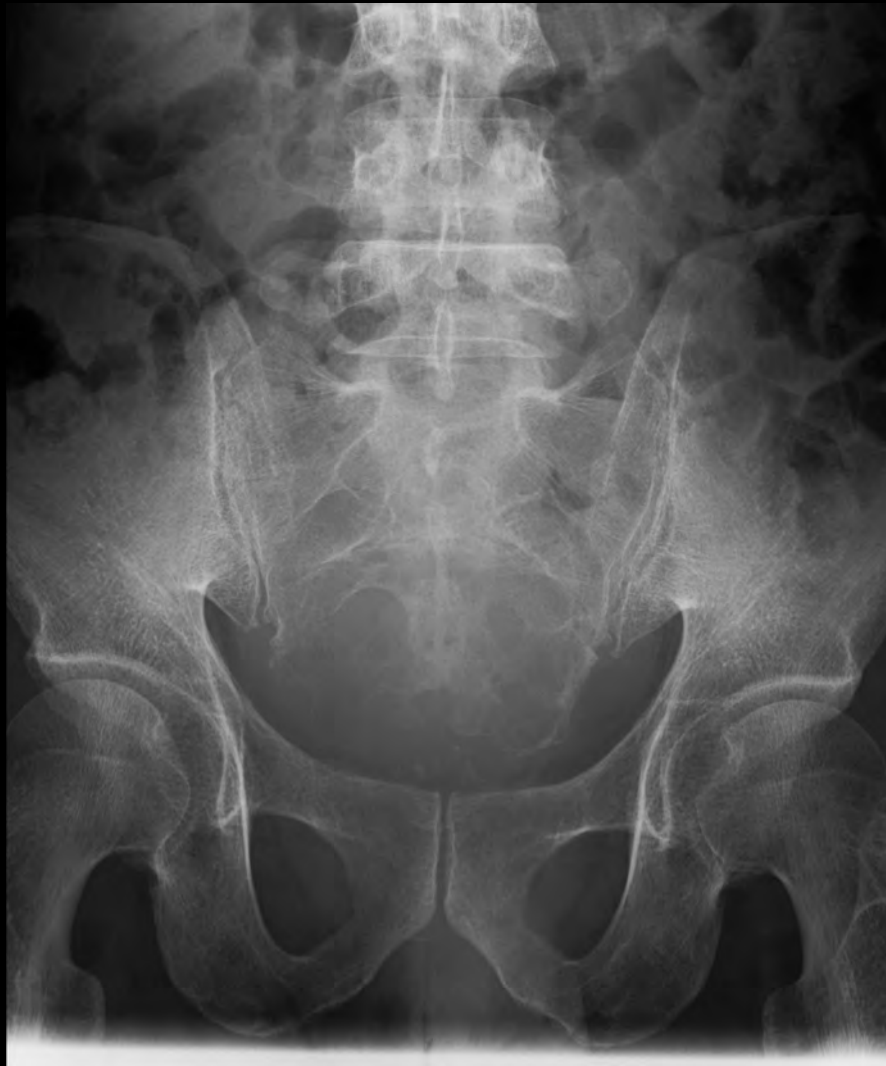

正面像

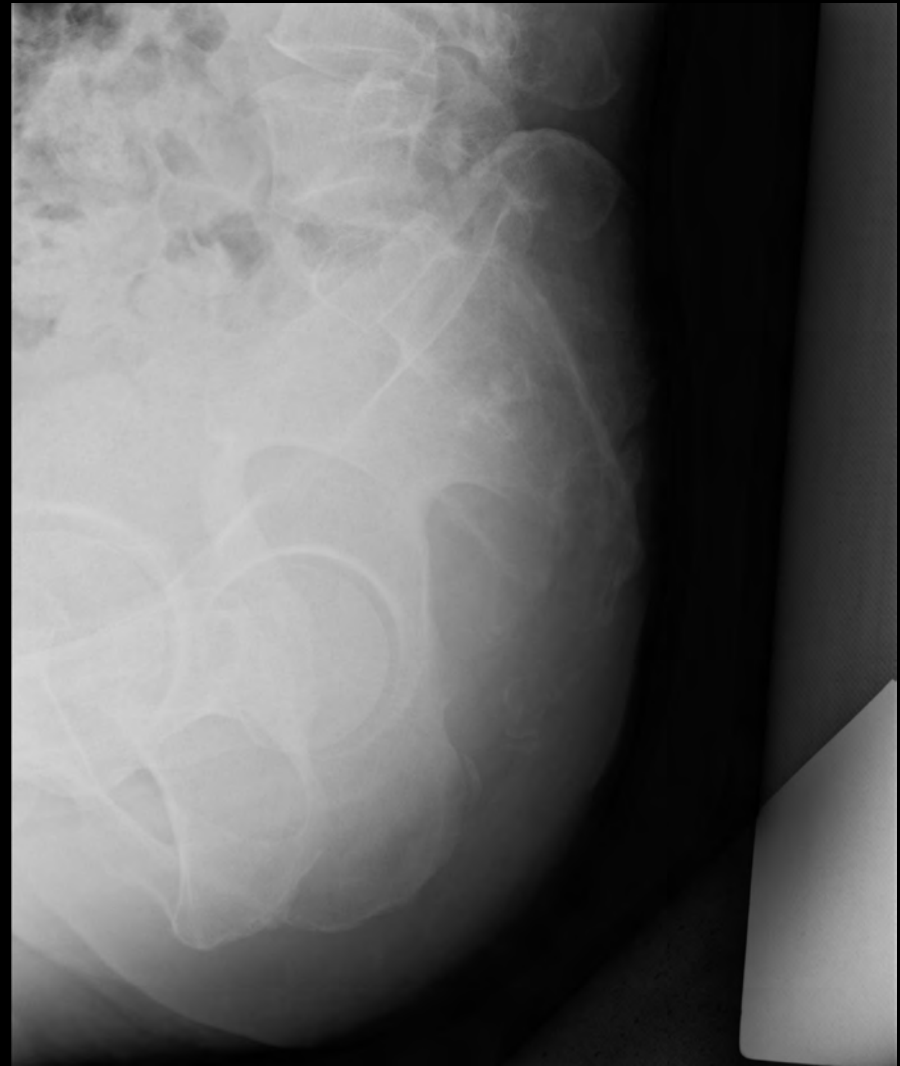

側面像

骨盤CT



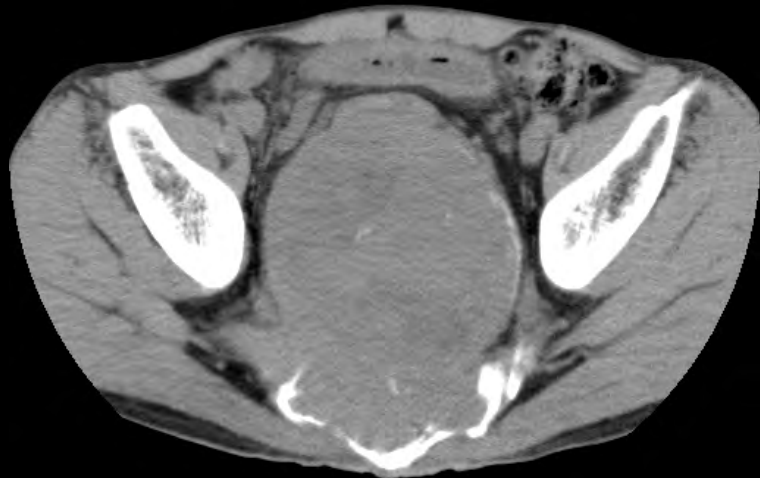

単純CT

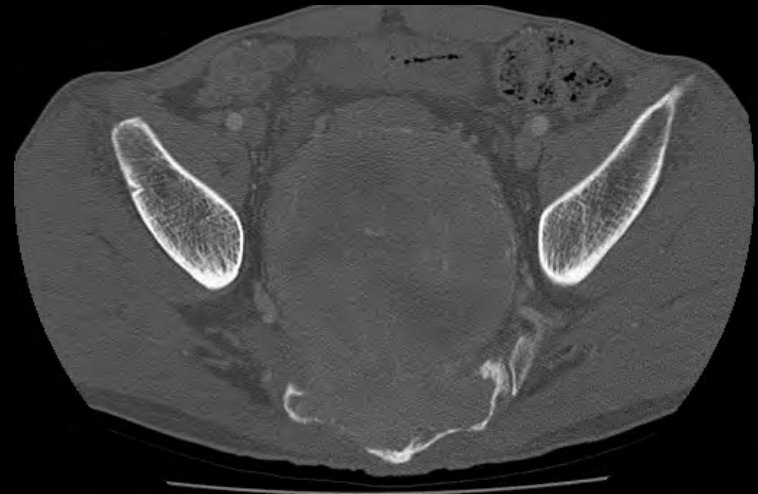

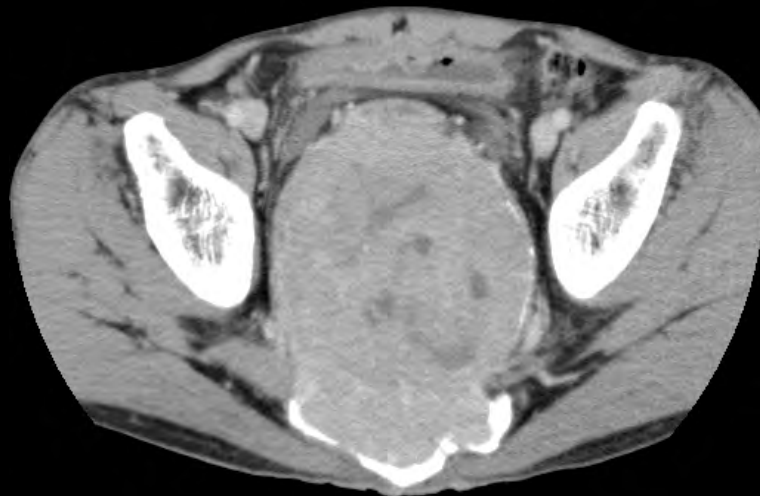

造影CT

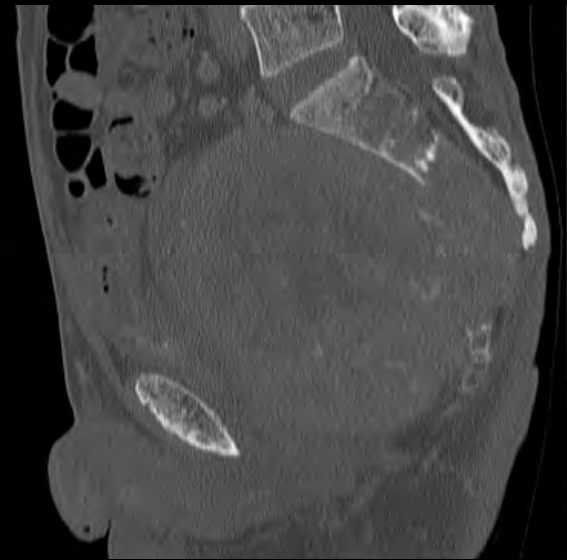

骨条件(造影CT)

骨盤MRI



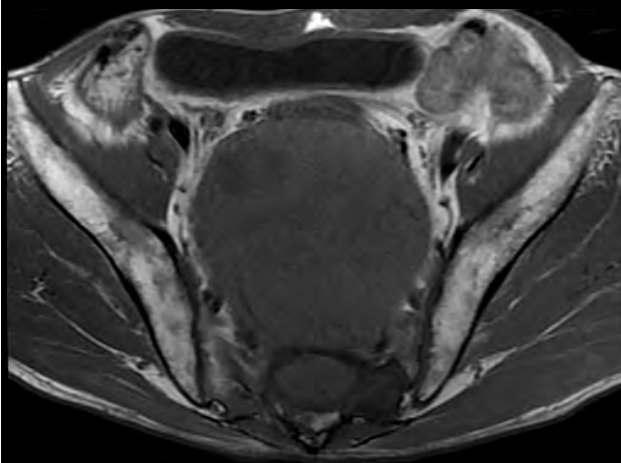

T1強調像



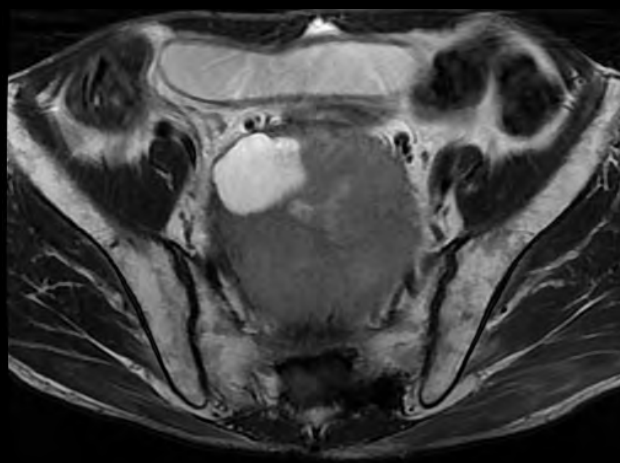

T2強調像

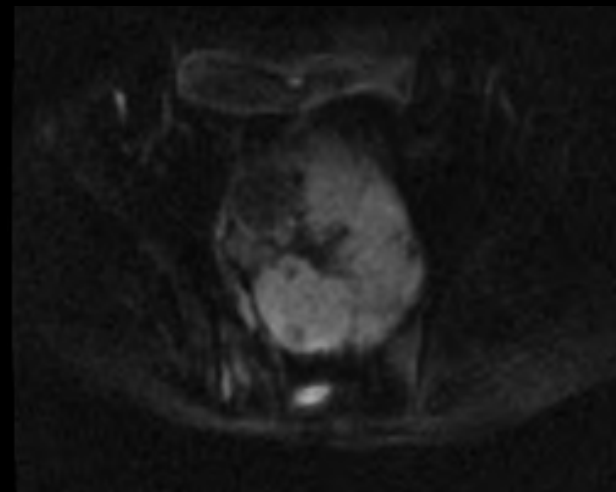

拡散強調像

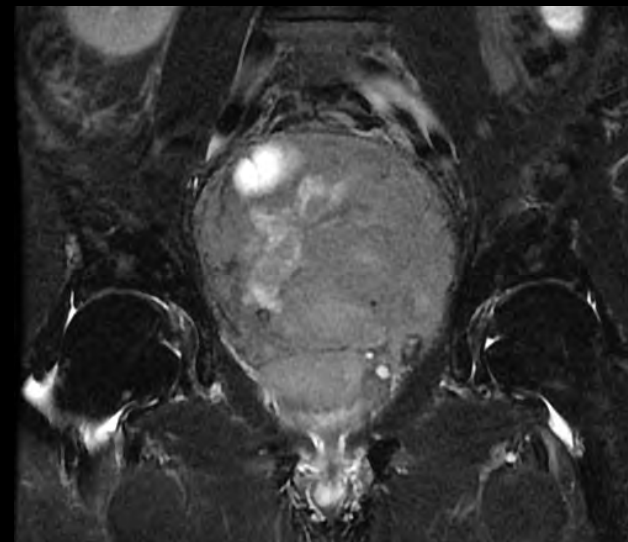

脂肪抑制T2強調像 冠状断

骨盤MRI(造影)



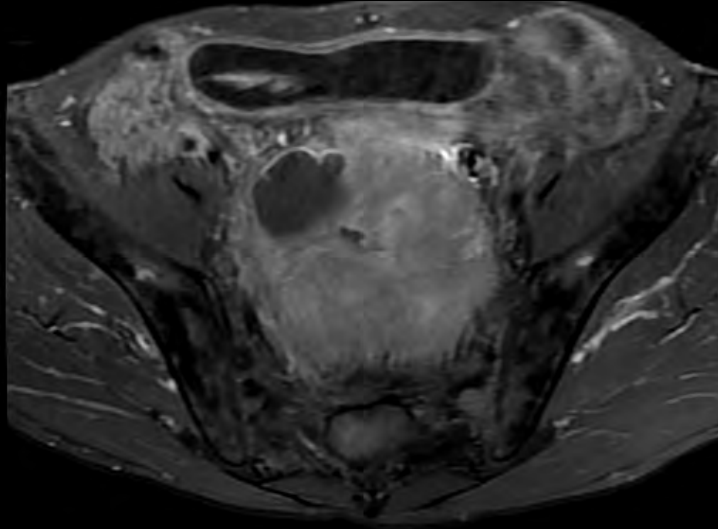

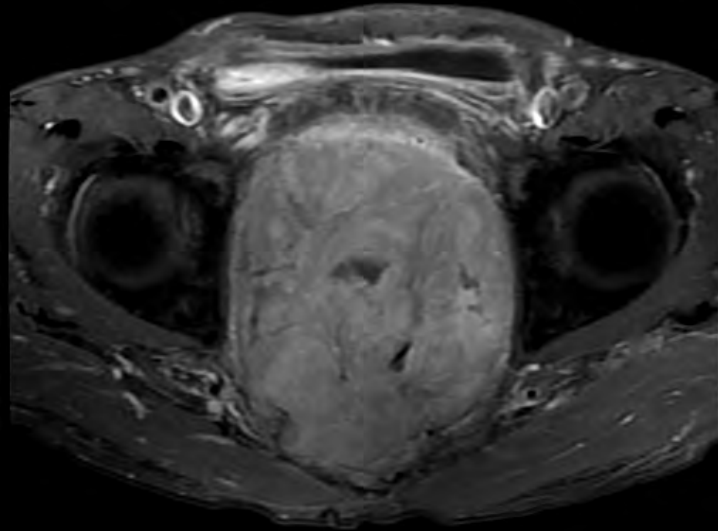

造影後T1強調像 水平断



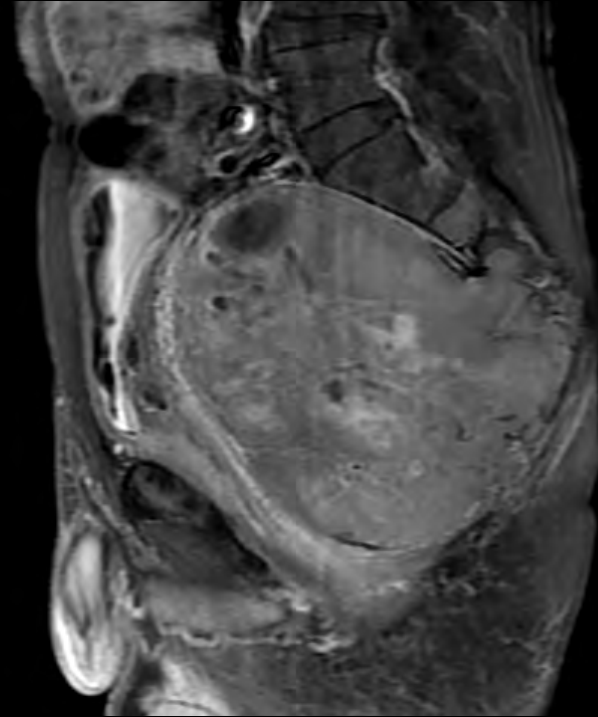

造影後T1強調像 矢状断