単純写真(ポータブル)

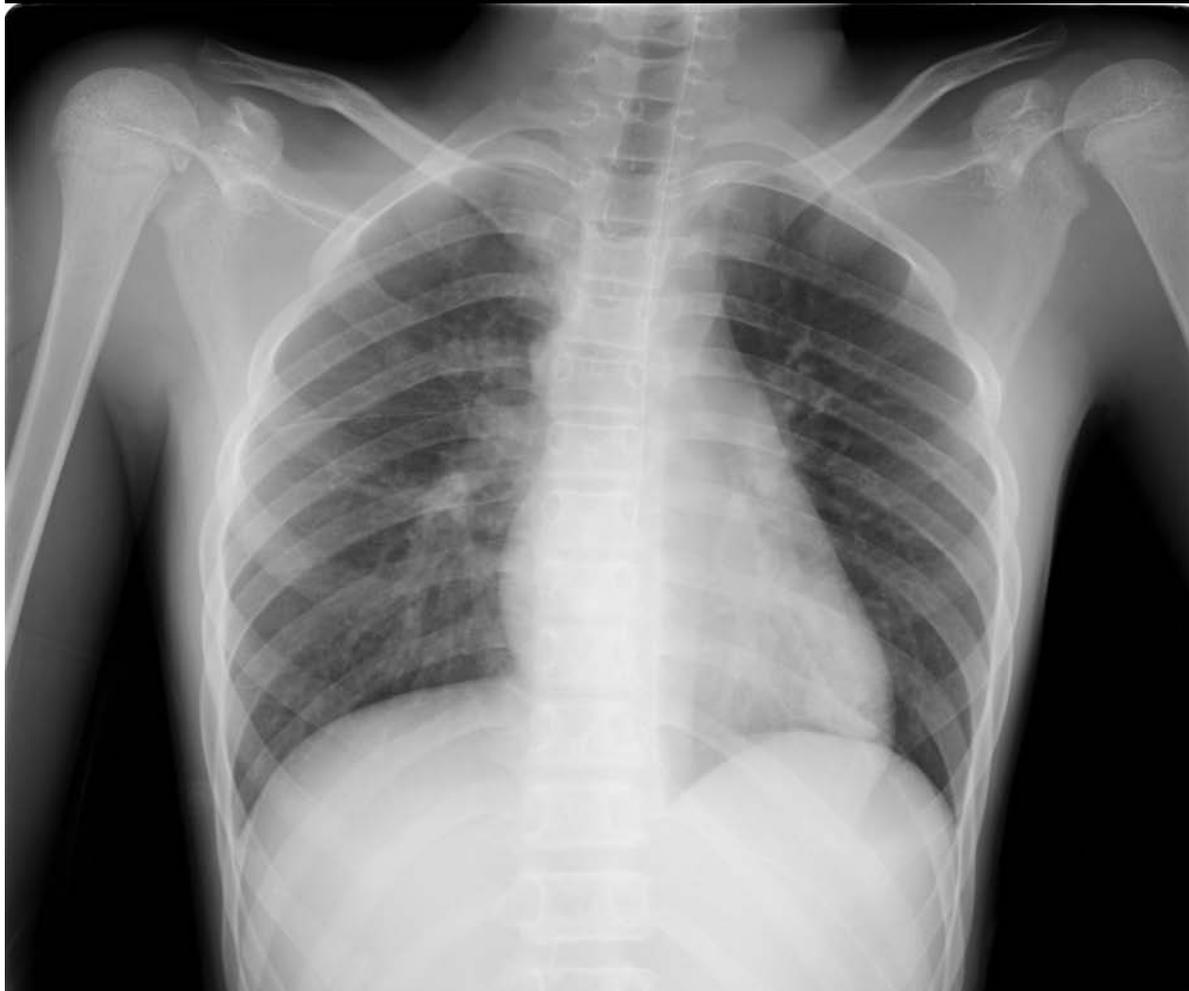

胸部(臥位AP)



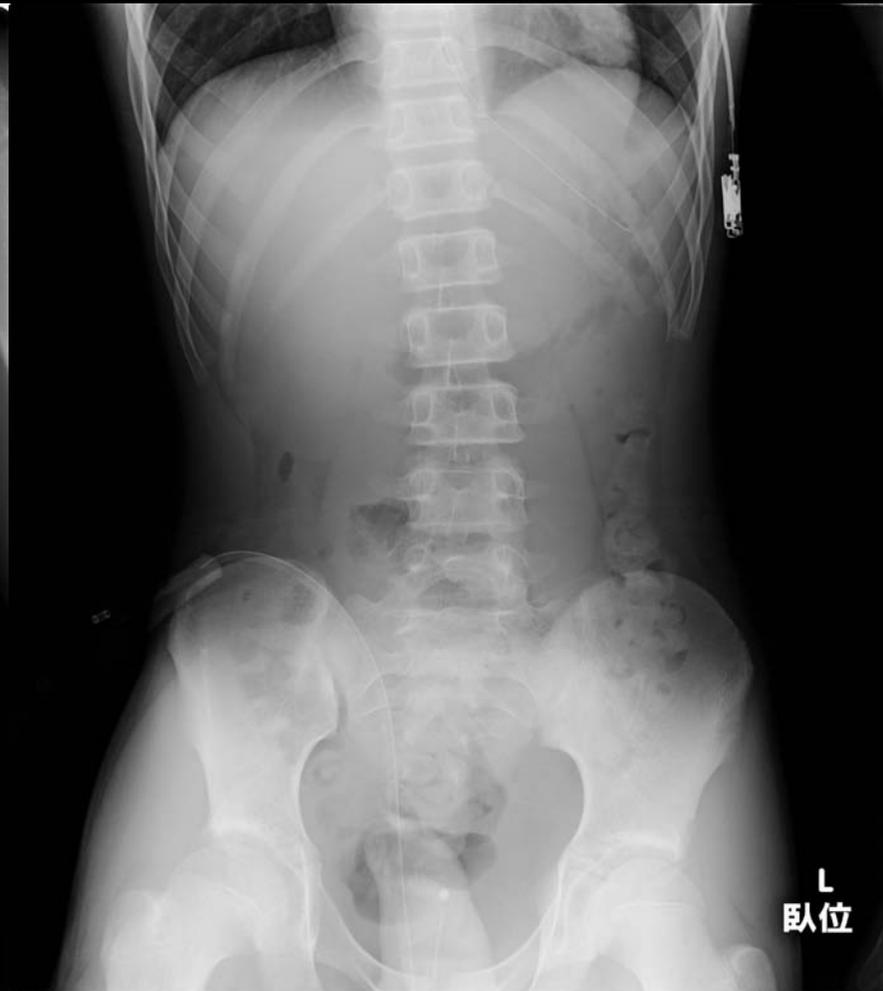

腹部(臥位AP)

MRI (発症から3時間後)



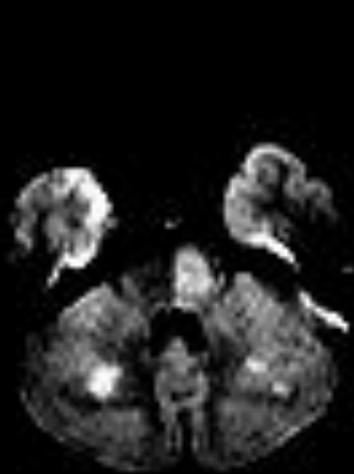

DWI



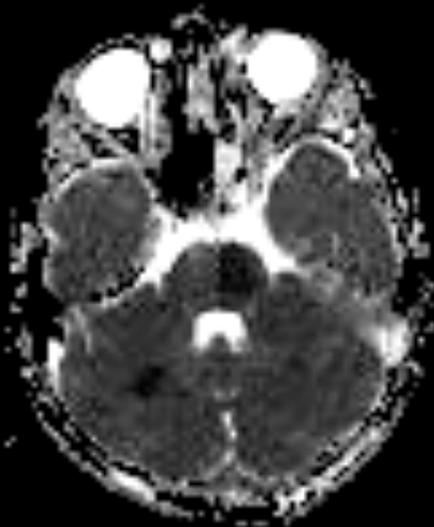

ADC



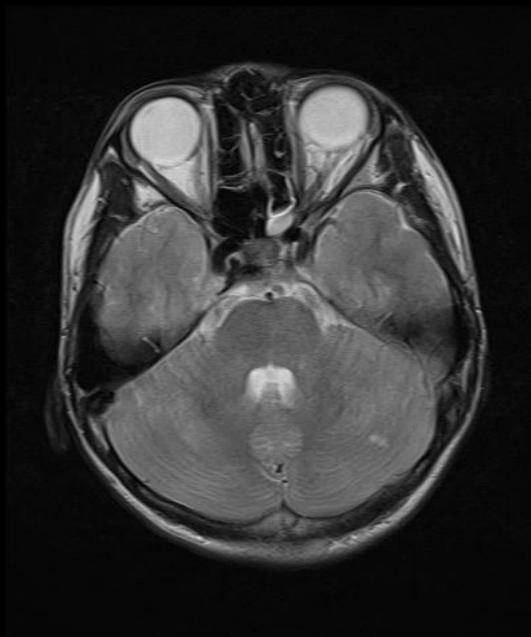

T2WI

その他の部位のDWI



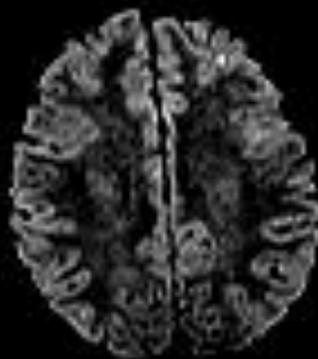

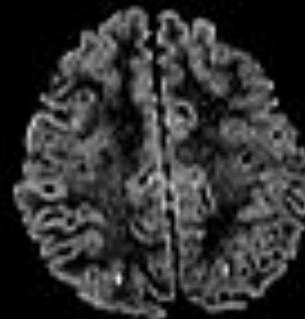

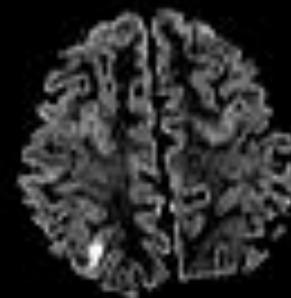

MRA

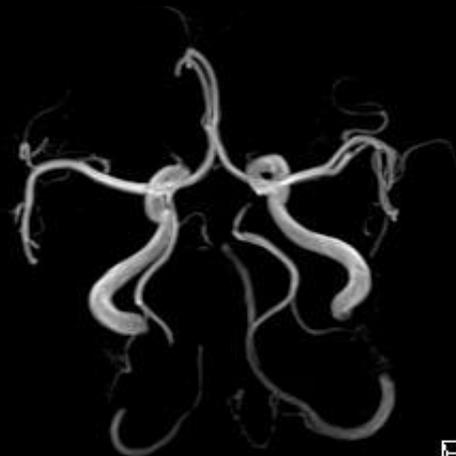

全体像



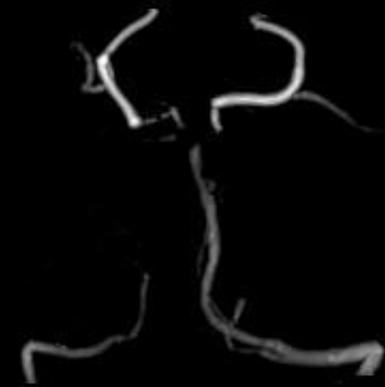

後方循環

CT Angiography (MRIと同日)



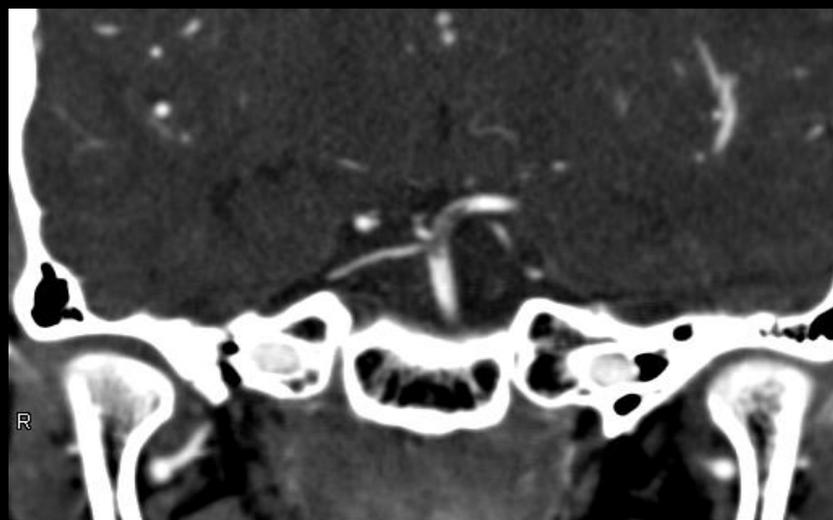

脳底動脈のMPR冠状断

