

# 単純XP

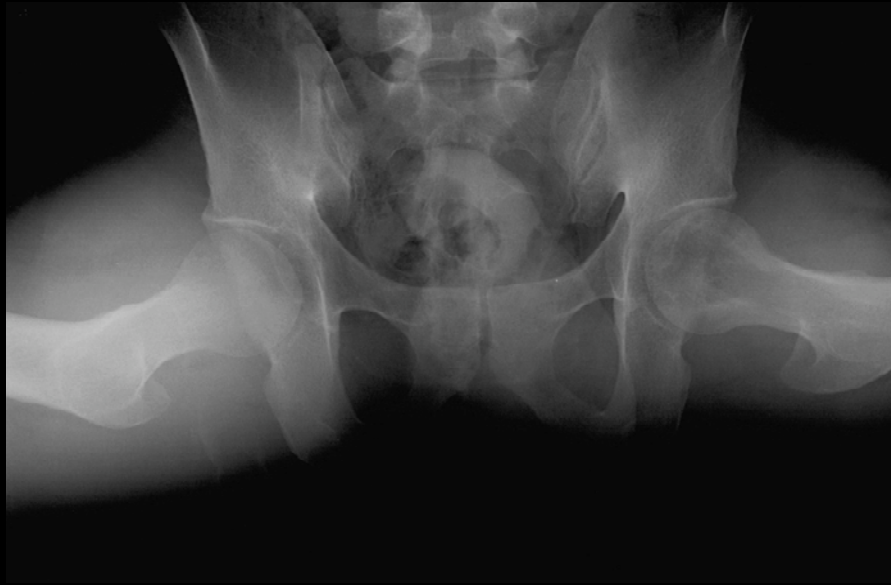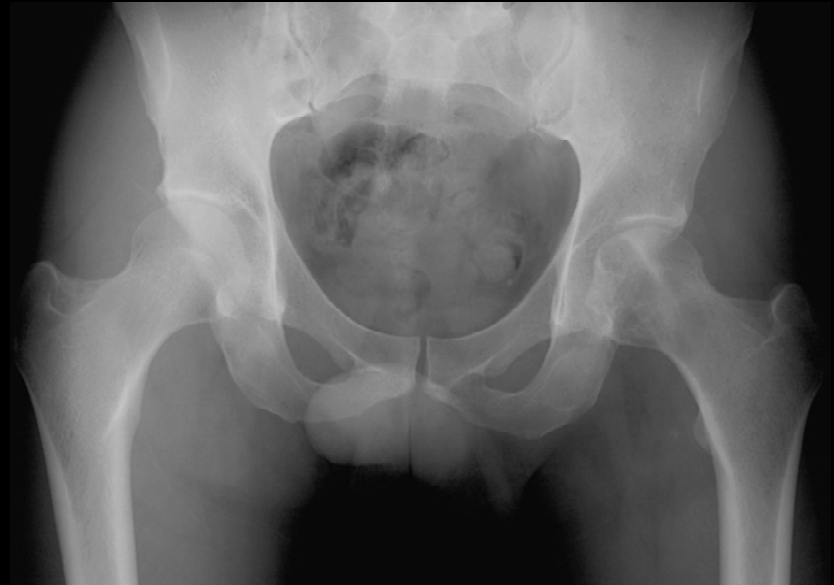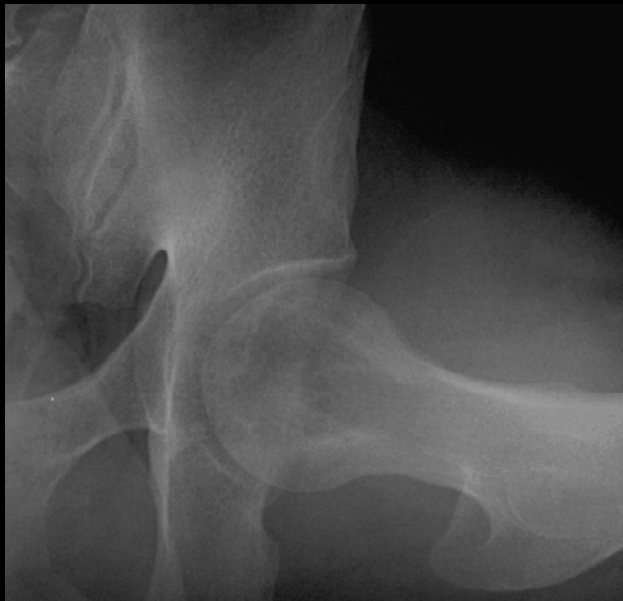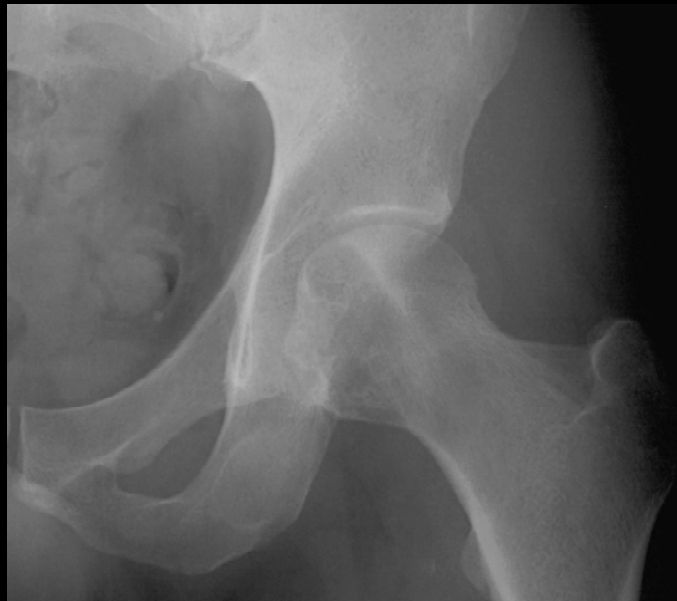

## 単純CT

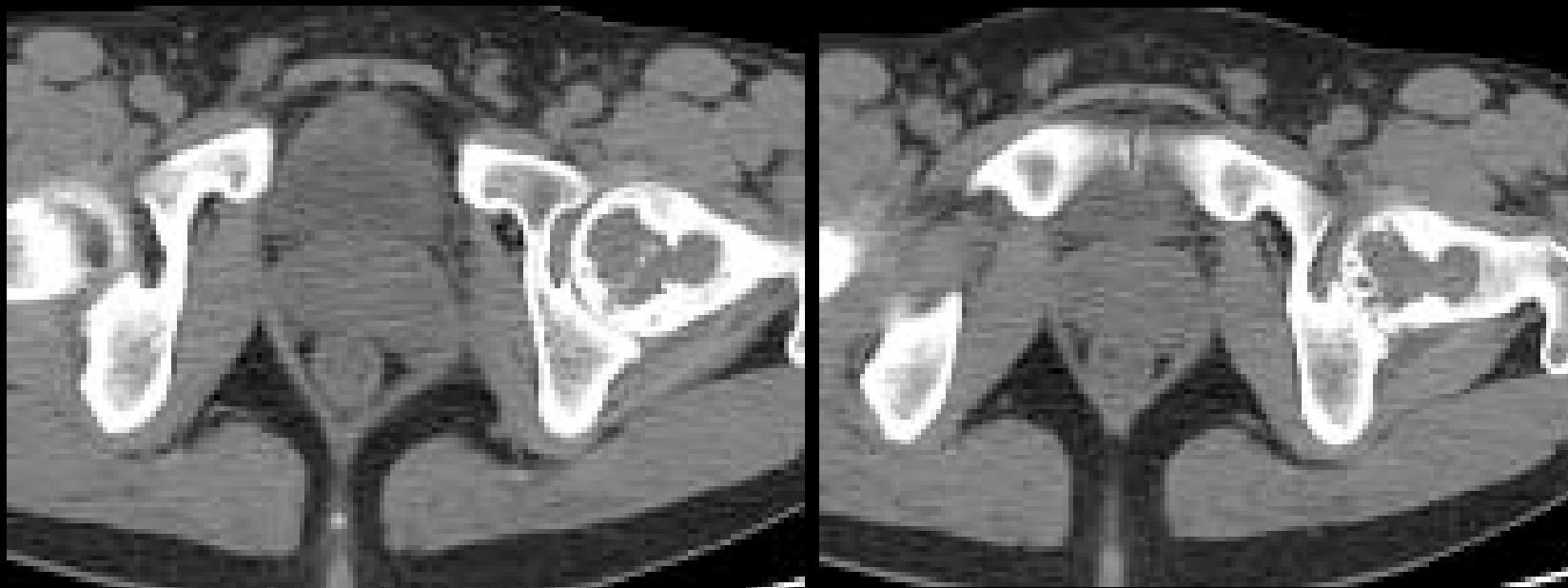

## 単純CT 骨条件画像

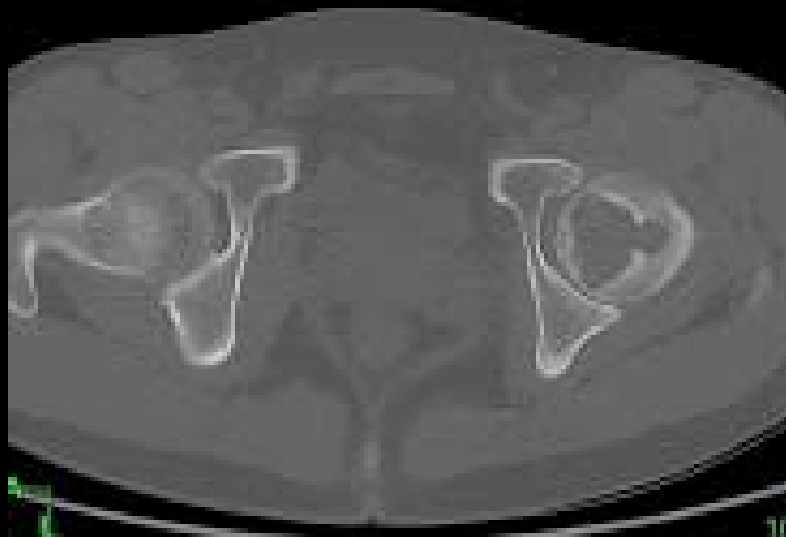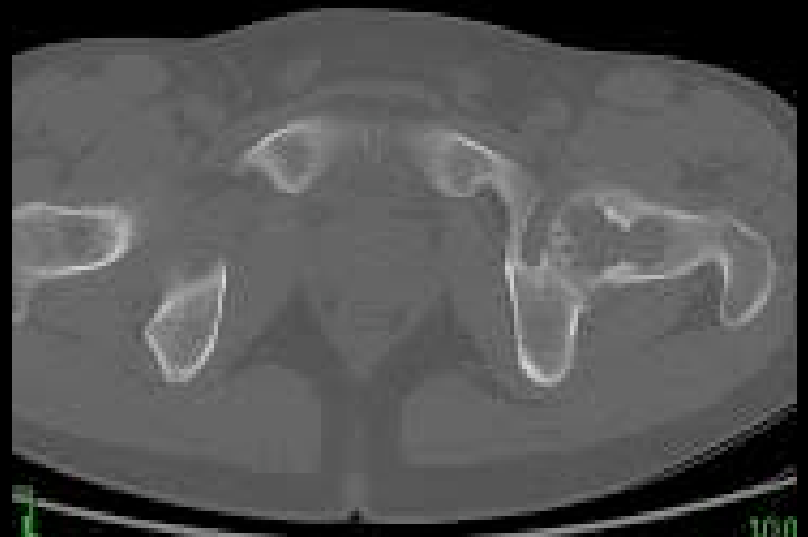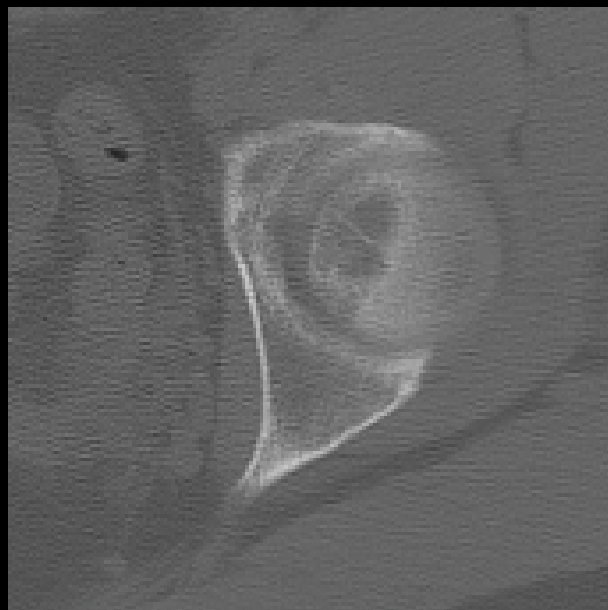

## 単純CT MPR画像

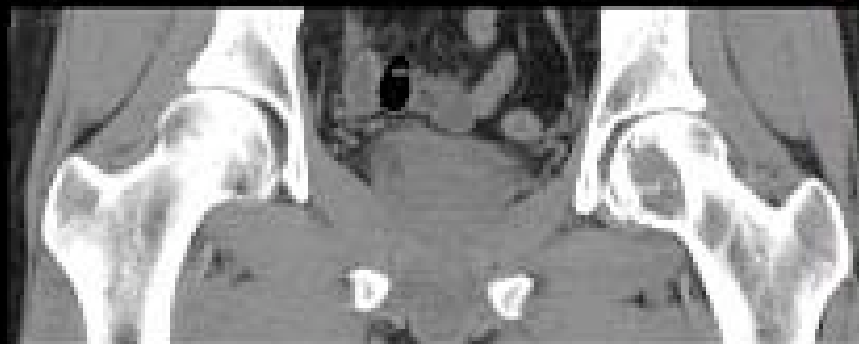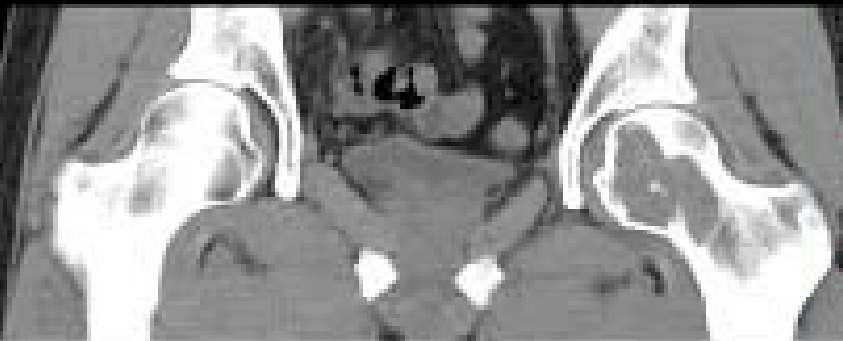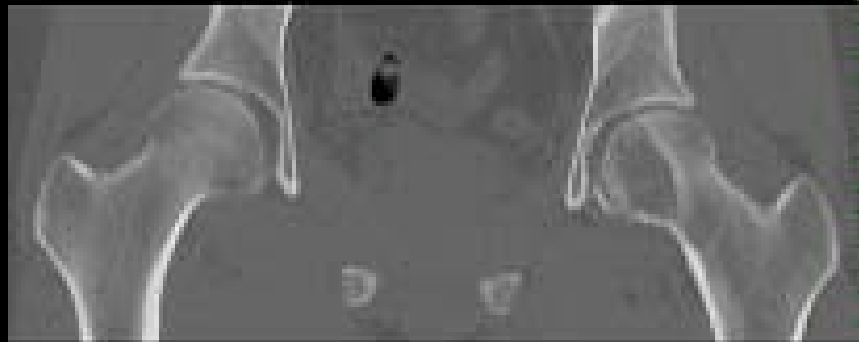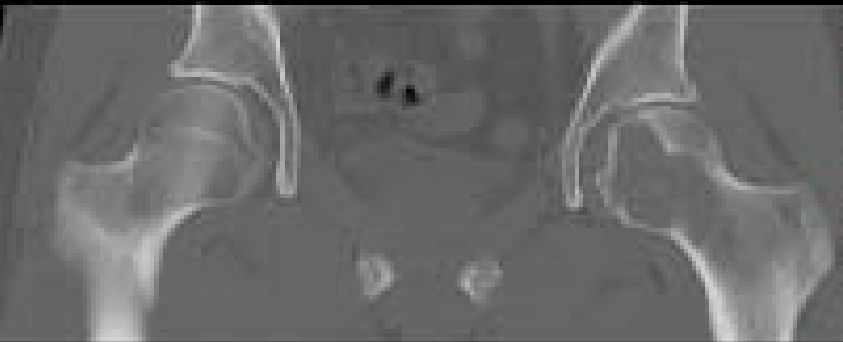

# 骨シンチグラフィ

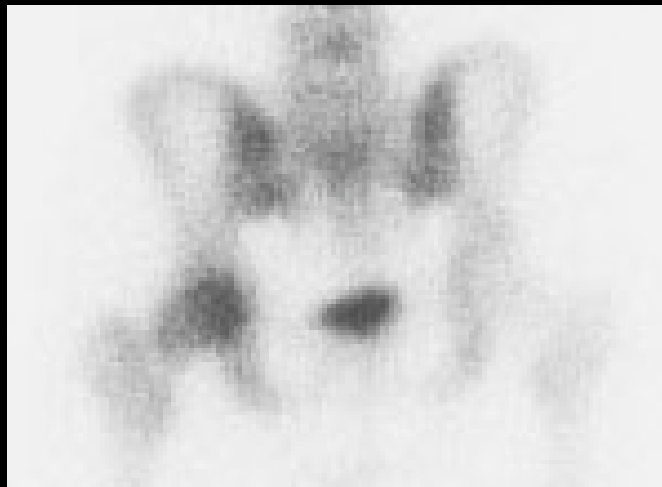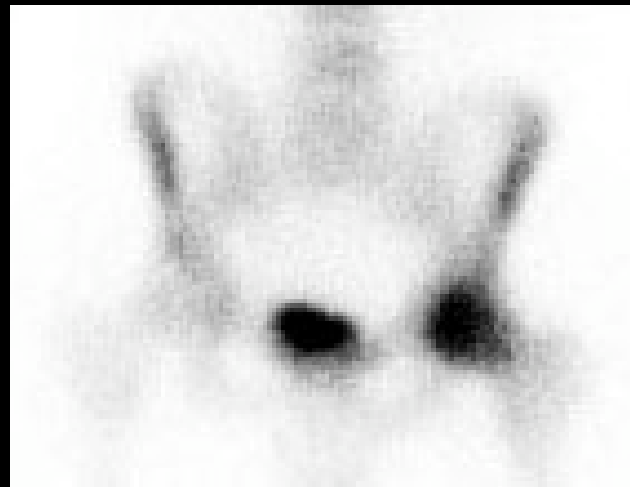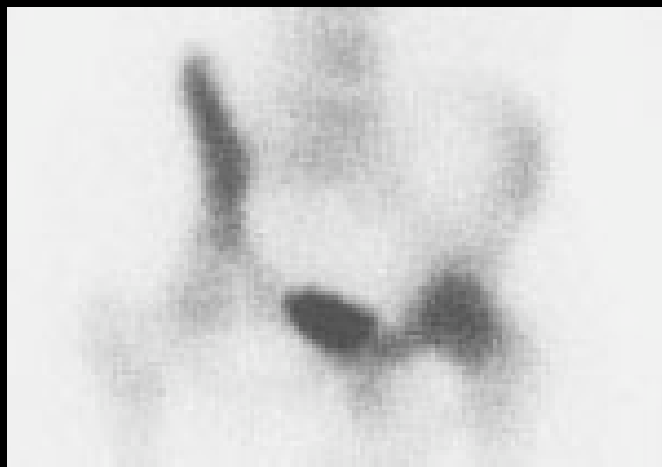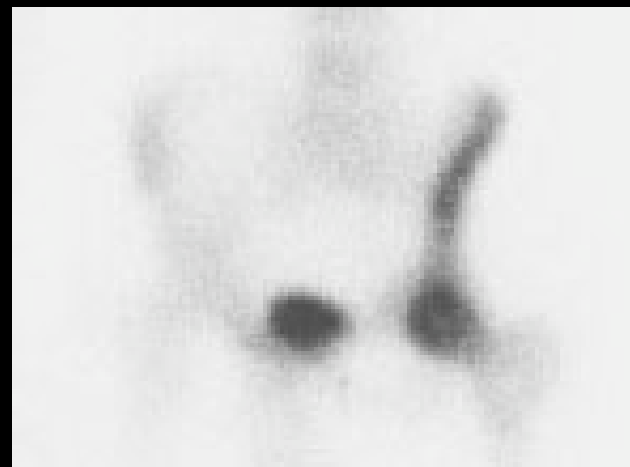

## MRI coronal view

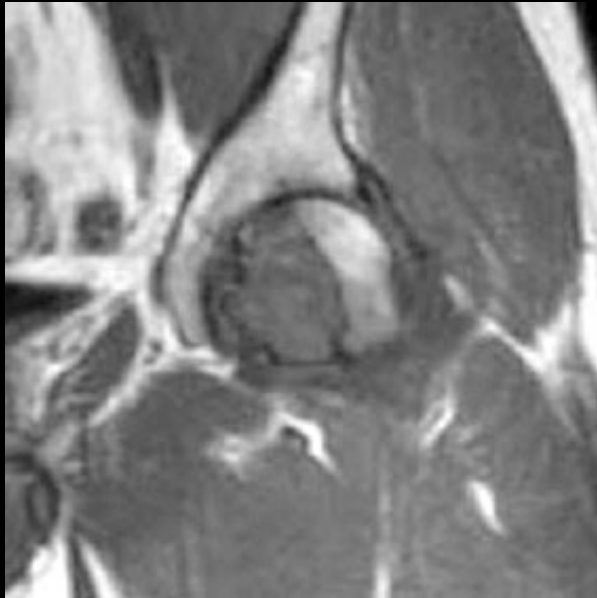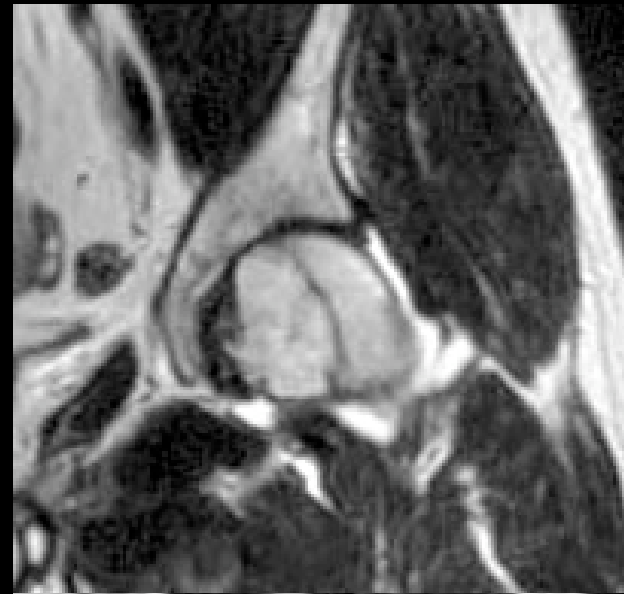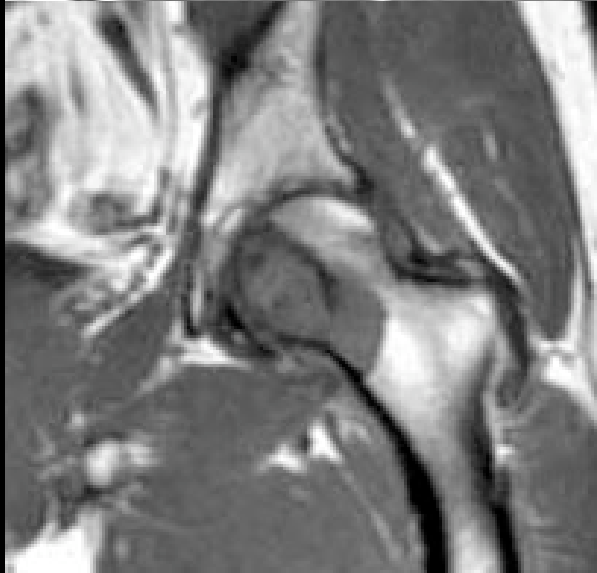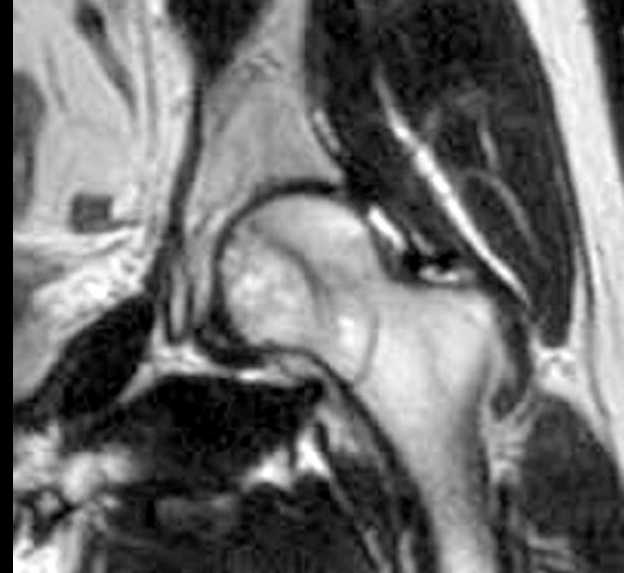

T1WI

T2WI

# MRI axial view

T1WIa

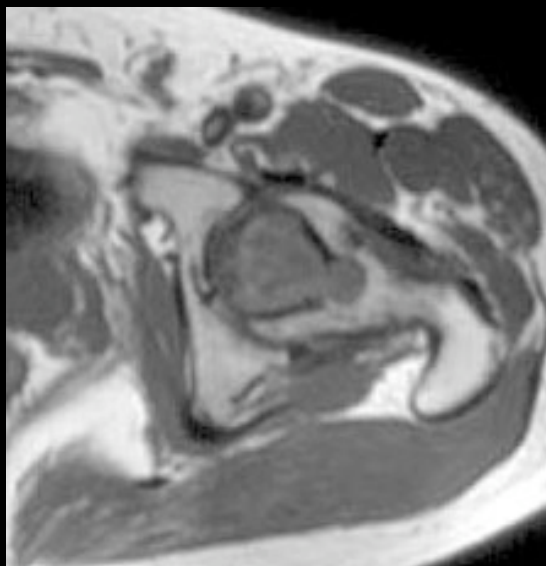

T2WI

