胸部单纯CT 翌年



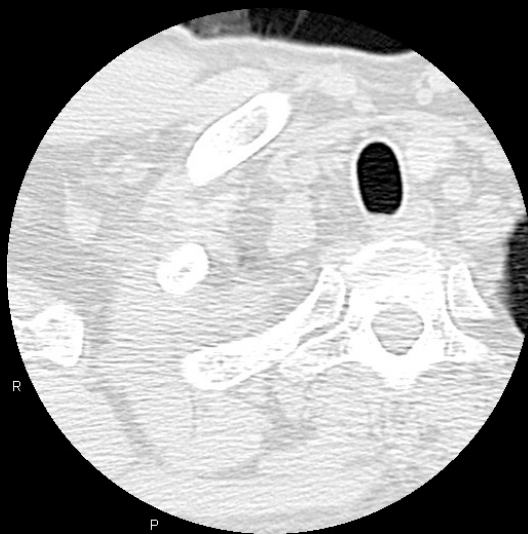

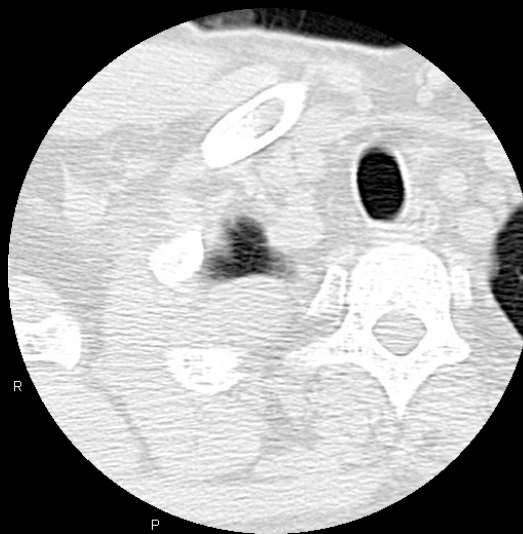

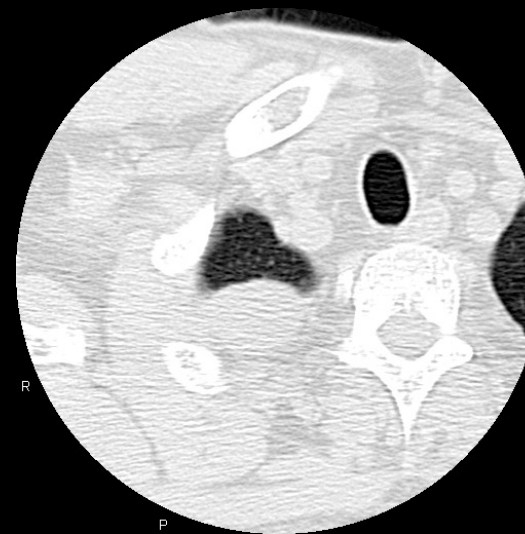

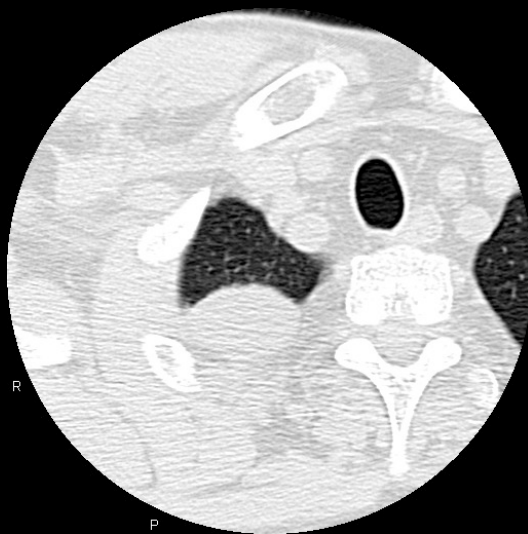

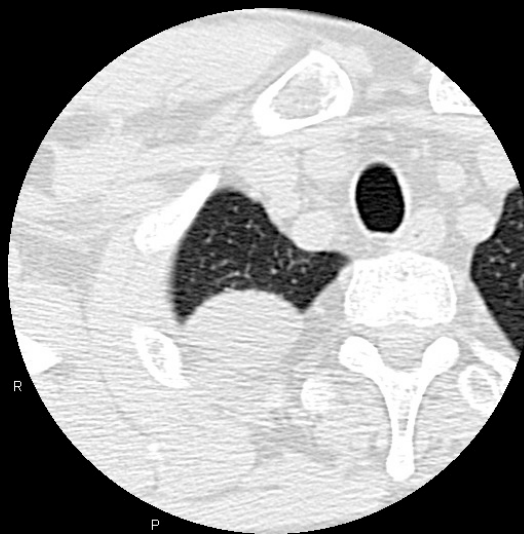

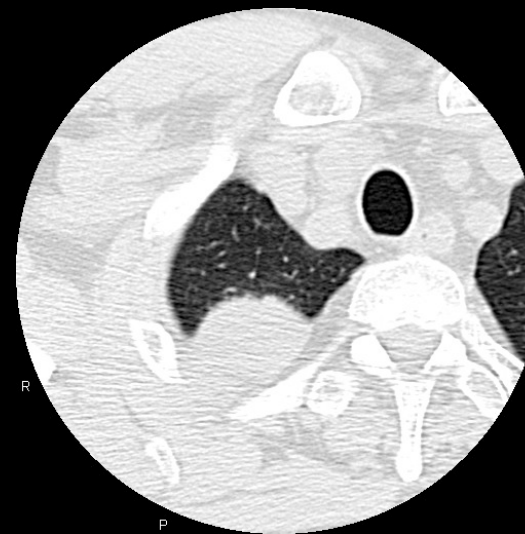

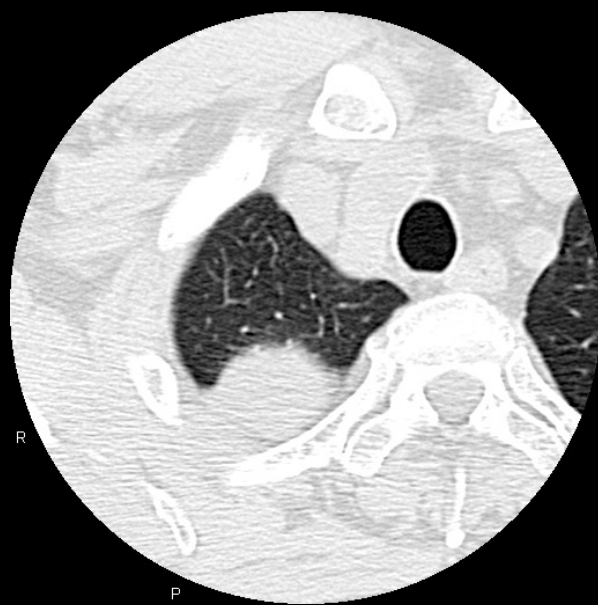

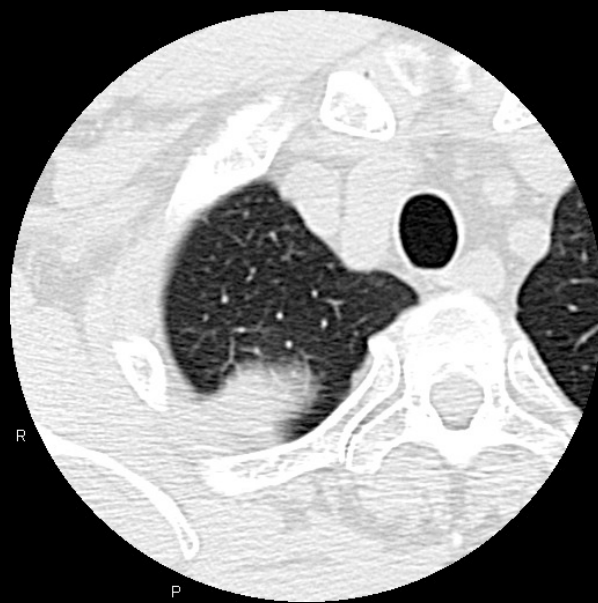

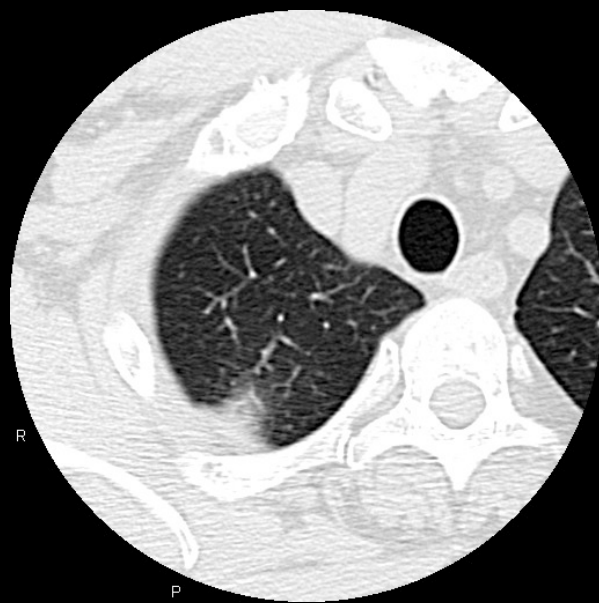

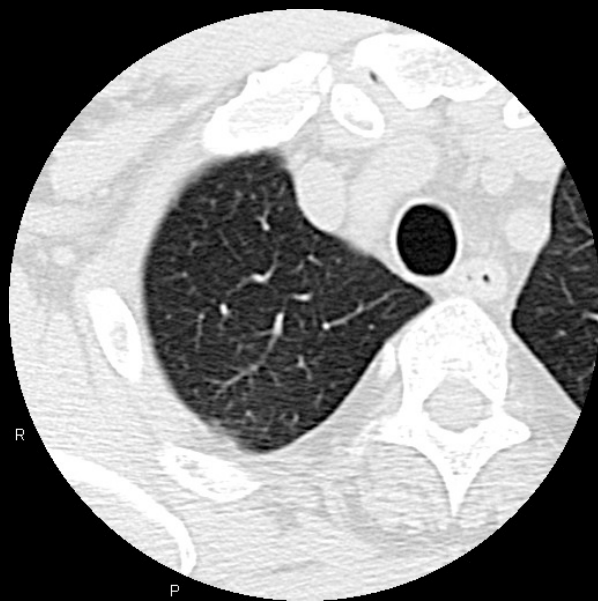

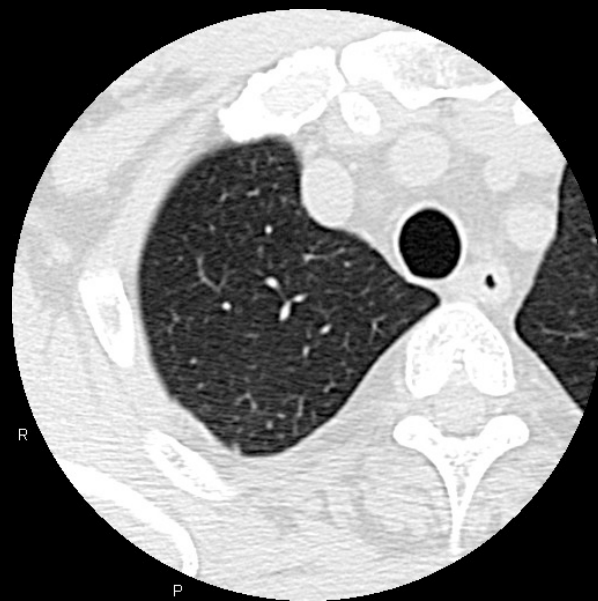

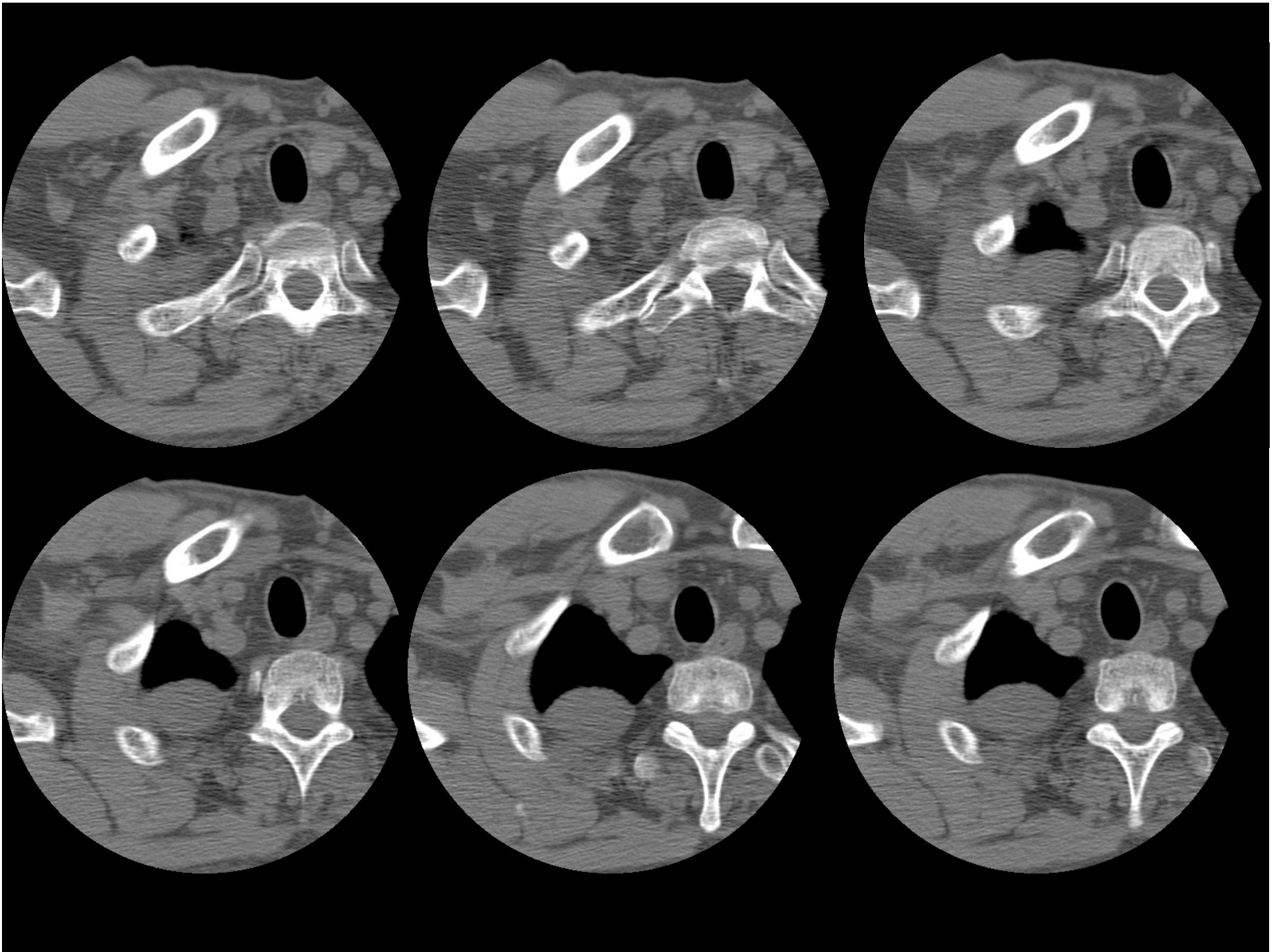

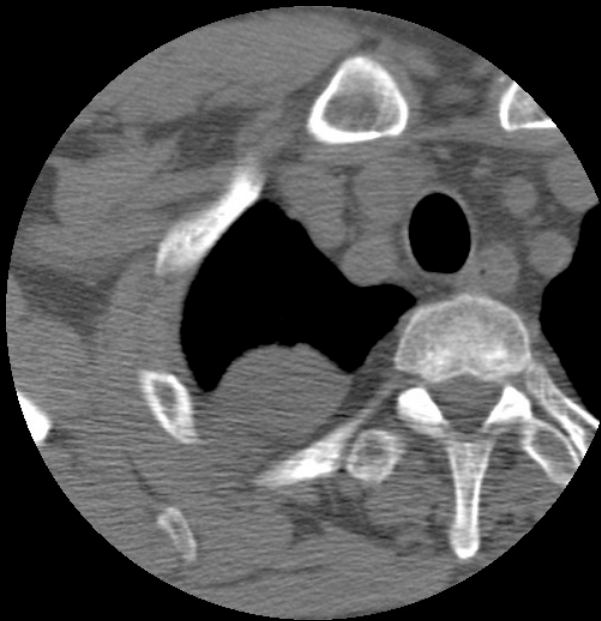

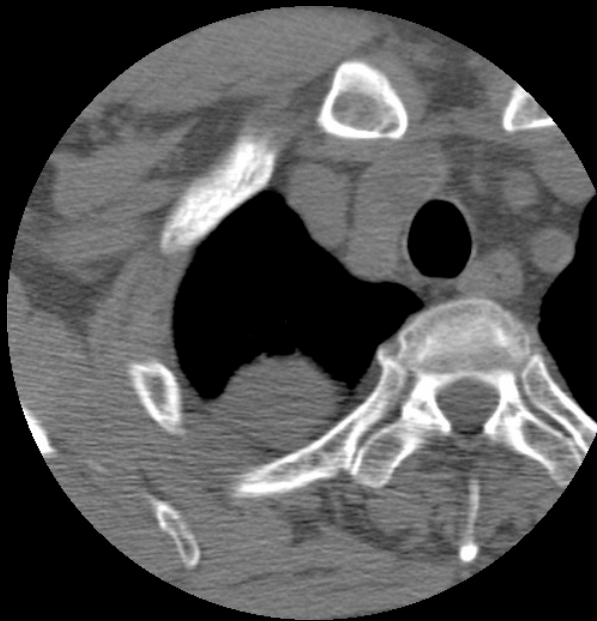

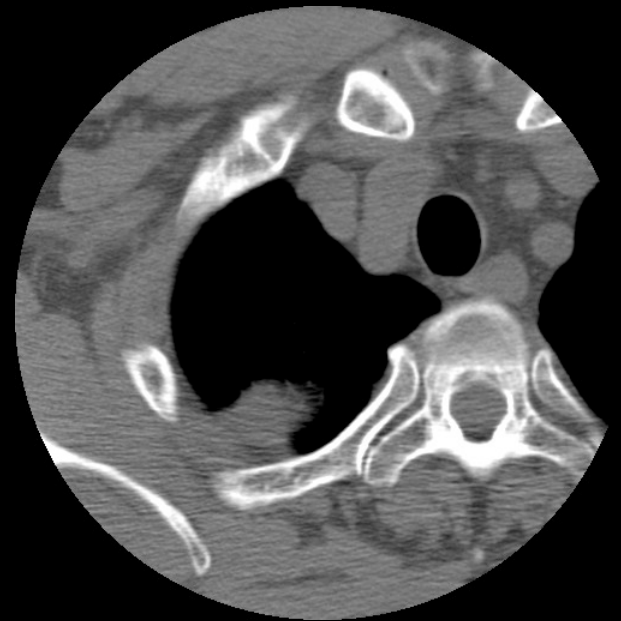

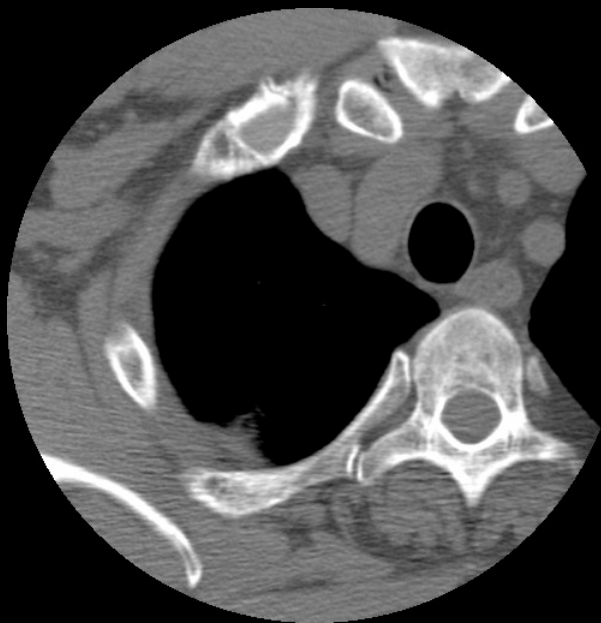

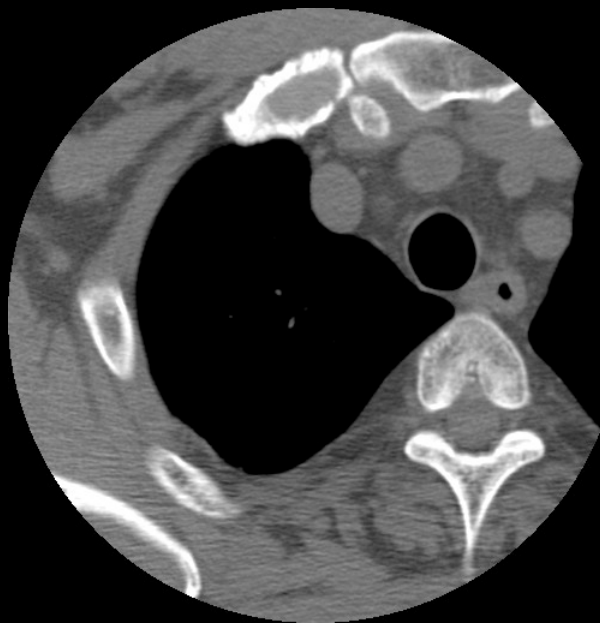

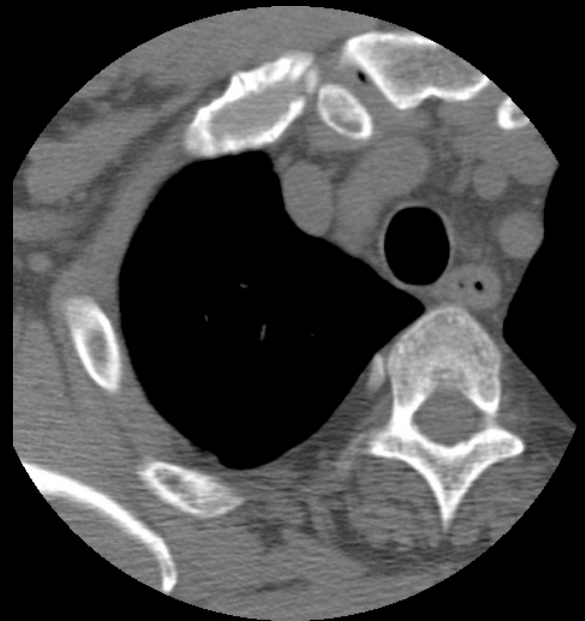

胸部造影CT 3年後

胸部MRI 3年後



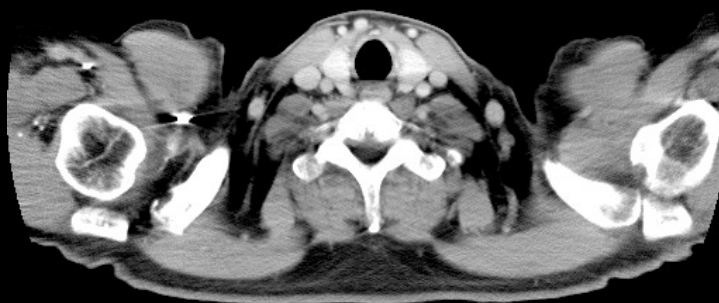

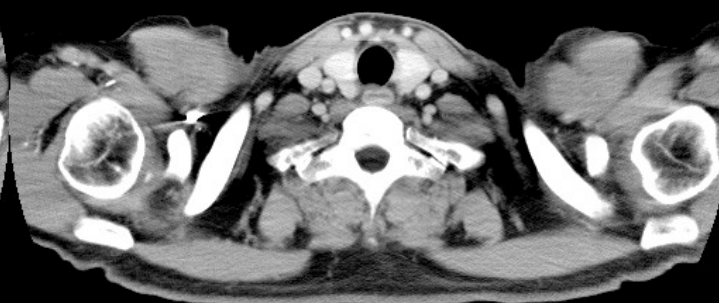

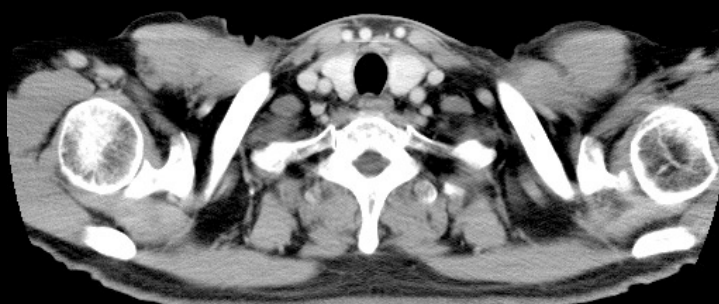

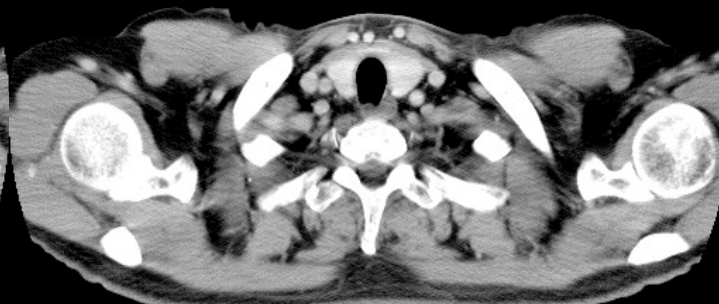

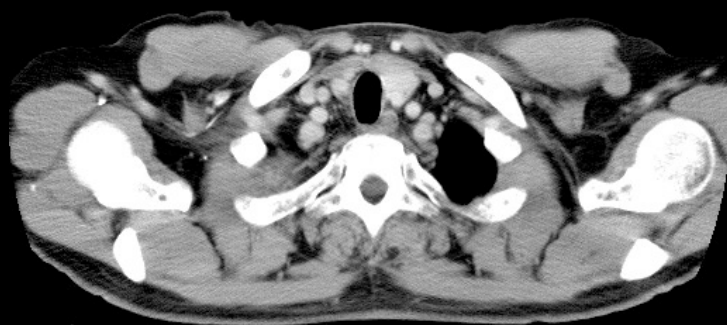

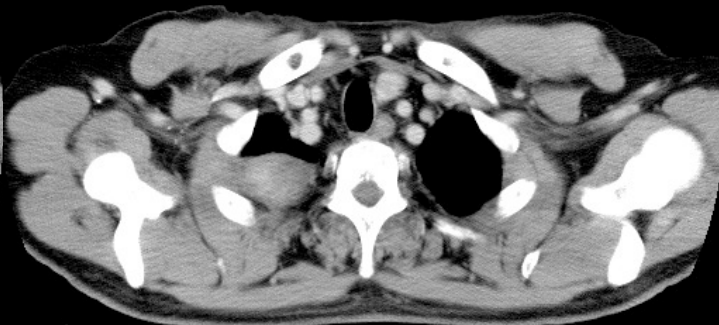

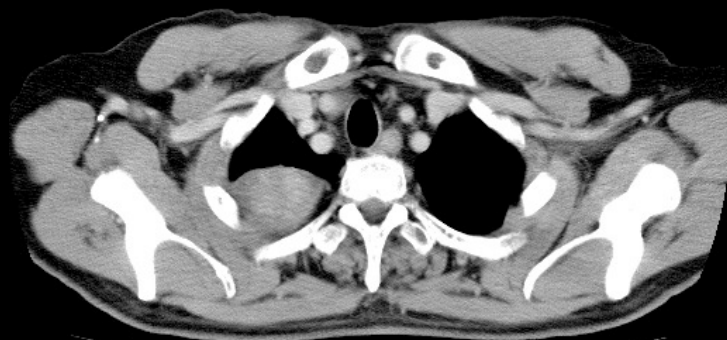

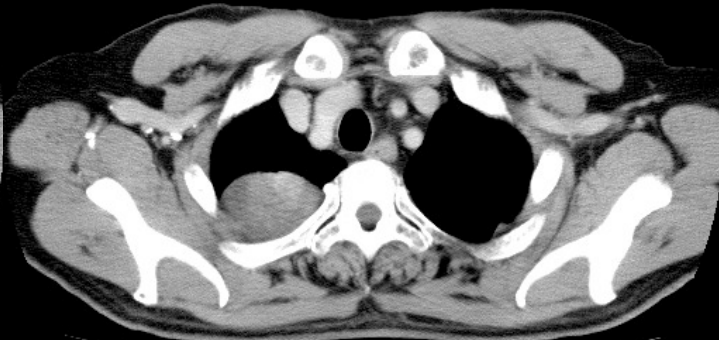

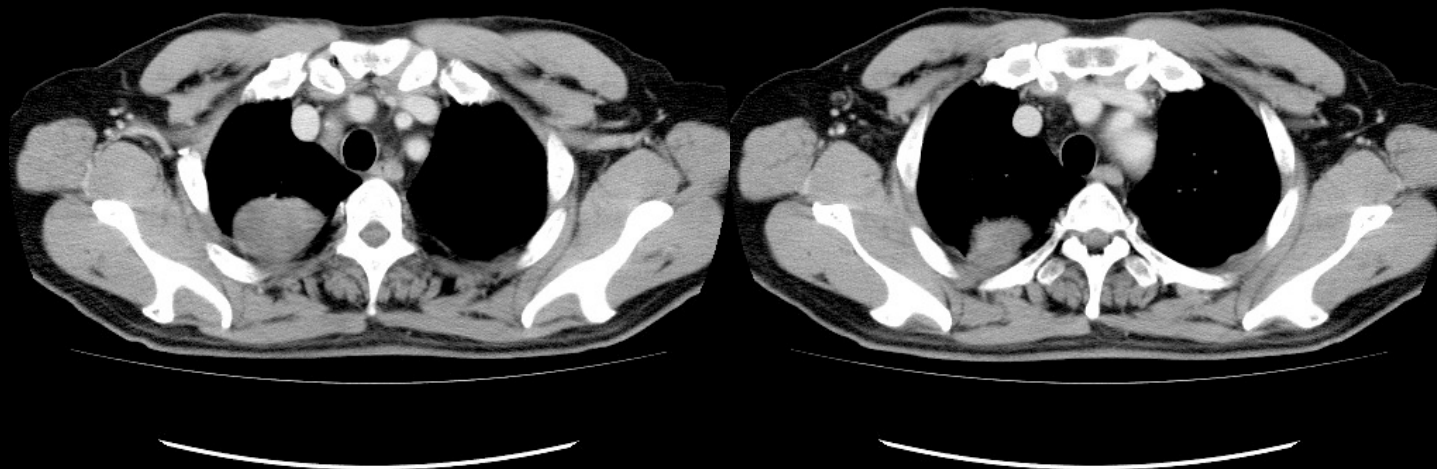

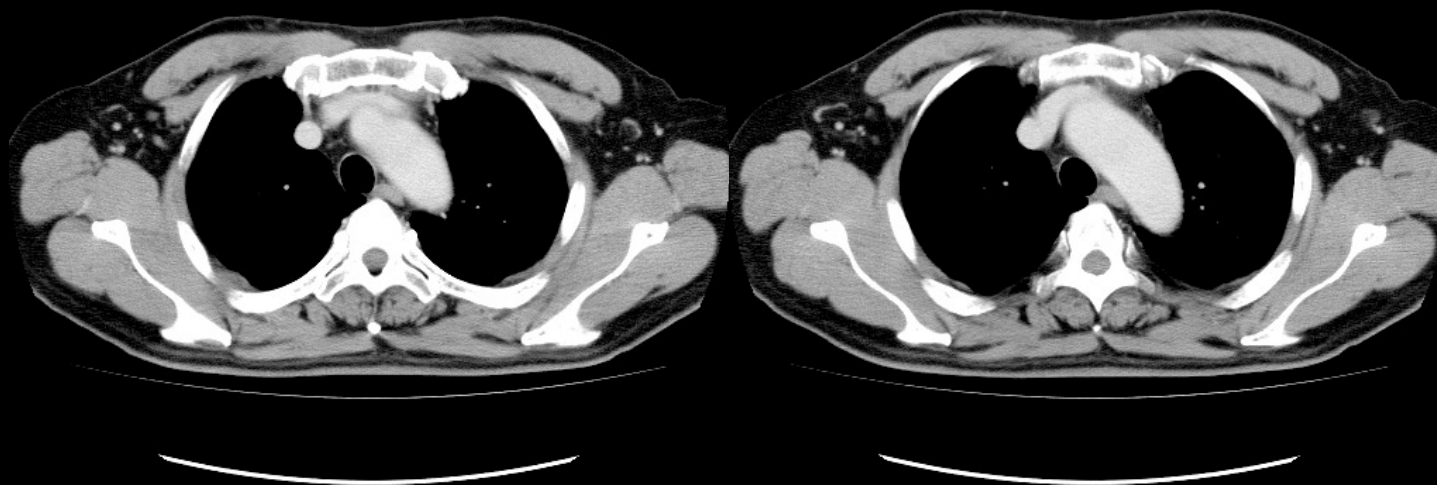

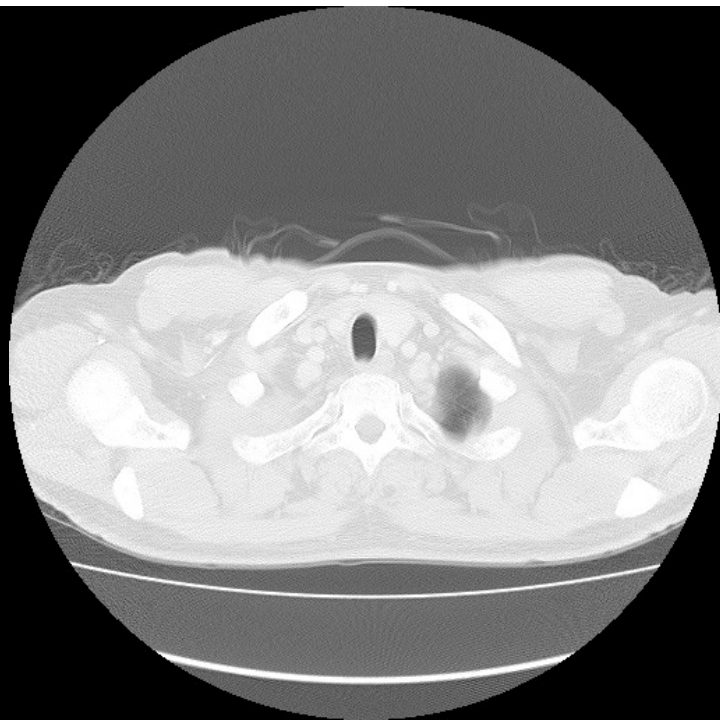

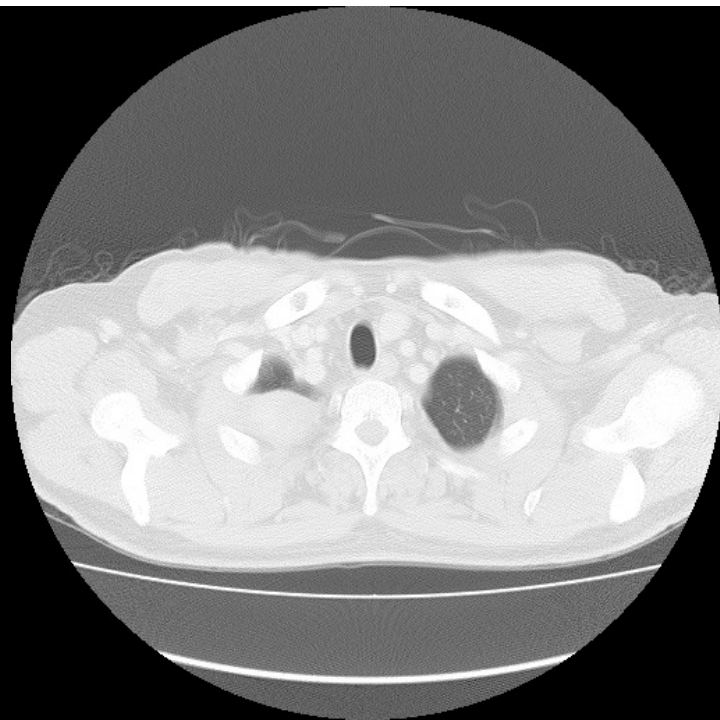

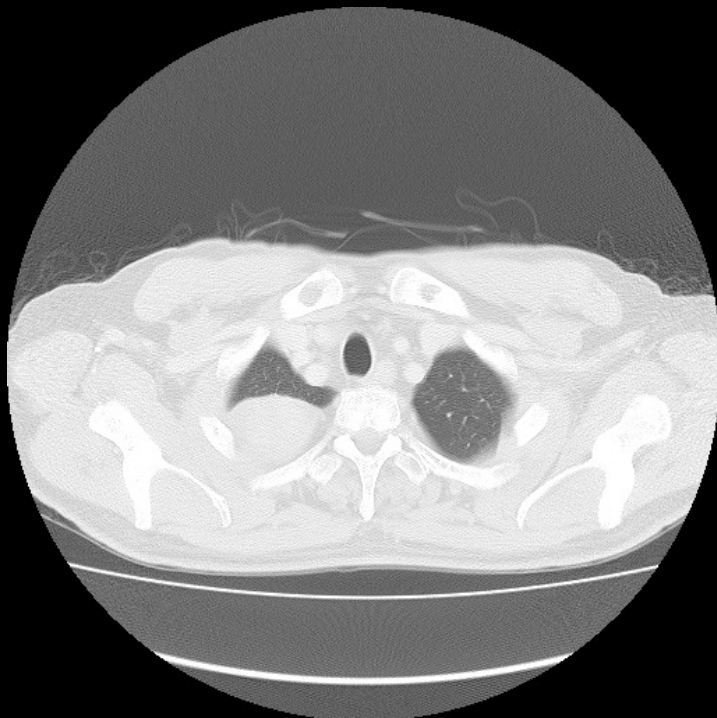

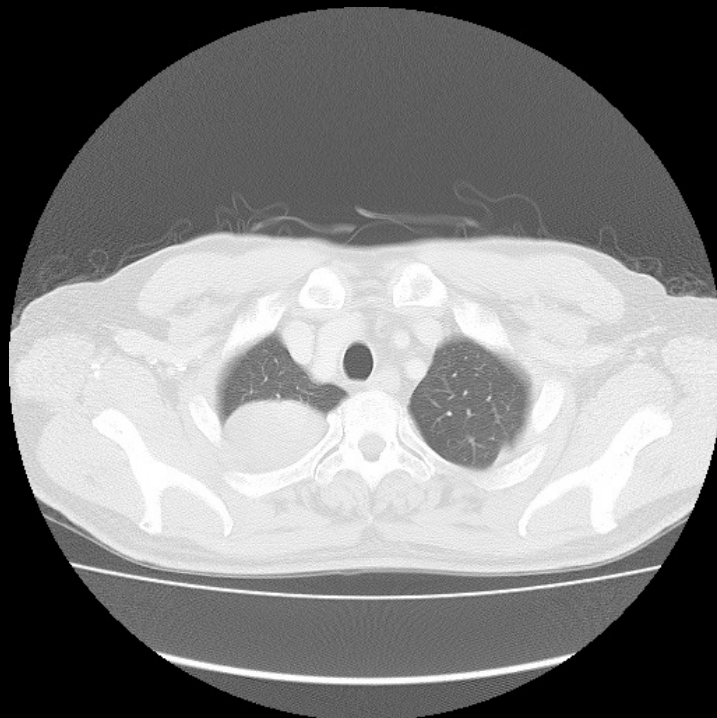

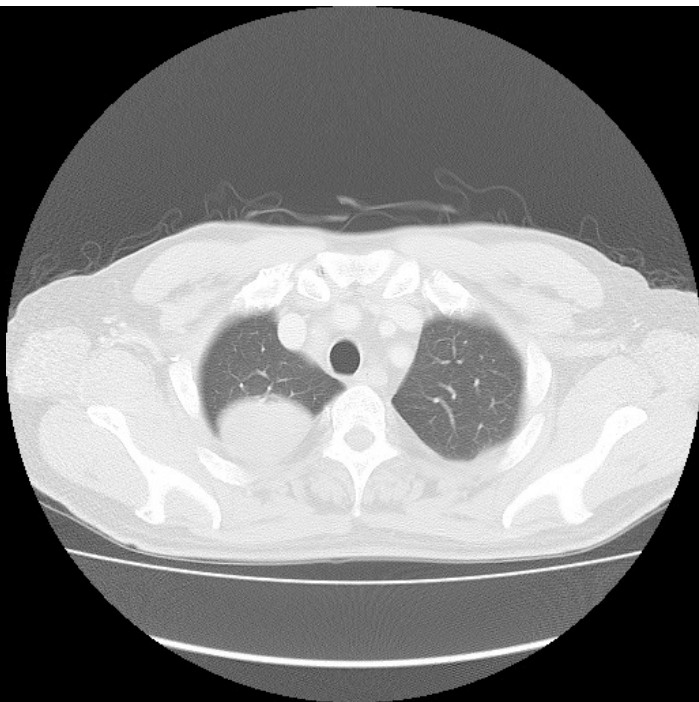

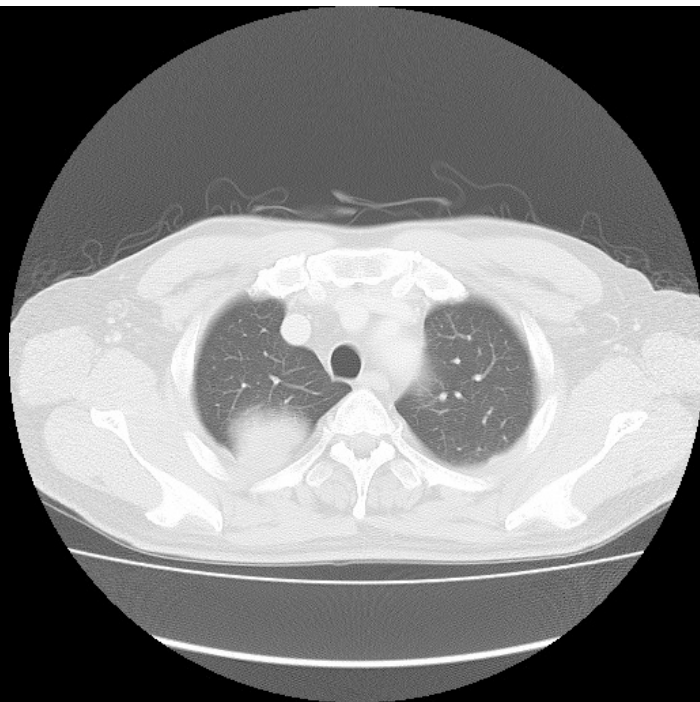

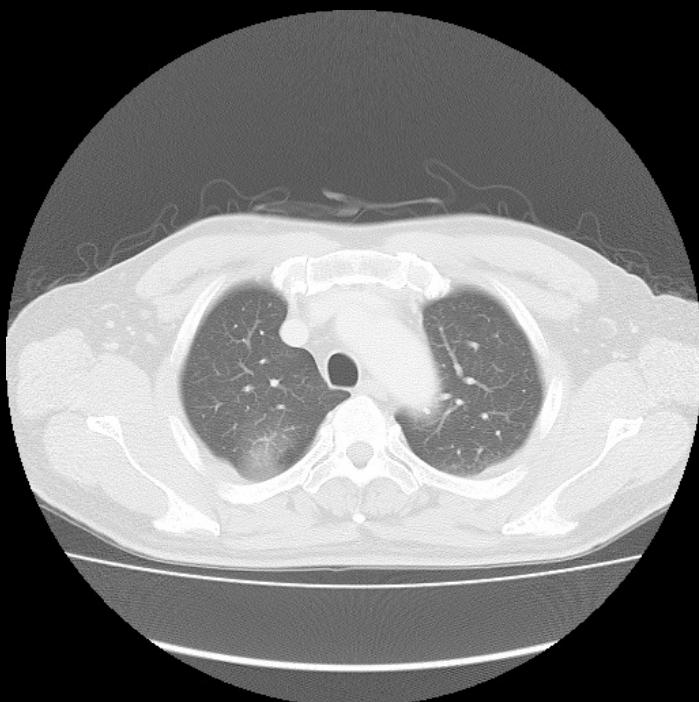

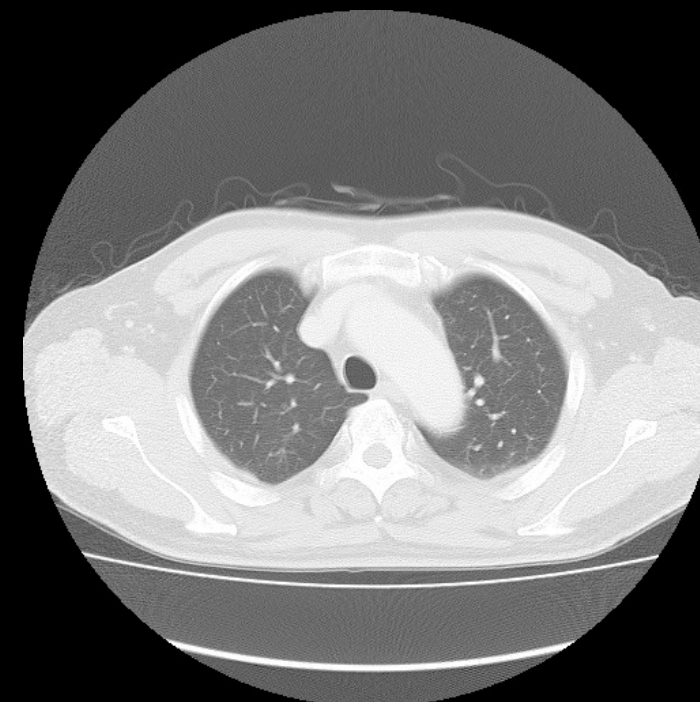

T1WI



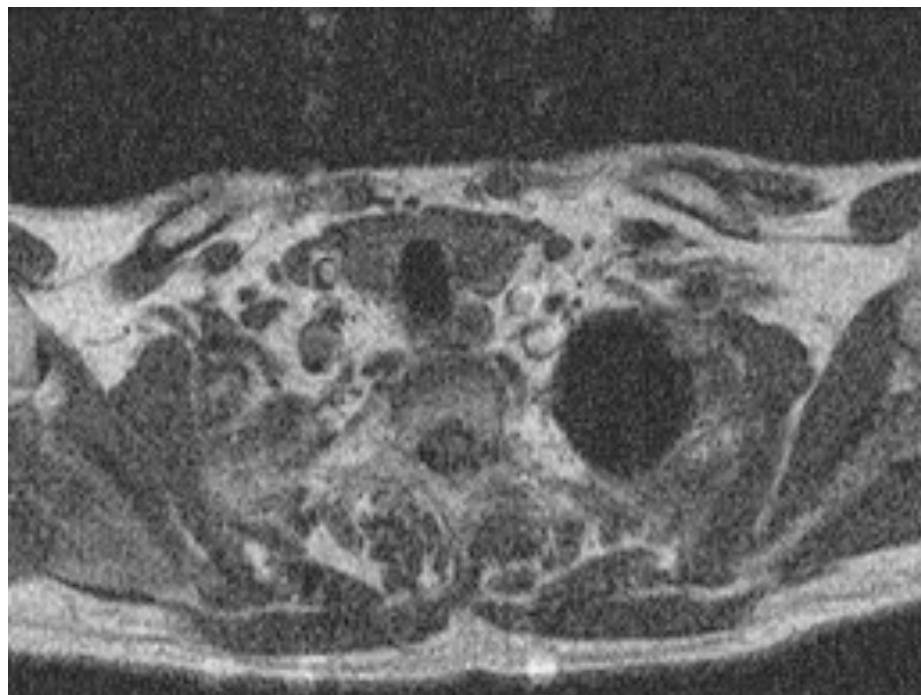

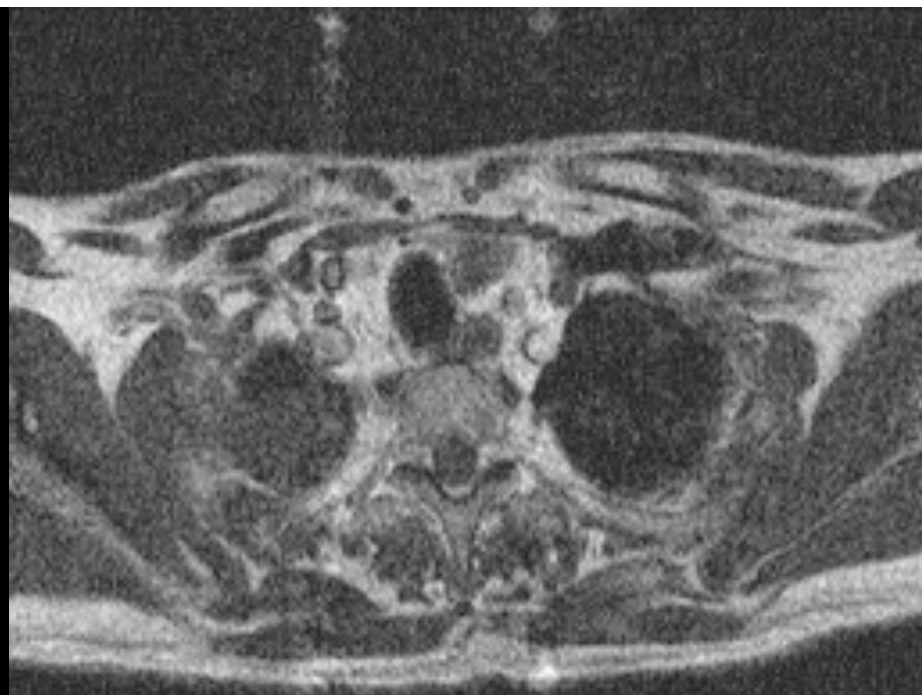

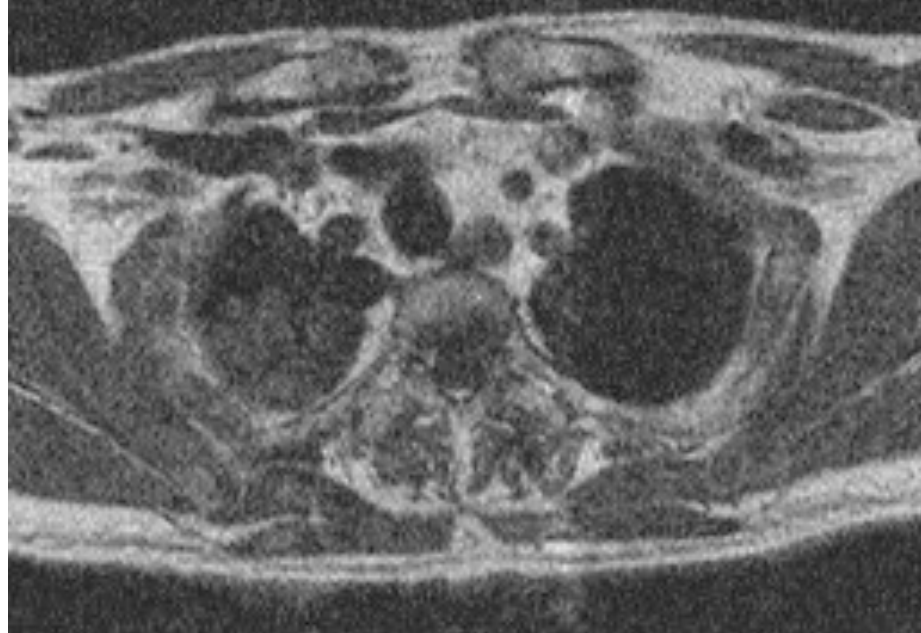

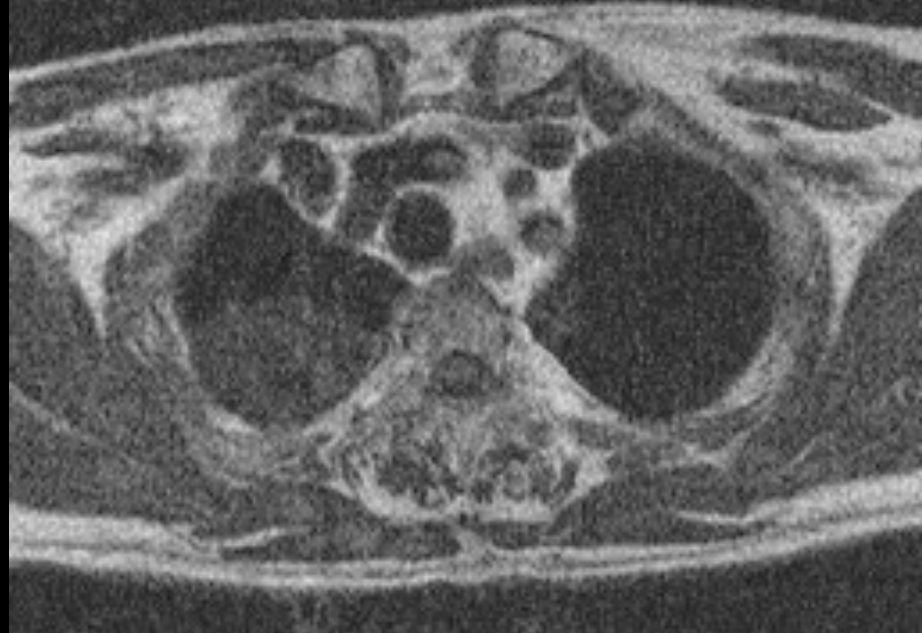

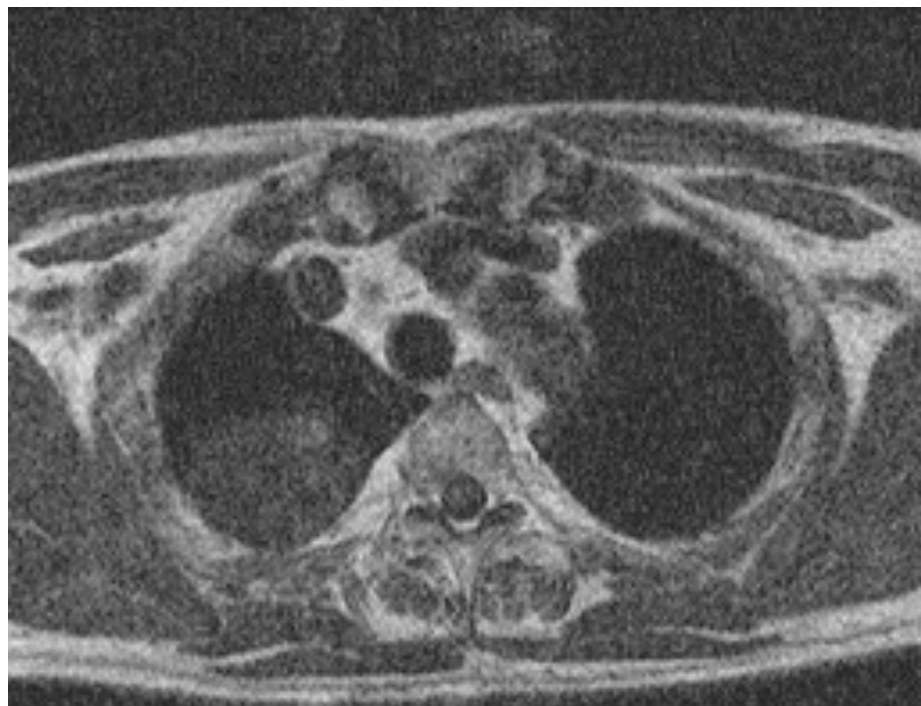

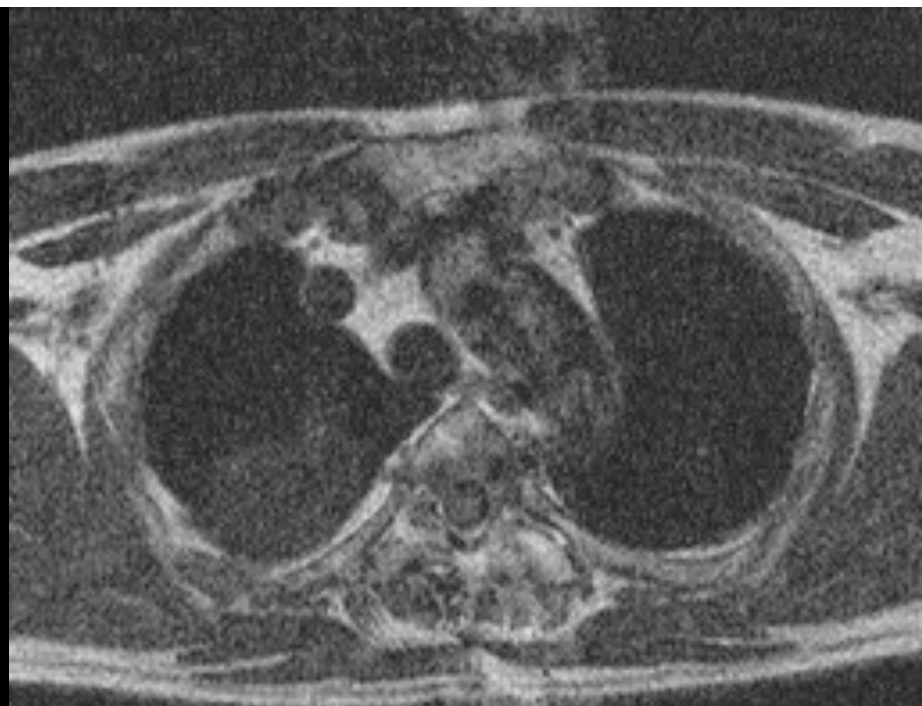

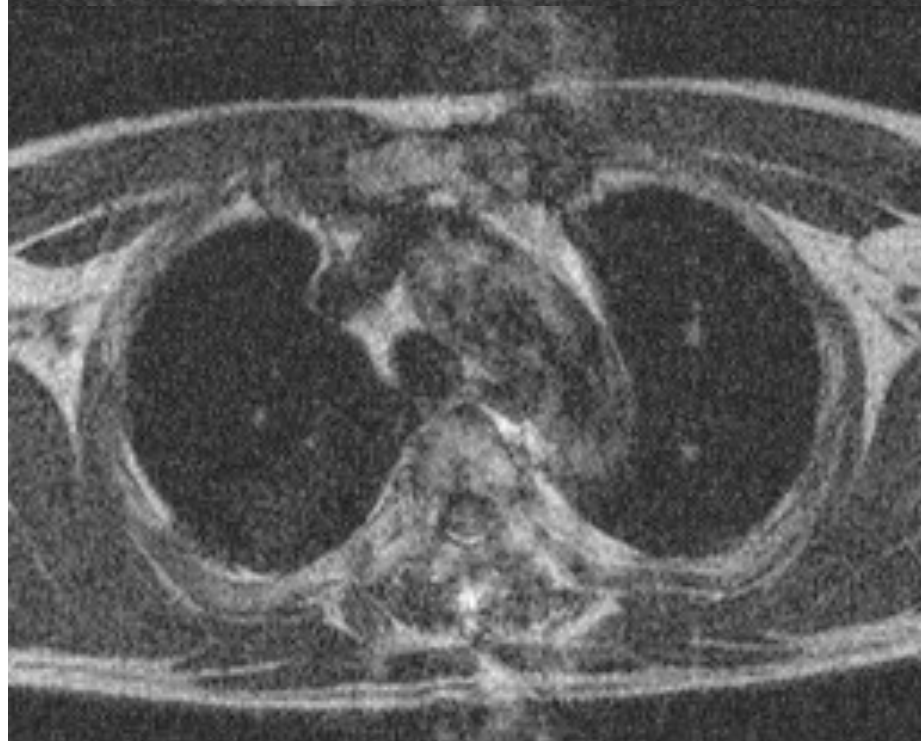

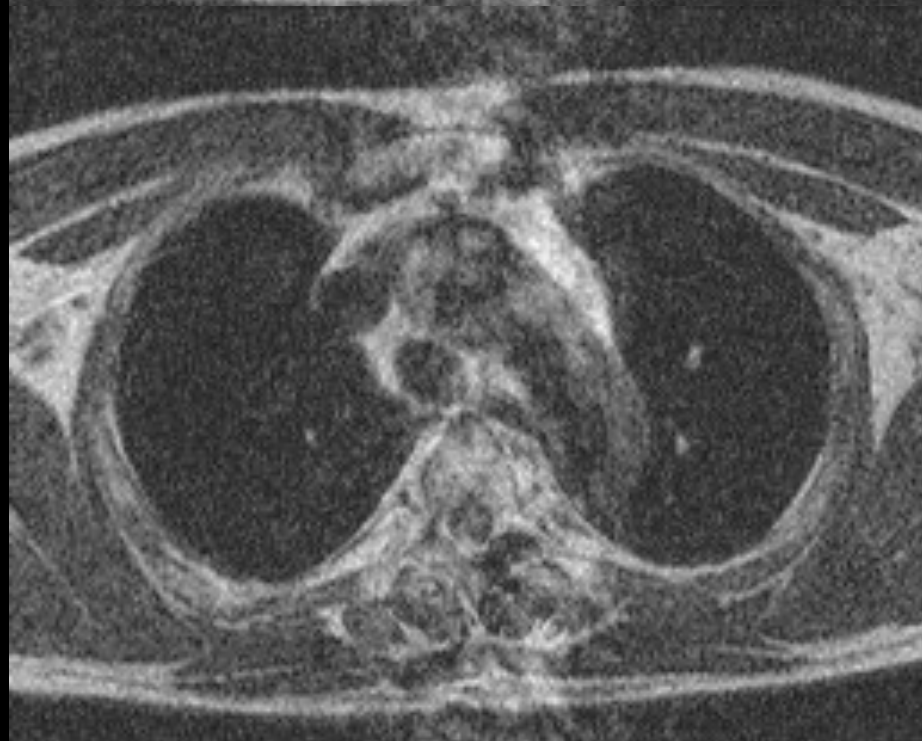

T2WI



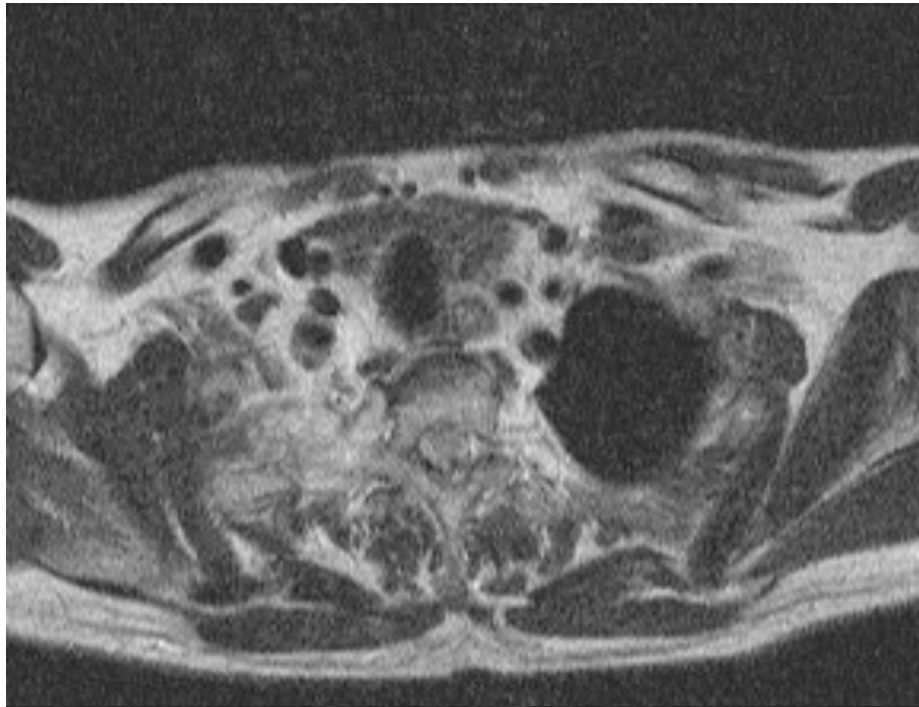

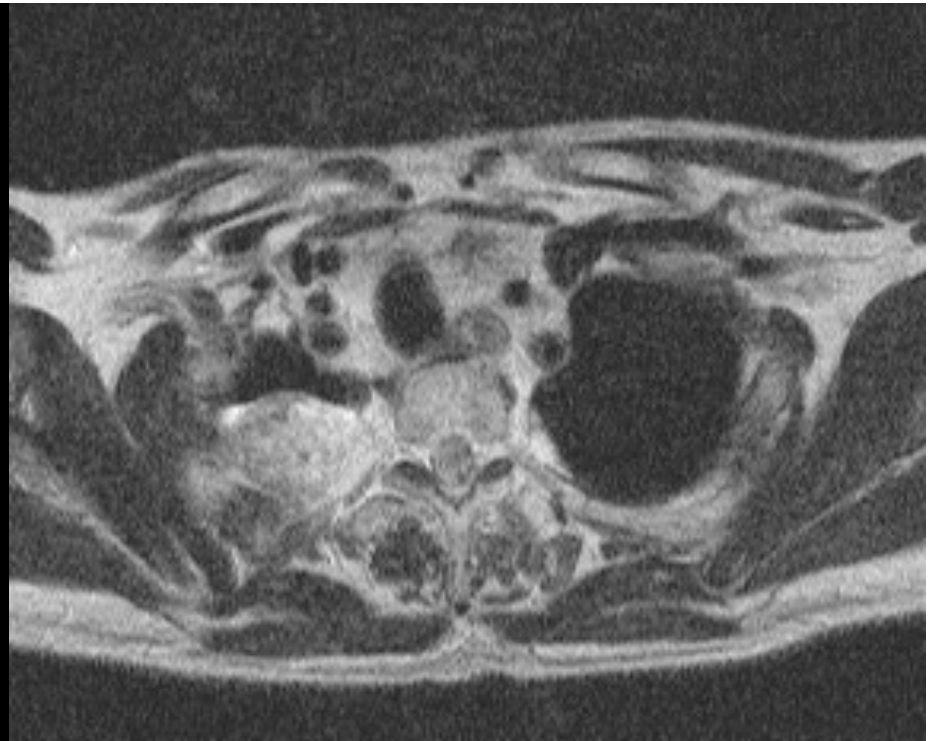

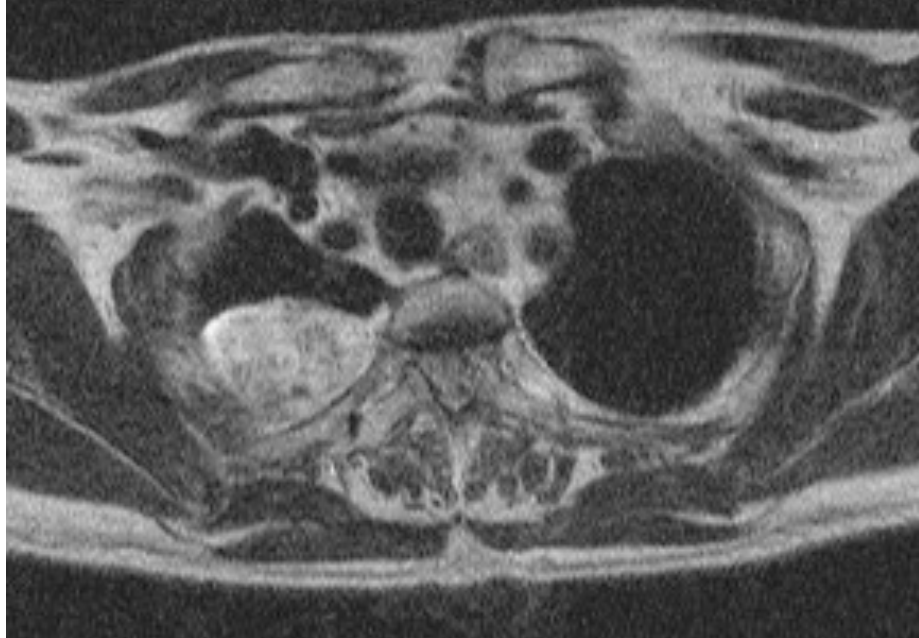

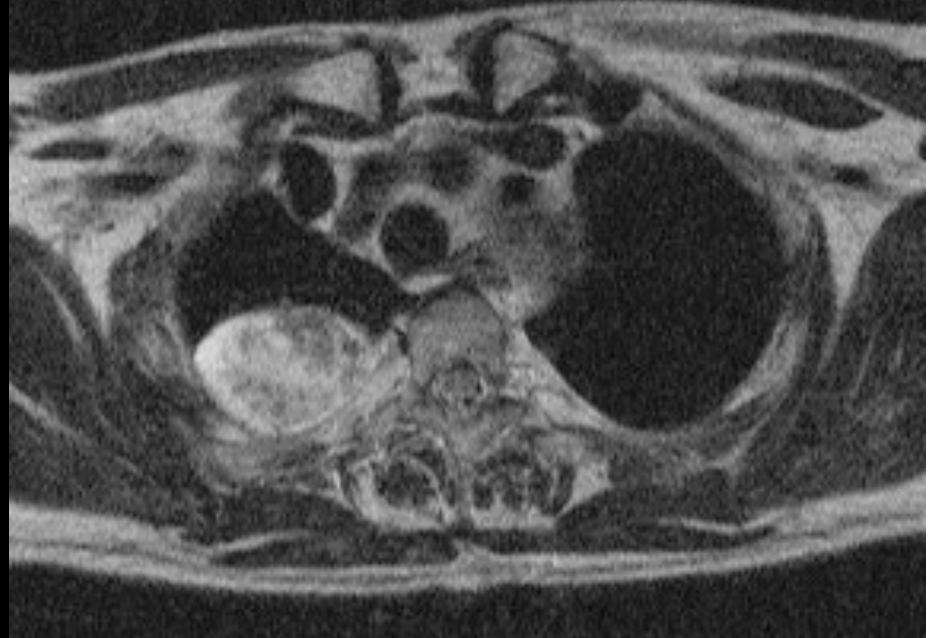

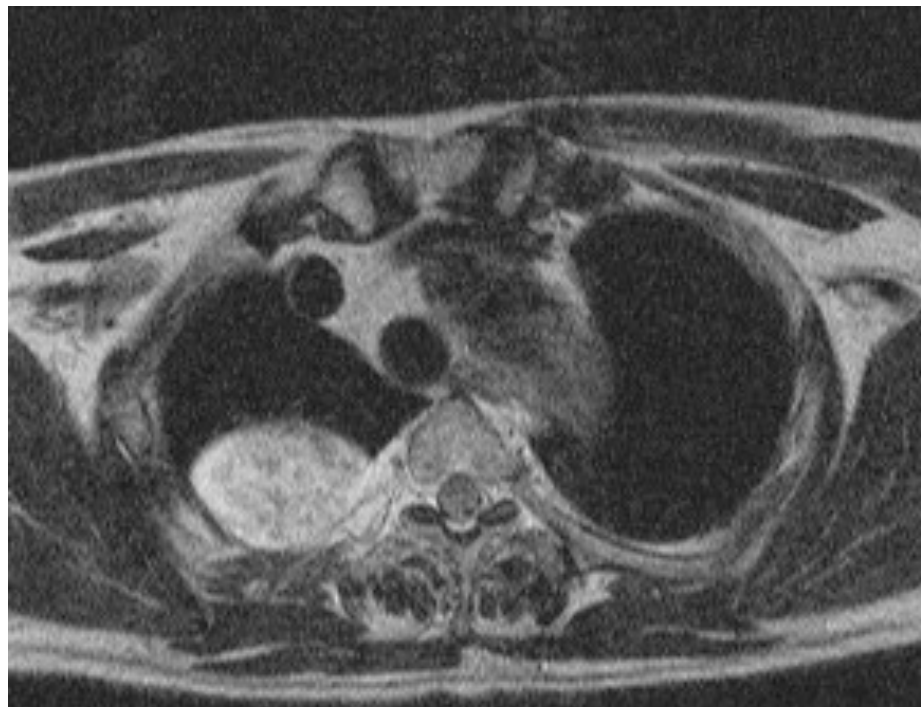

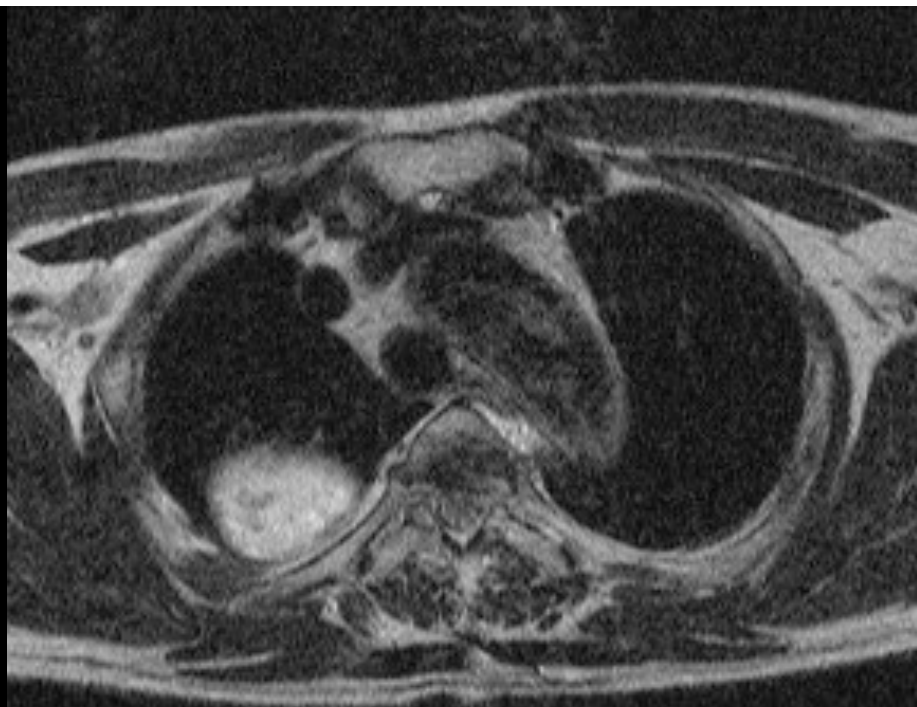

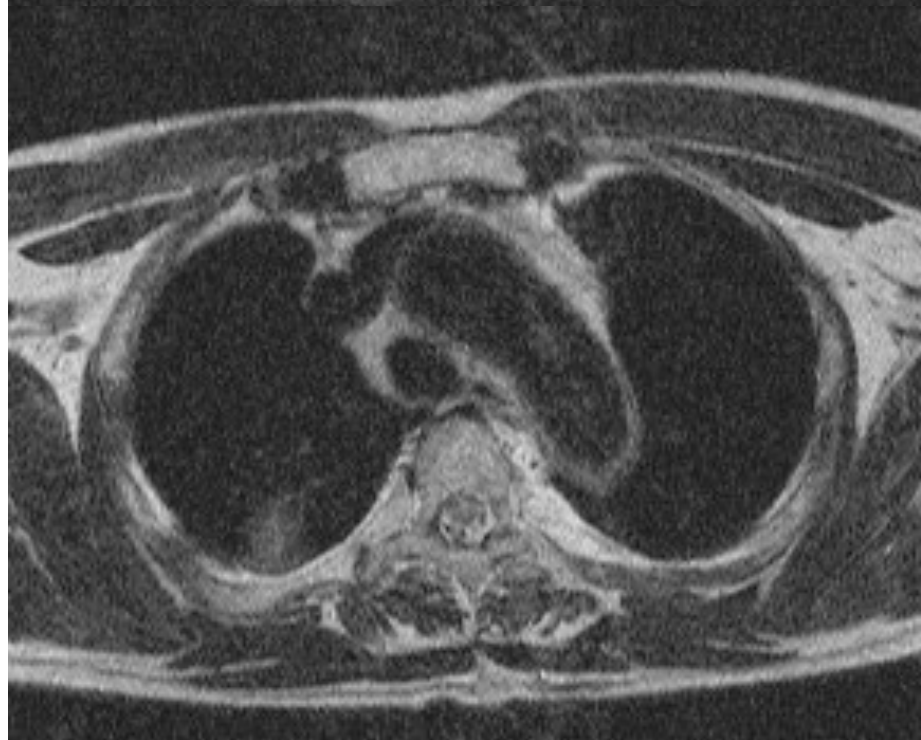

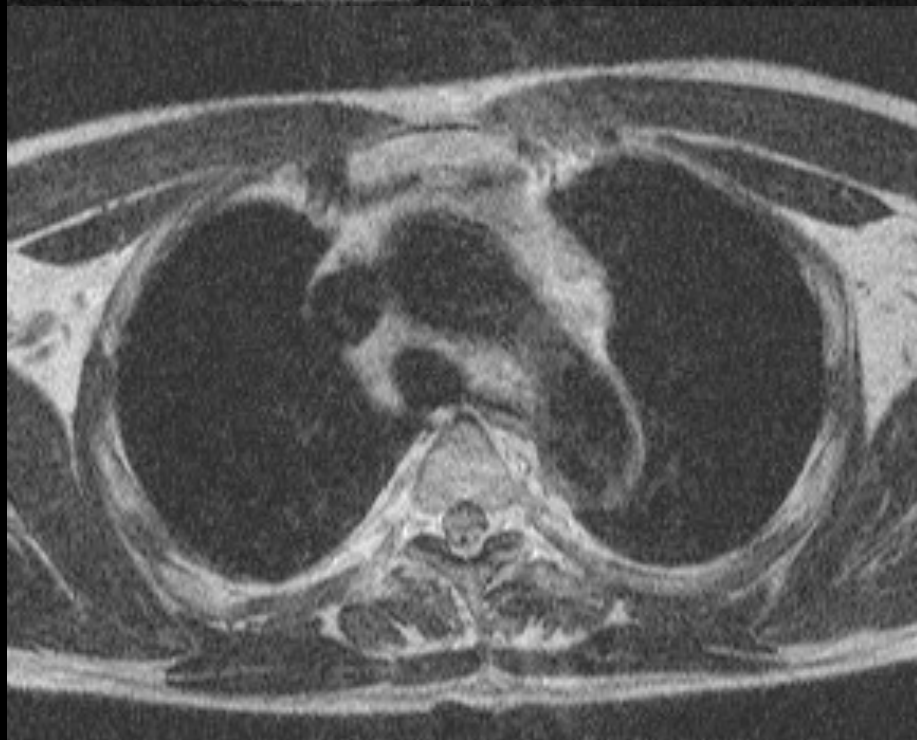

T2WI
FATSAT





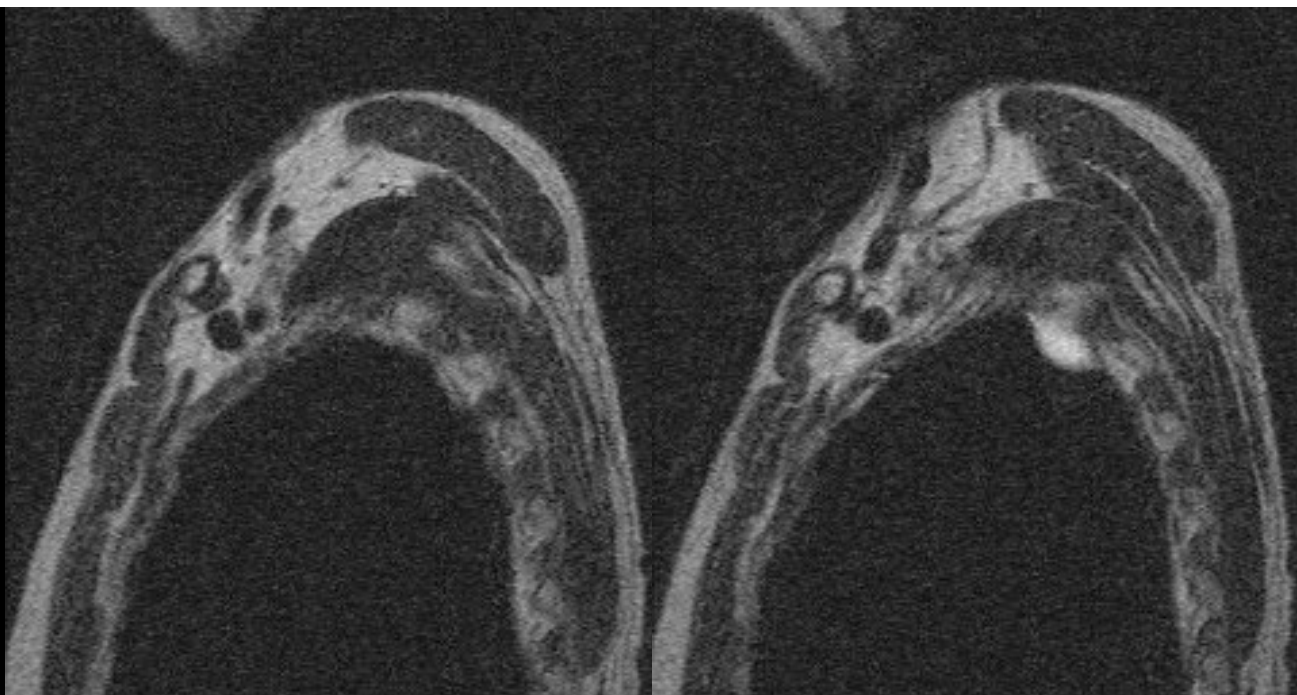

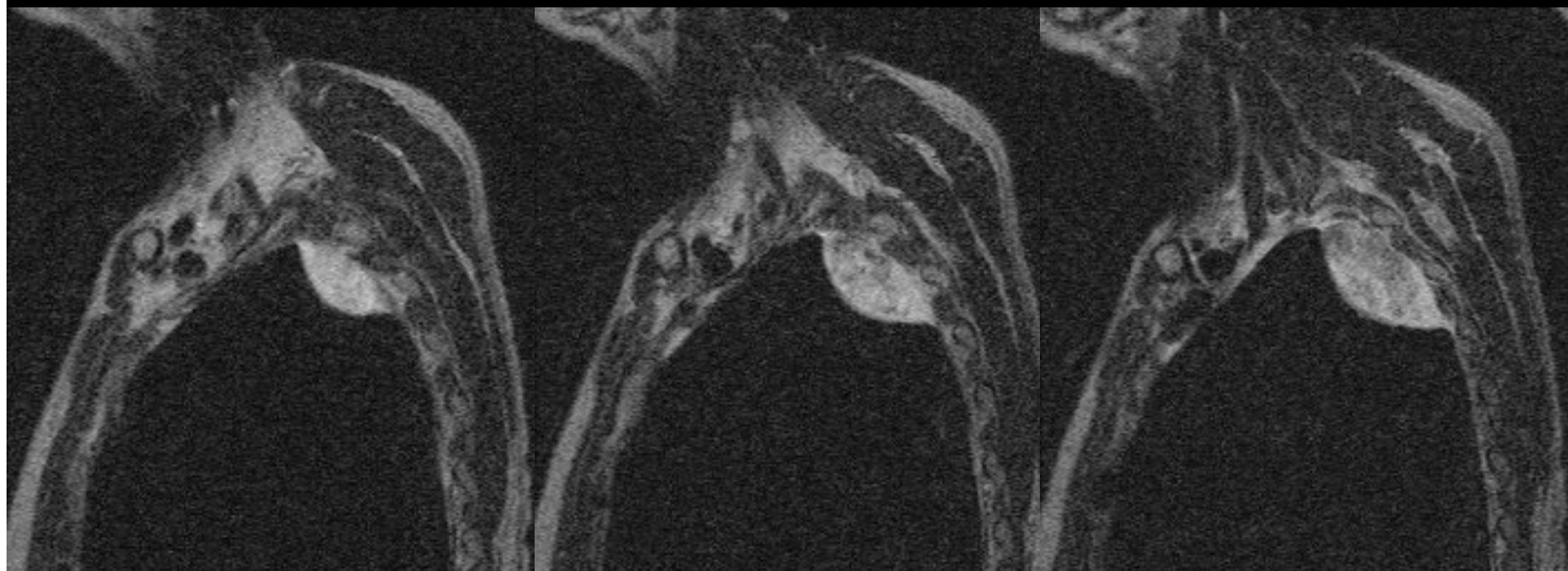

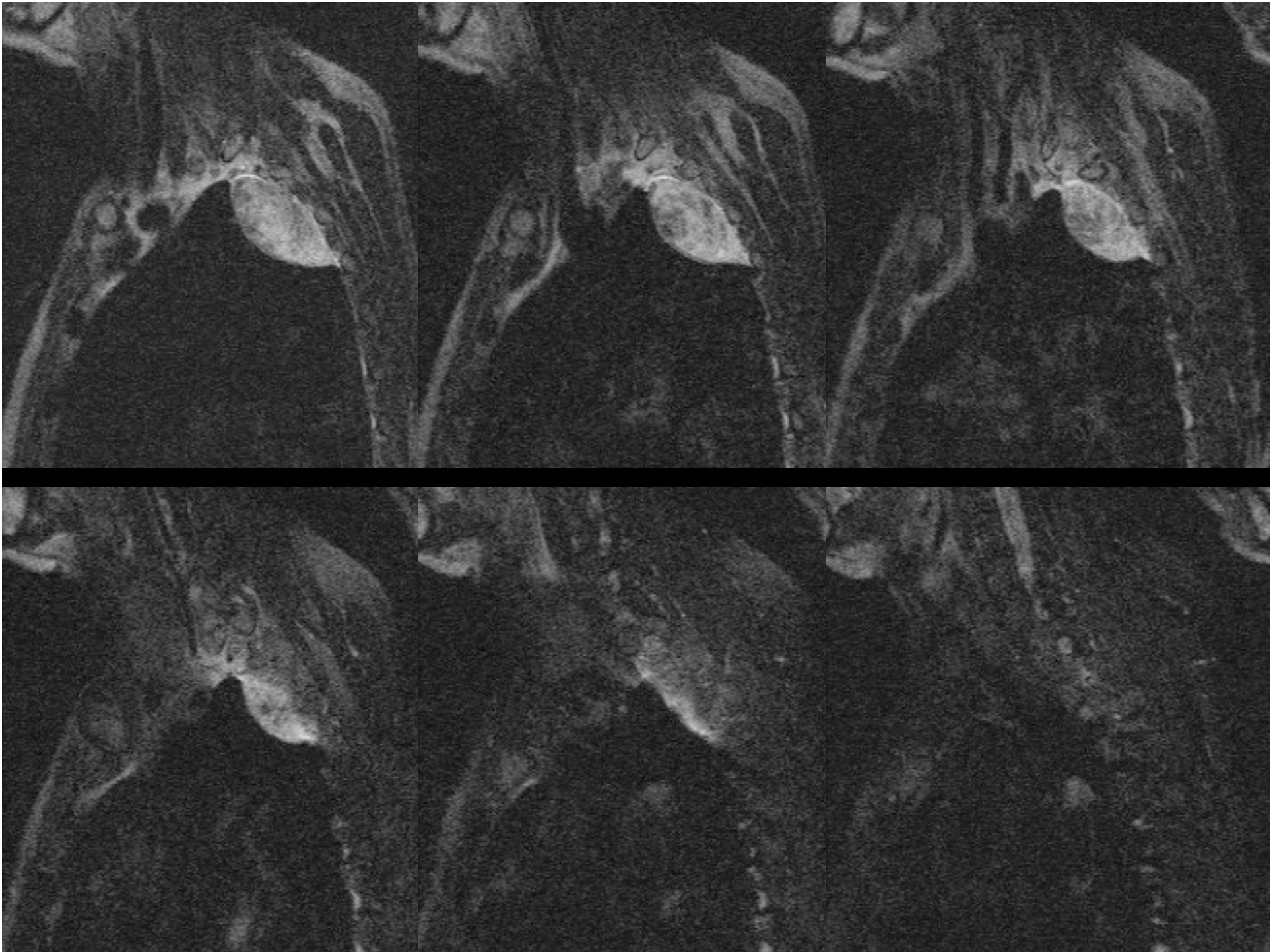

T1WI Gd





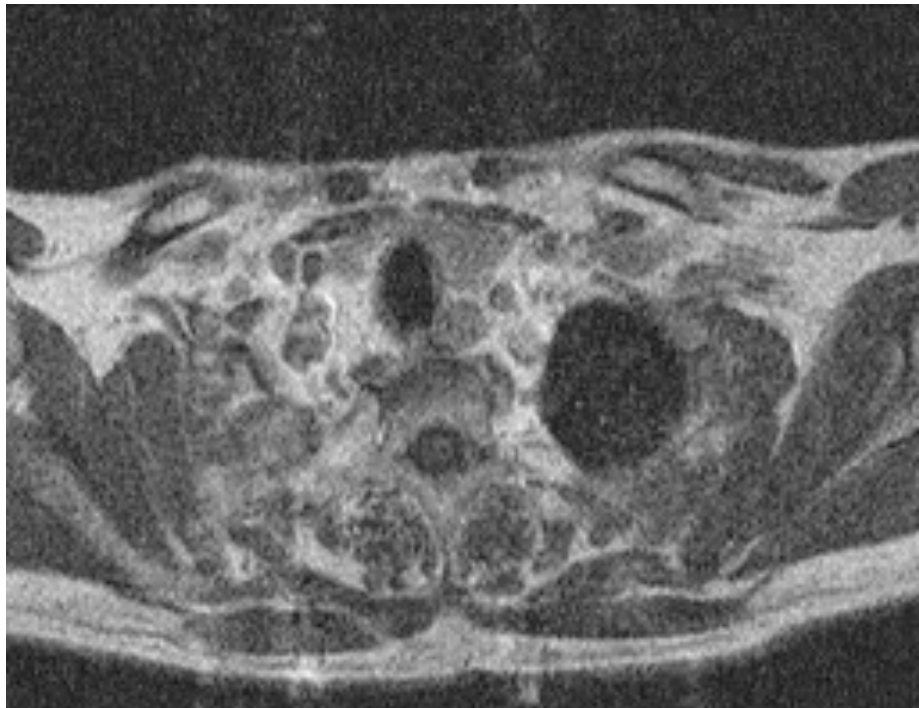

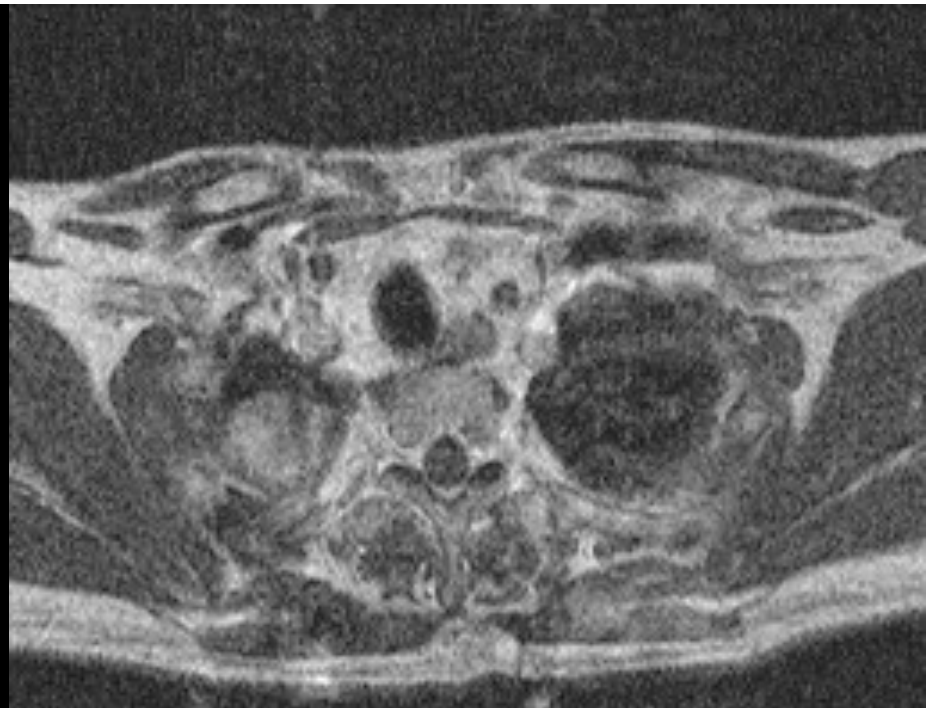

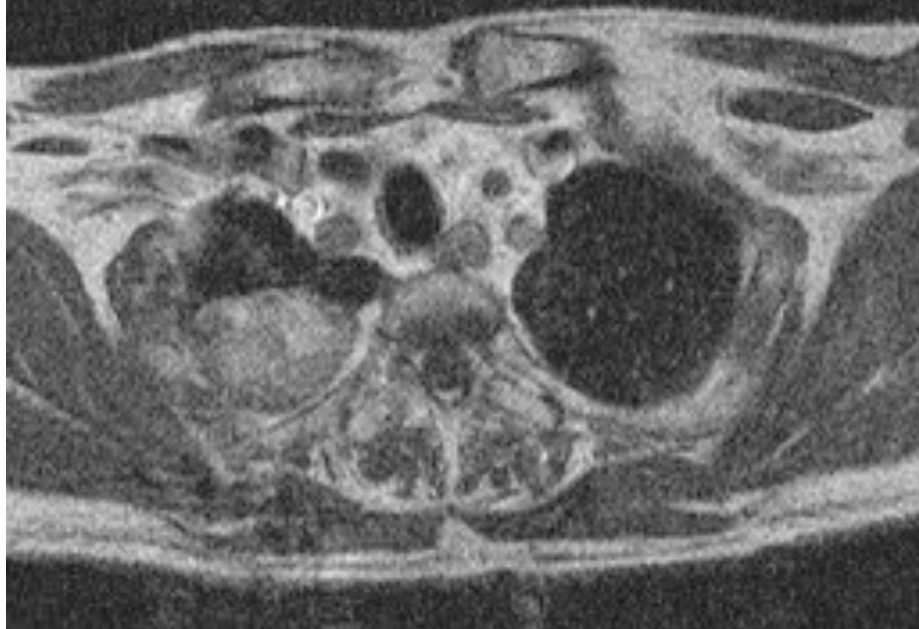

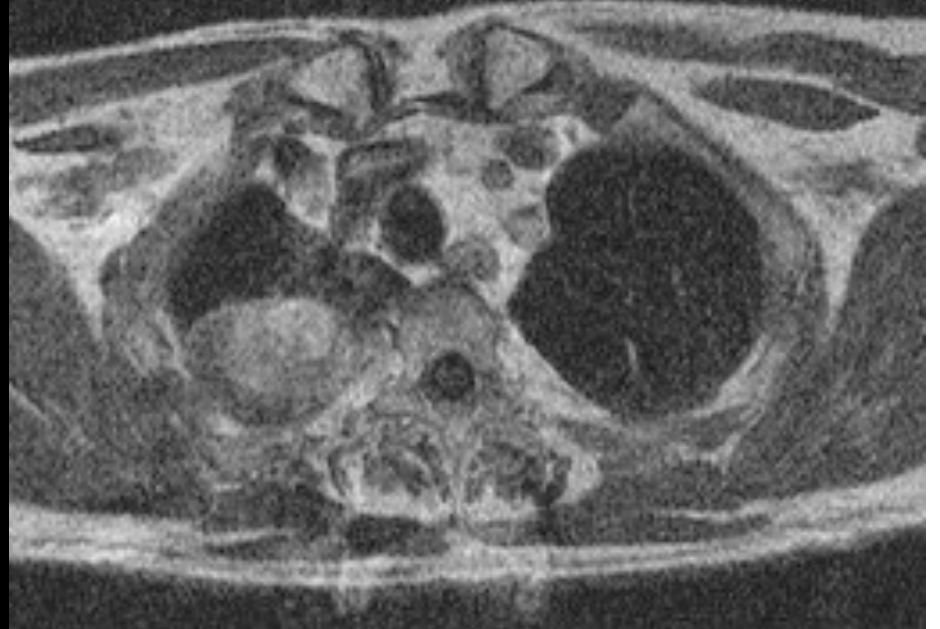

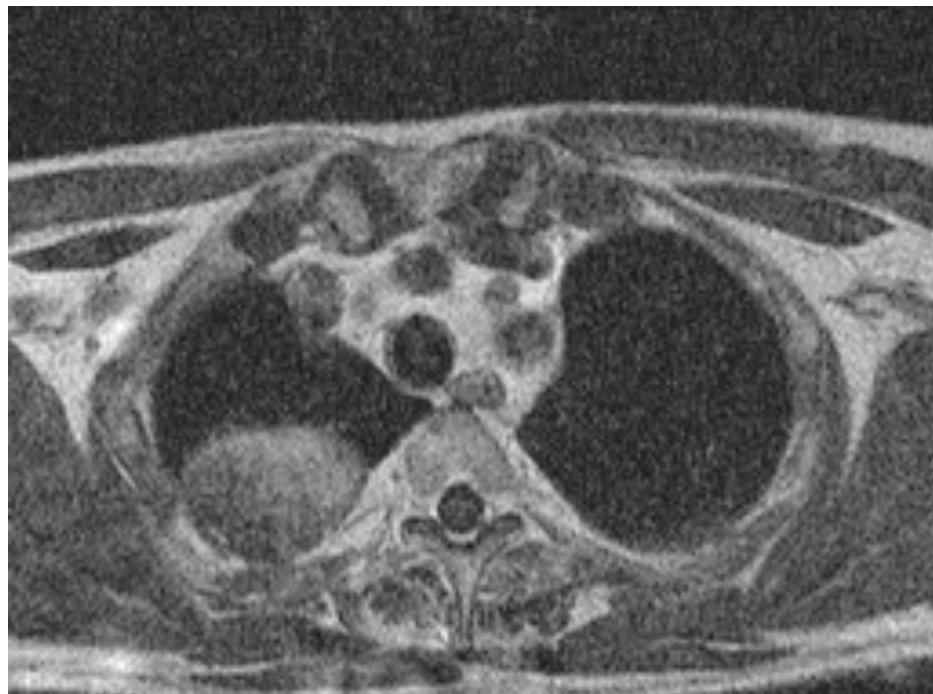

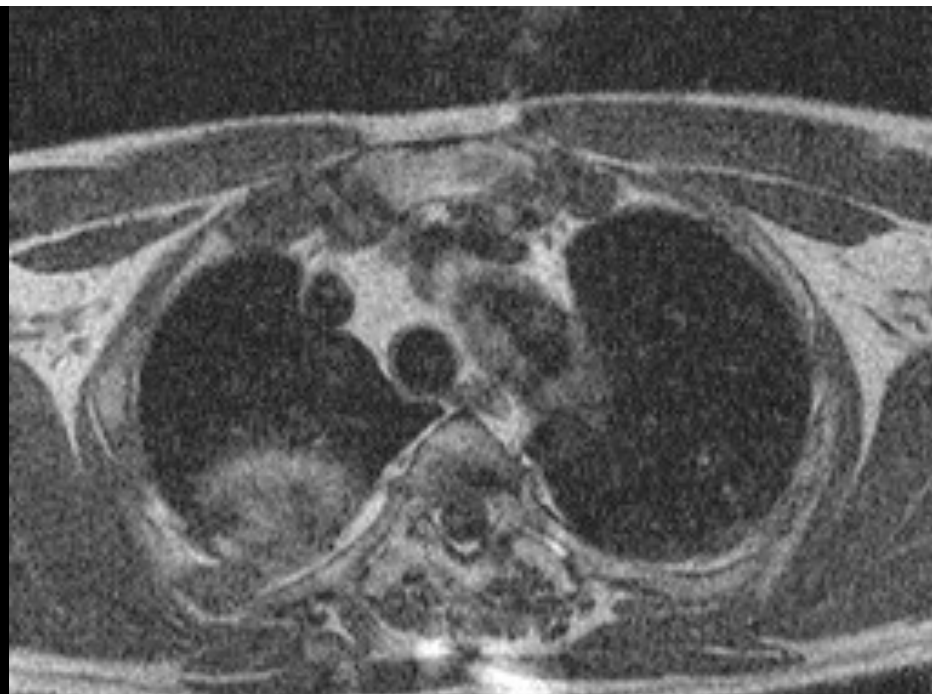

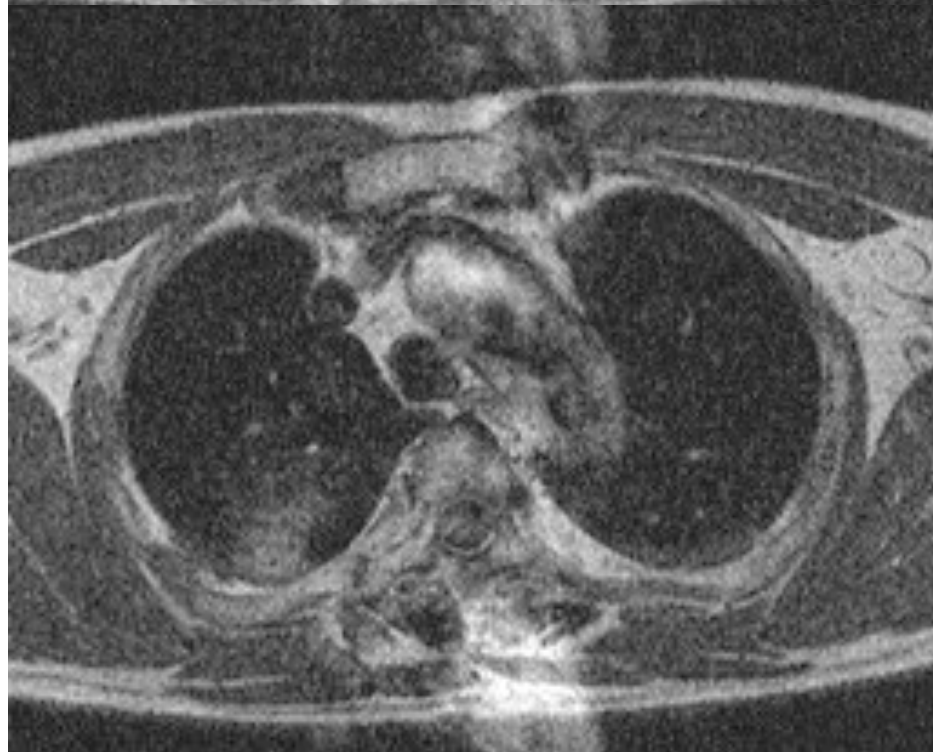

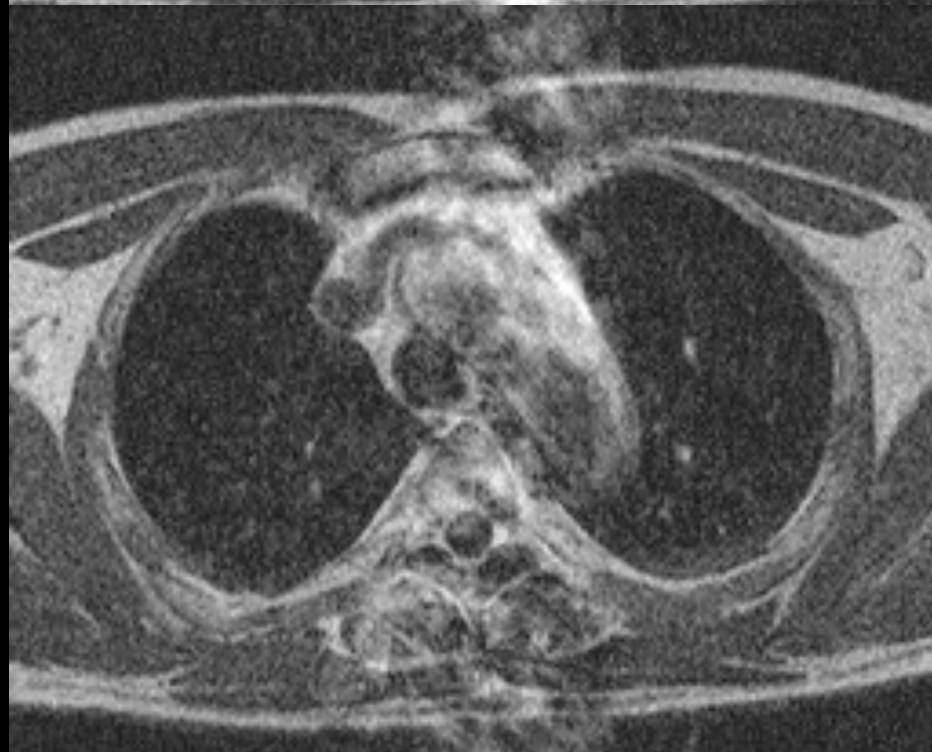

T1WI Gd COR

